Scleral fixation with tunnels in children

Asmaa Shuaib, MD, FRCS.



Support

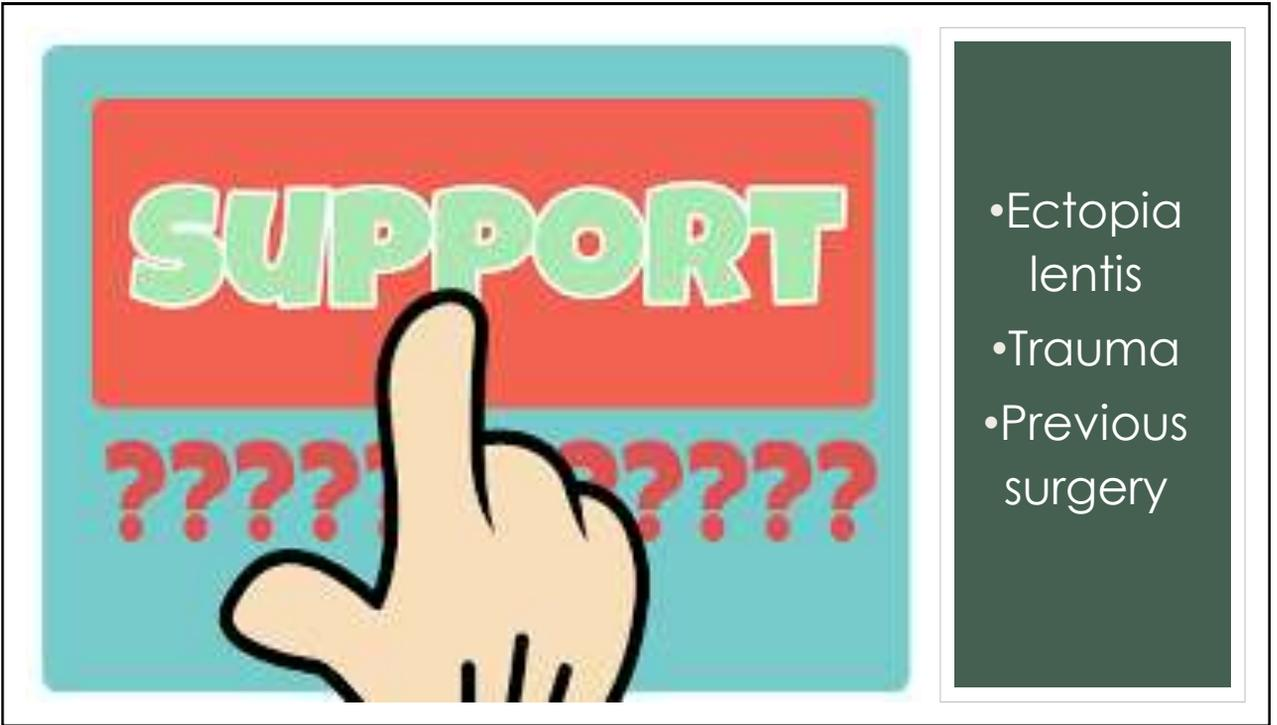

- Ectopia lentis
- Trauma
- Previous surgery



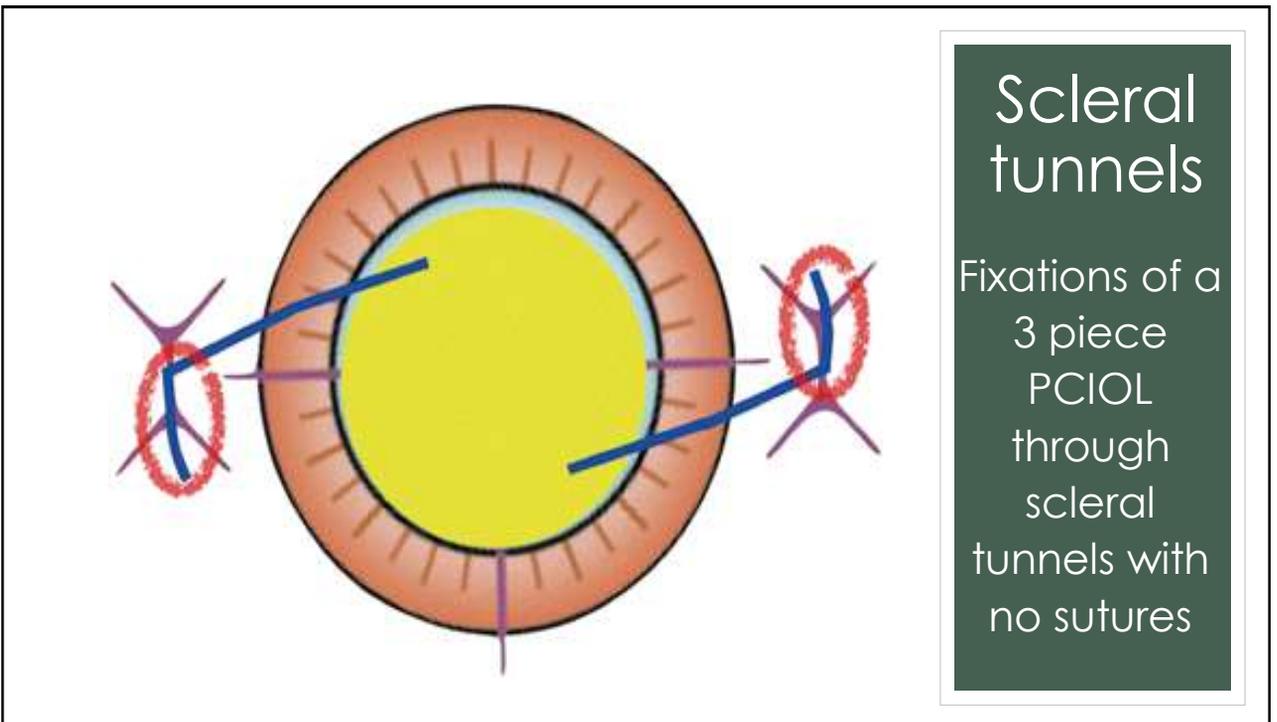

Scleral tunnels

Fixations of a 3 piece PCIOL through scleral tunnels with no sutures



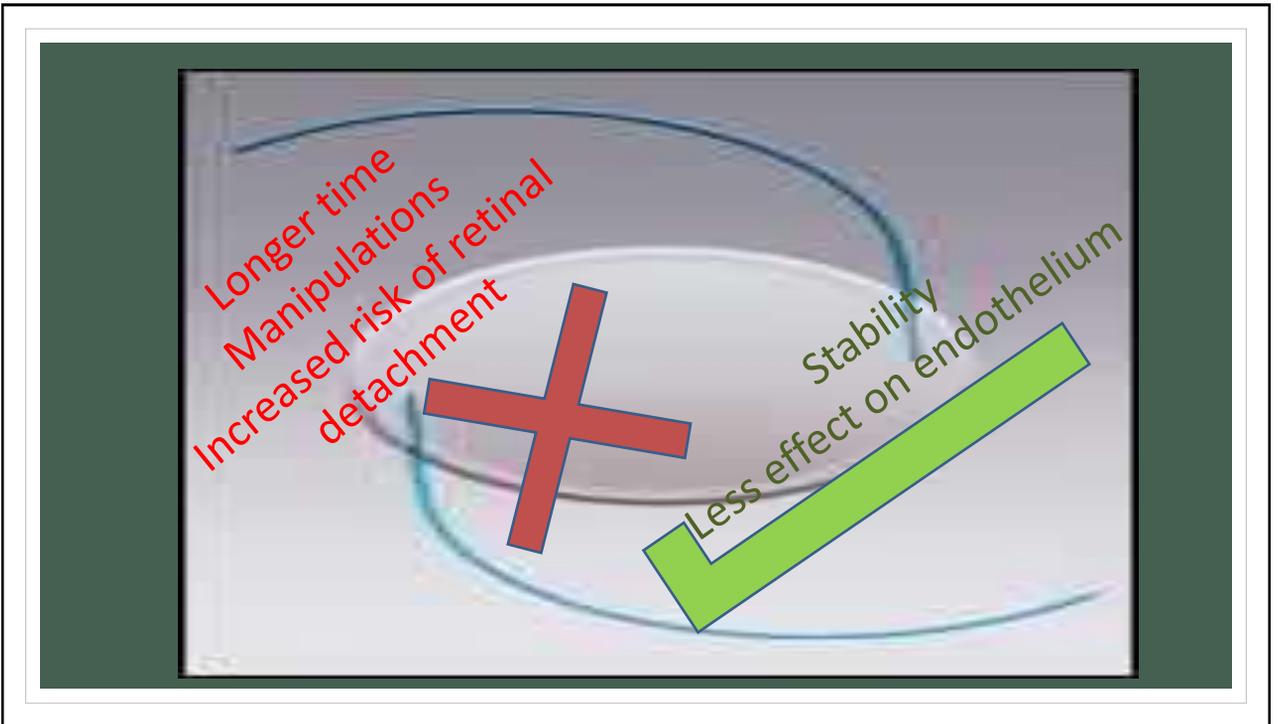

Conclusion

Scleral tunnels with no sutures is a fundamental choice in management of aphakia with no support in children

THANK YOU!

