

EGYPTIAN OPHTHALMOLOGICAL SOCIETY







latrogenic complications during phacoemulsification

Ahmed Elmassry MD.

Professor of Ophthalmology,
ALEXANDRIA UNIVERSITY,
EGYPT







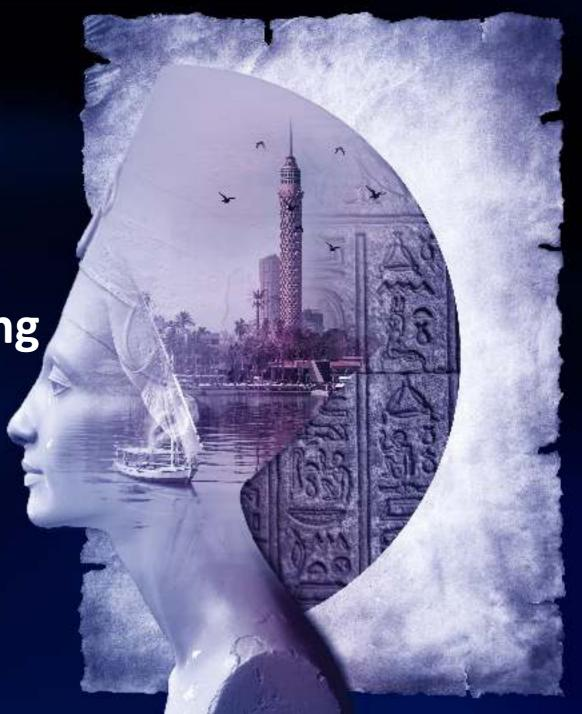







ACKNOWLEDGEMENT

Shaimaa Elbassiouny

Consultant Ministry of Health

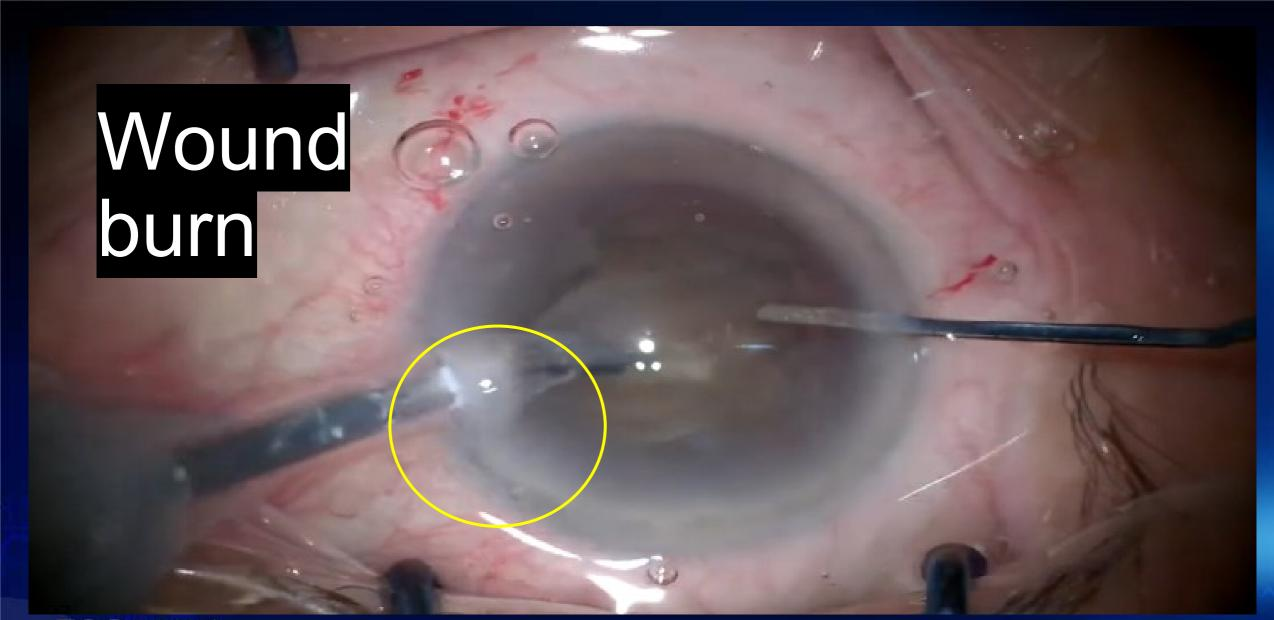

Second Grade Wound Burn

By

Ahmed Elmassry MD, PhD Professor of Ophthalmology Department Alexandria University, Egypt

1:18







Milky Sign= Wound Burn







latrogenic Iridodyalsis

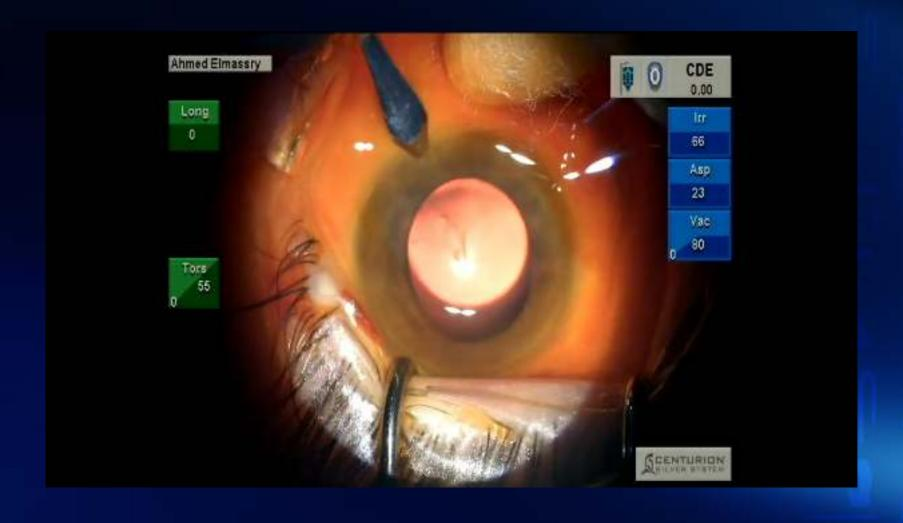







HOME MESSAGE

- Take care of prostate treatment.
- Think outside the box.
- Give the best care for the patient.
- Think what the patient will see after your surgery.







Last minute complications







- Be aware of any abnormal behavior during your surgery even in the last minute.
- Think outside the box.
- In previously injected eyes with Intravitreal AntiVGHF be aware of zonular dehiscence.
- CTR saves a lot.







latrogenic Zonular dehescience

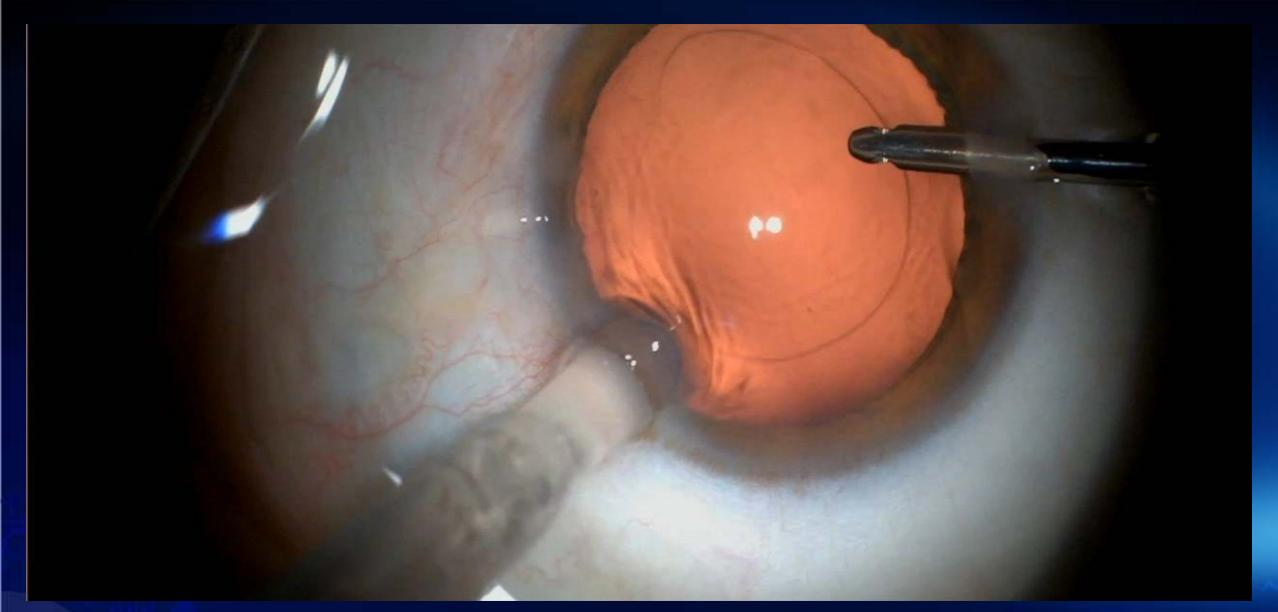







Obey the rules

THANK YOU



Dr. Ahmed Elmassry



. ahmad.elmassry@gmail.com

YouTube channel: @Dr.AhmedElmassry