



INTERNATIONAL CONGRESS OF THE
EGYPTIAN
OPHTHALMOLOGICAL SOCIETY

In collaboration with:



MEACO
MIDDLE EAST AFRICA
COUNCIL OF OPHTHALMOLOGY

Management of fibrotic anterior capsule in pediatric cataract

By

Dr. Amal Elsehemi, MD.

Consultant of Pediatric

Ophthalmology
Alex Eye Hospital



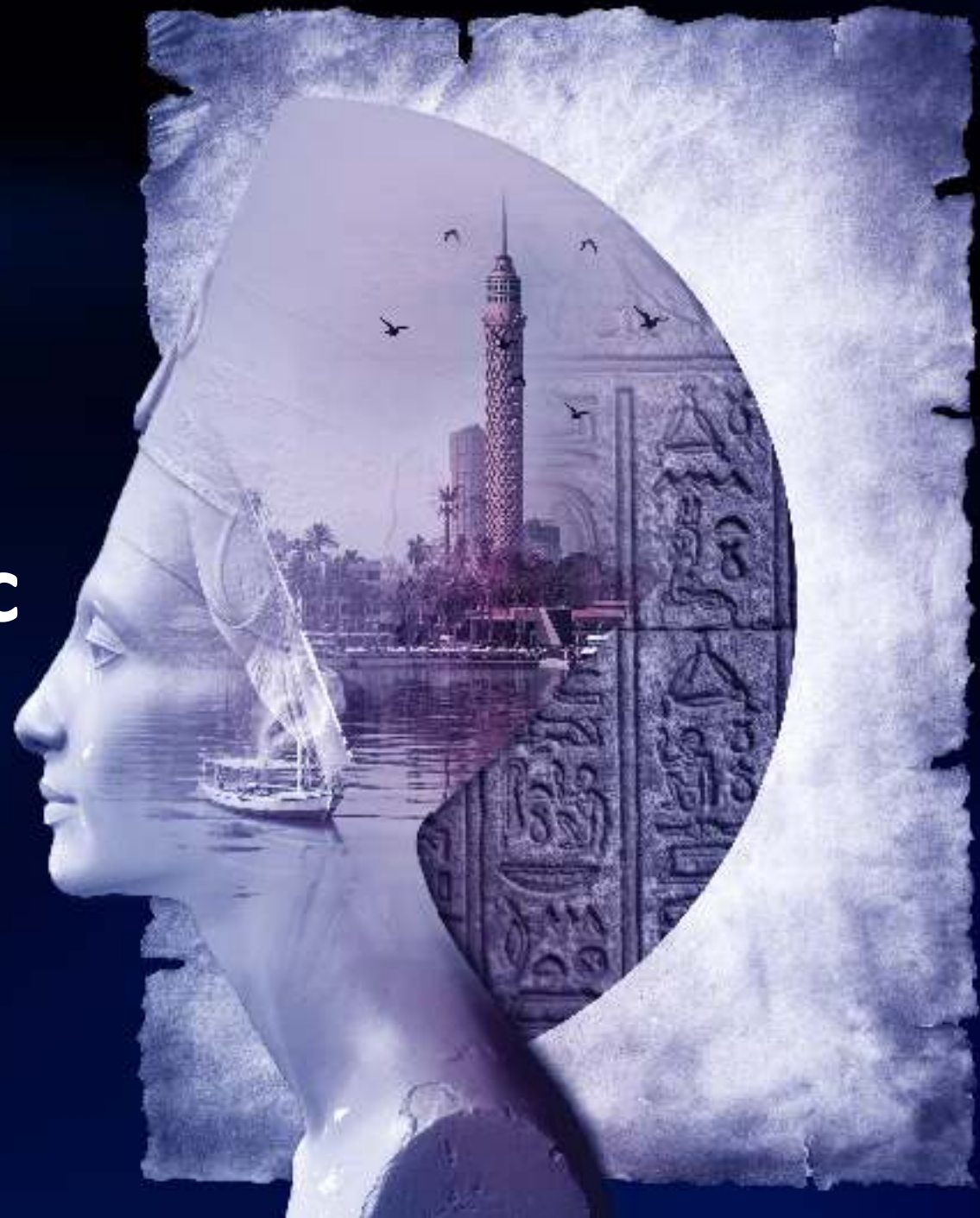

Introduction



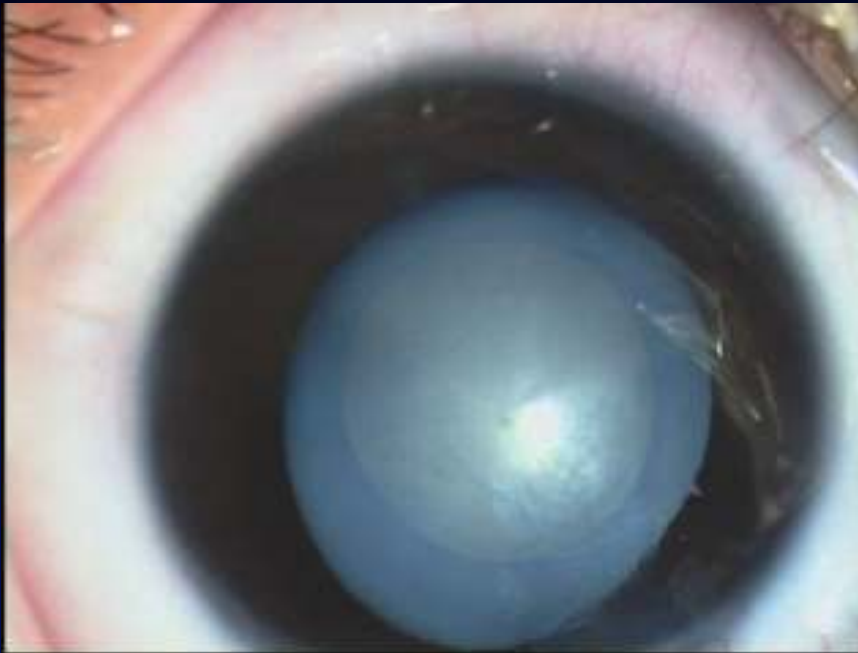

Anterior capsulorhexis is one of the golden keys for successful and stable long lasting pediatric cataract surgery outcome.

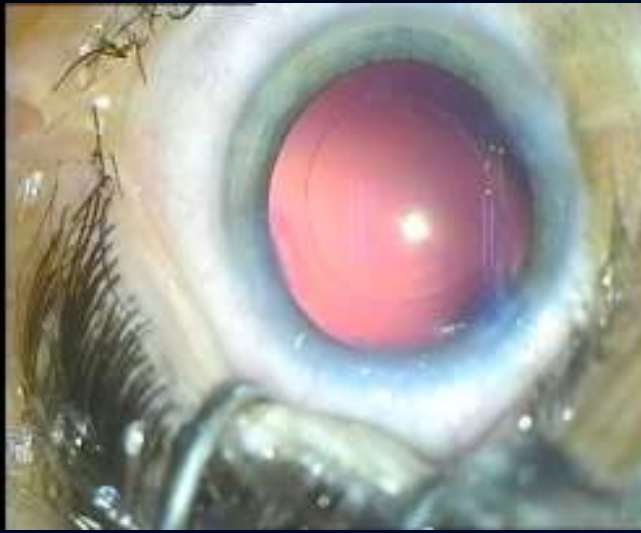

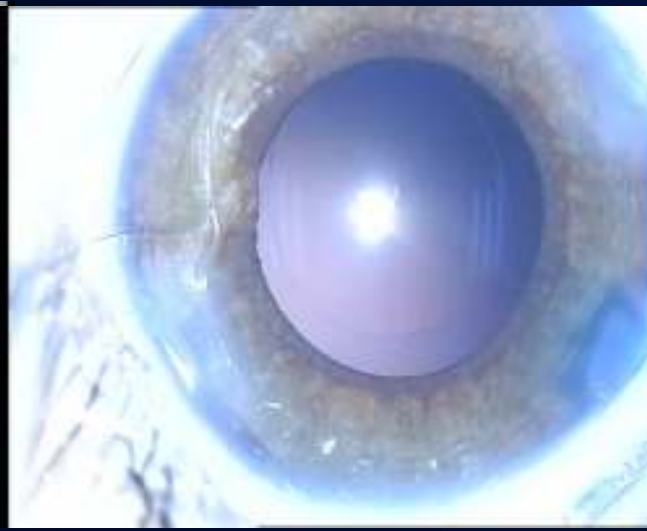

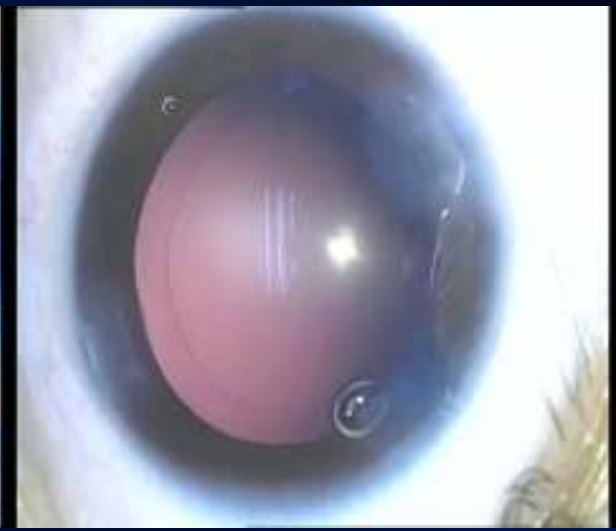

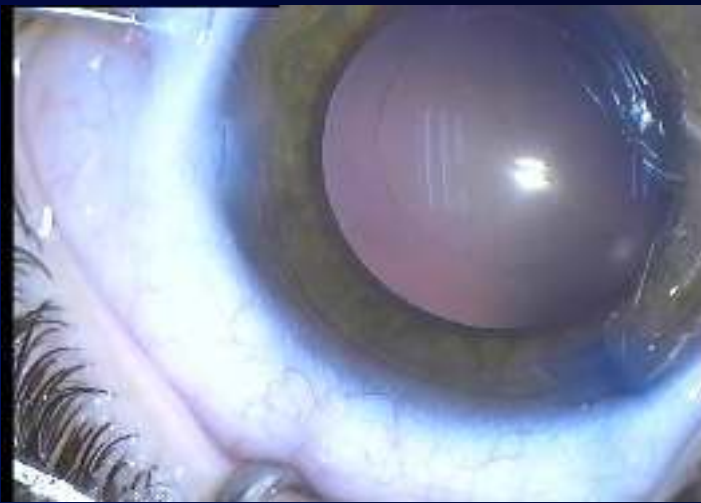

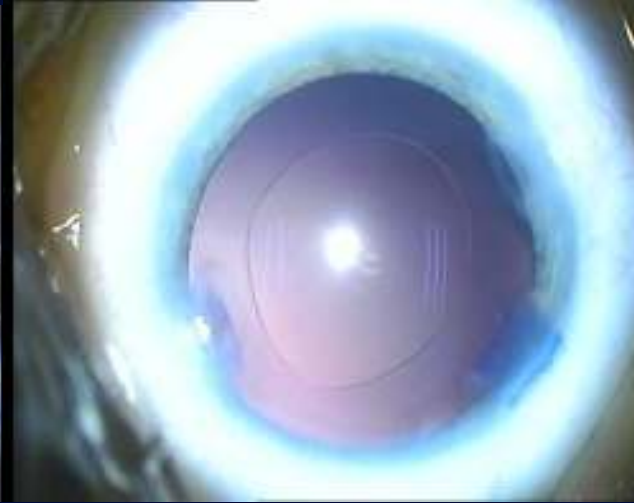

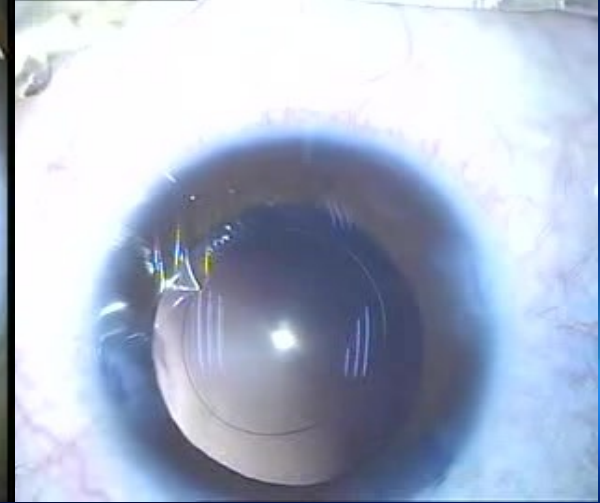

EOS 2025

EGYPTIAN OPHTHALMOLOGICAL SOCIETY

FIBROTIC ANTERIOR CAPSULE



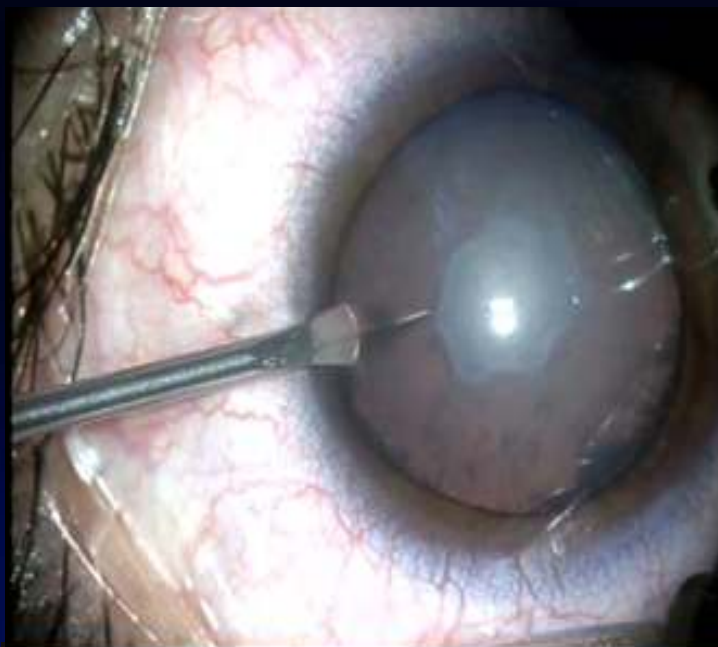

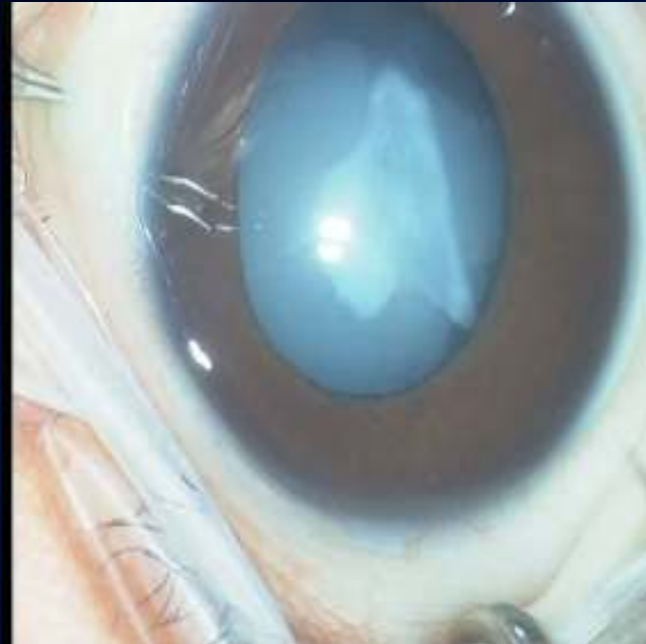

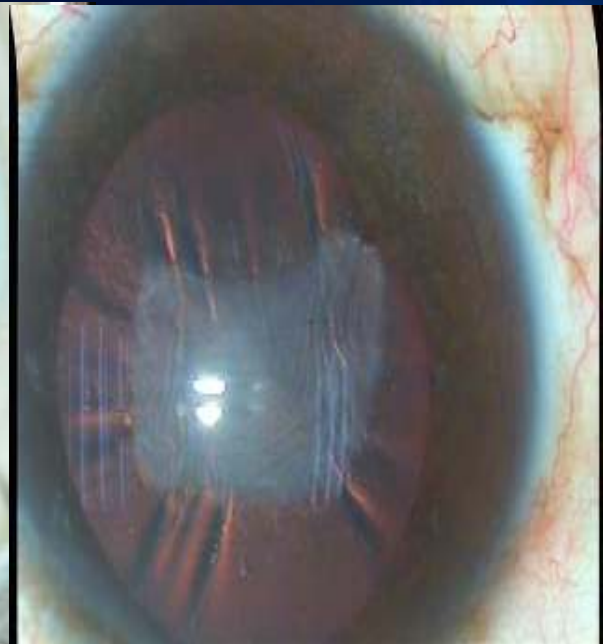

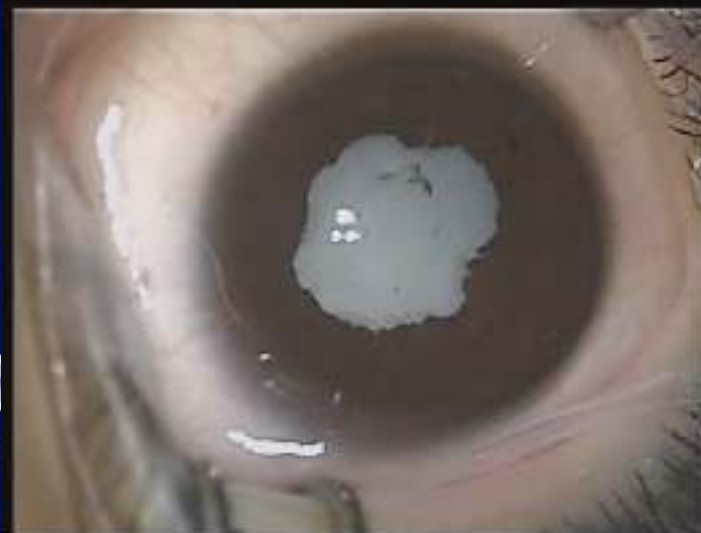

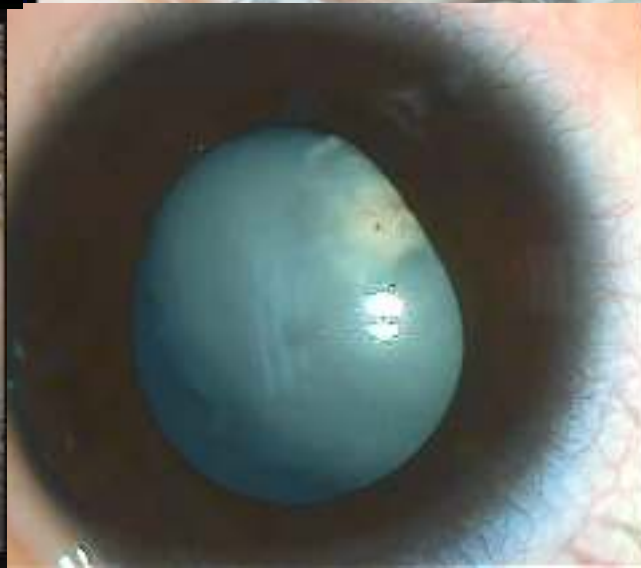

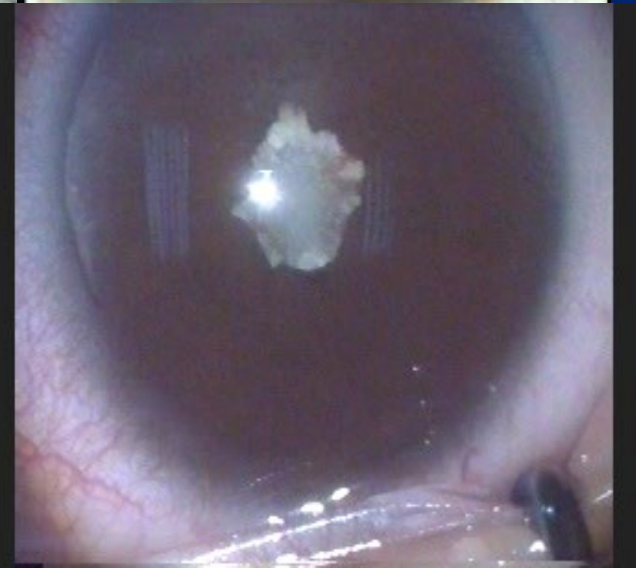

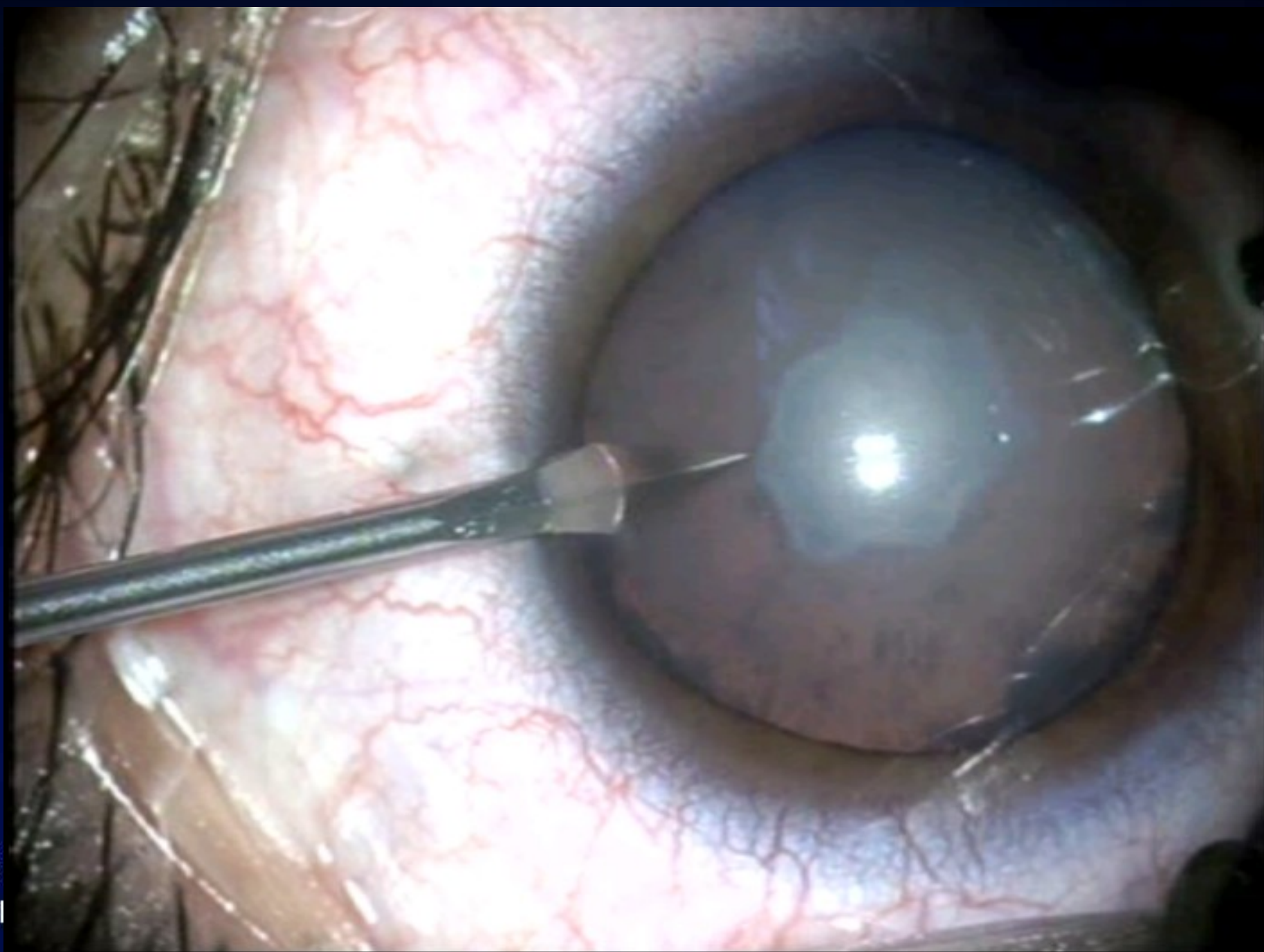

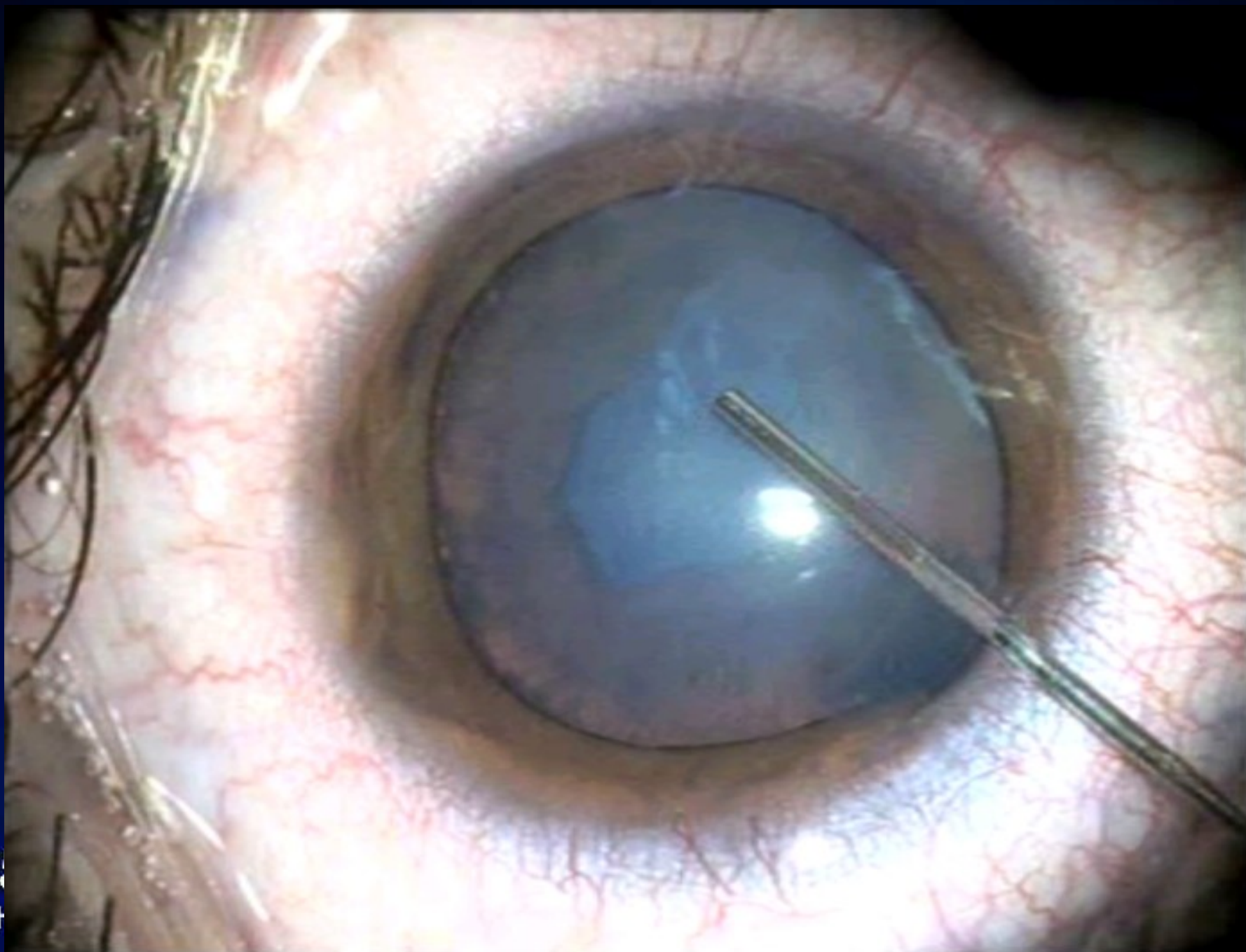

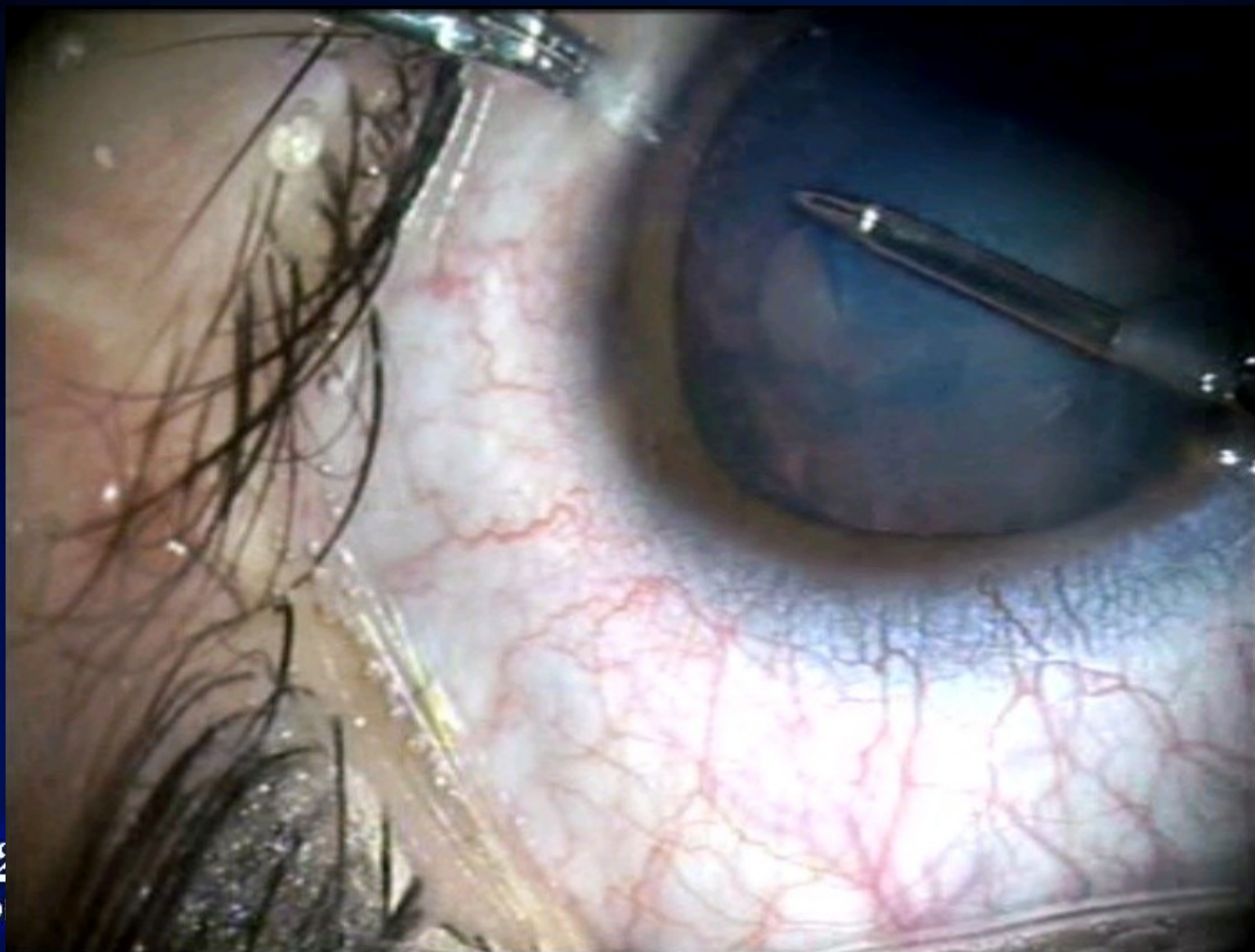

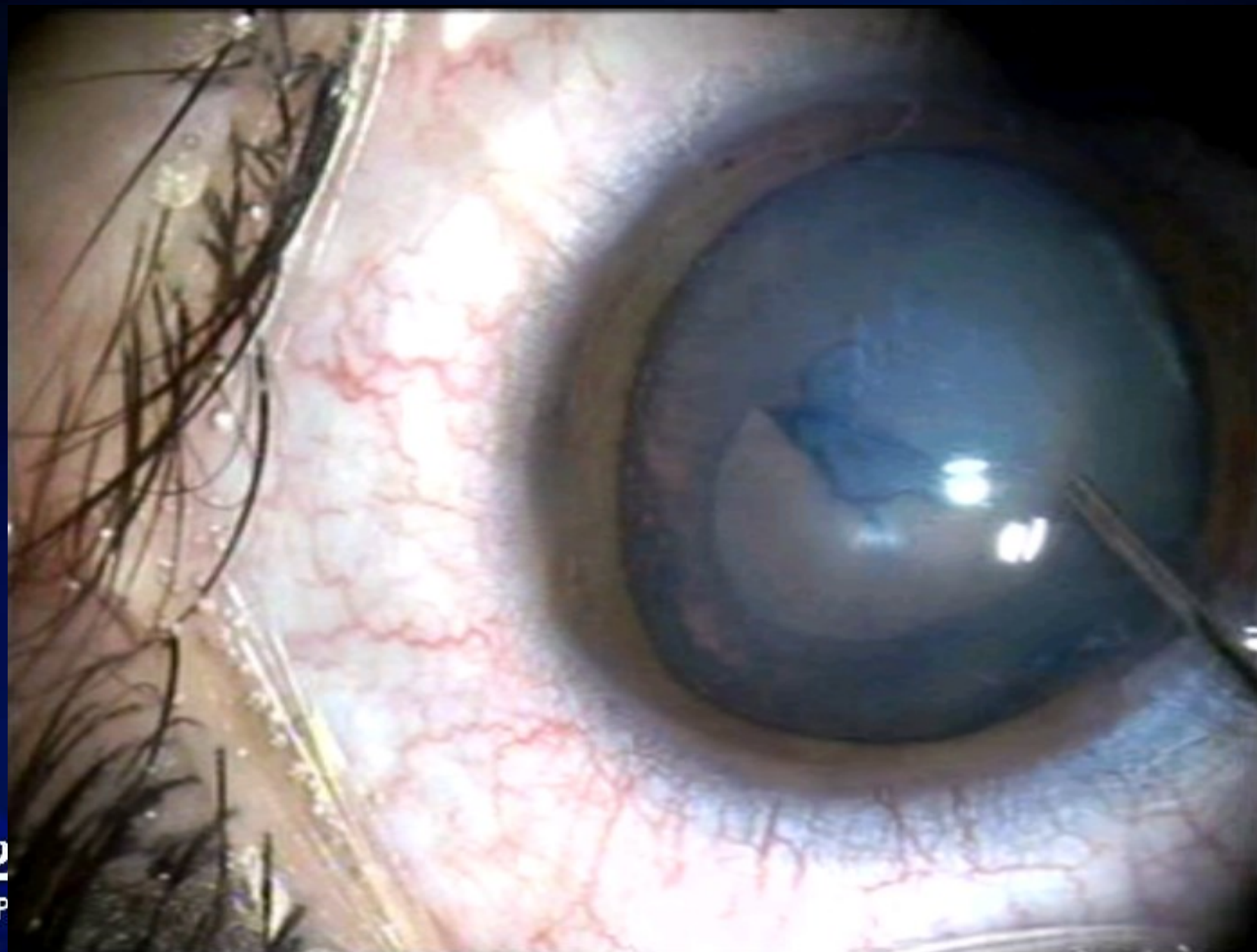

EOS 202
EGYPTIAN OP

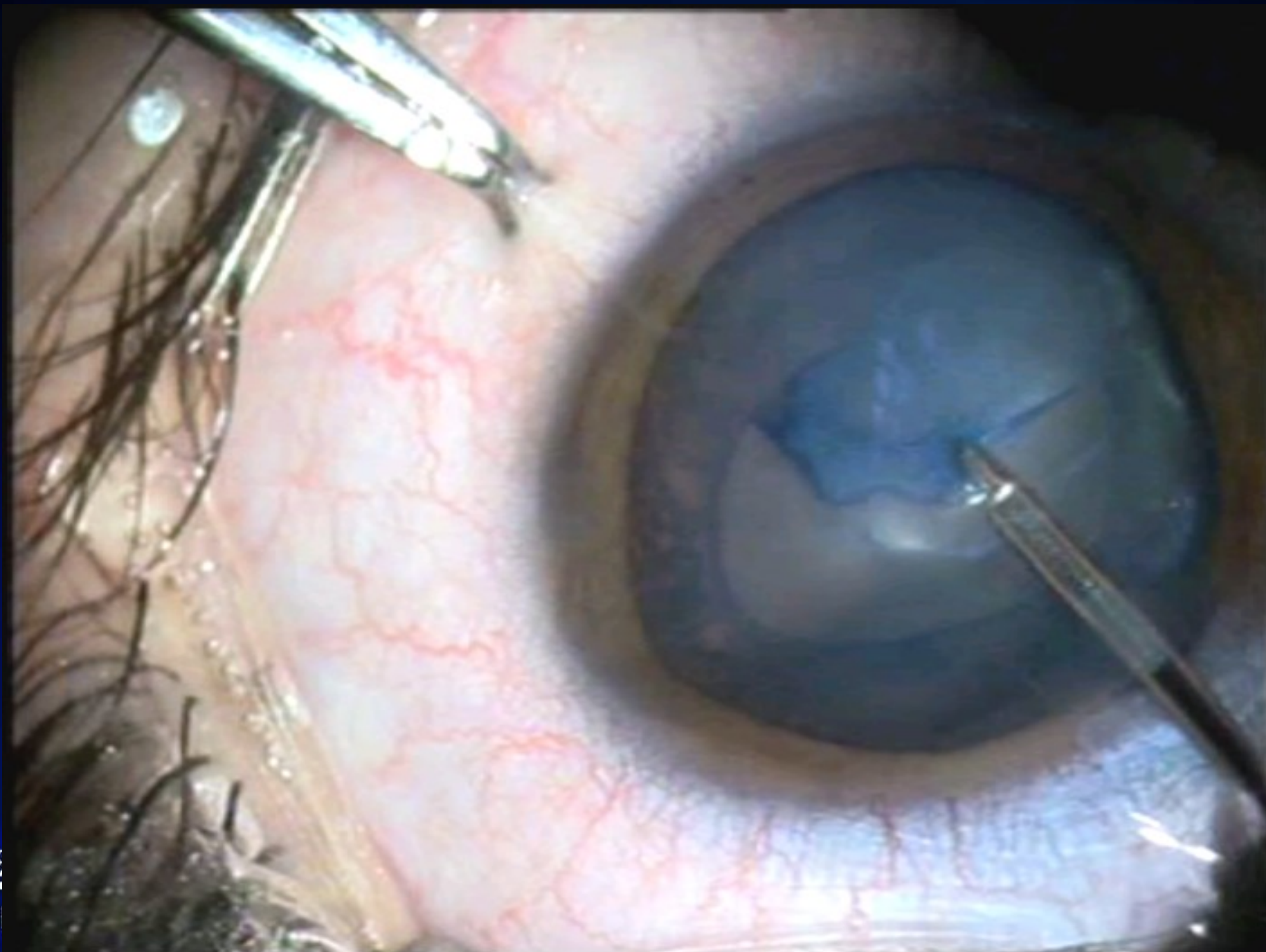

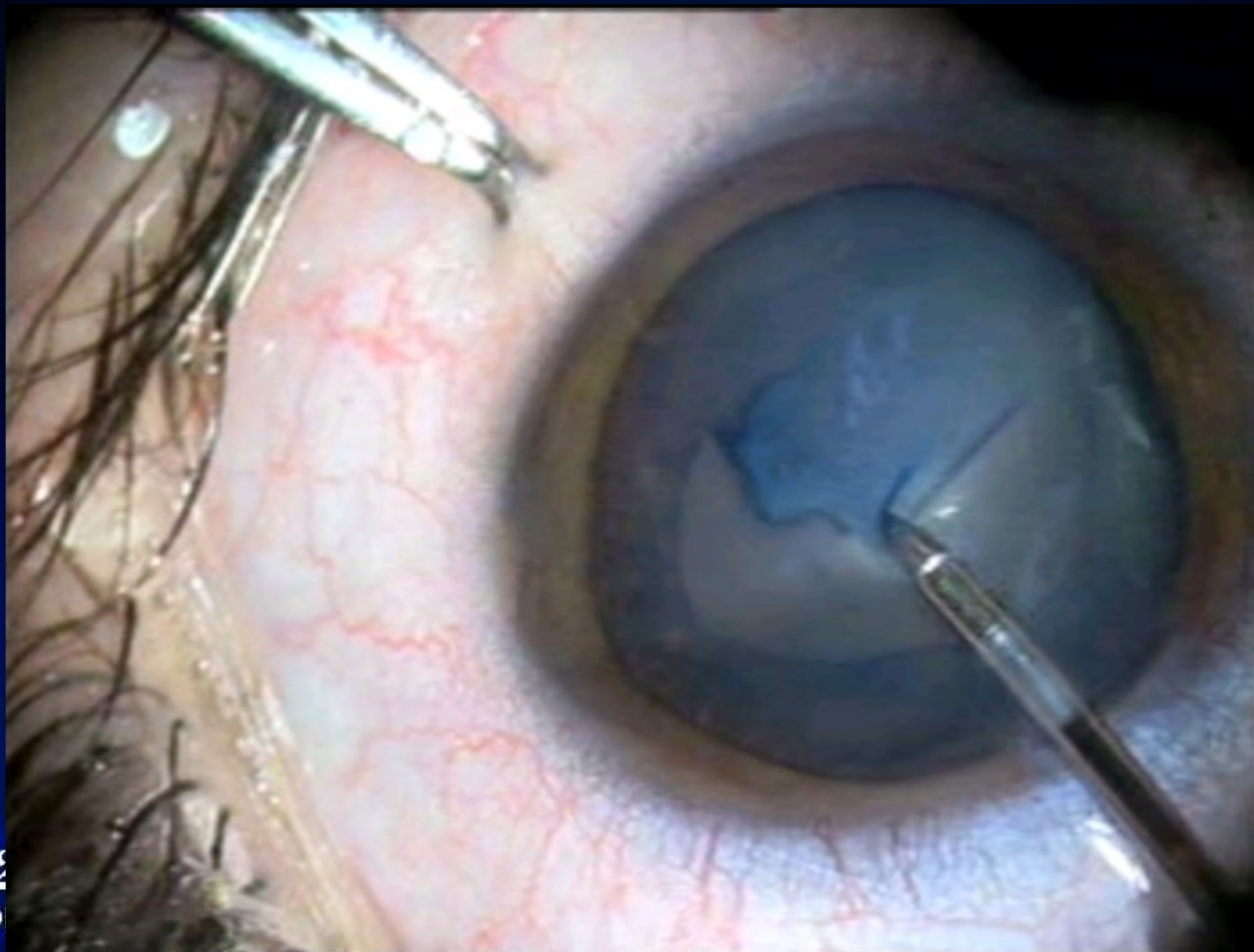

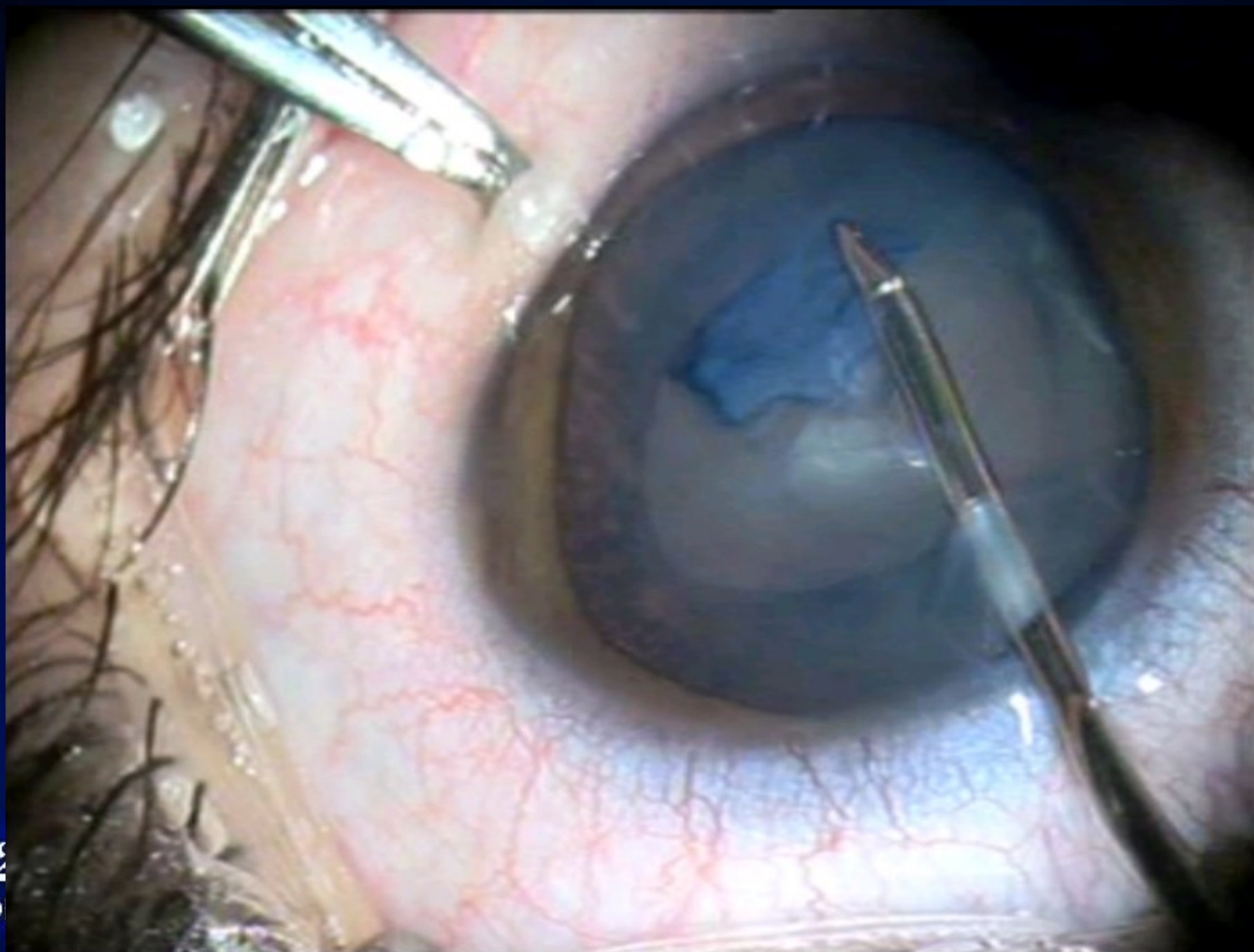

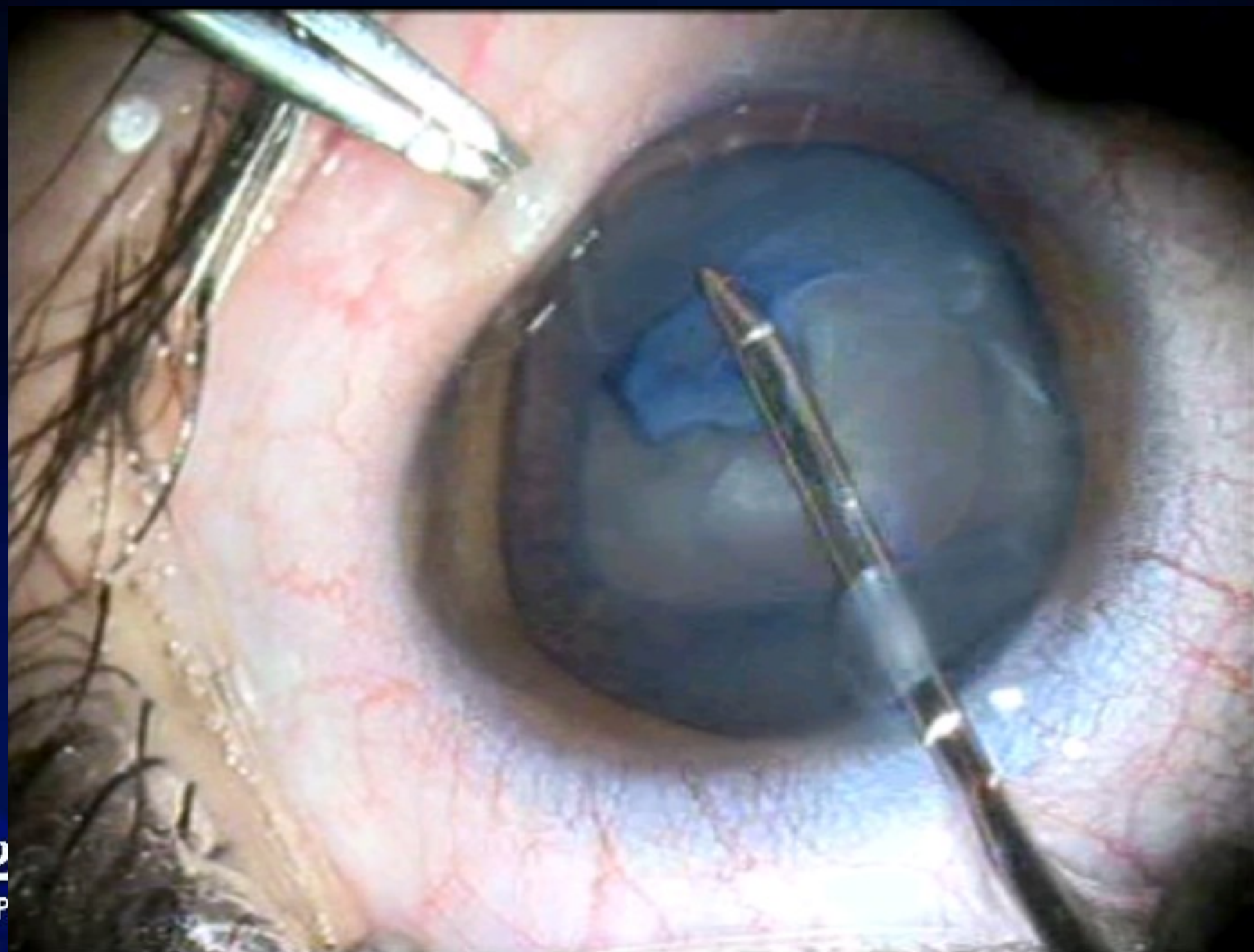

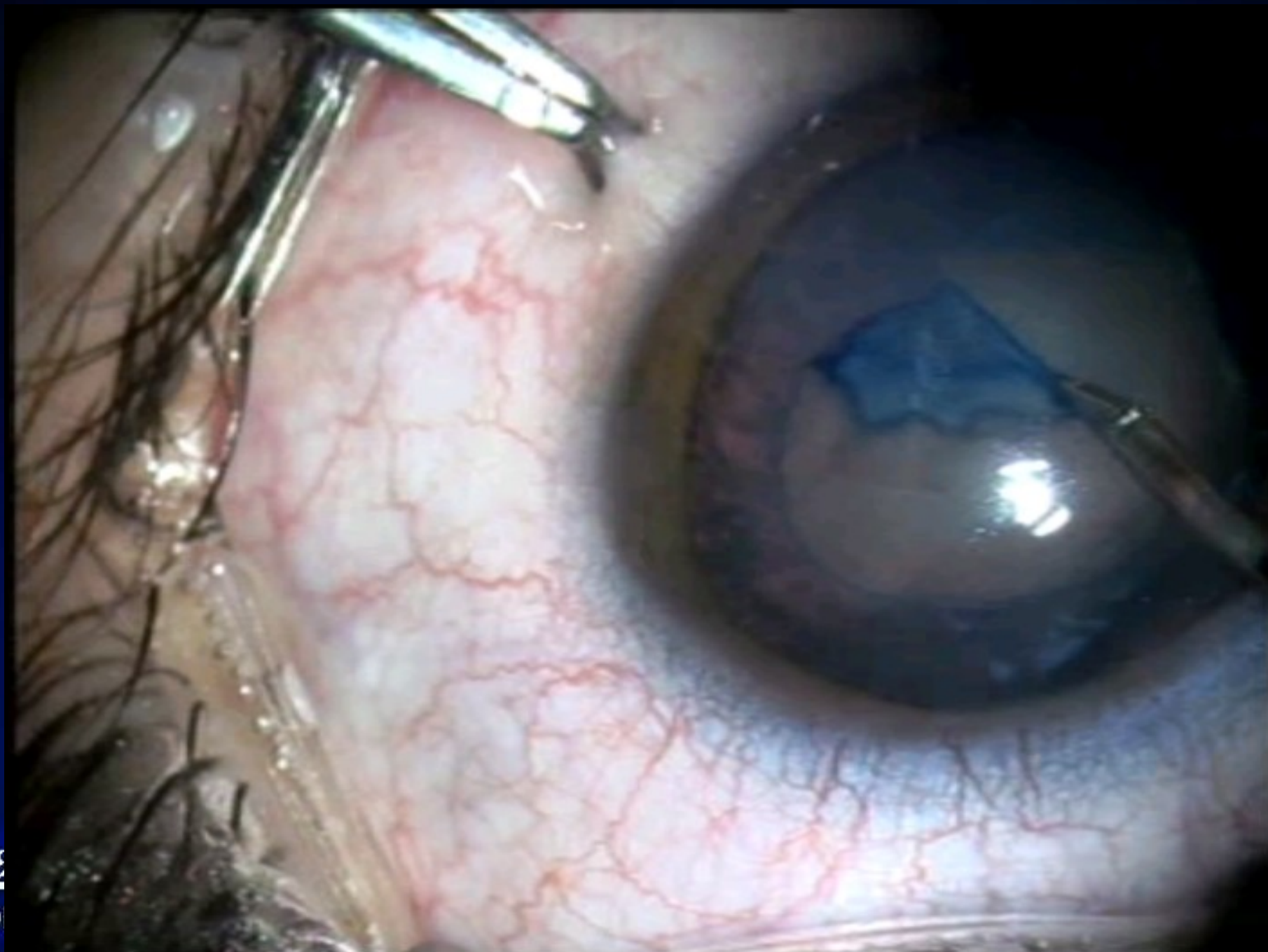

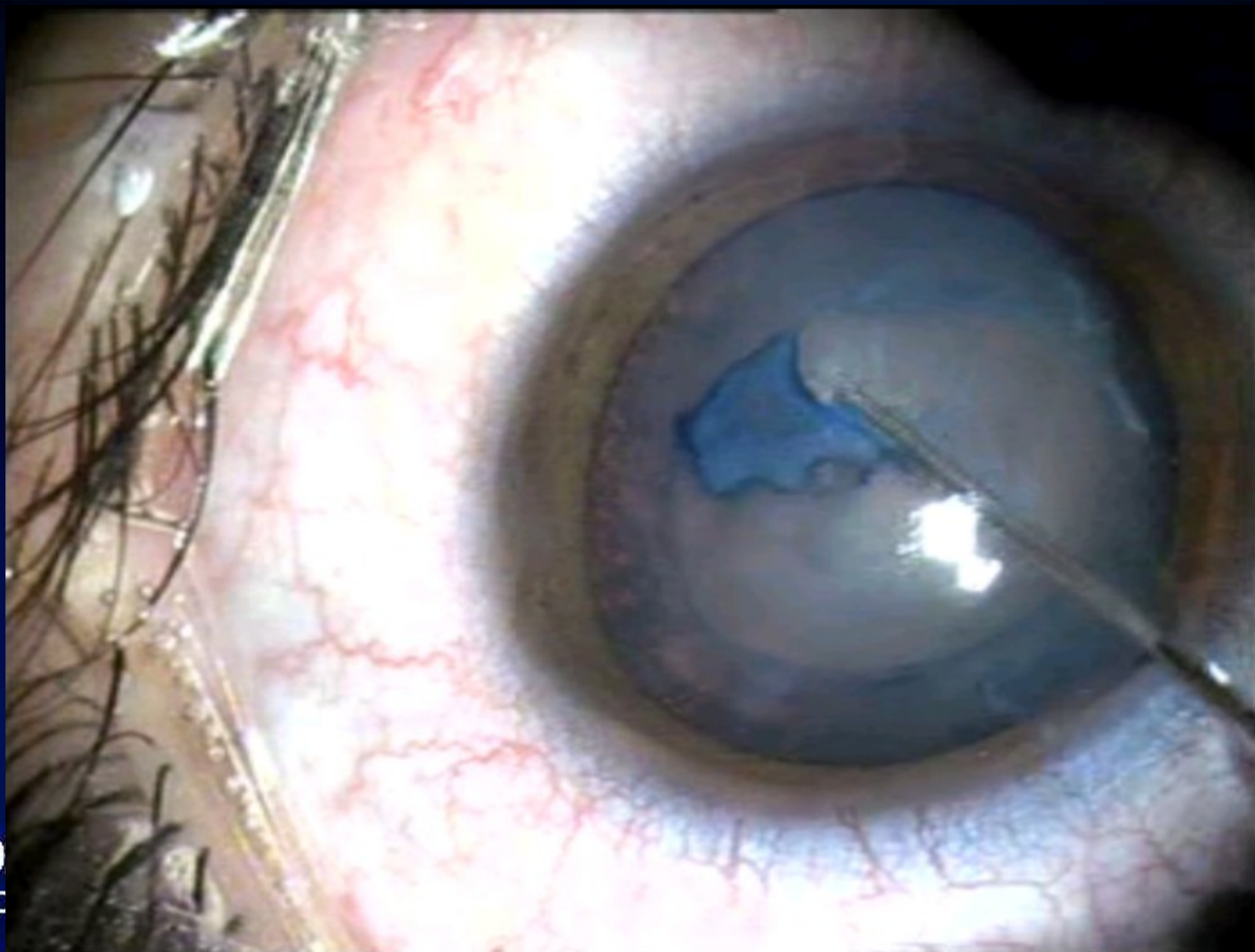

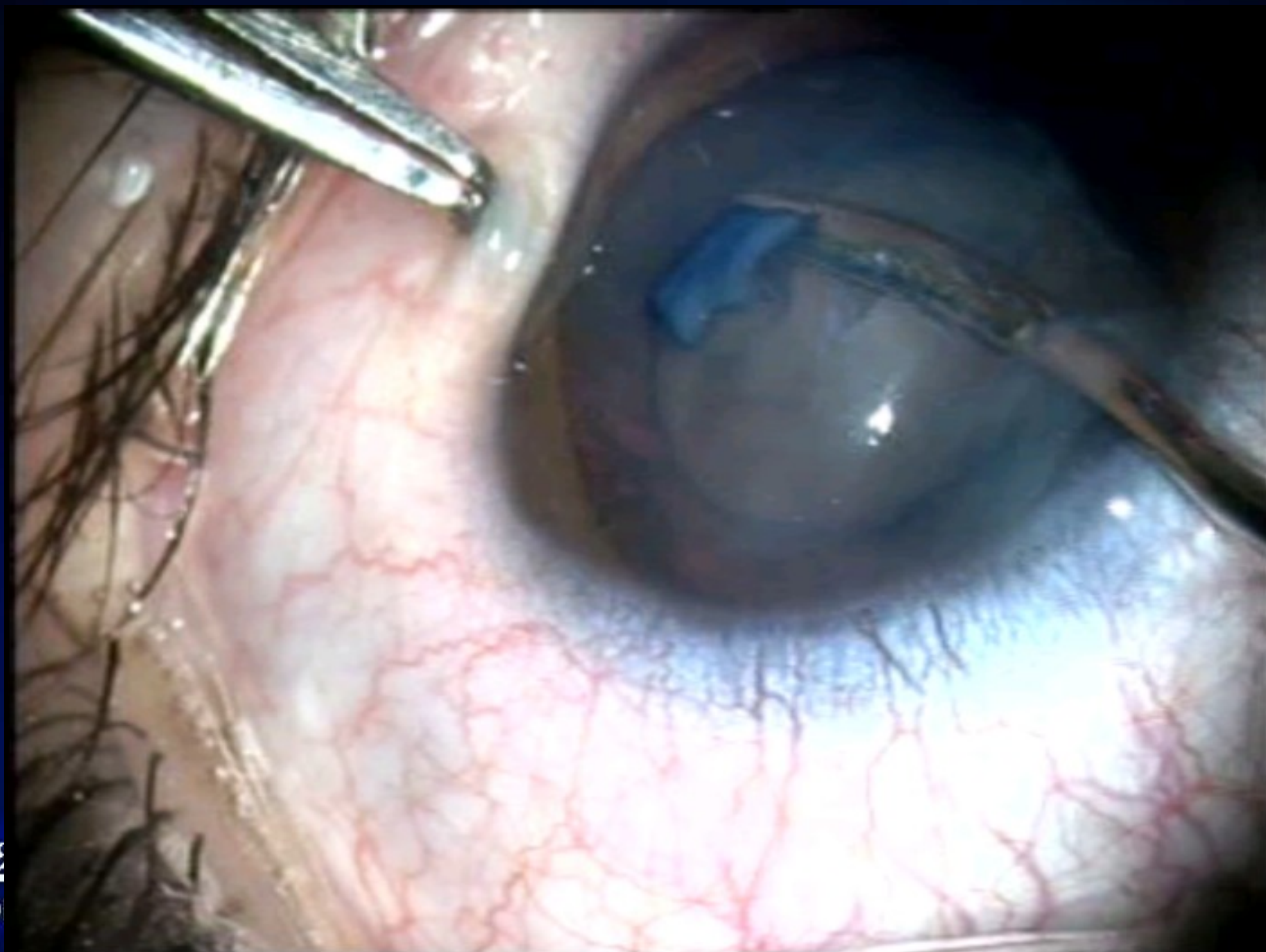

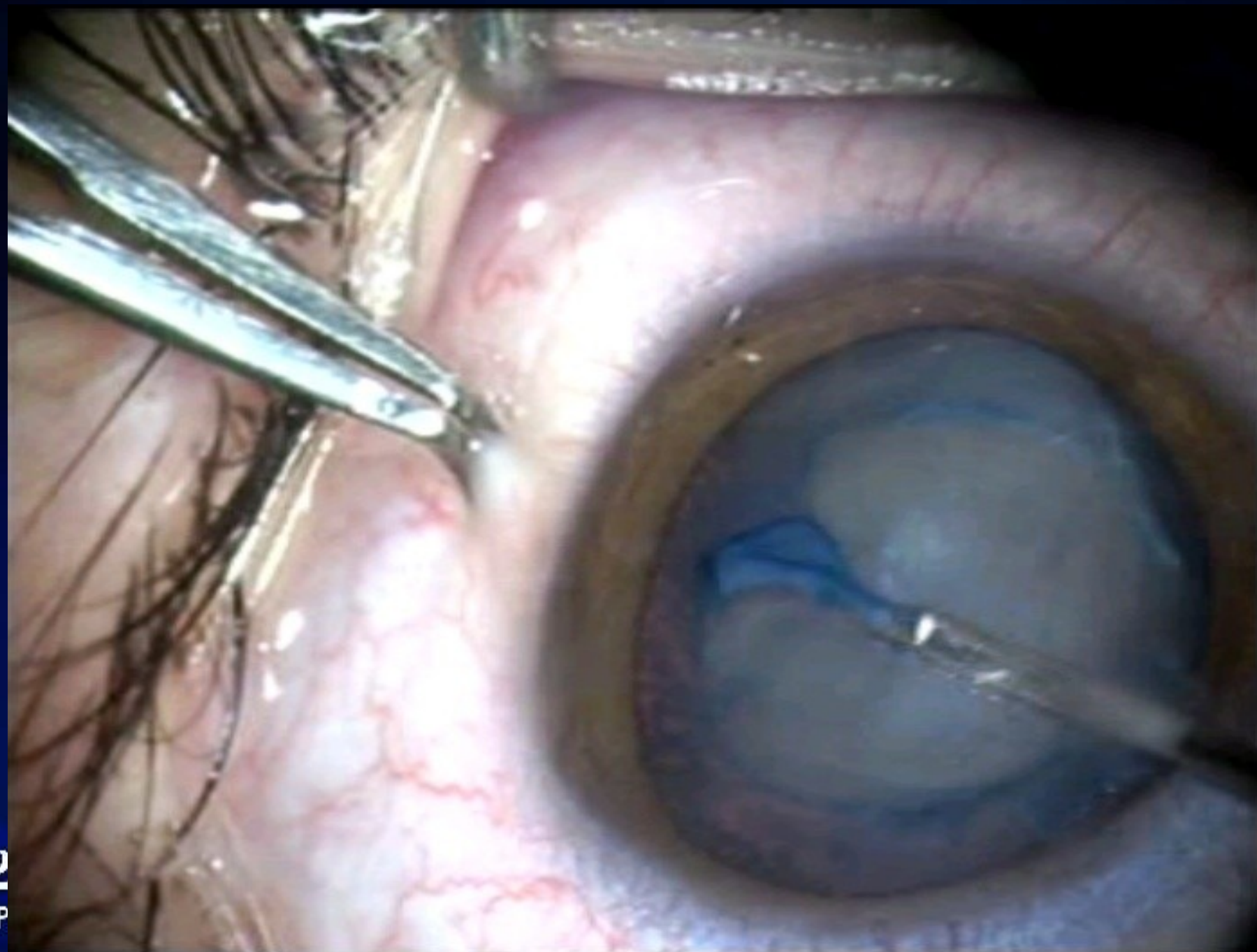

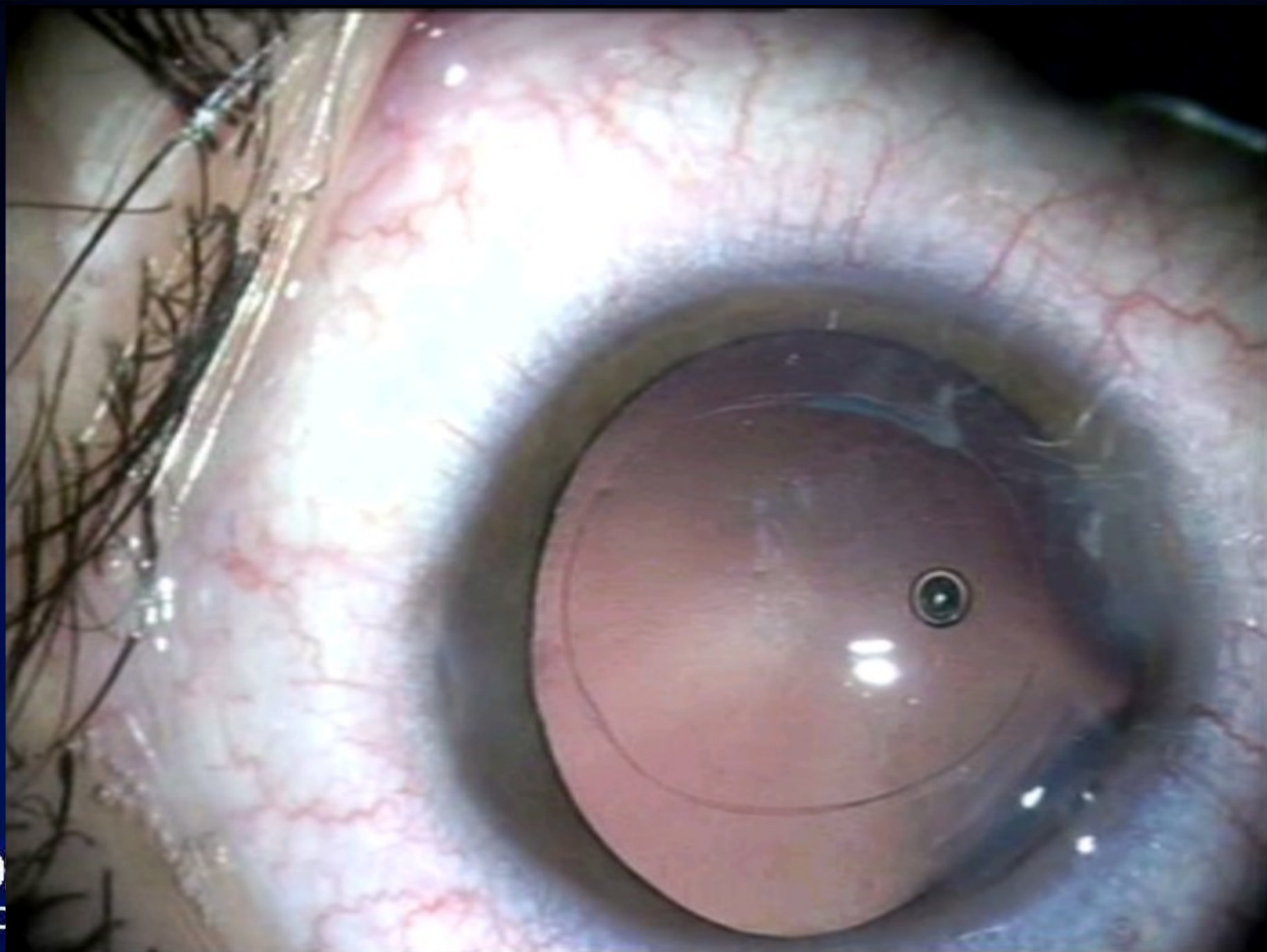

EOS 20
EGYPTIAN C



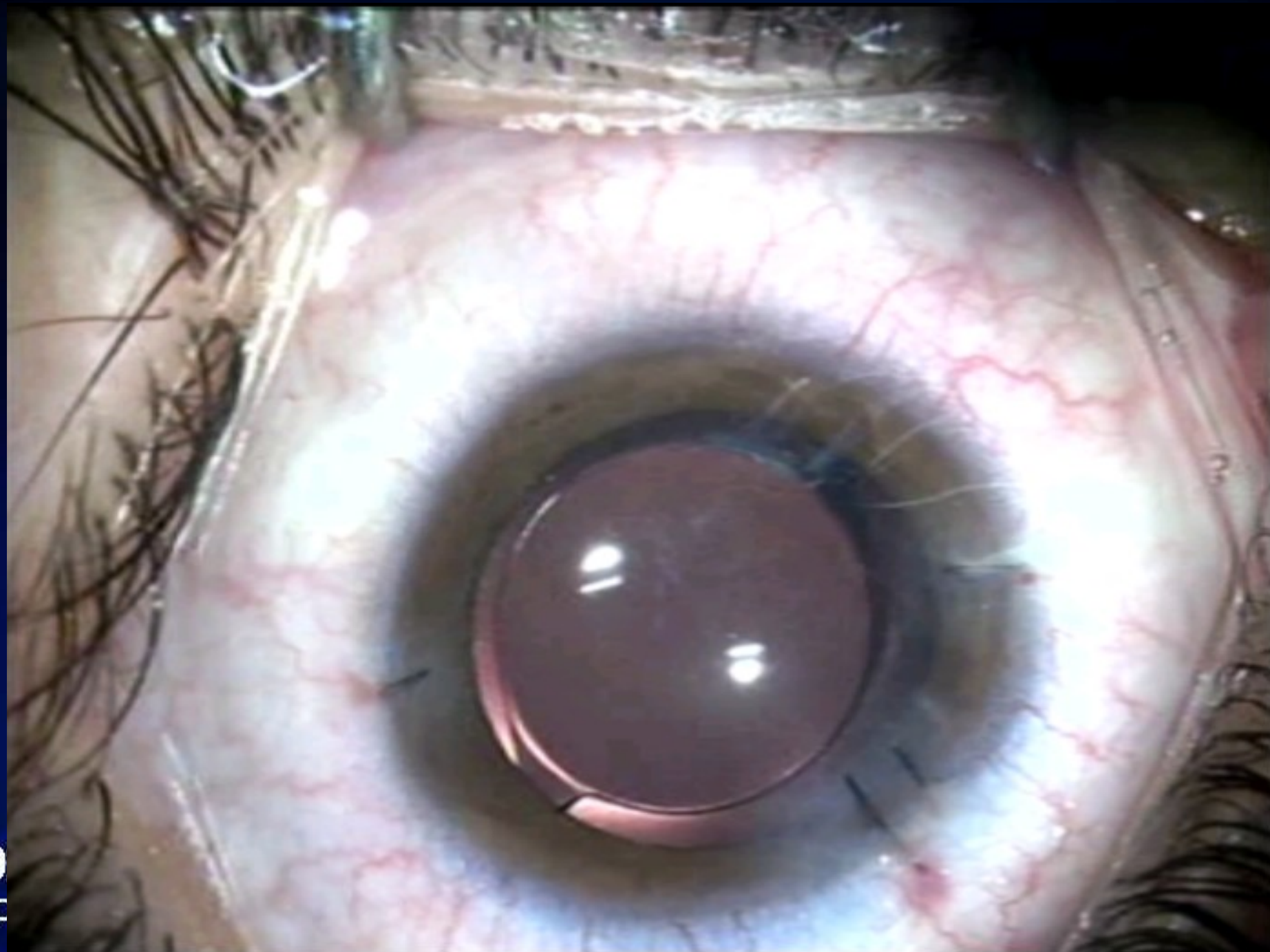

EOS 20
EGYPTIAN C

Fibrotic anterior capsule with posterior synechia

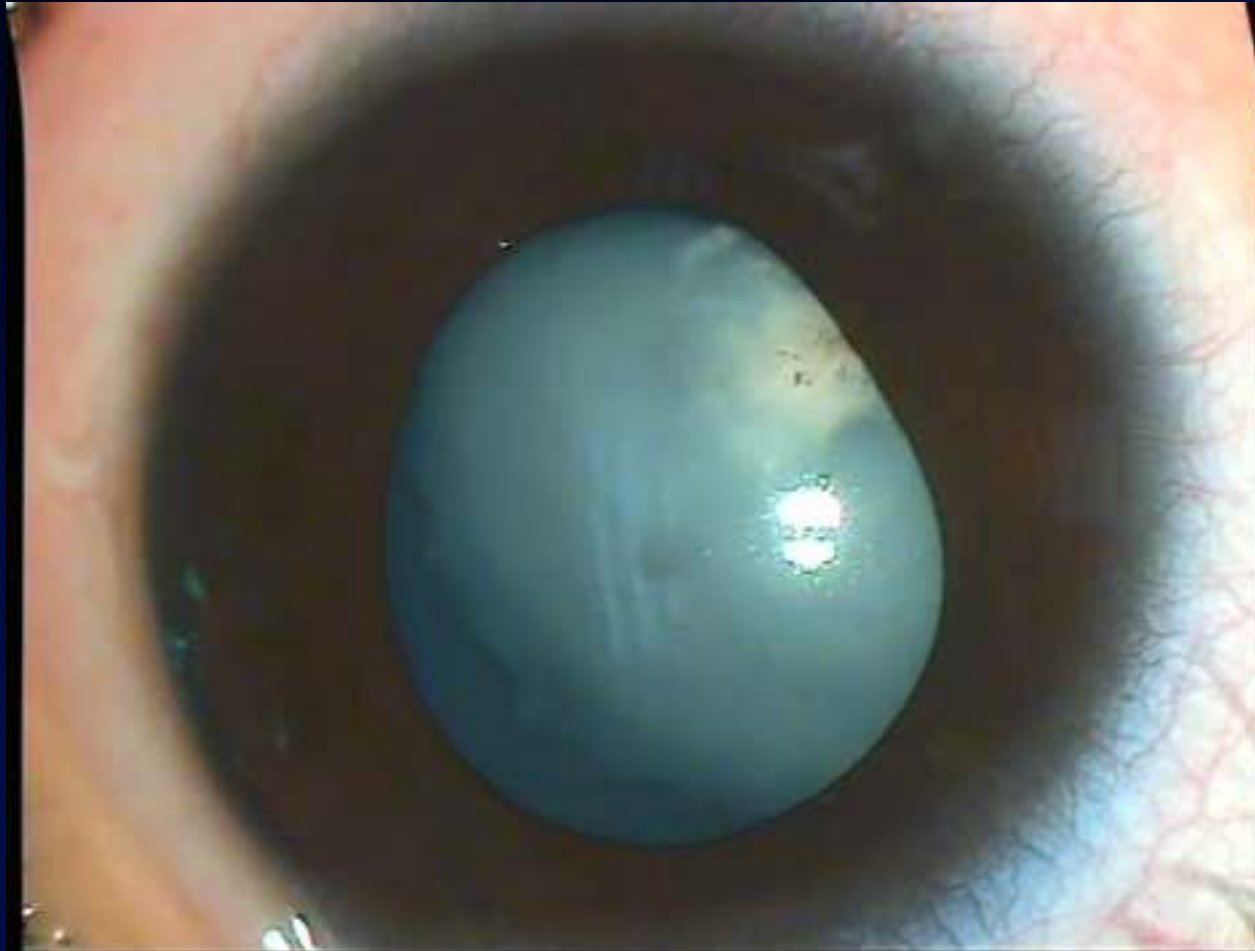

EOS 2025

EGYPTIAN OPHTHALMOLOGICAL SOCIETY



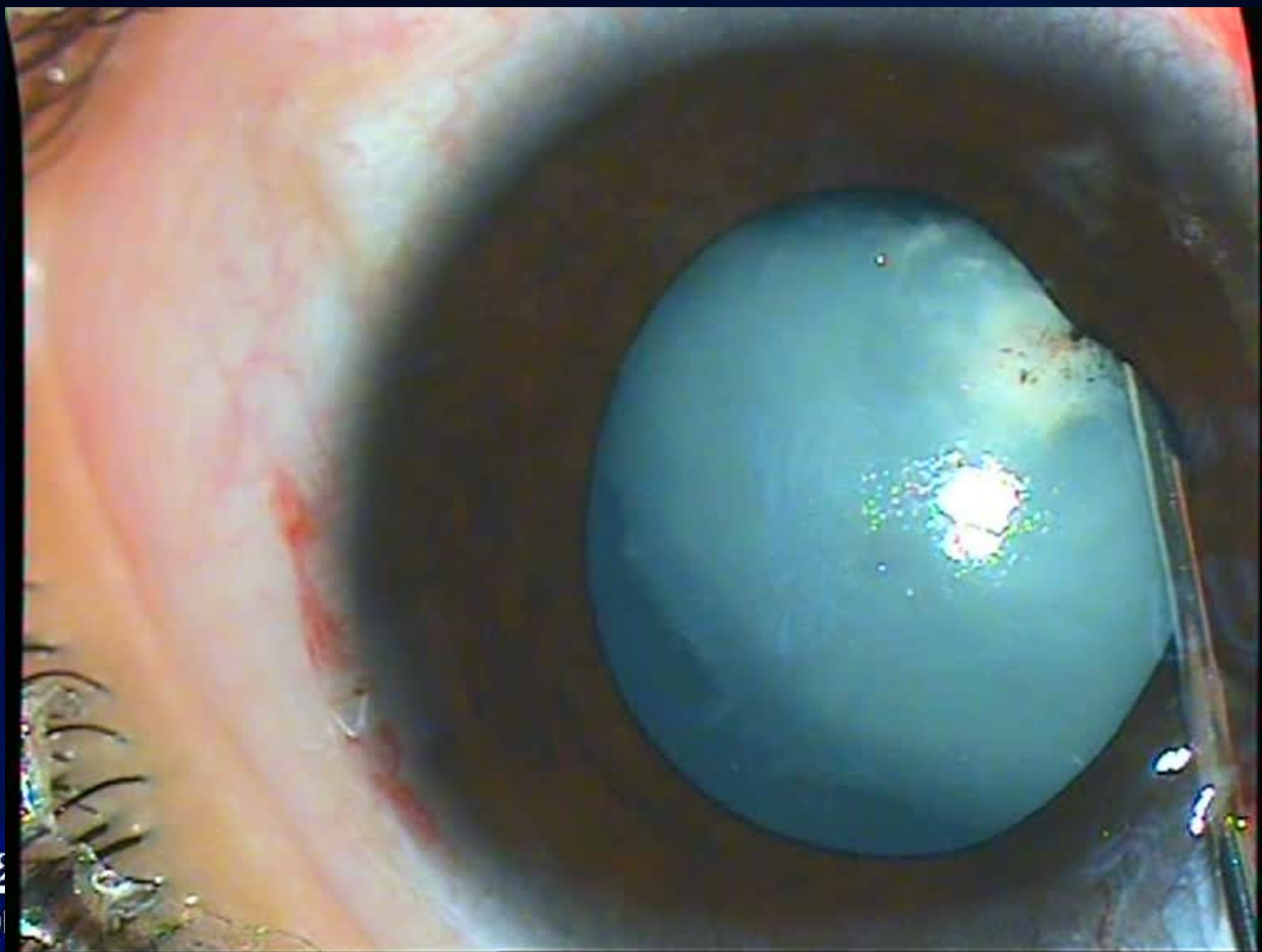

EOS 202
EGYPTIAN O

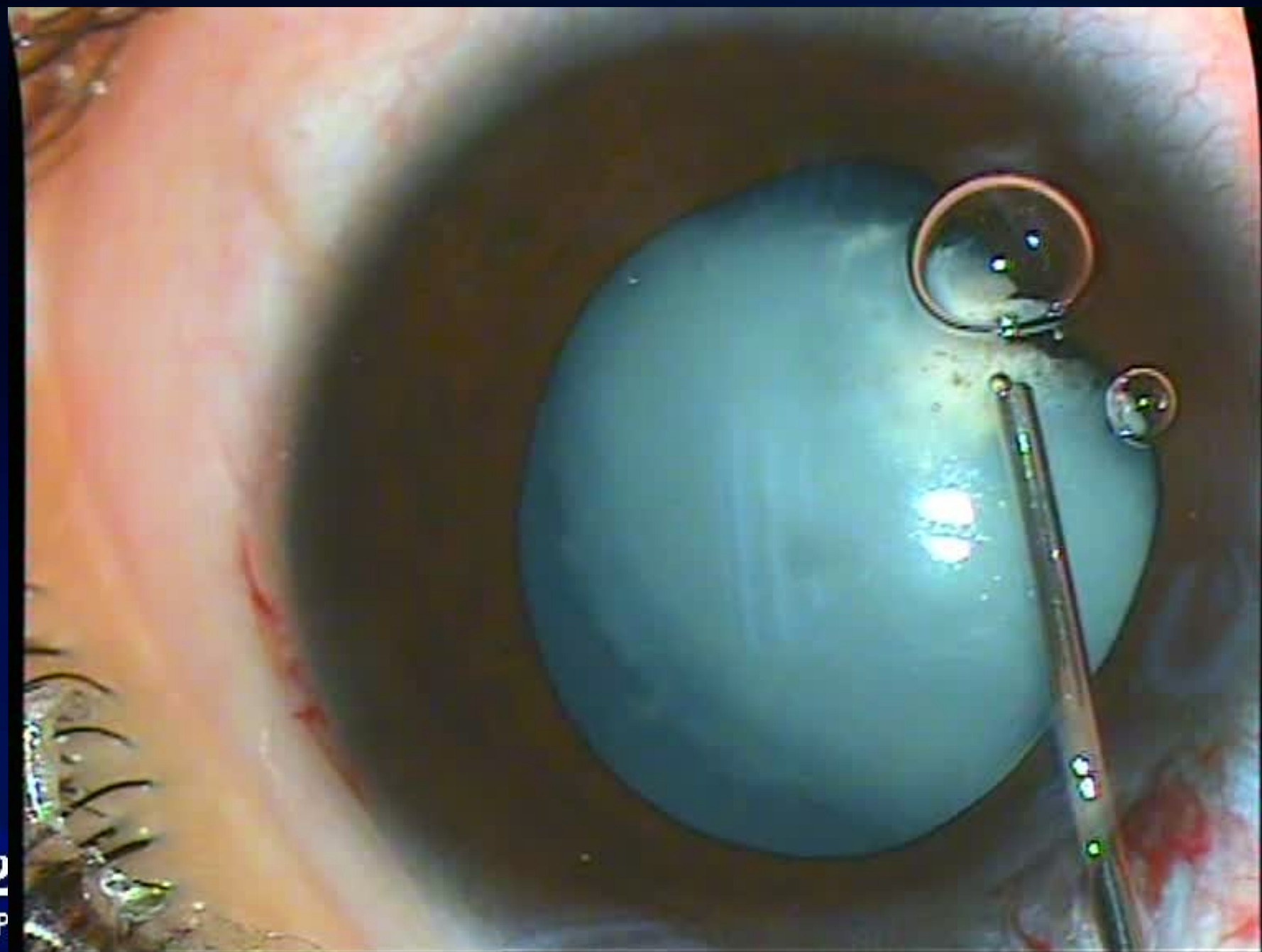

EOS 202
EGYPTIAN OP



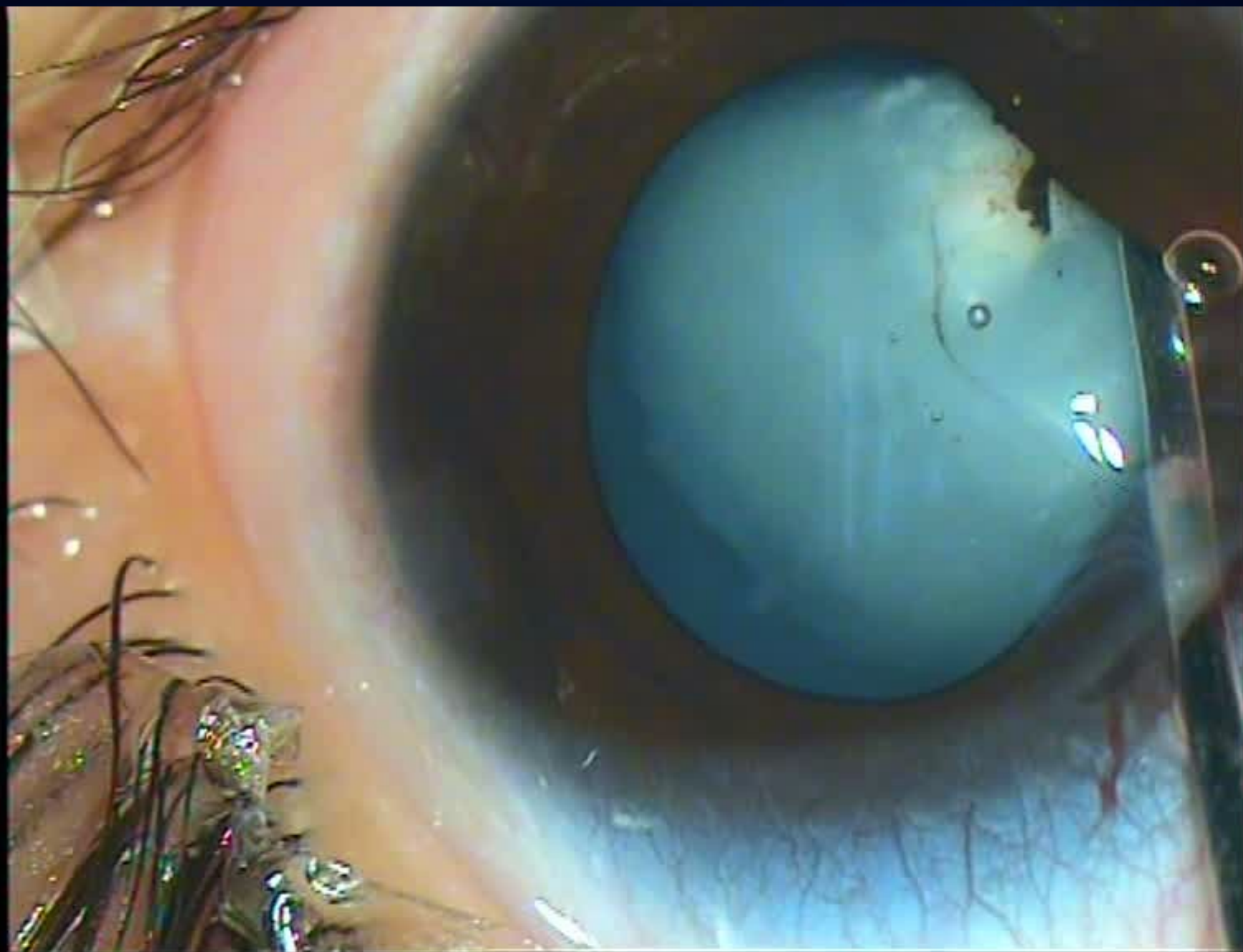

EOS 202
EGYPTIAN OP

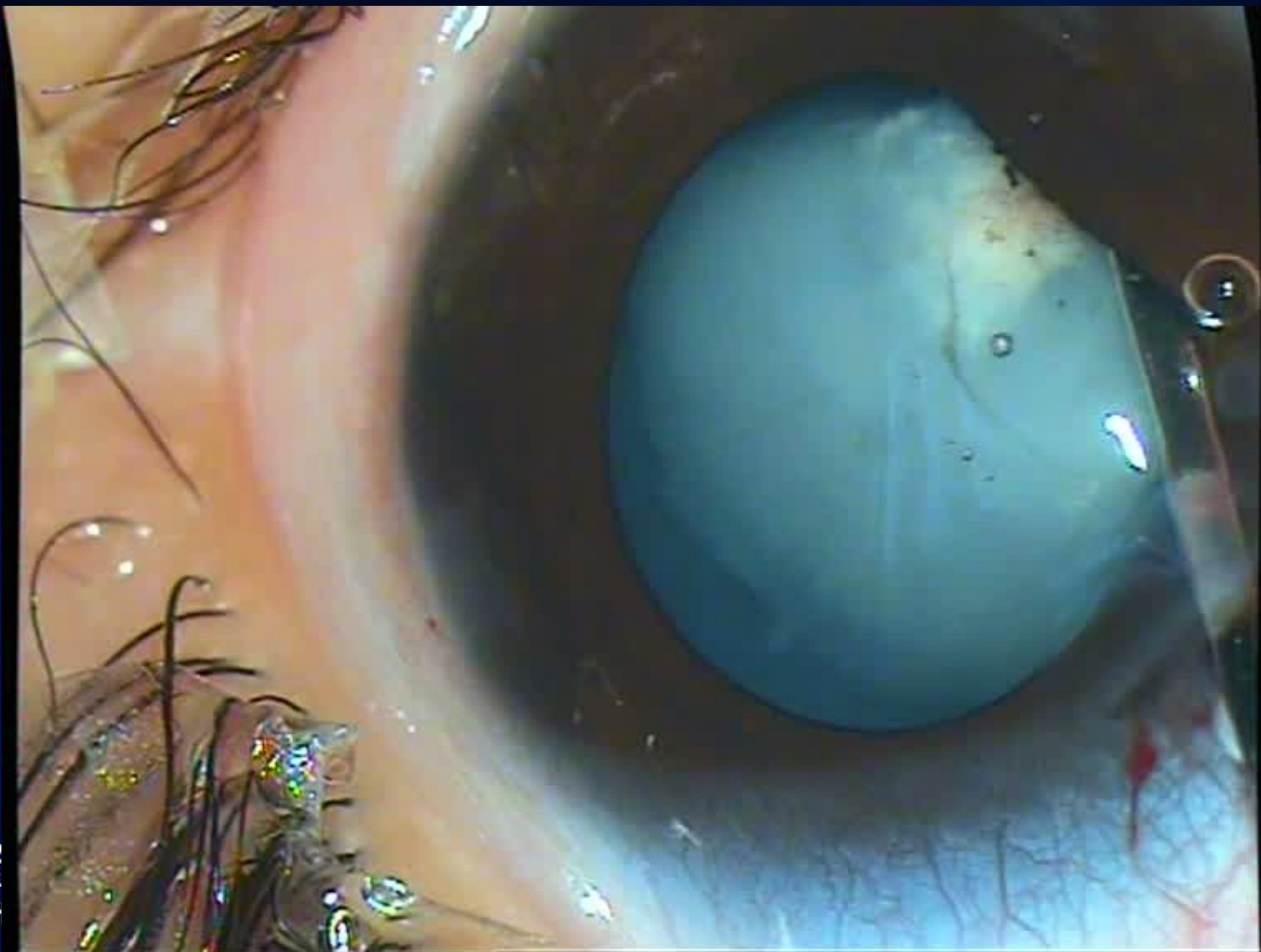

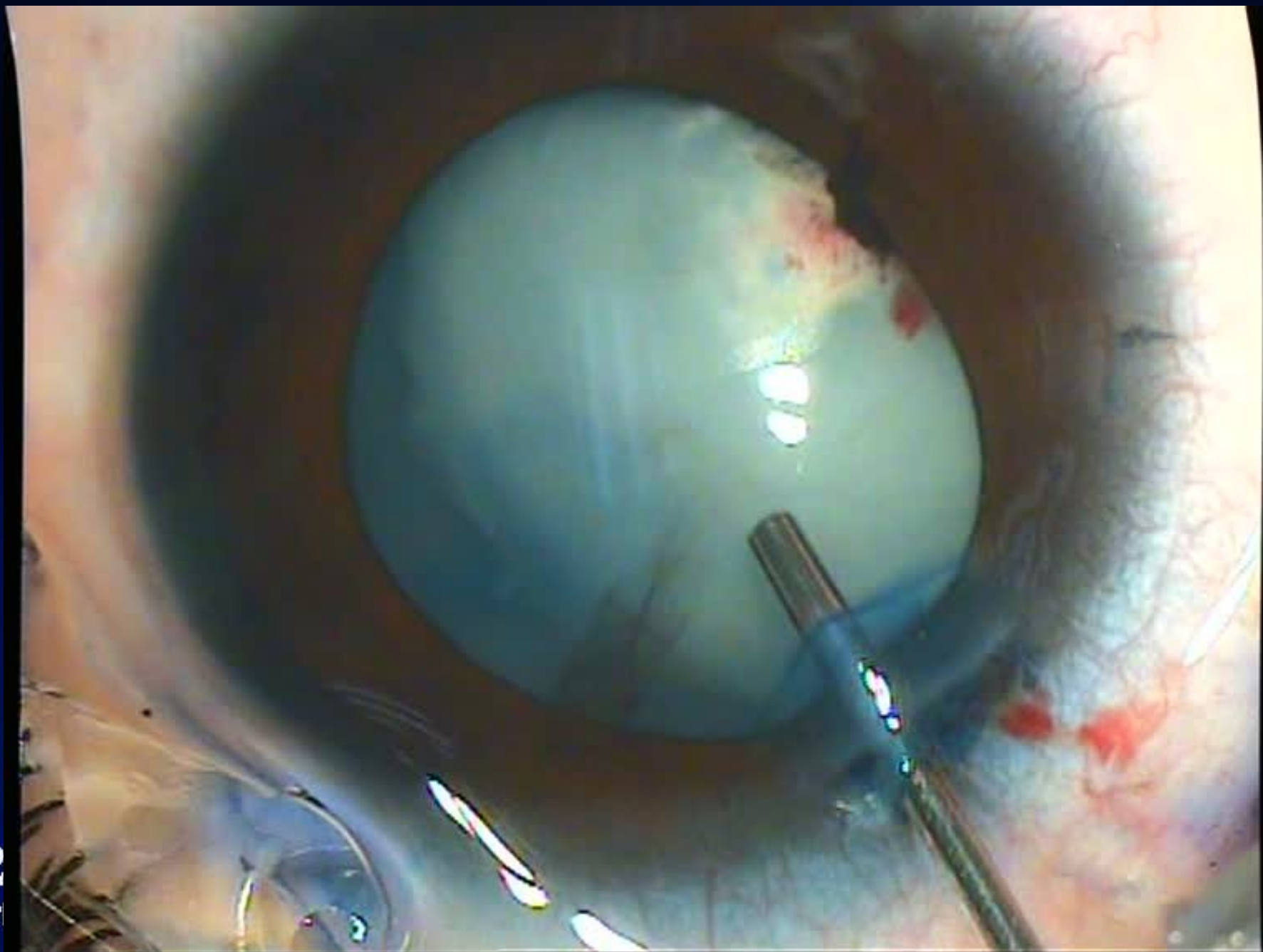

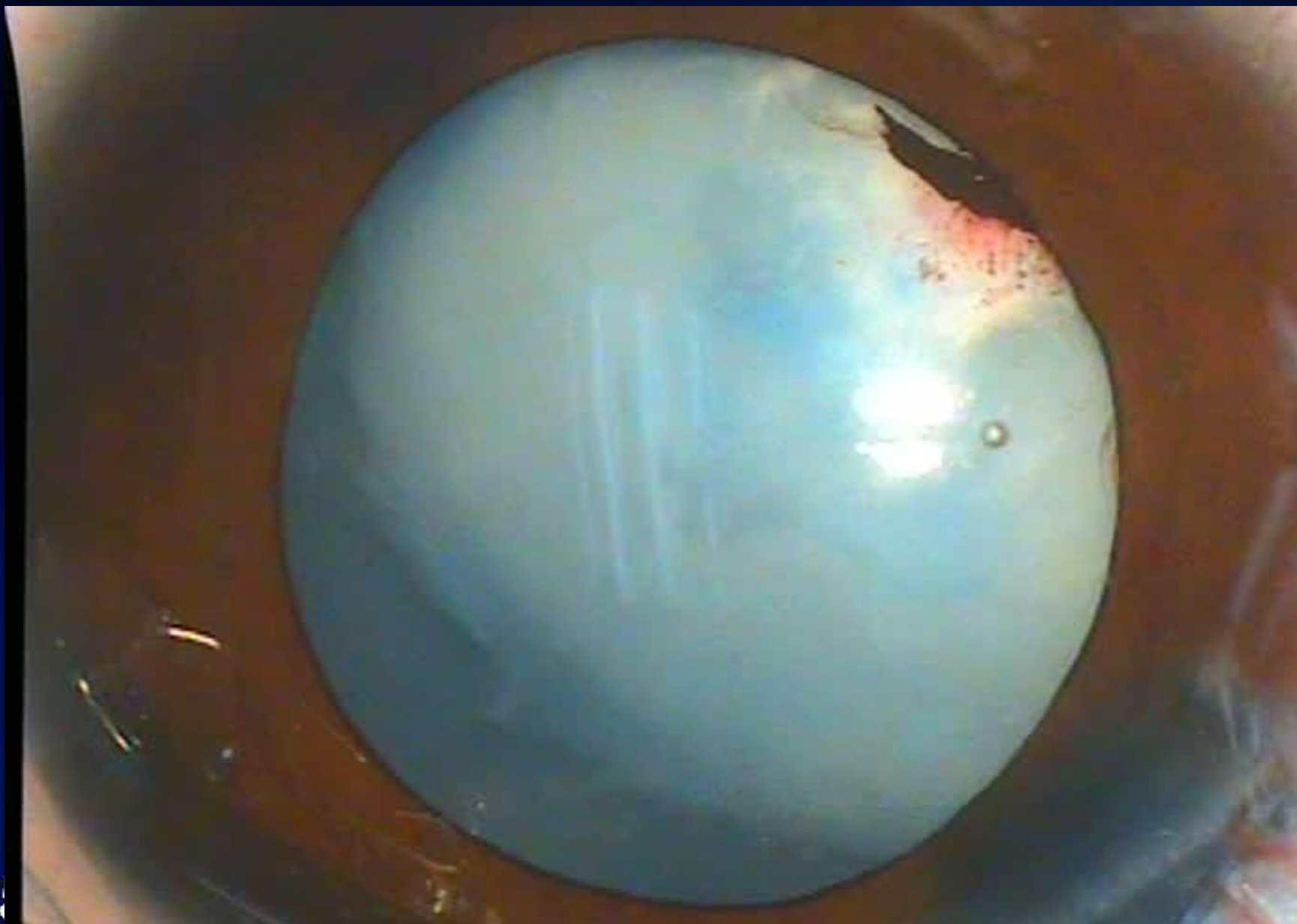

EOS 2024

EGYPTIAN OPHTHALMOLOGICAL SOCIETY



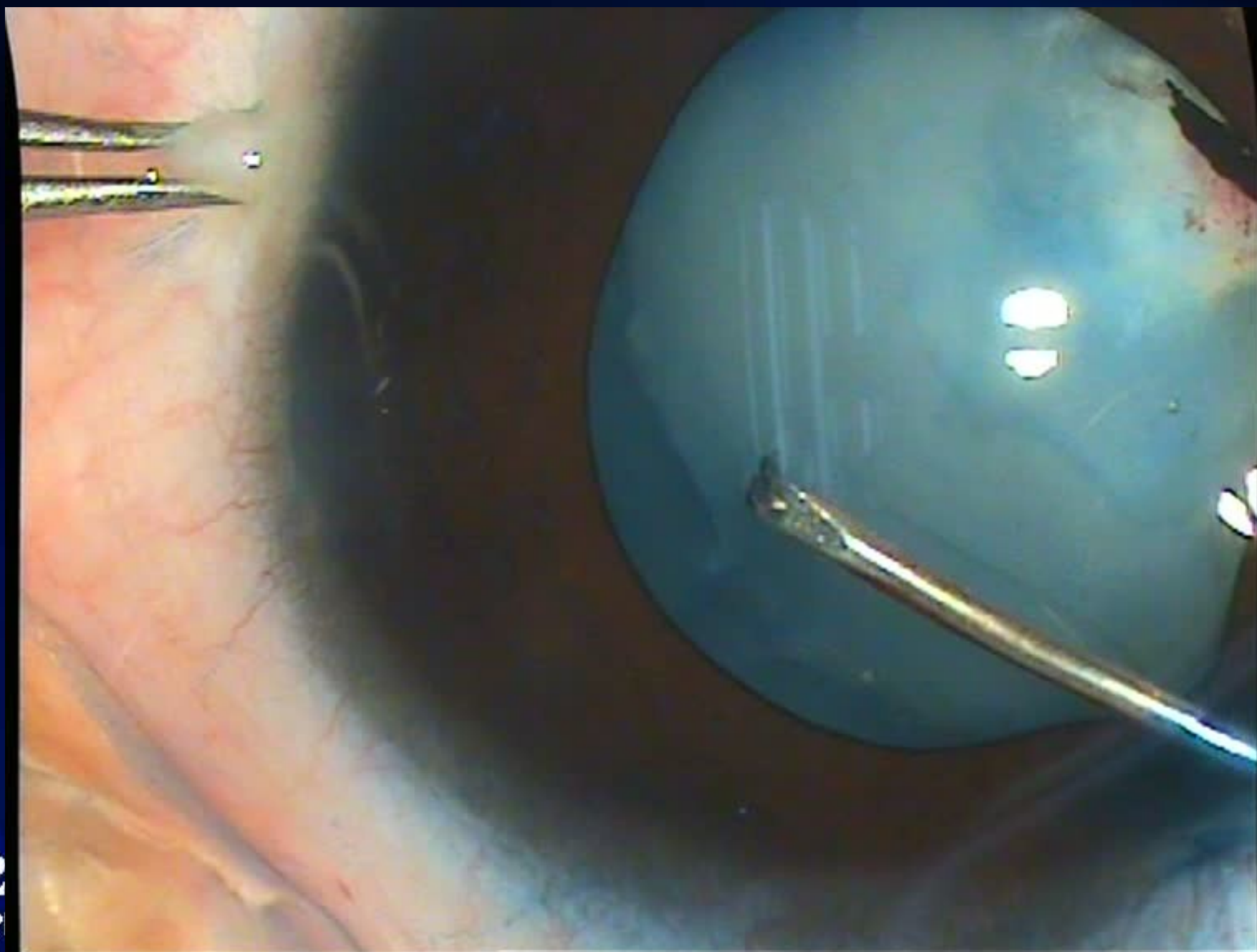

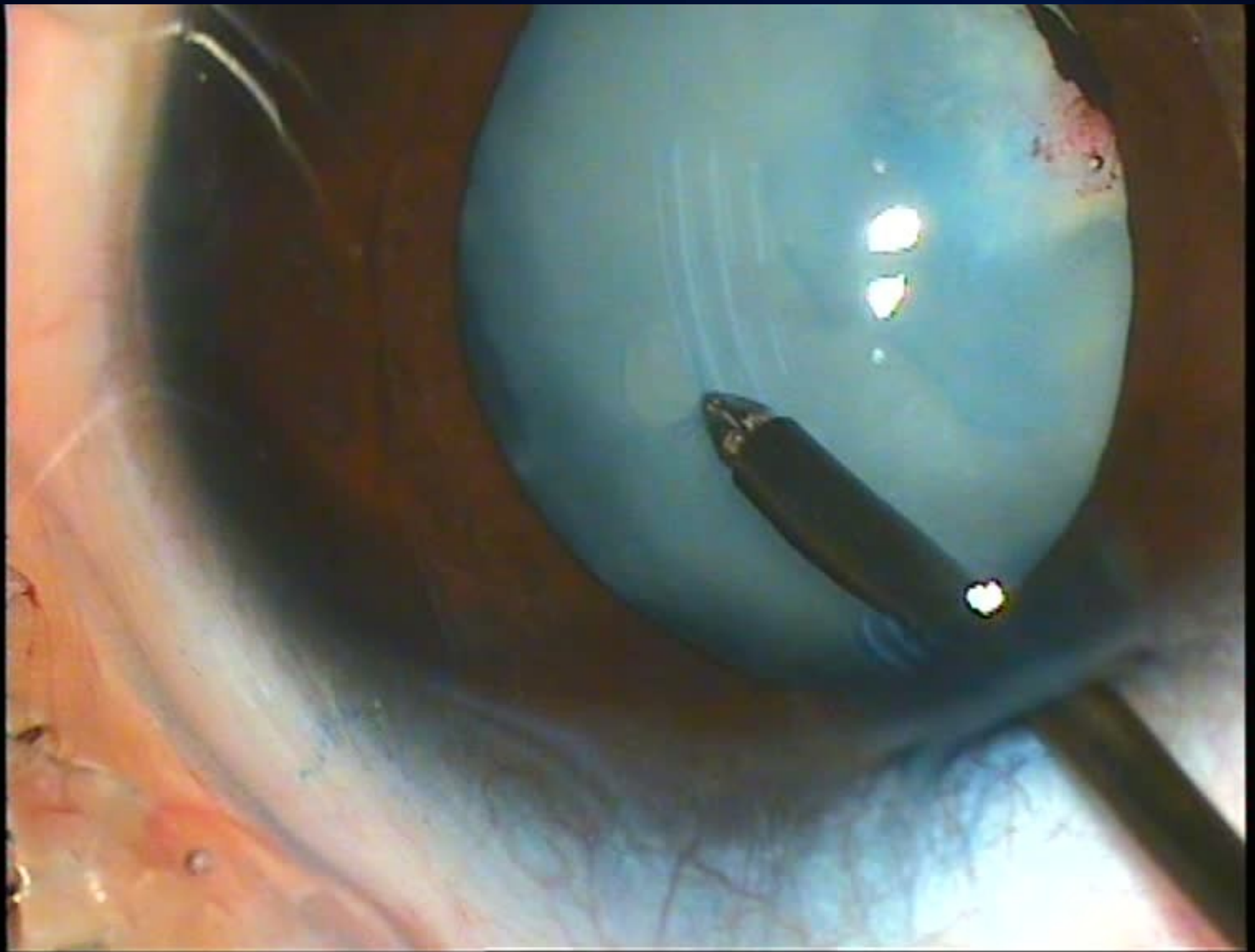

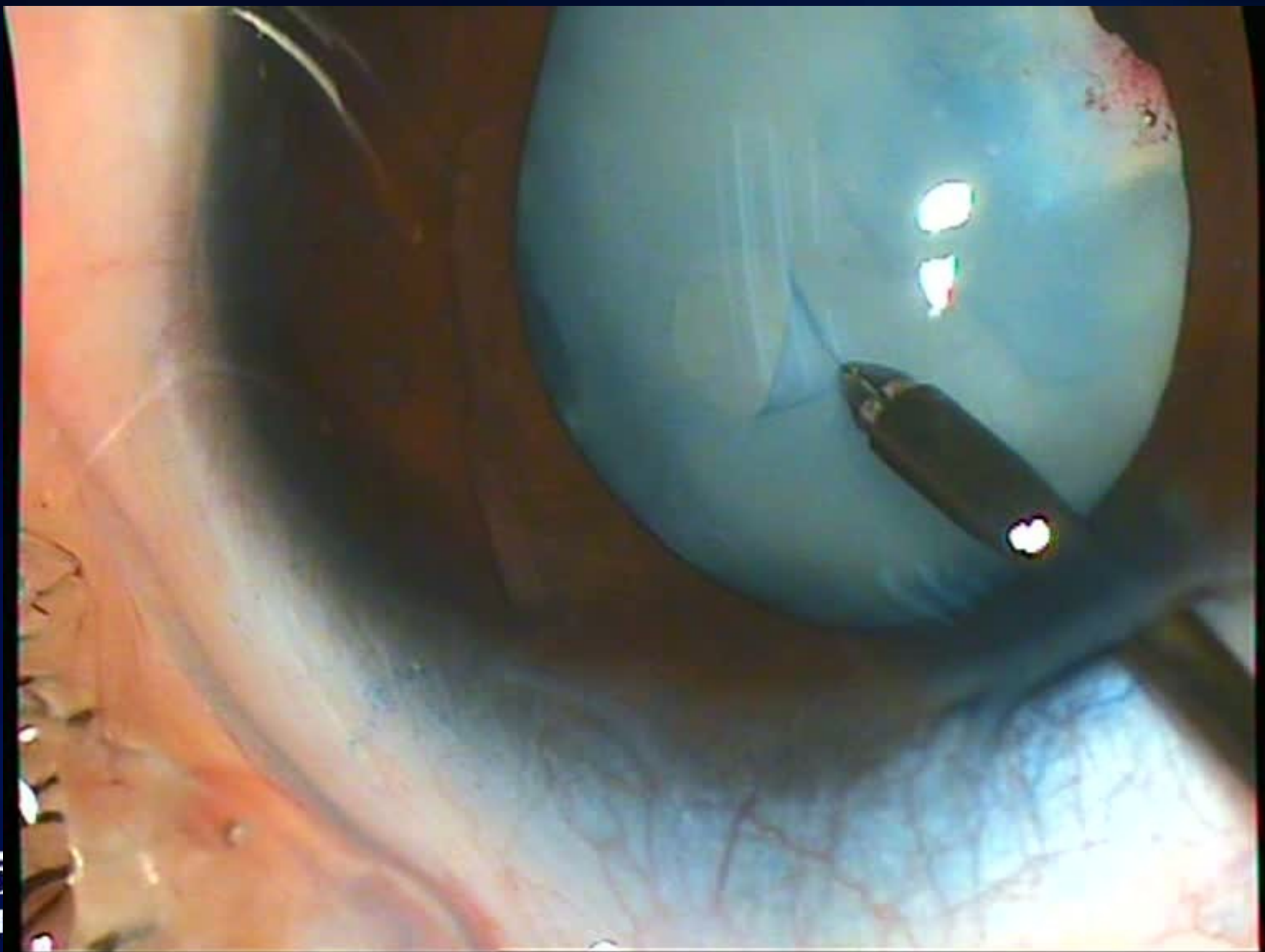

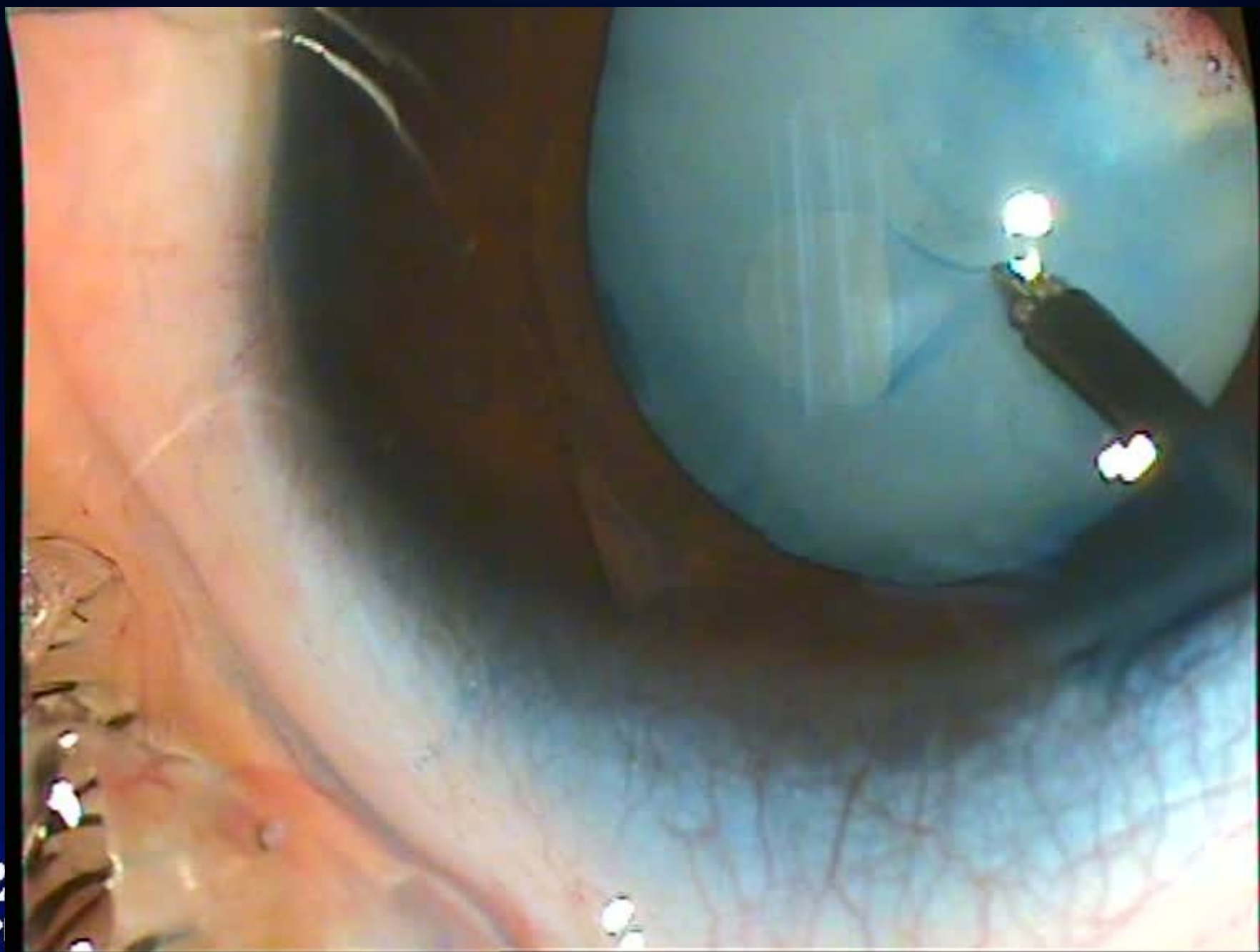

EOS 202
EGYPTIAN OP

EOS 202
EGYPTIAN OP



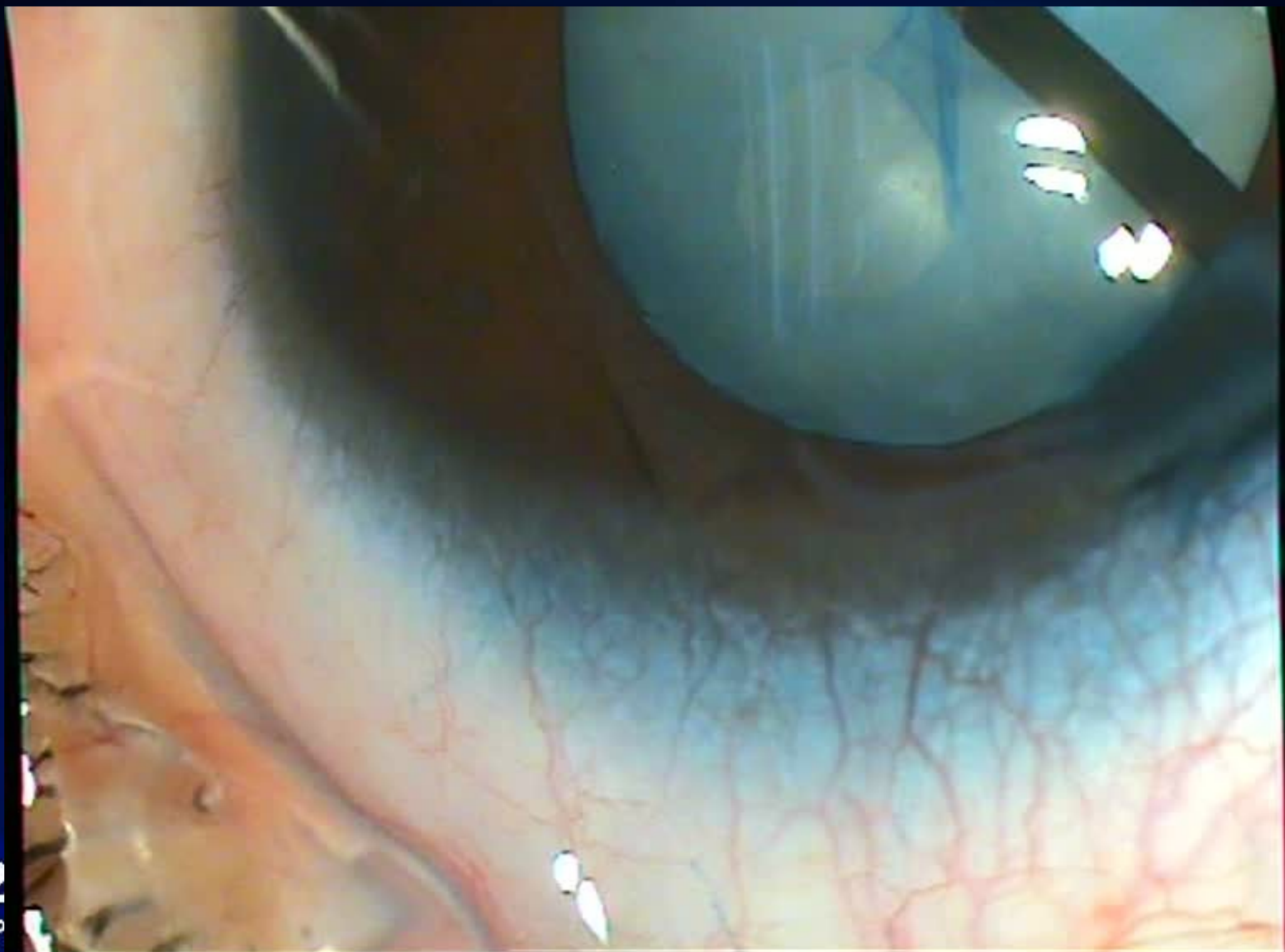

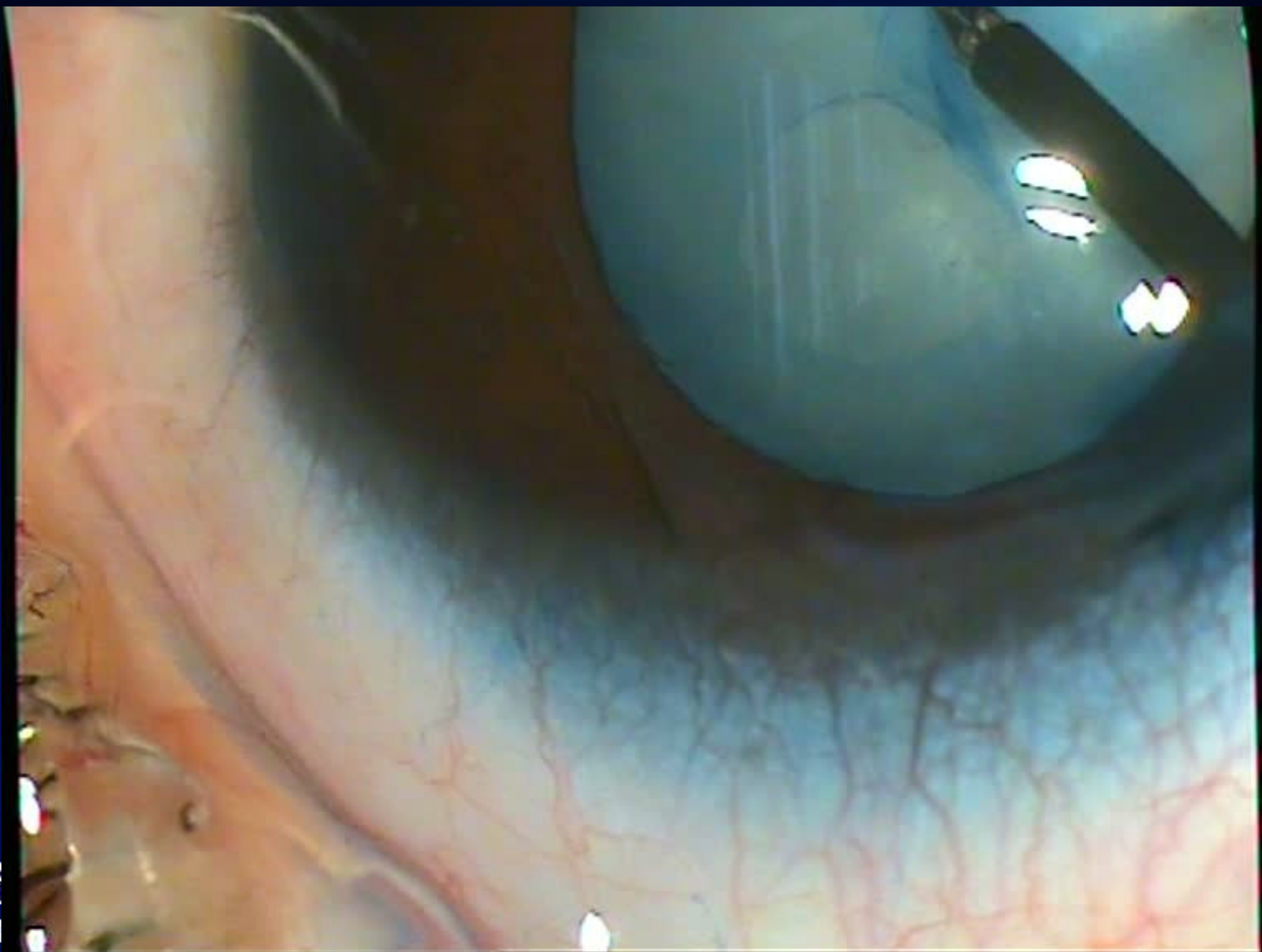

EOS 202
EGYPTIAN OP

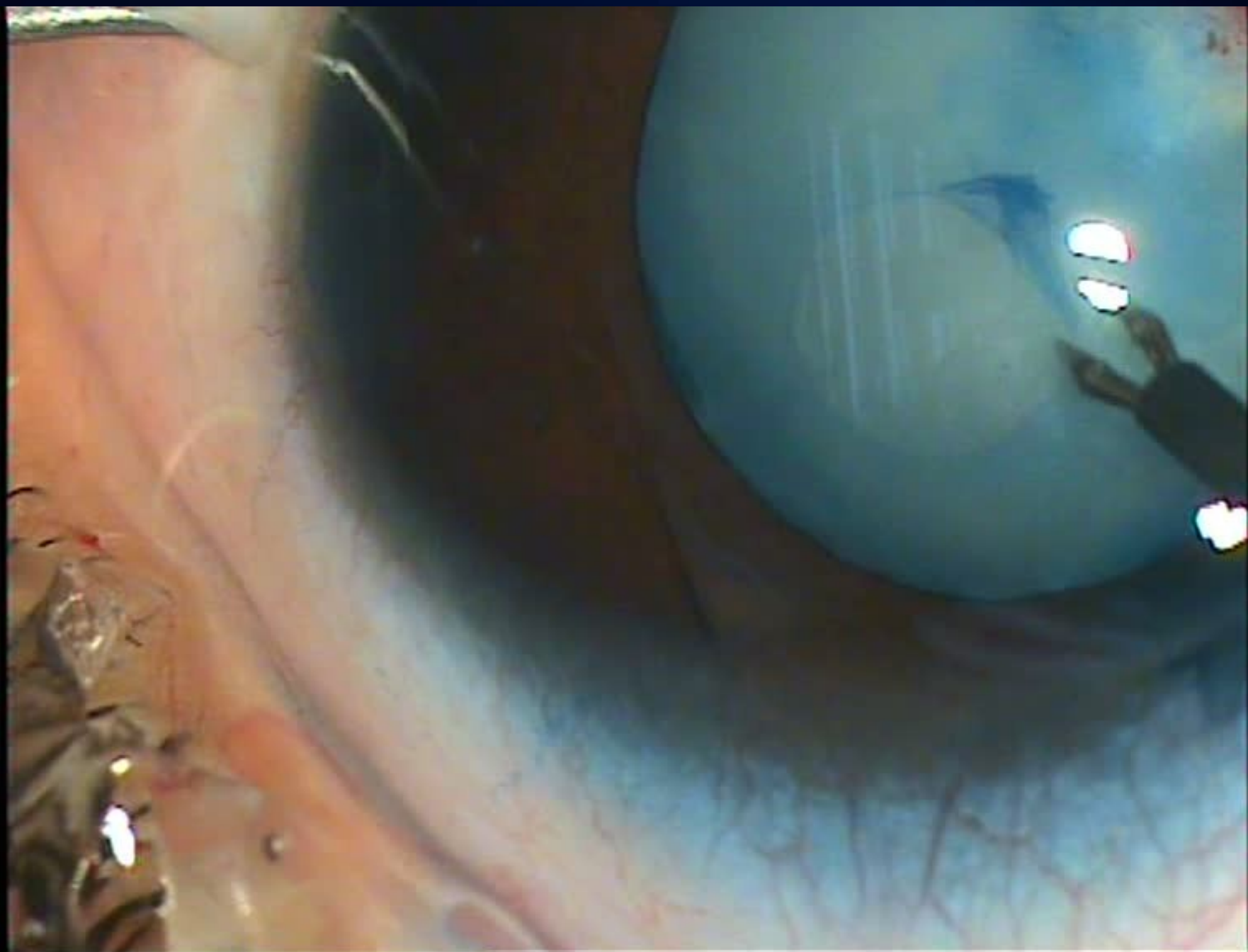

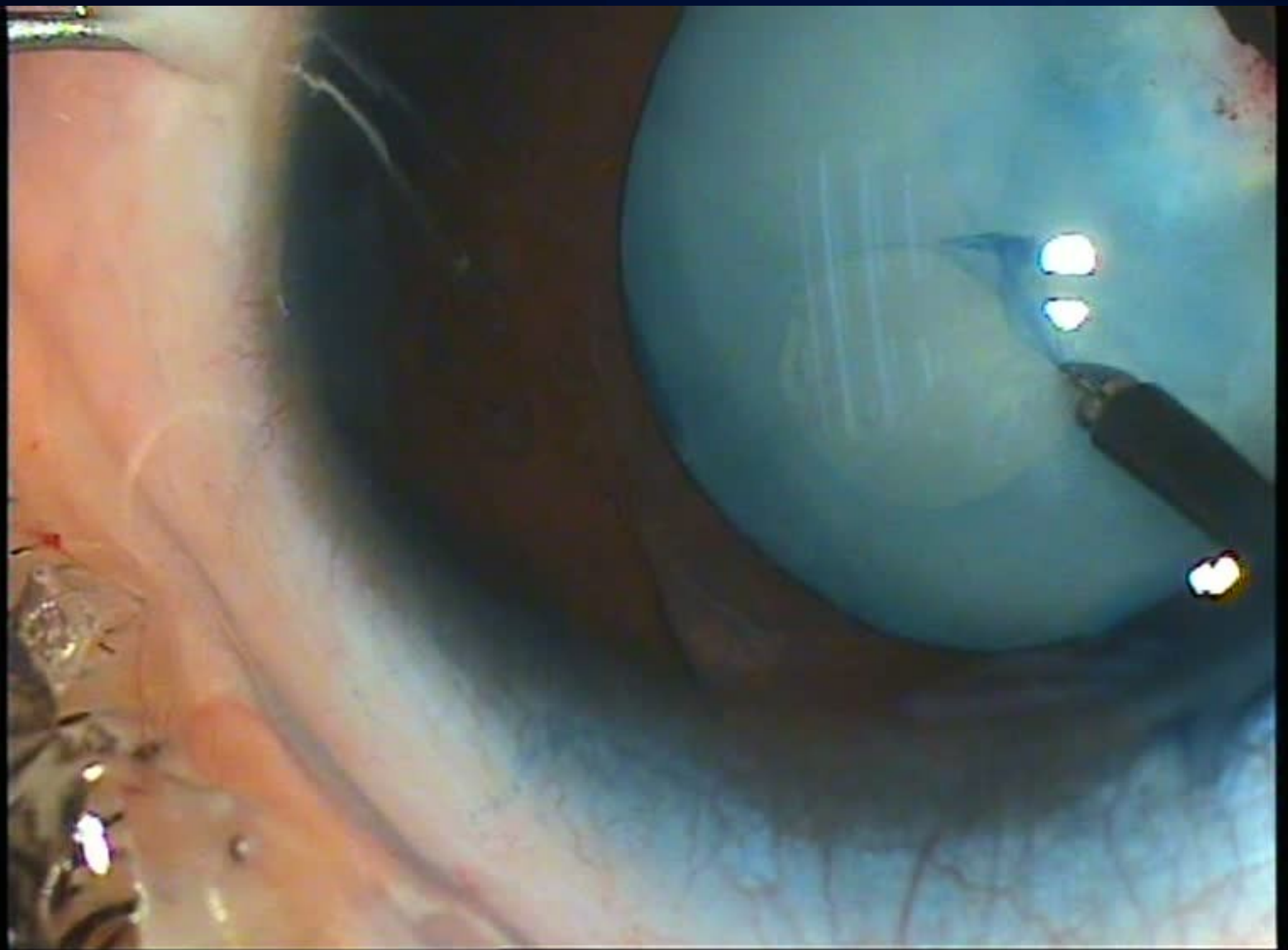

EOS 202
EGYPTIAN OP

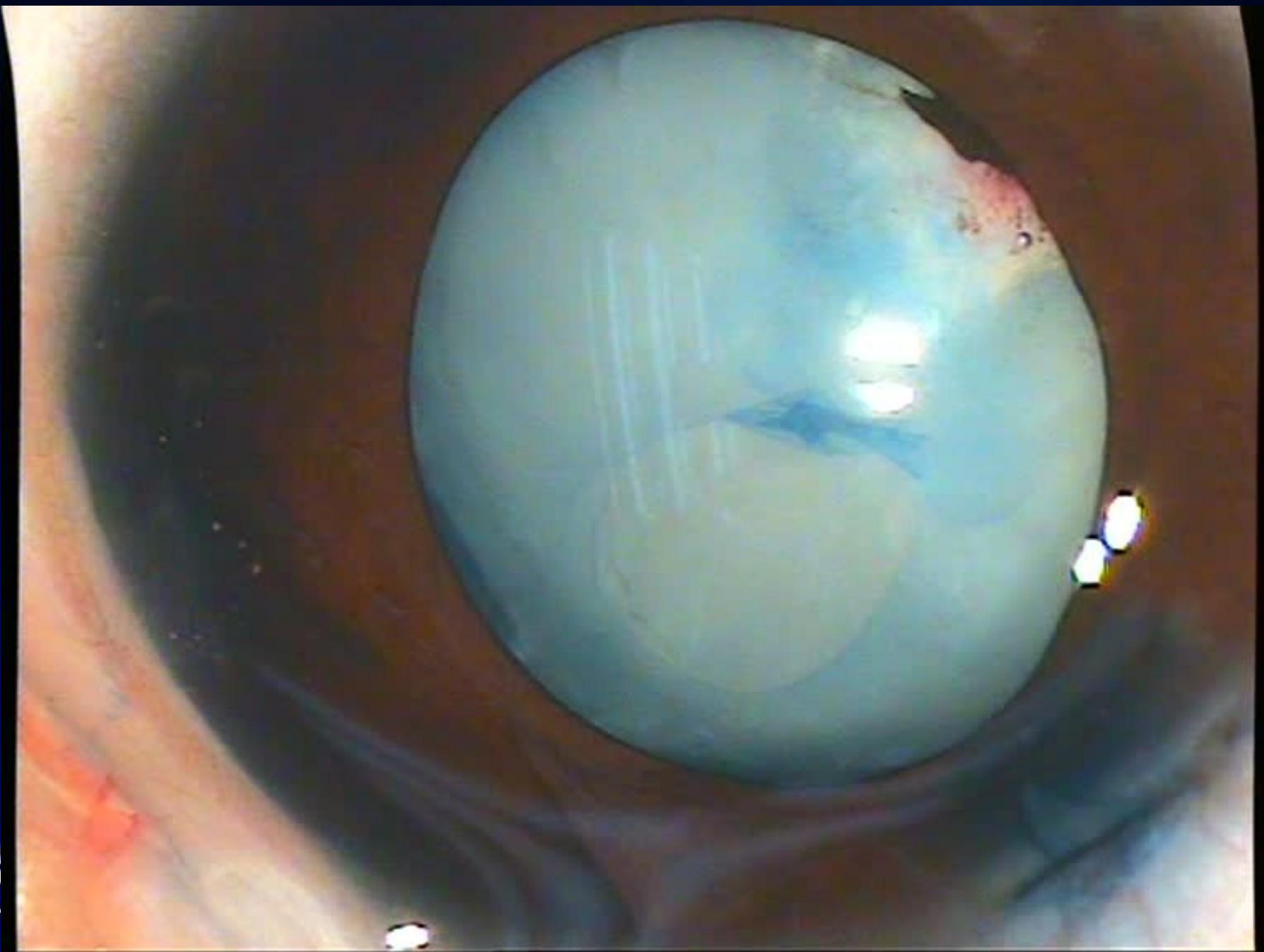

EOS 2024
EGYPTIAN OPTICAL SOCIETY

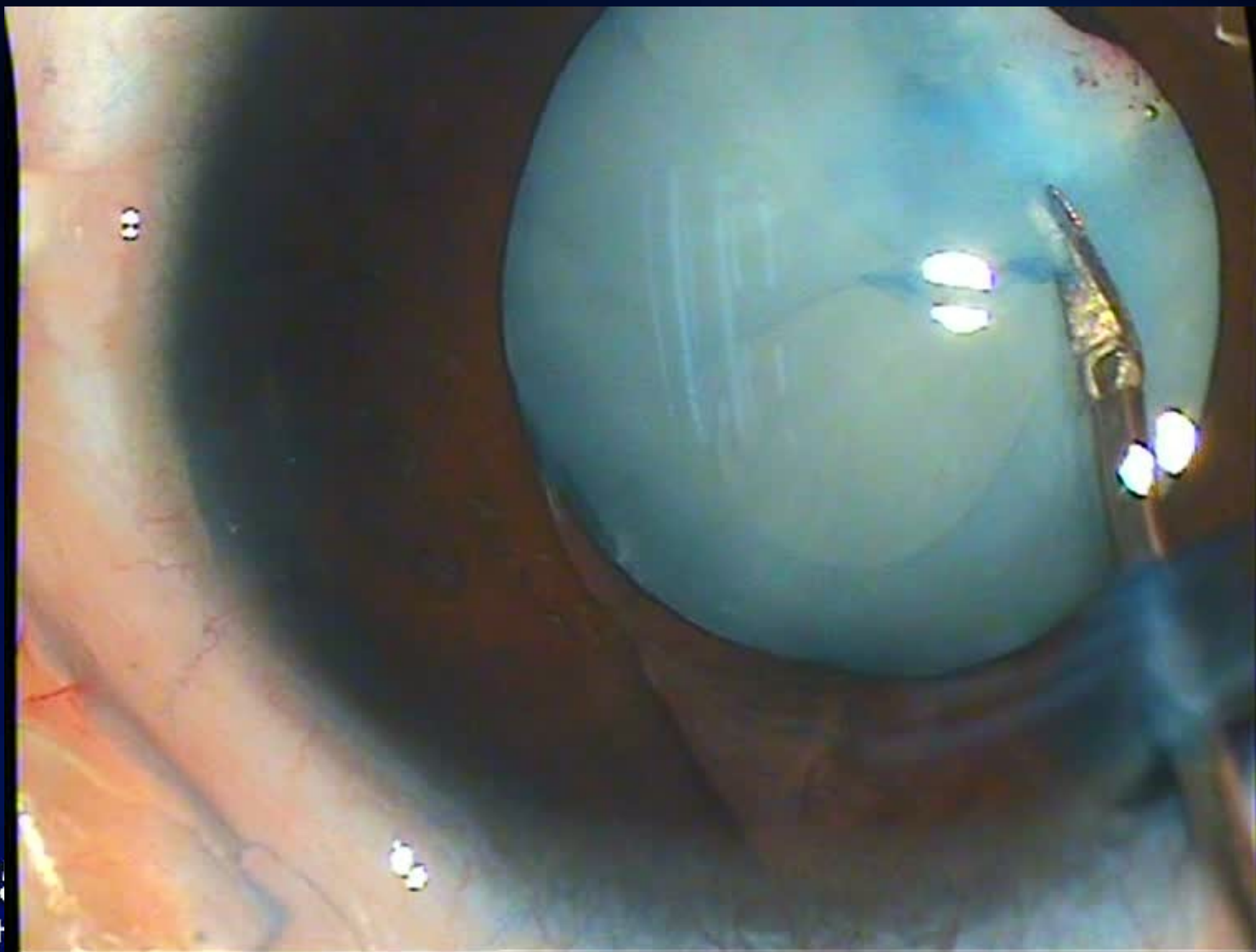

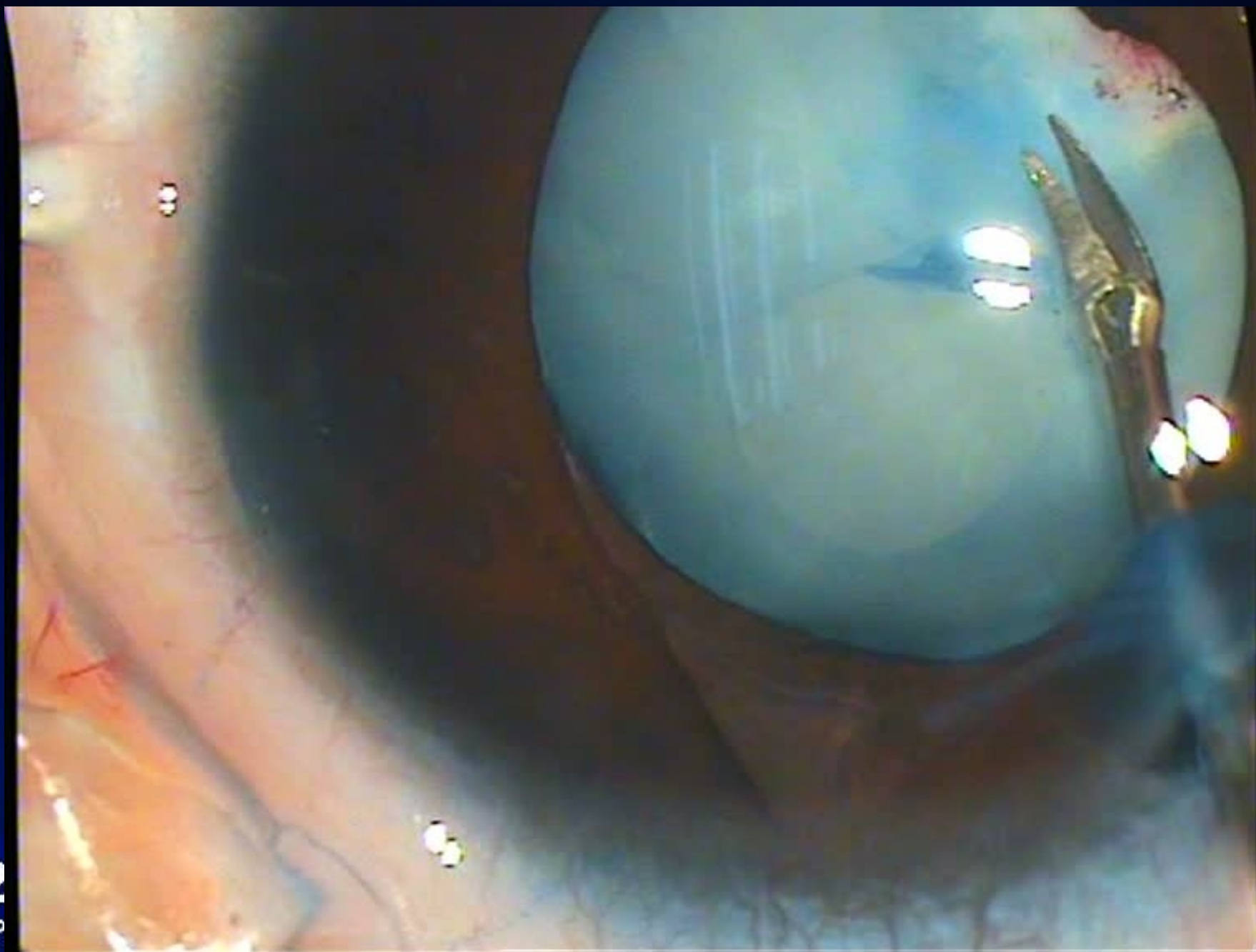

EOS 202
EGYPTIAN OP



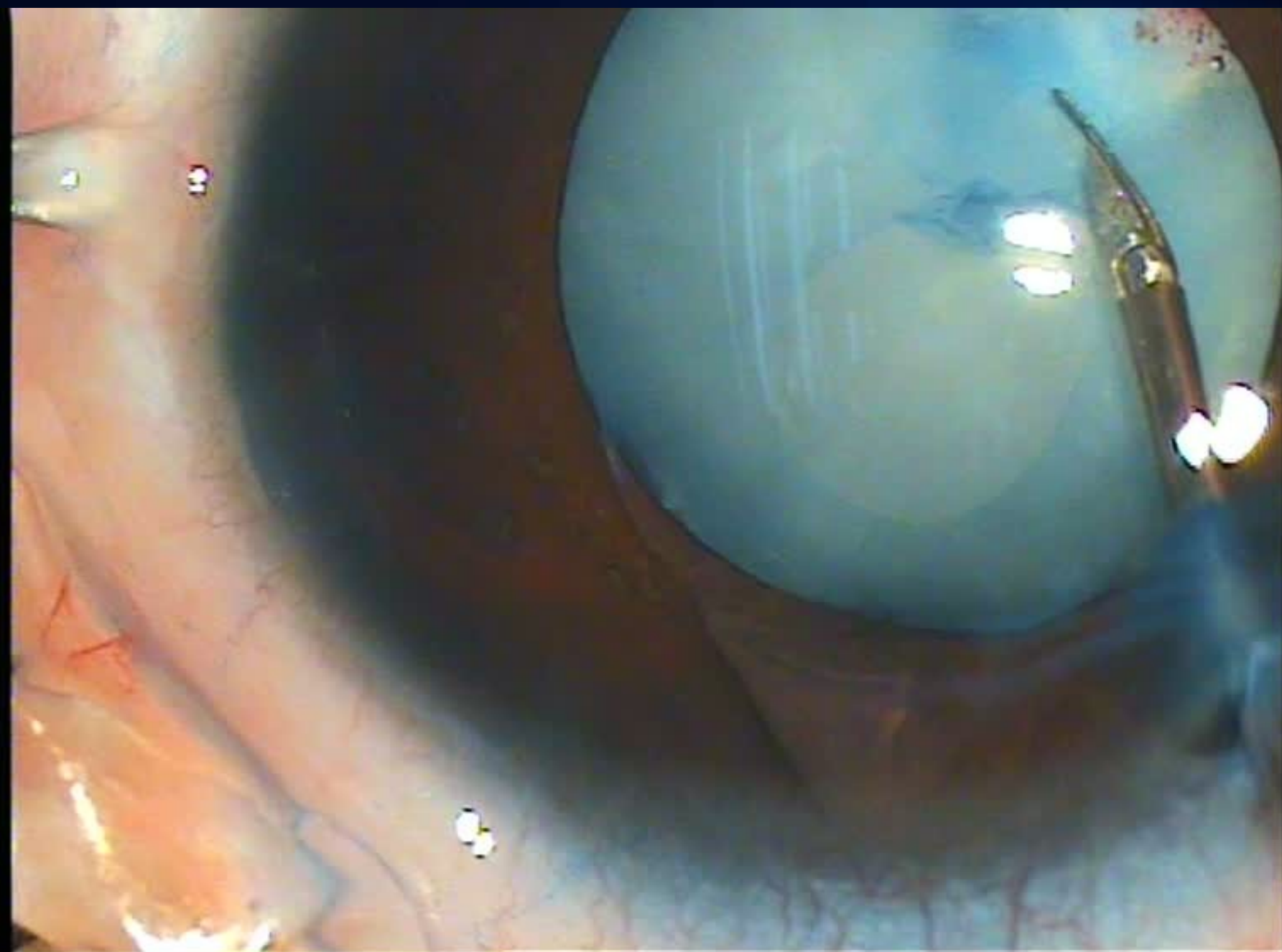

EOS 202
EGYPTIAN O



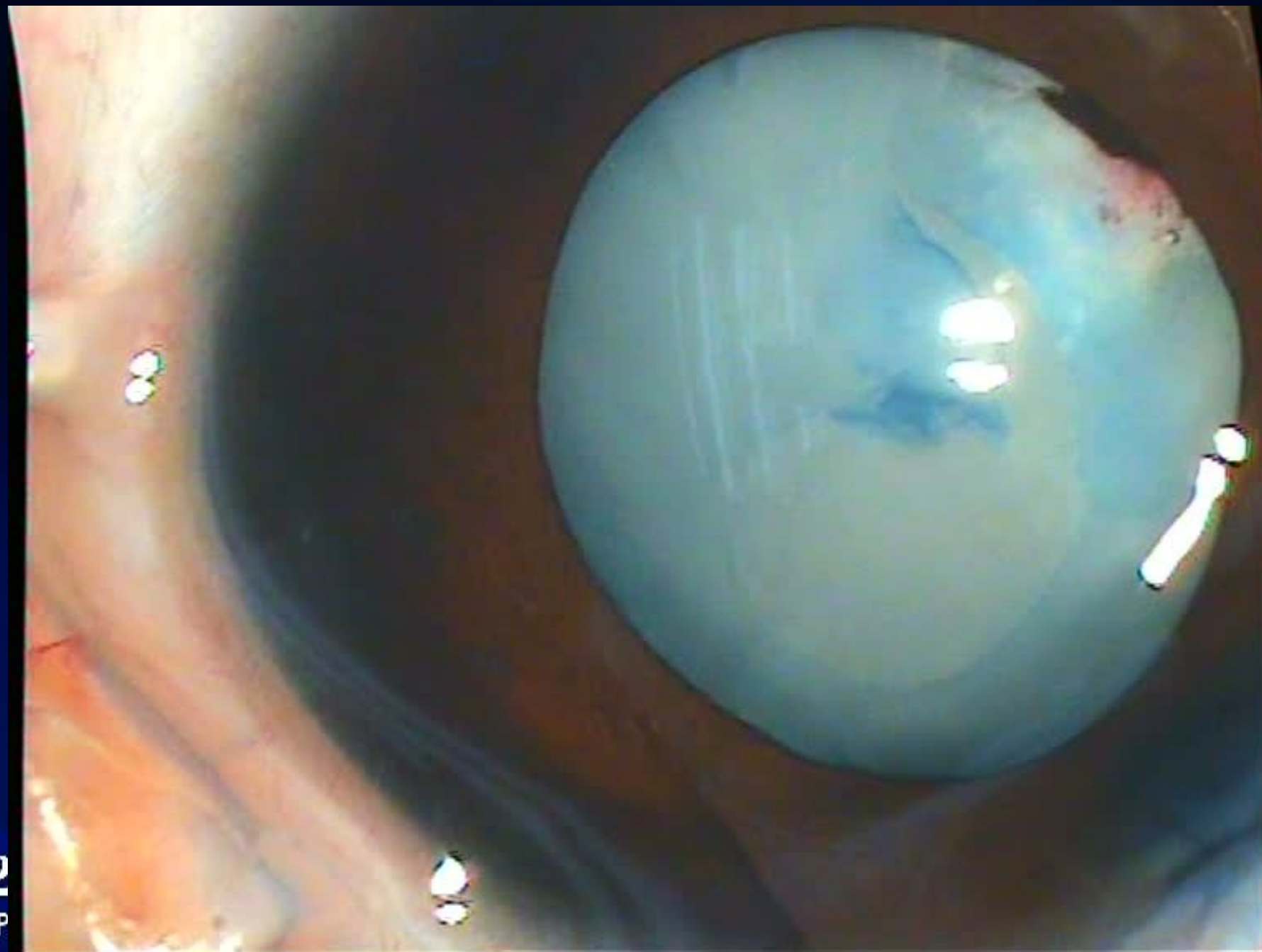

EOS 202
EGYPTIAN OP

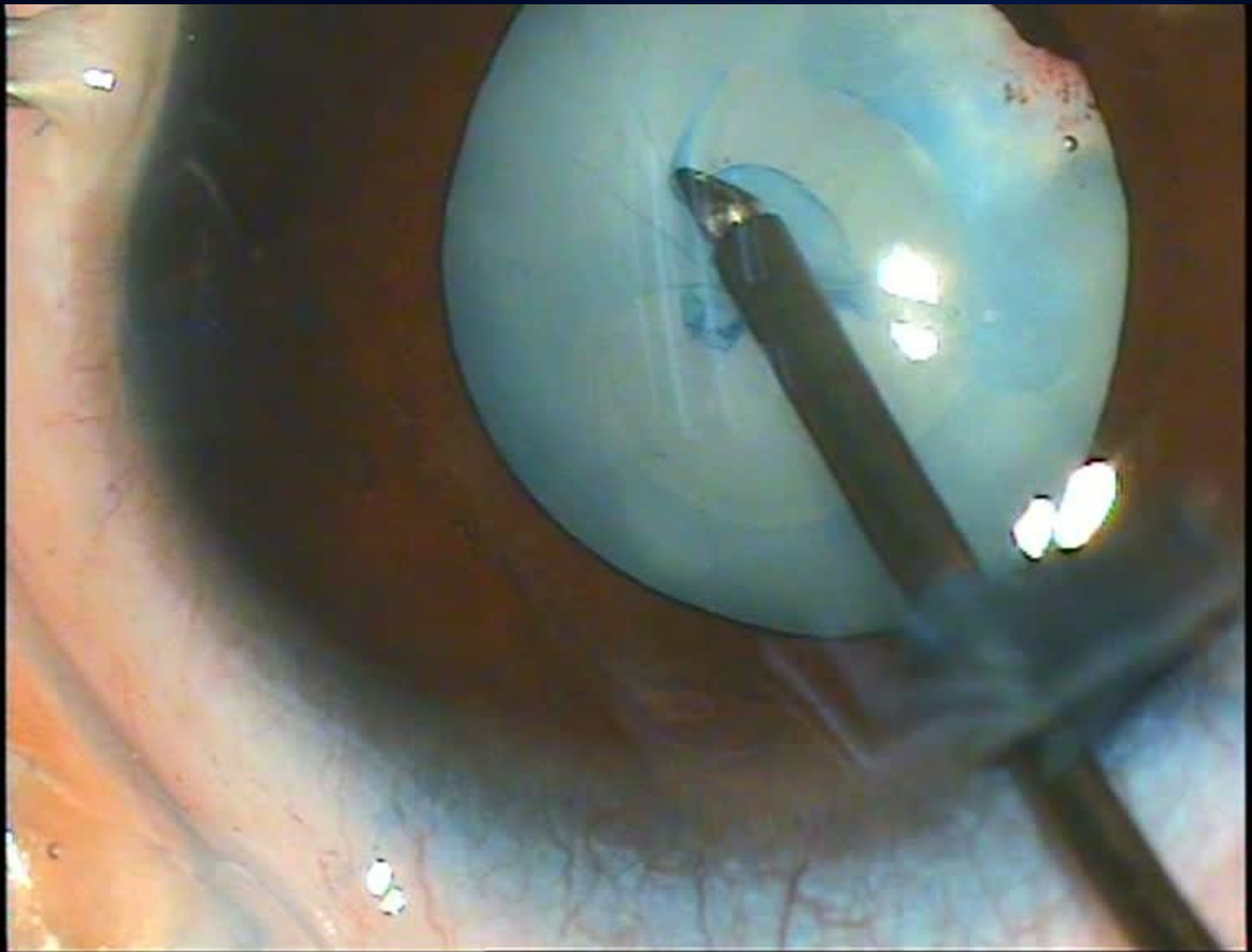

EOS 202
EGYPTIAN OP



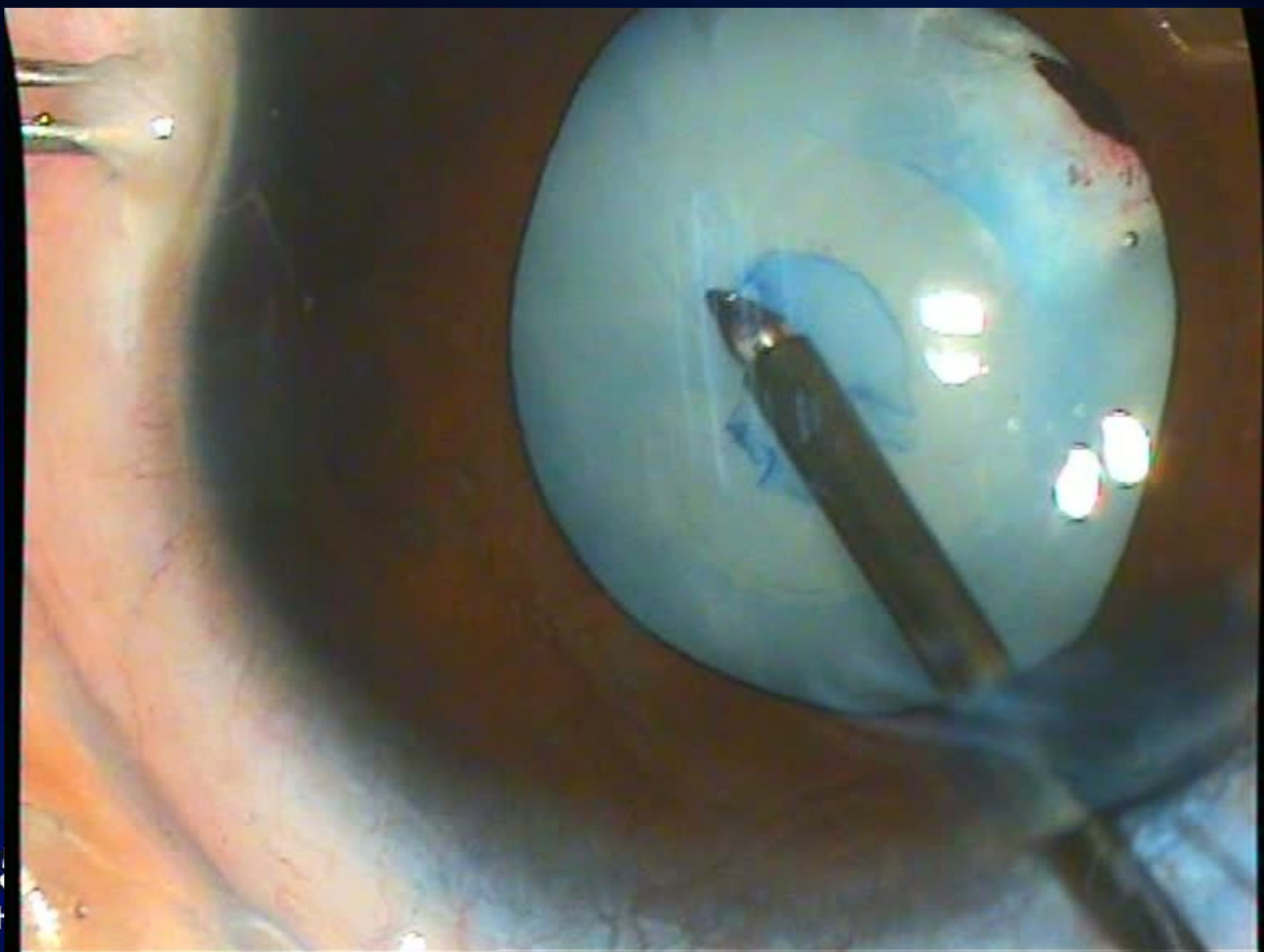

EOS 2024
EGYPTIAN OPH



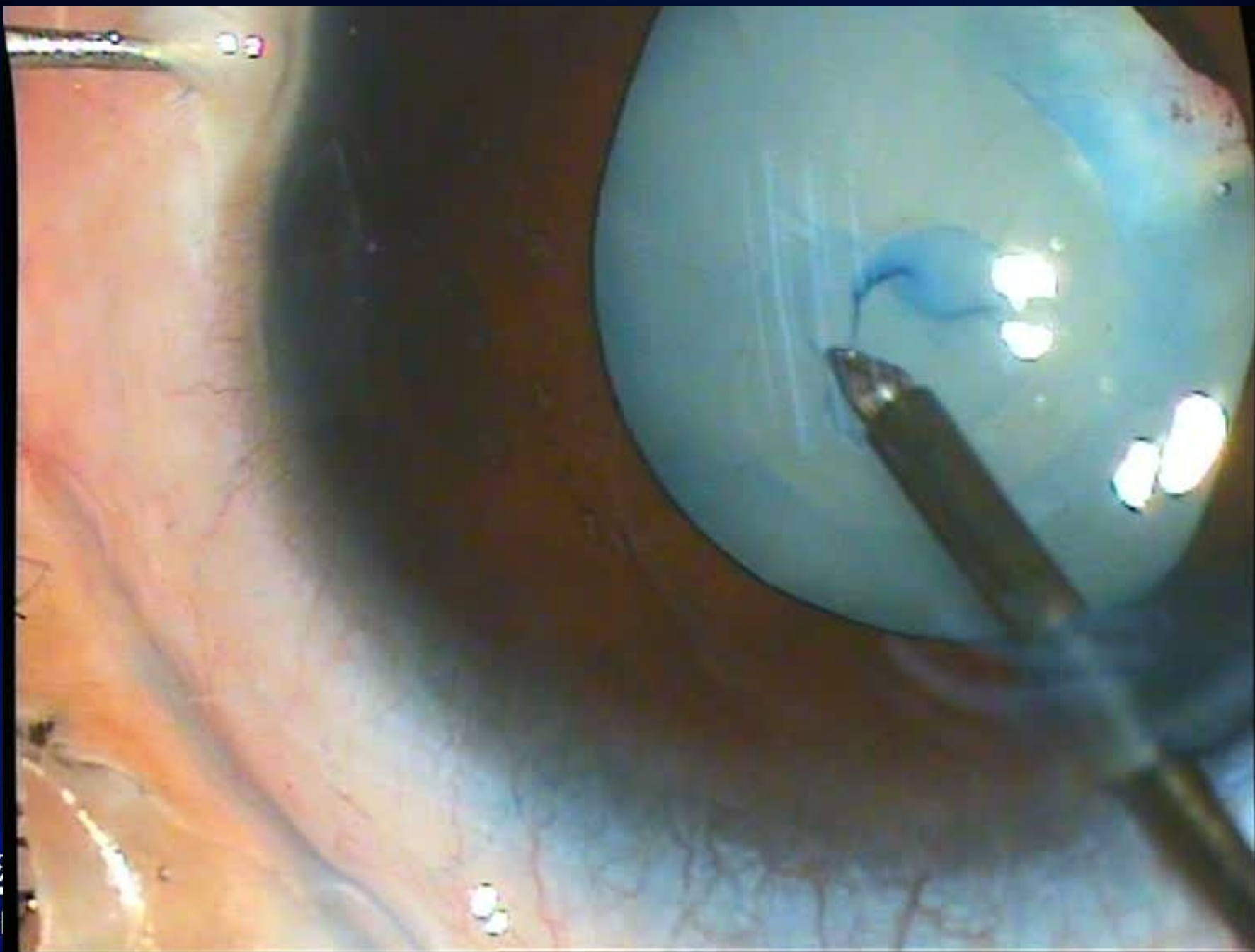

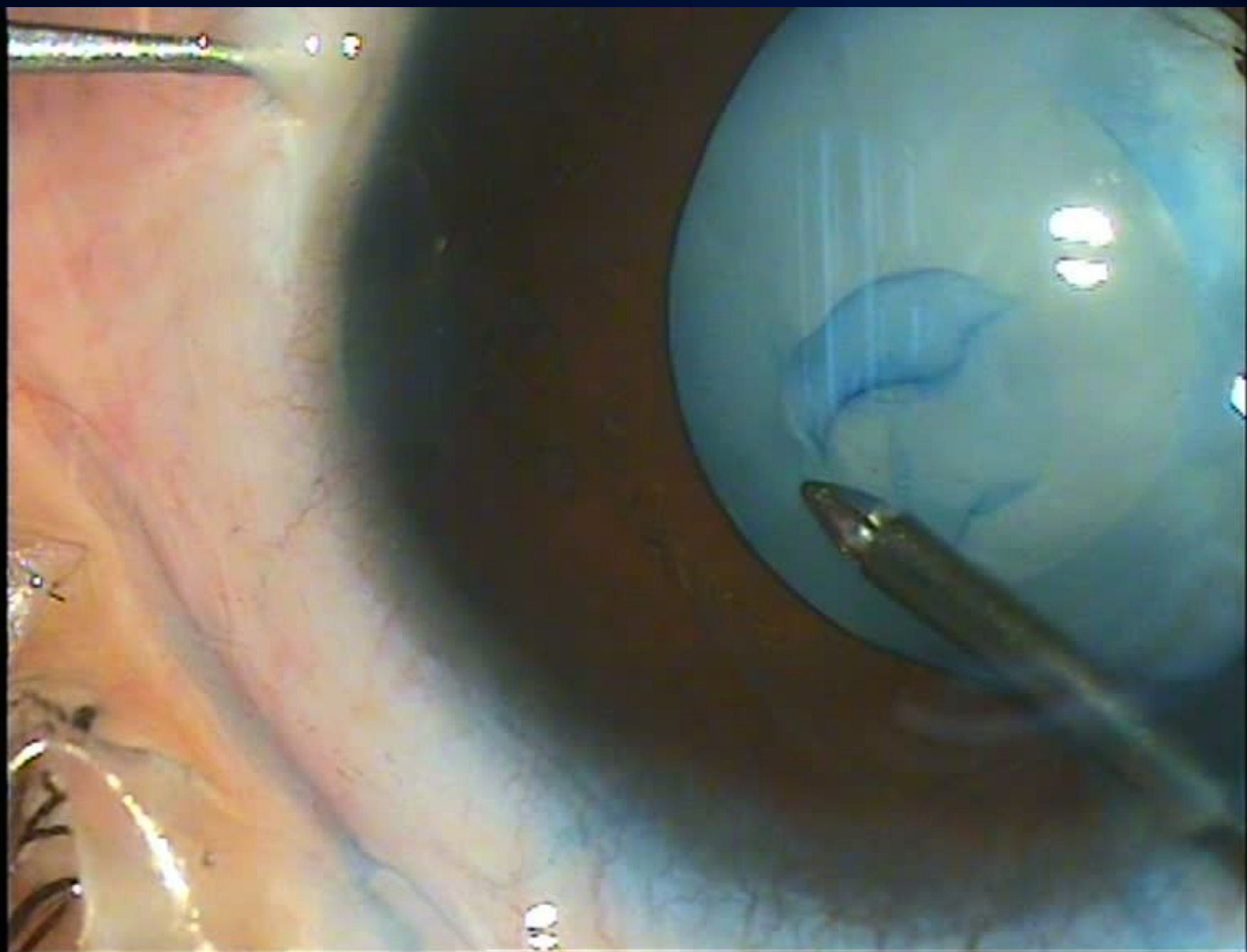

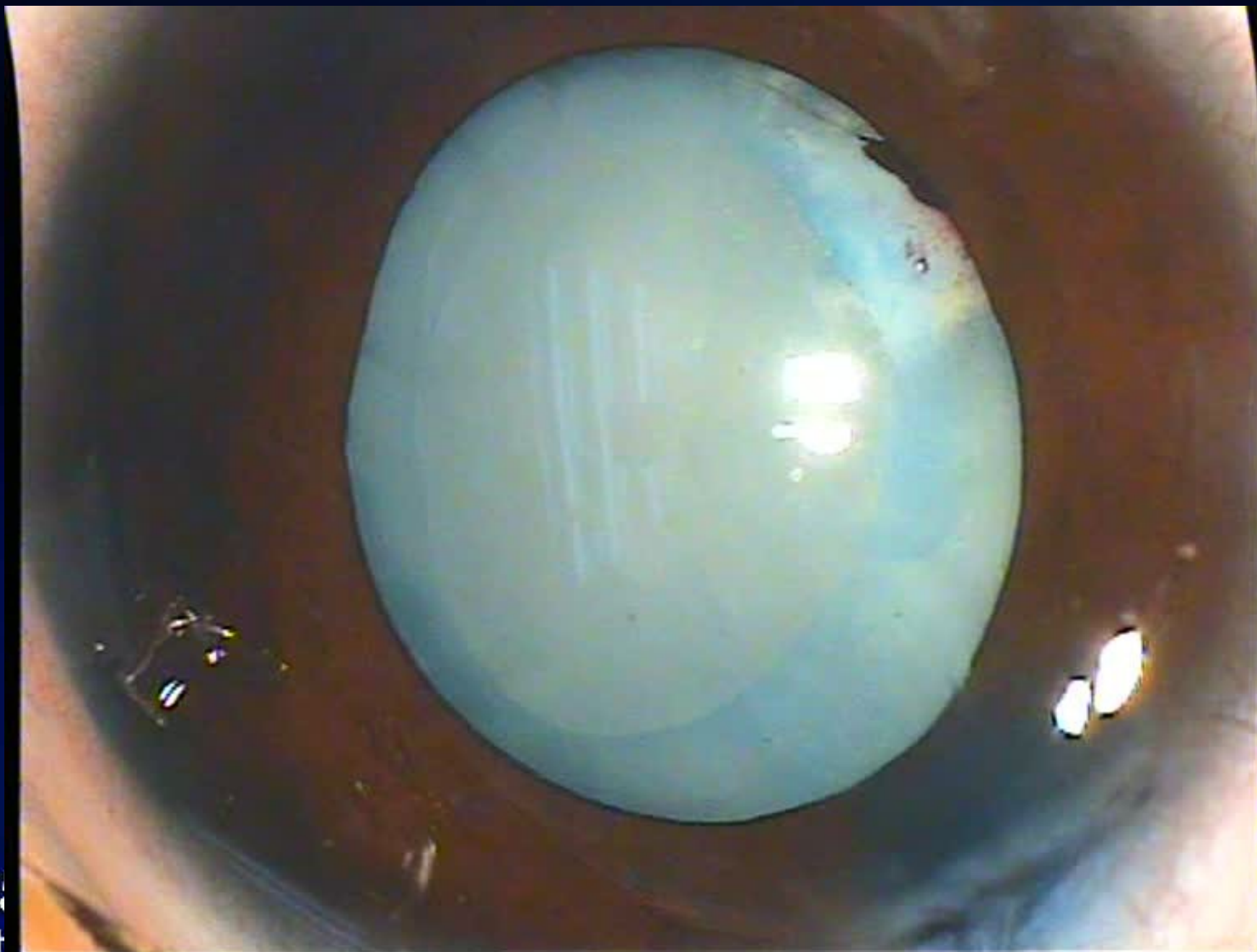

EOS 2024
EGYPTIAN OPTICIAN

EOS 2025
EGYPTIAN OPH

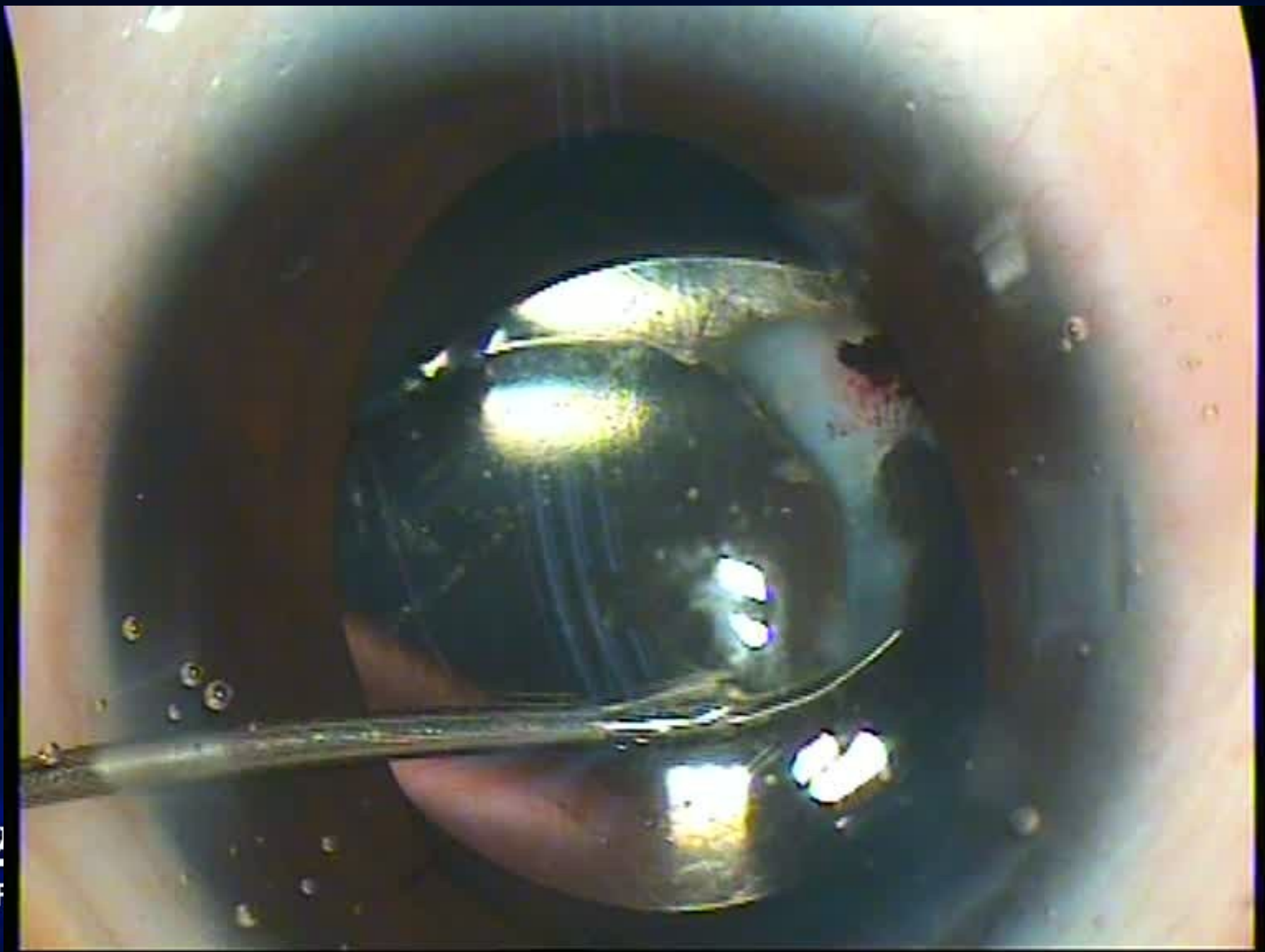

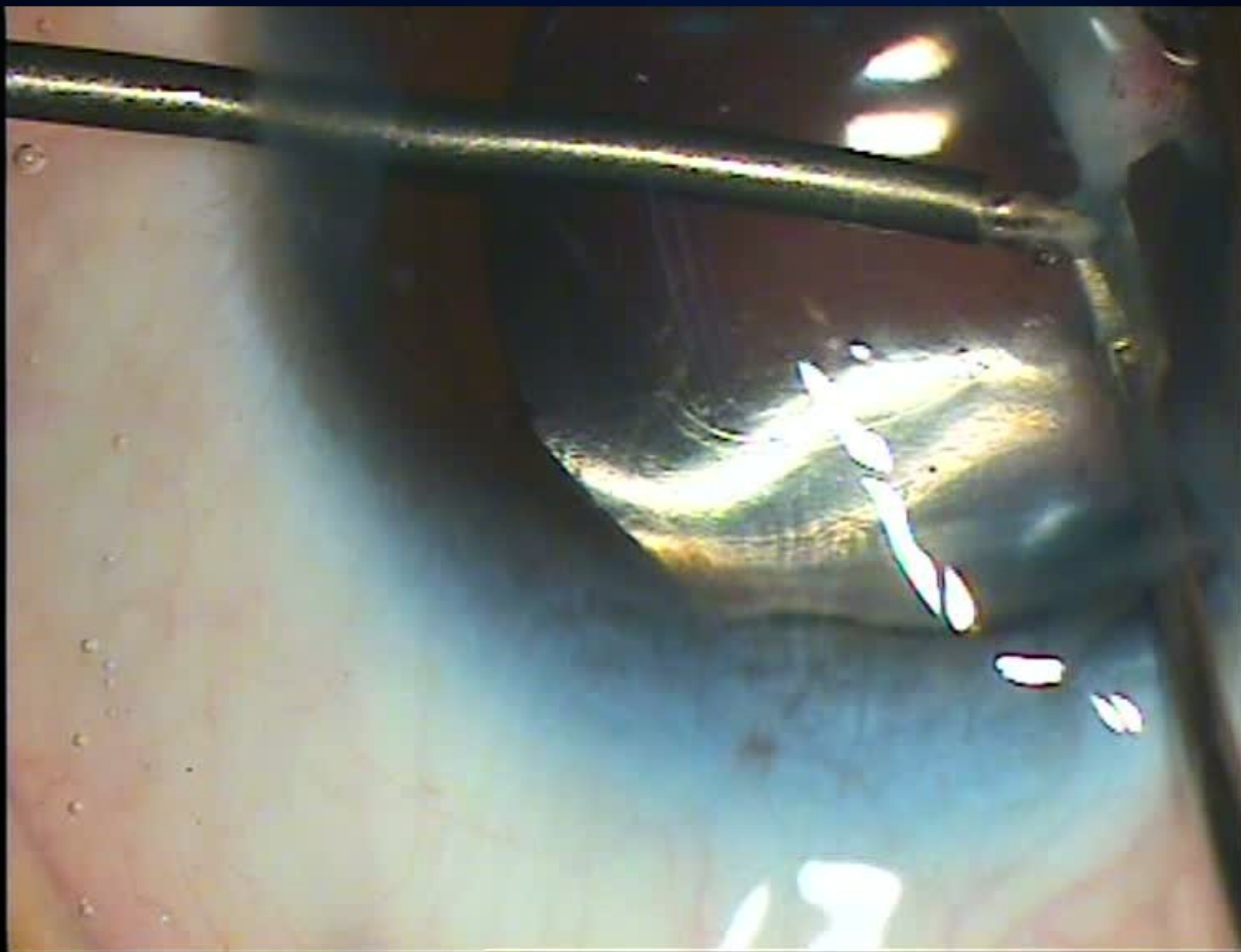

EOS 2024
EGYPTIAN OPH



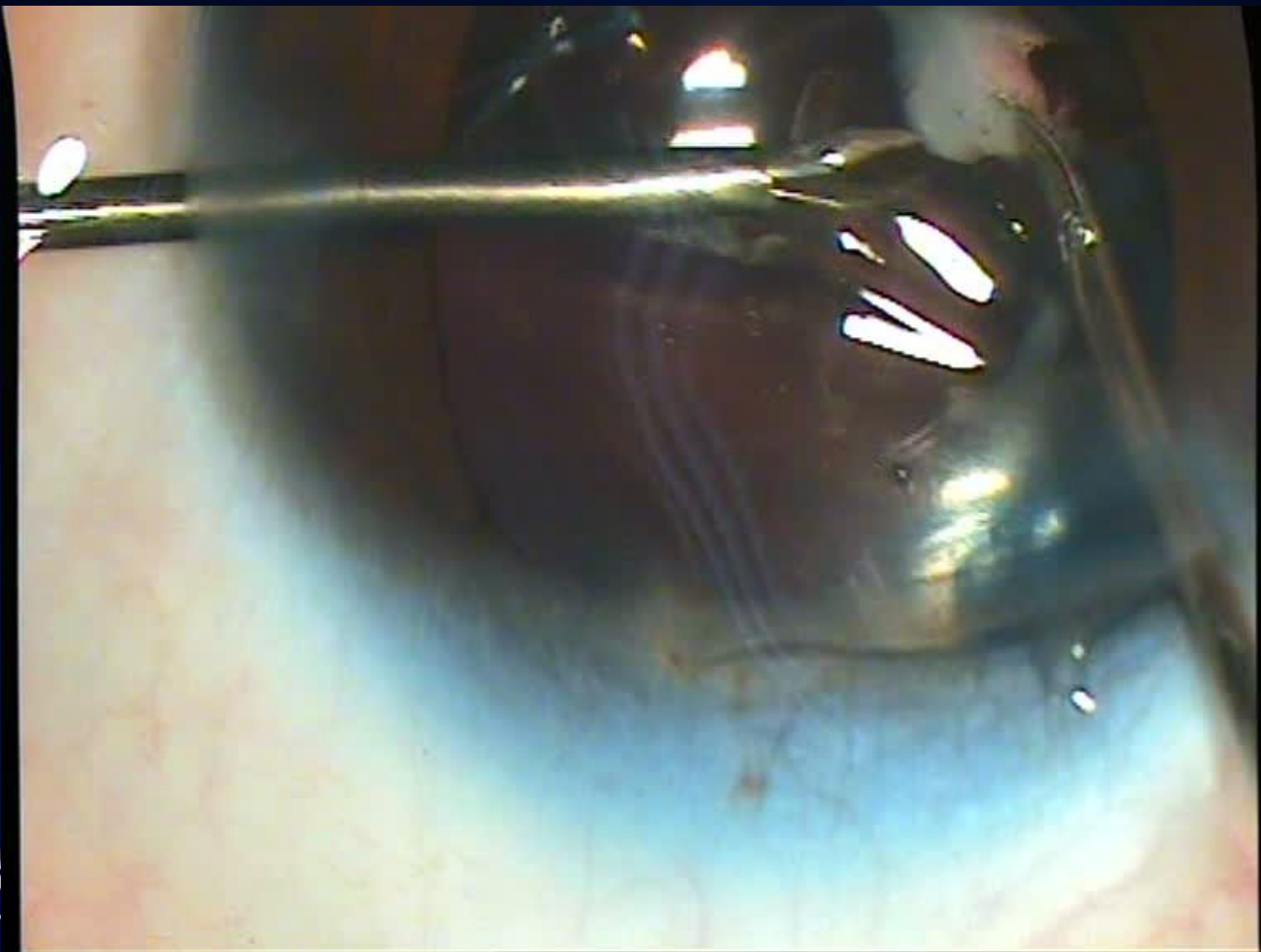

EOS 2024
EGYPTIAN OPH



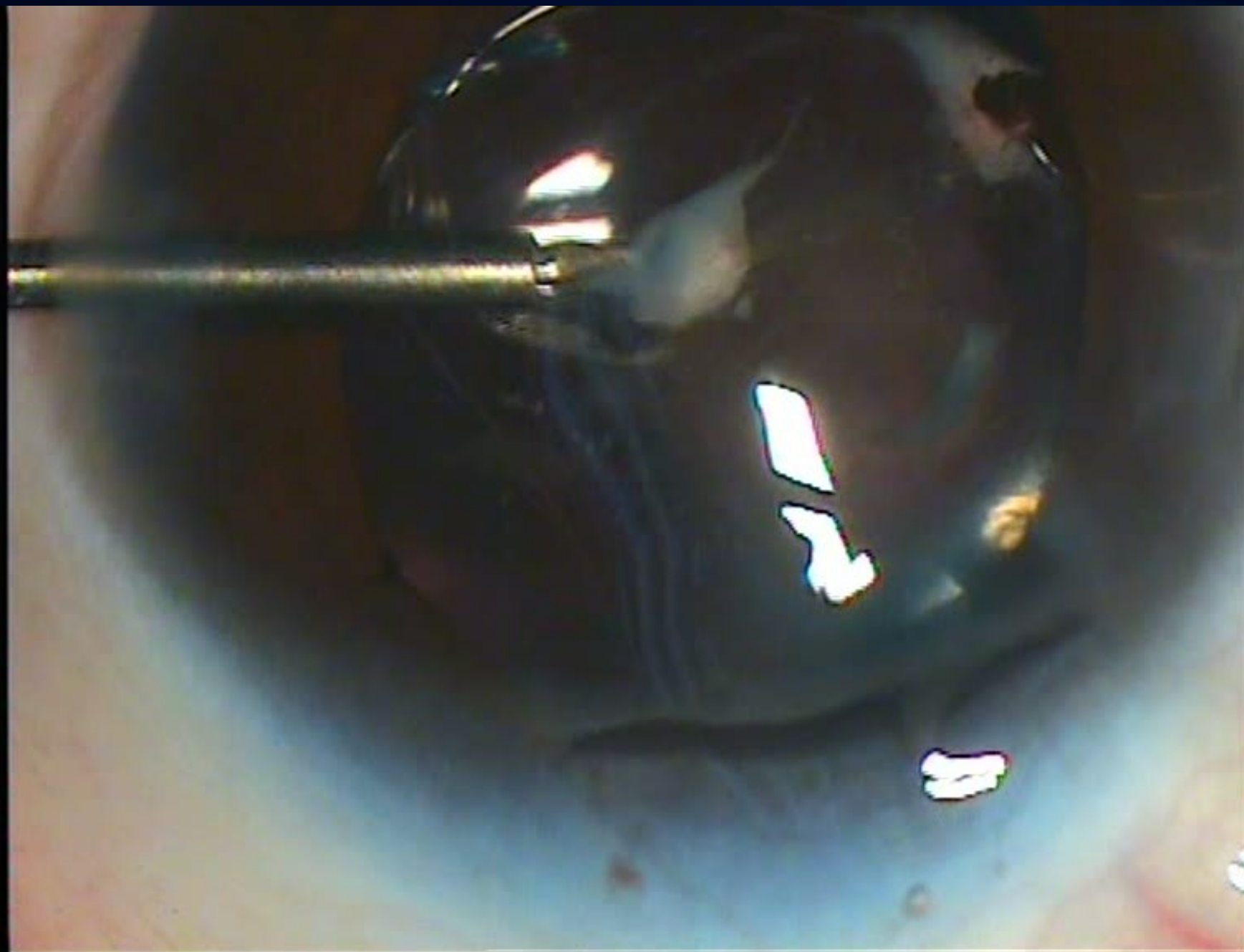

EOS 202
EGYPTIAN OP



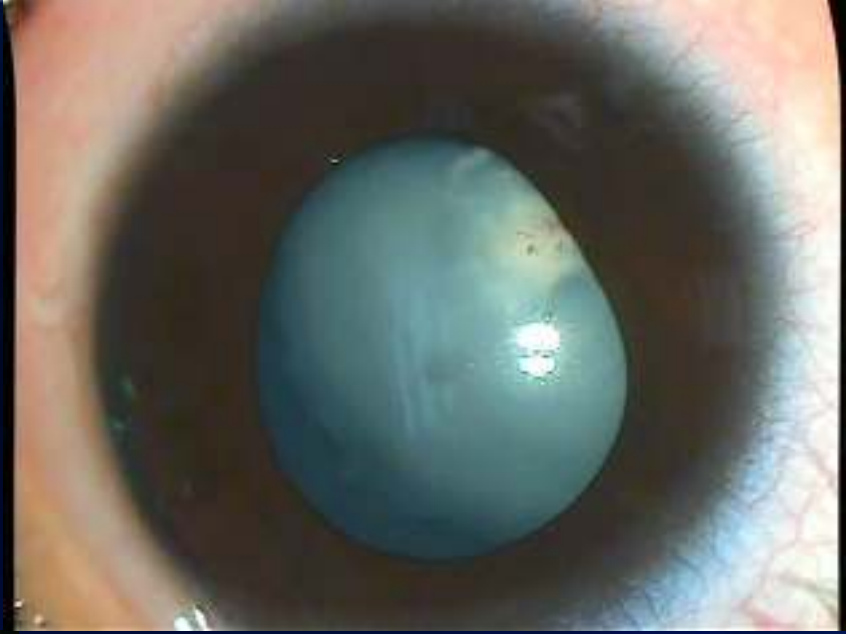

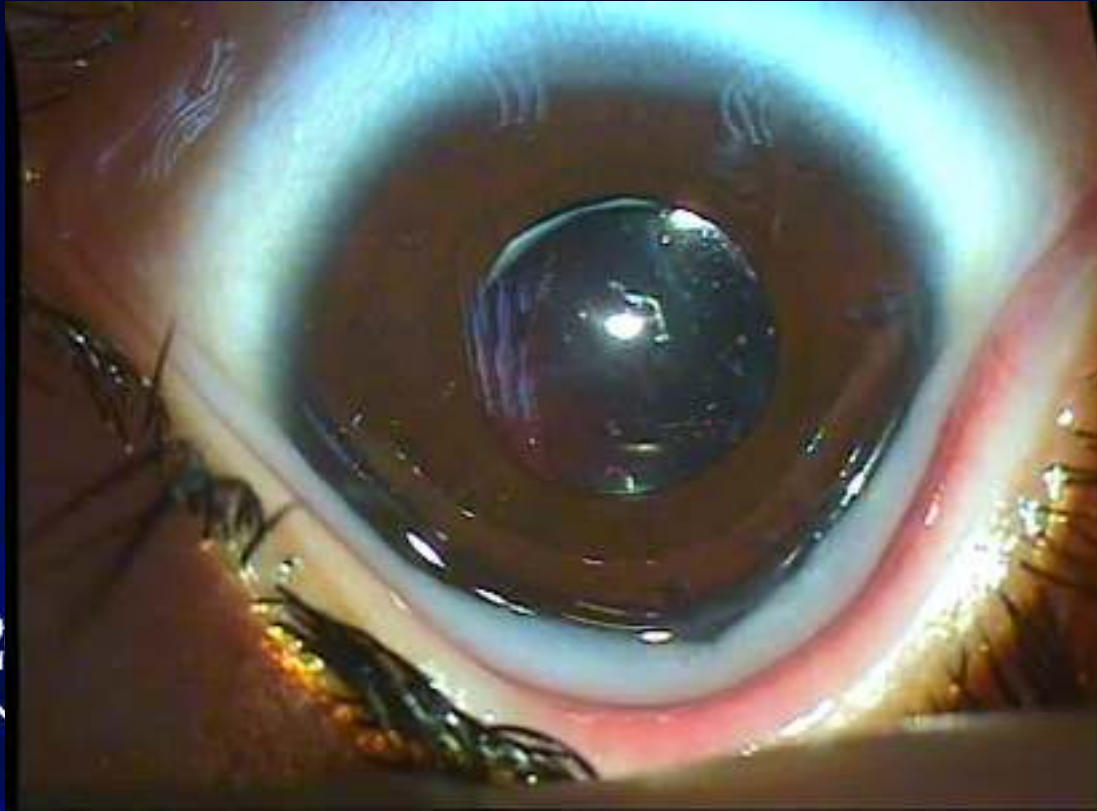

EOS 2
EGYPTIAN

Total fibrosis of anterior capsule with posterior synechia



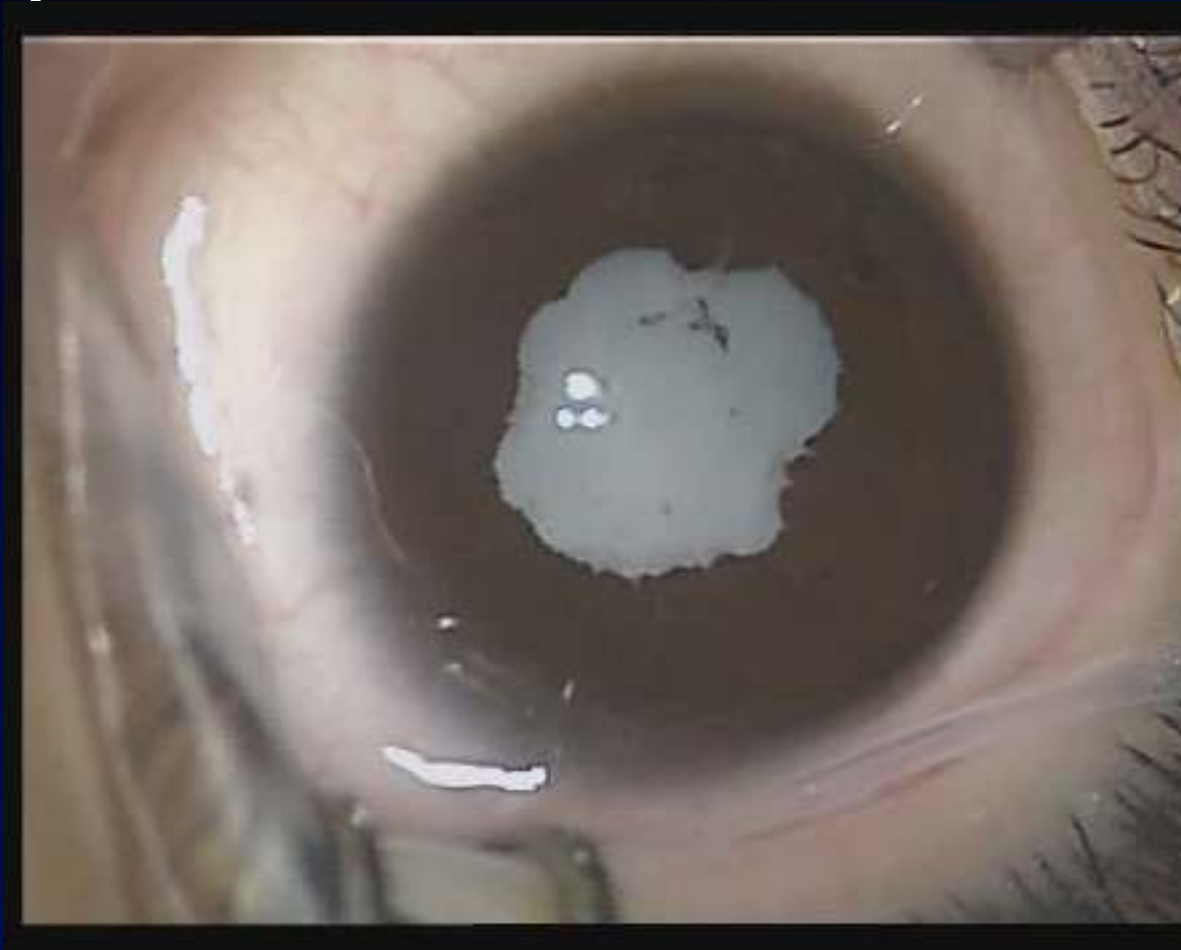

EOS 2025

EGYPTIAN OPHTHALMOLOGICAL SOCIETY



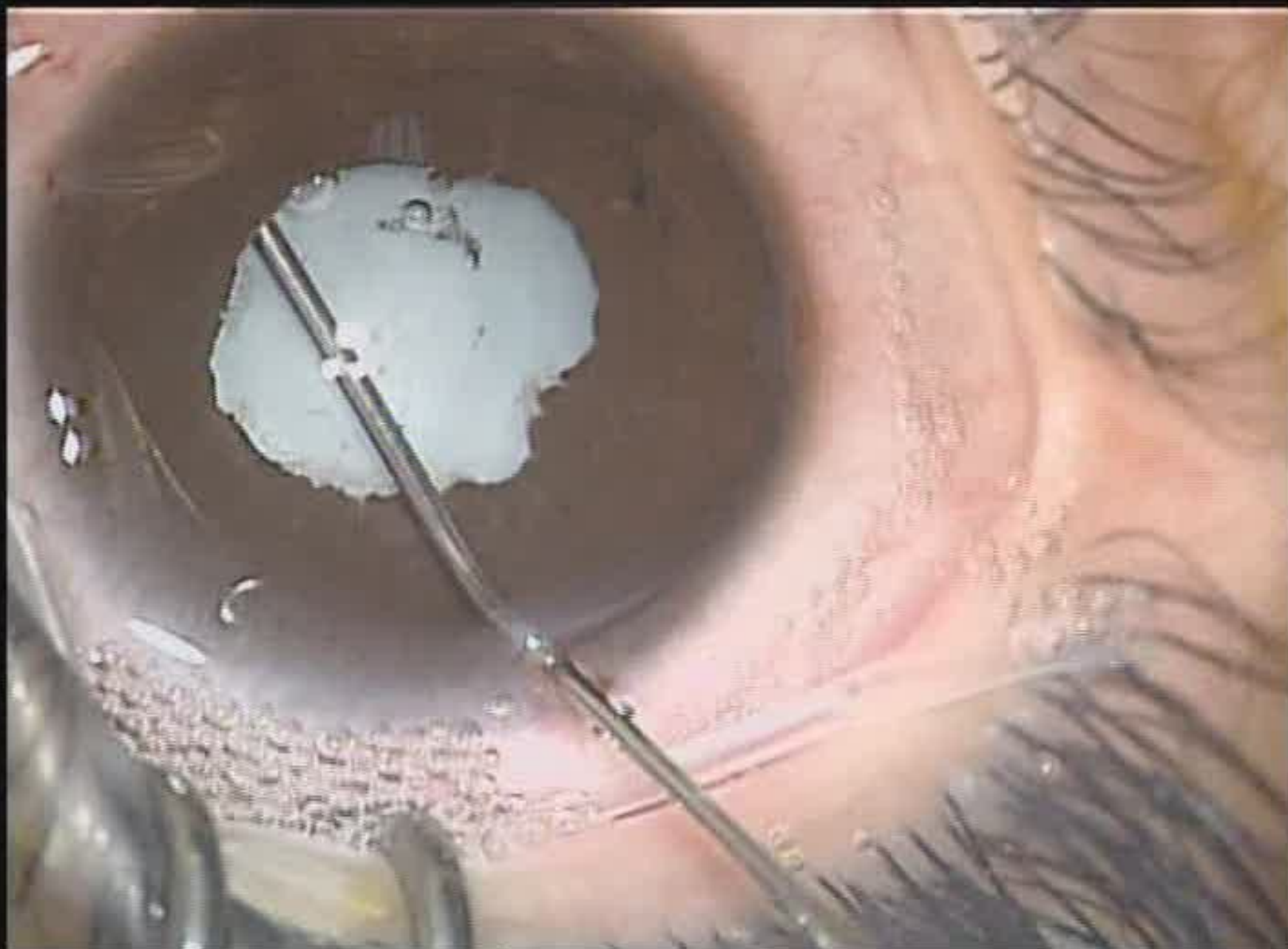

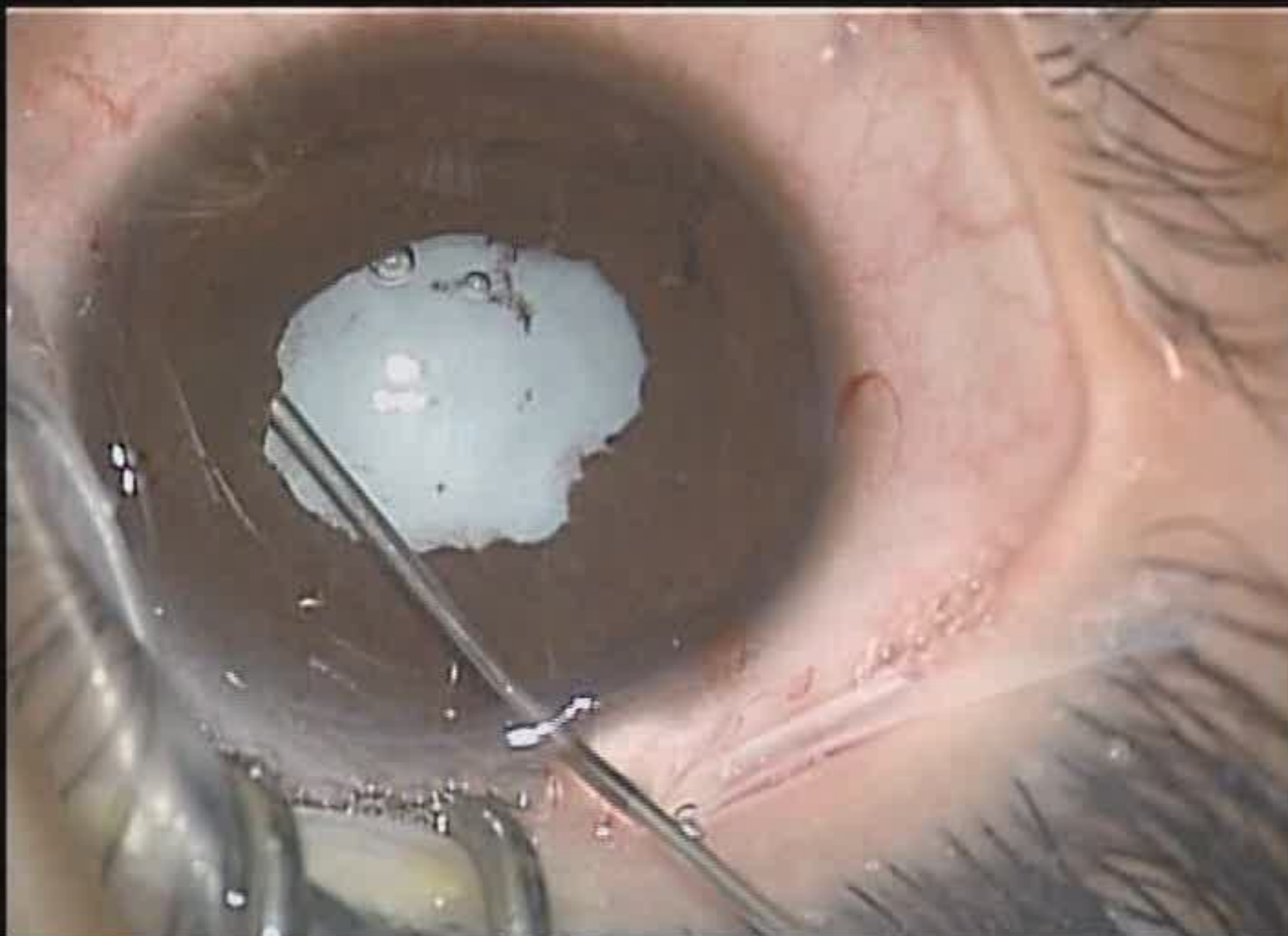

EOS 202
EGYPTIAN OP

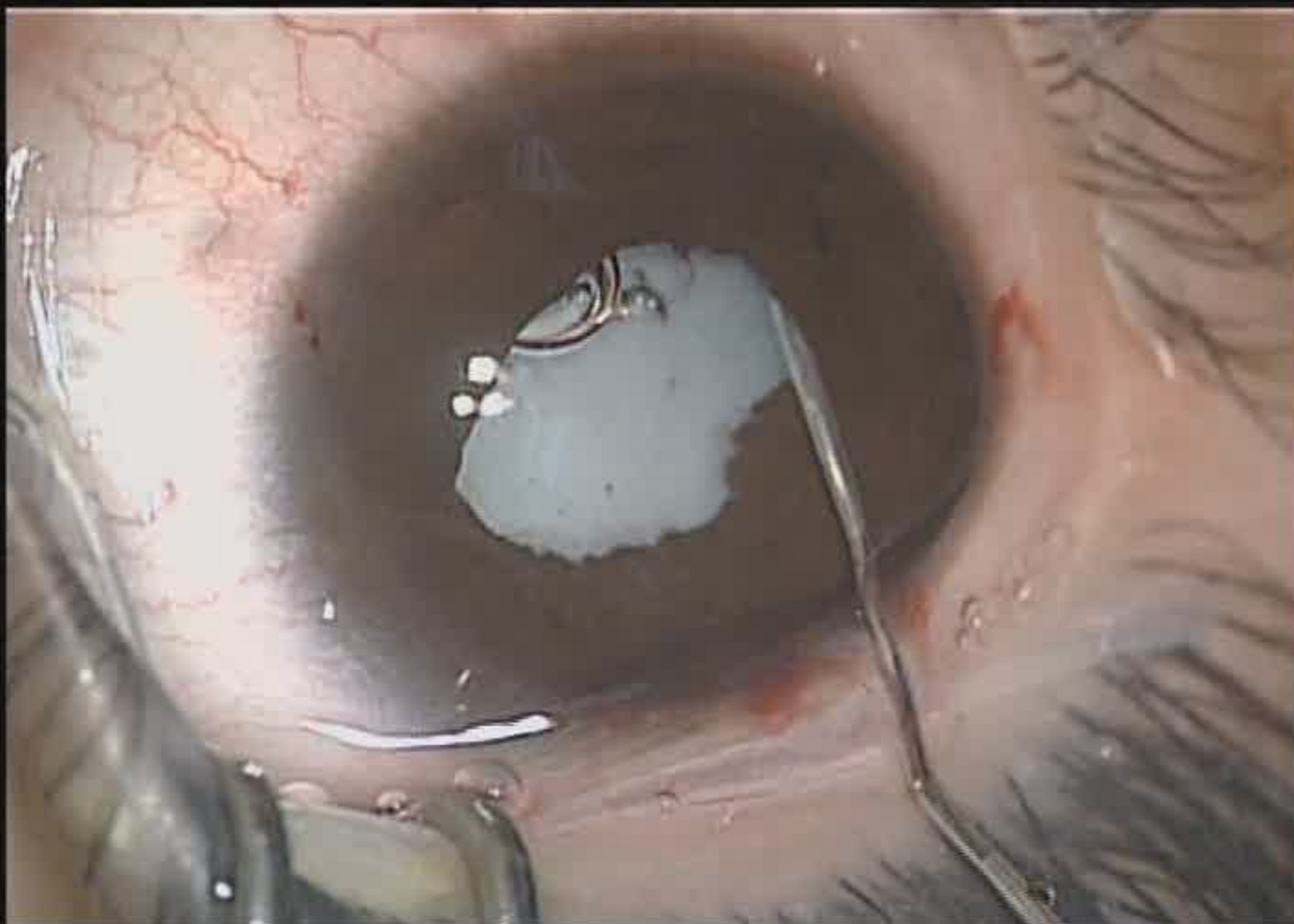

EOS 202
EGYPTIAN OP



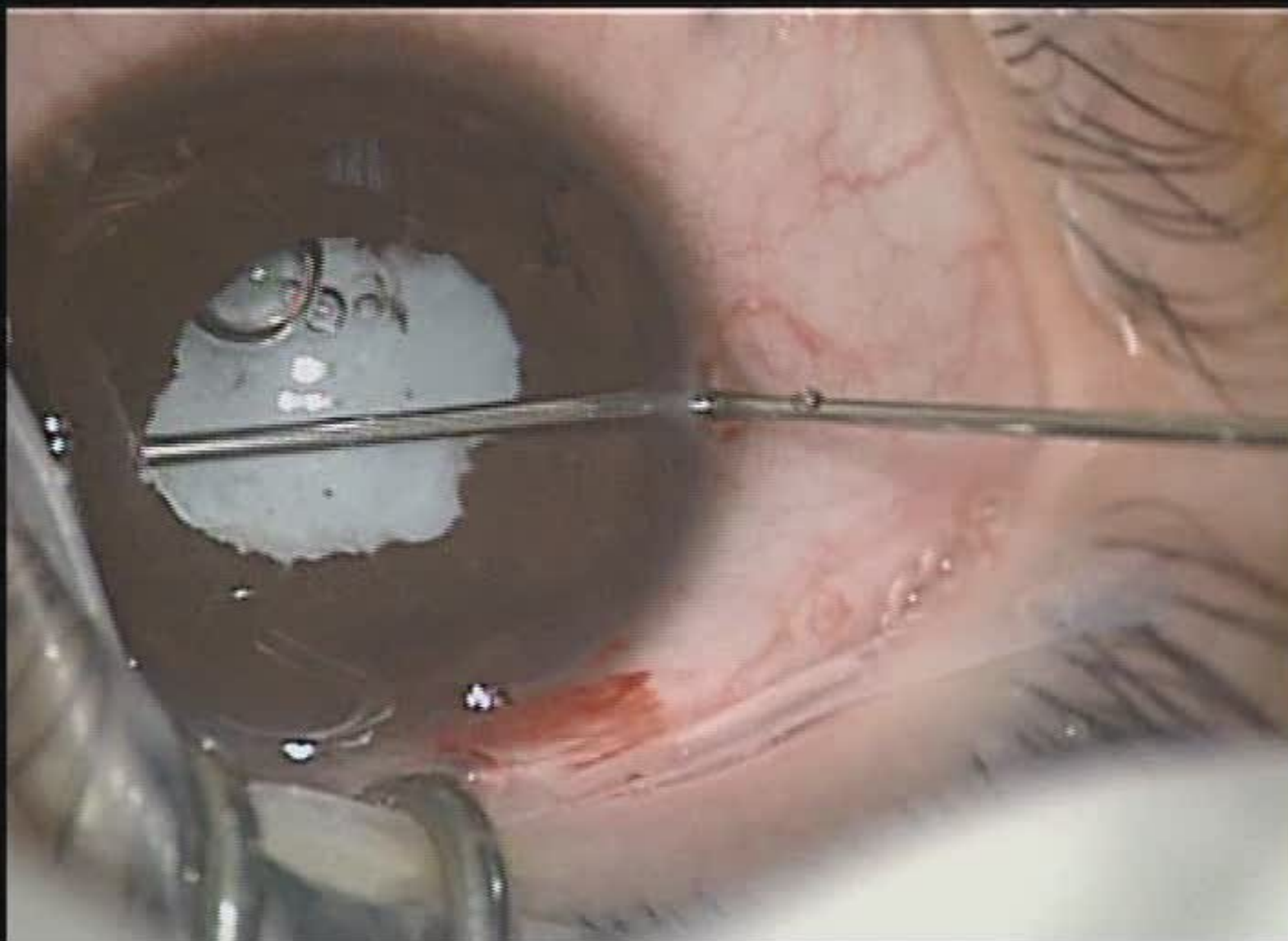

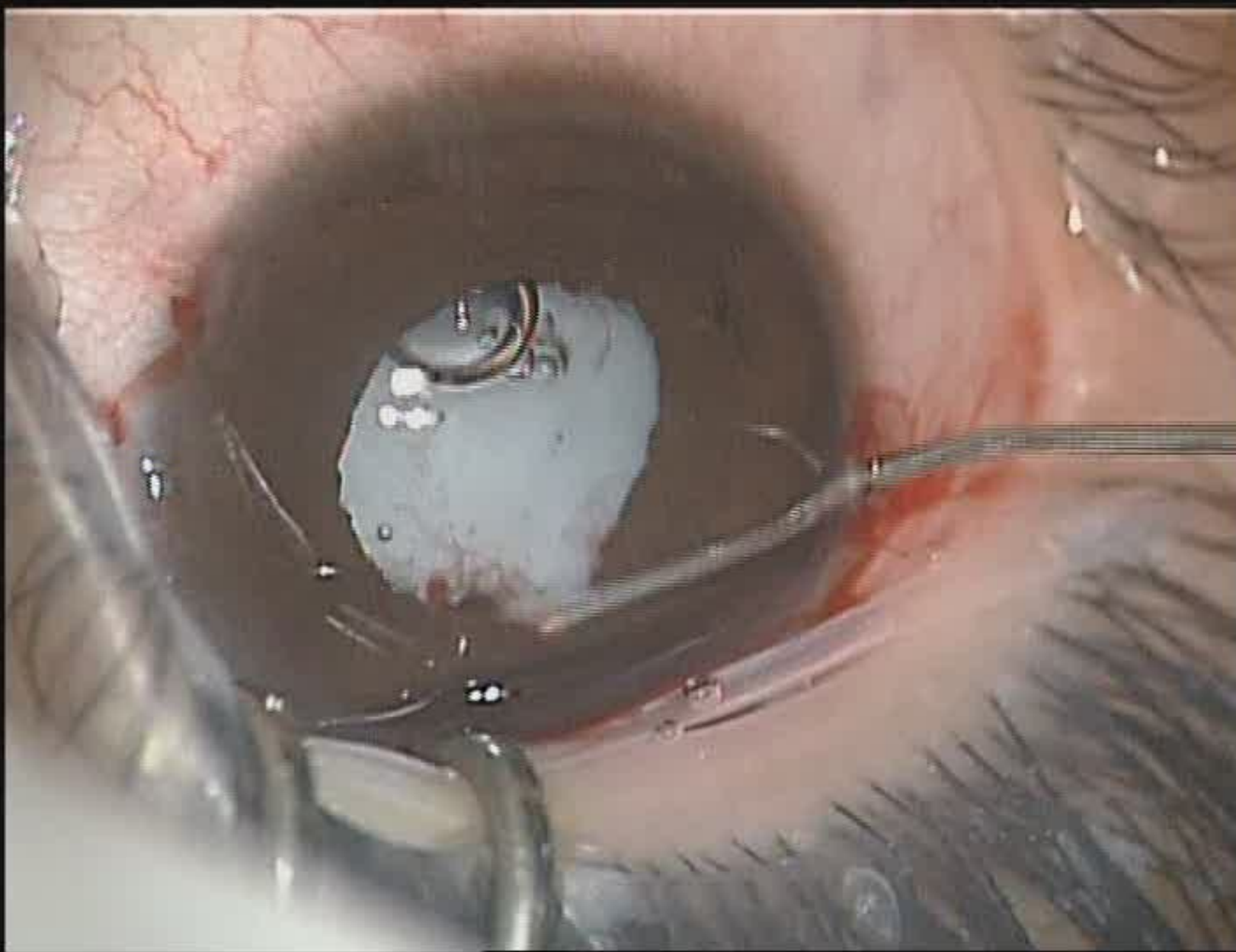

EOS 2025
EGYPTIAN OPHTH

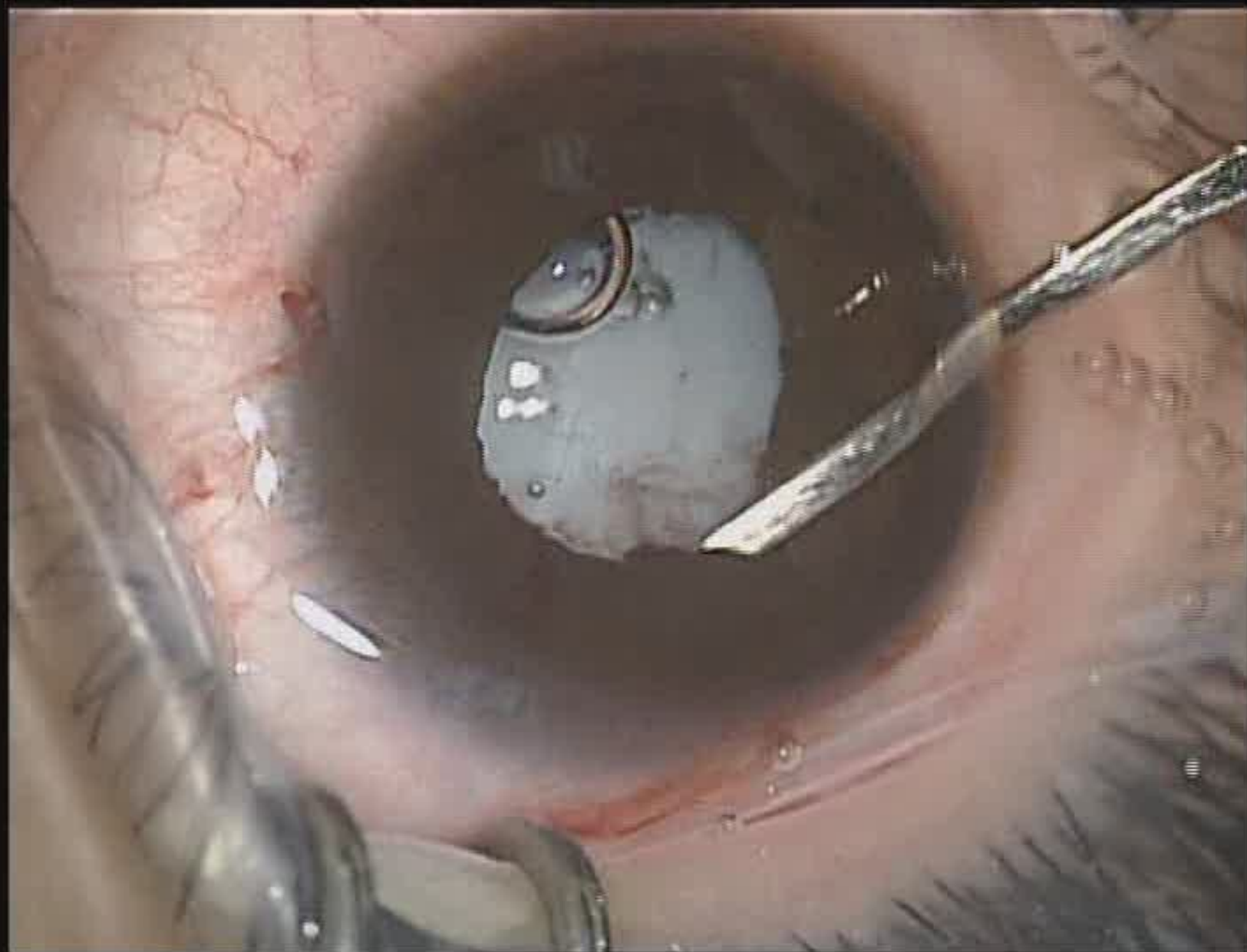

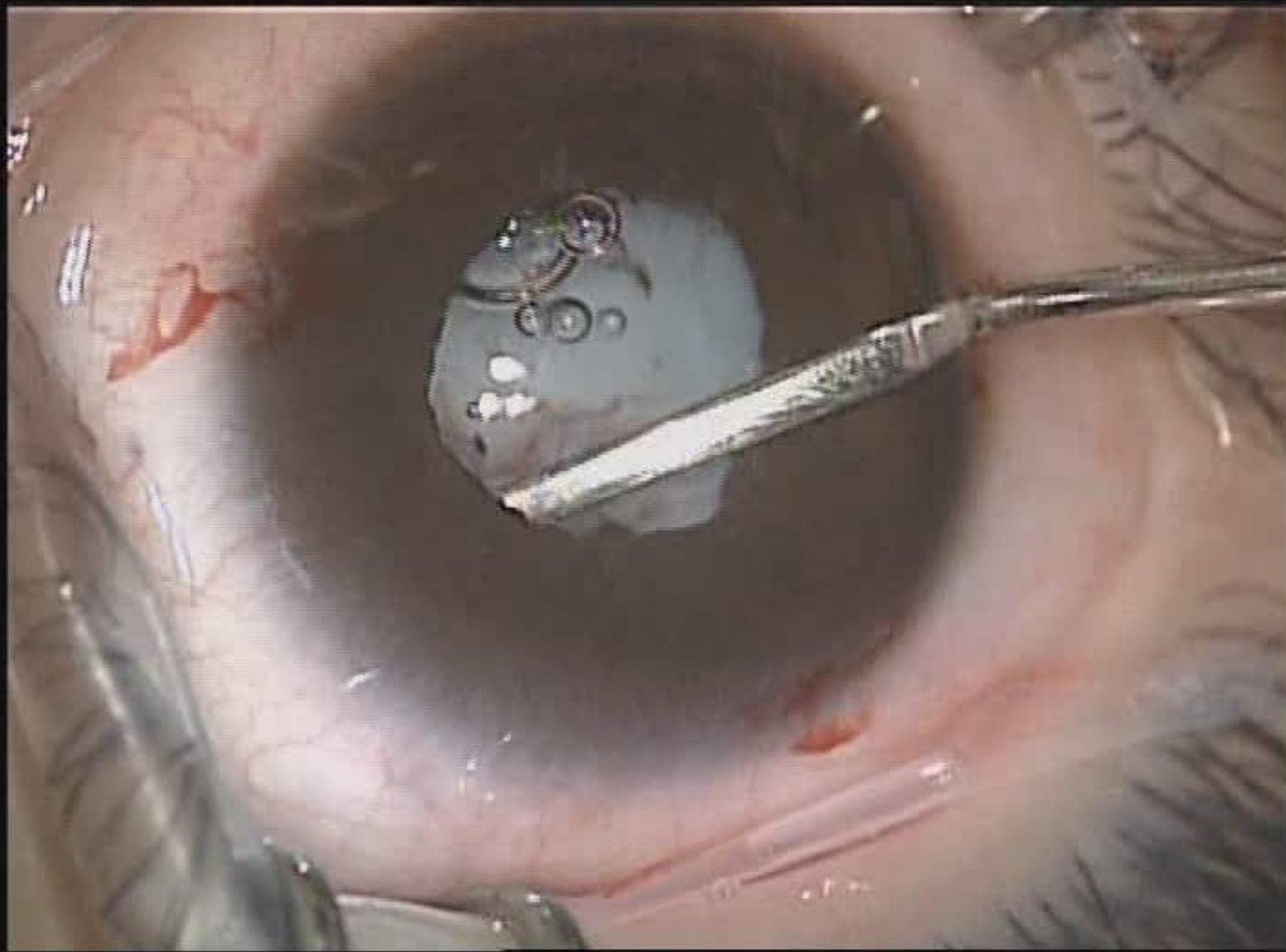

EOS 2023
EGYPTIAN OPHTHALMOLOGY SOCIETY

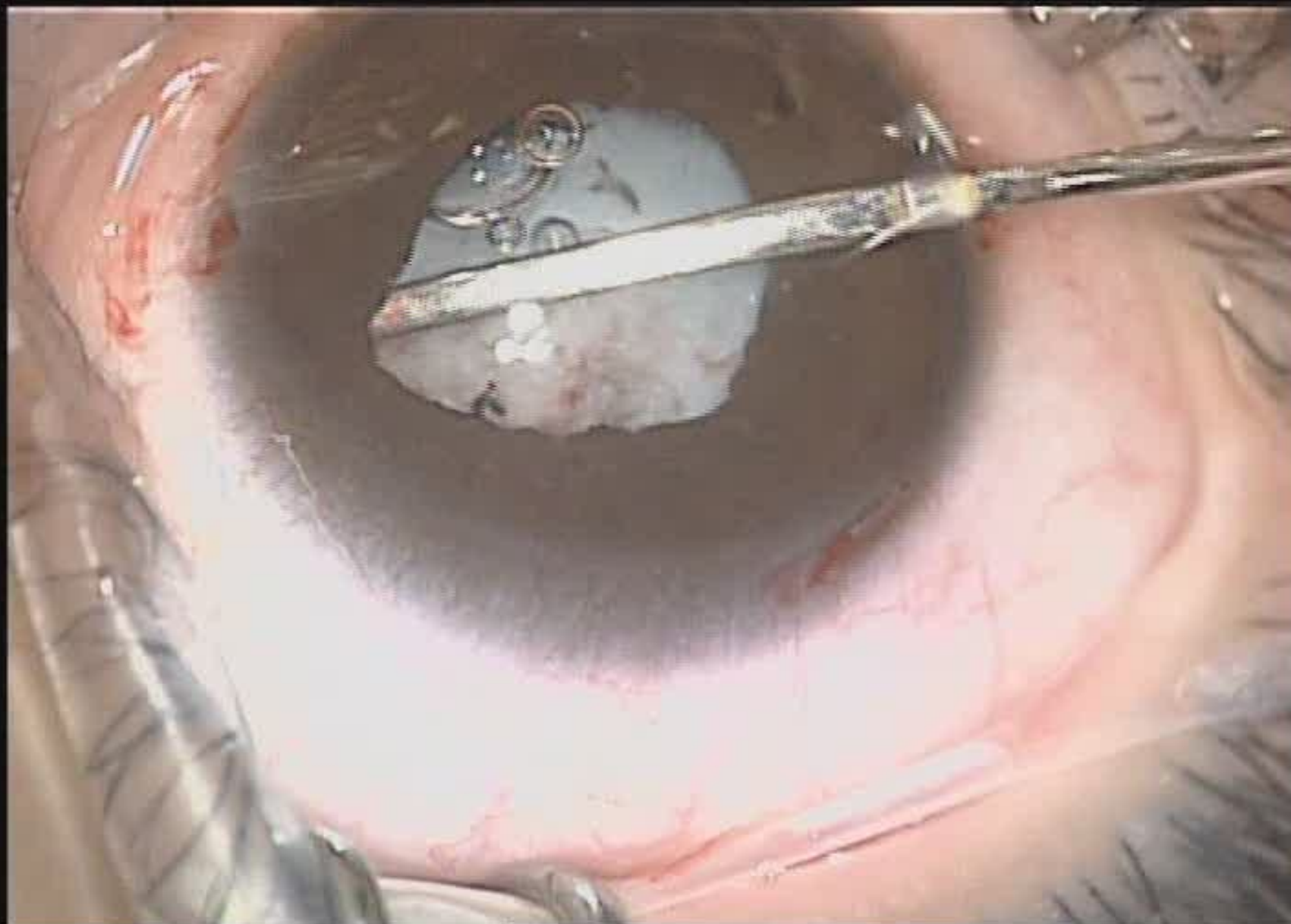

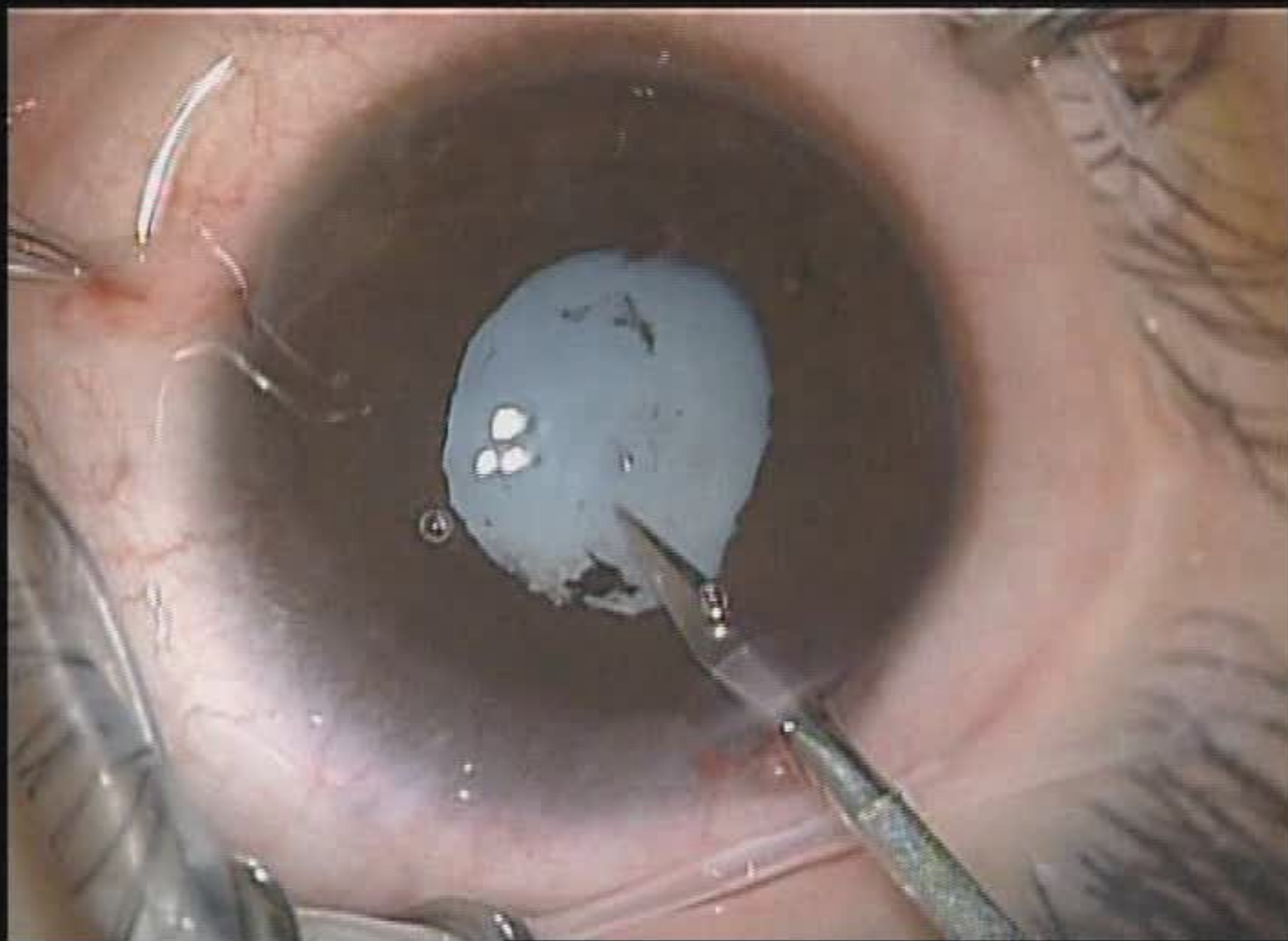

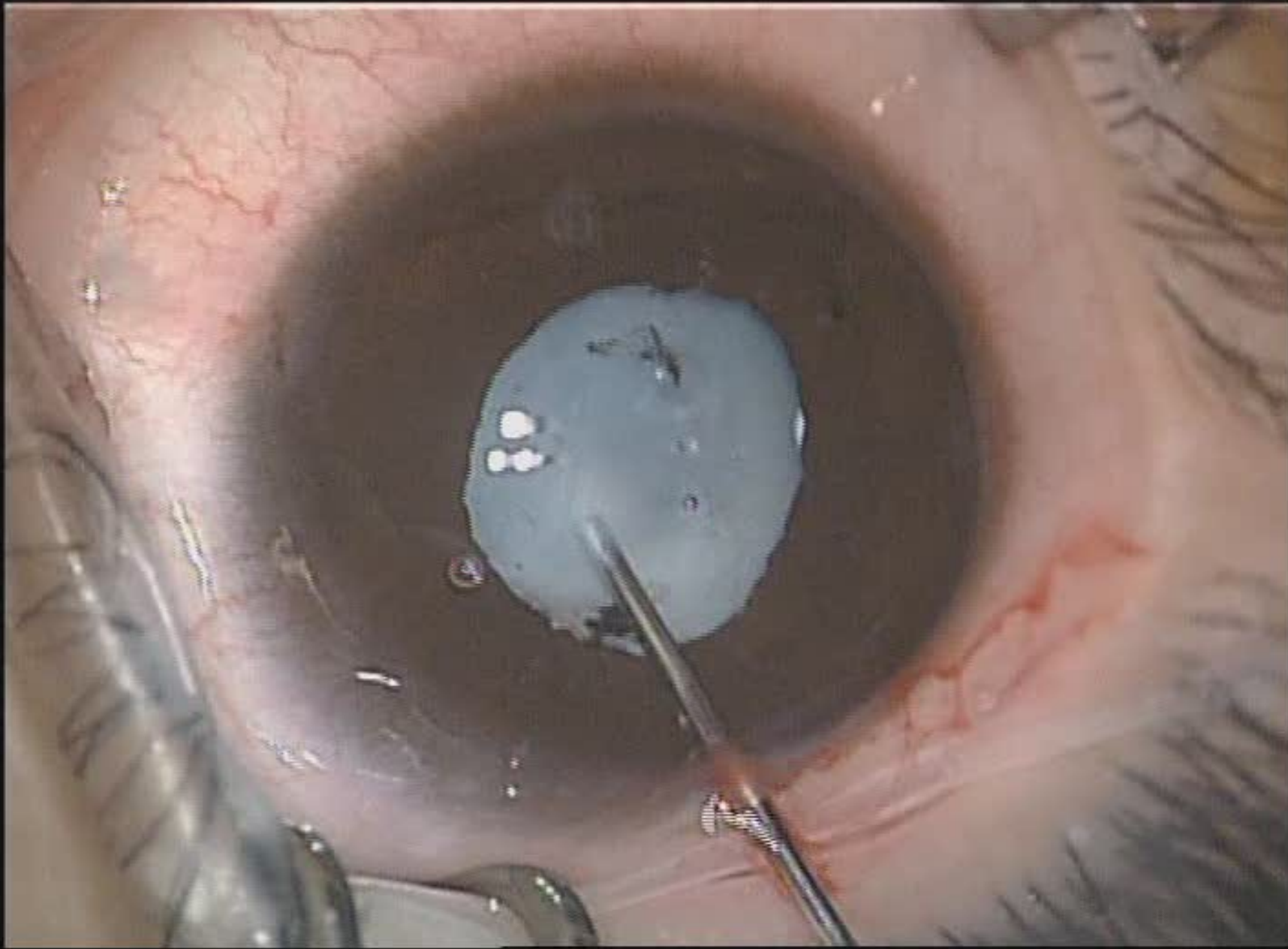

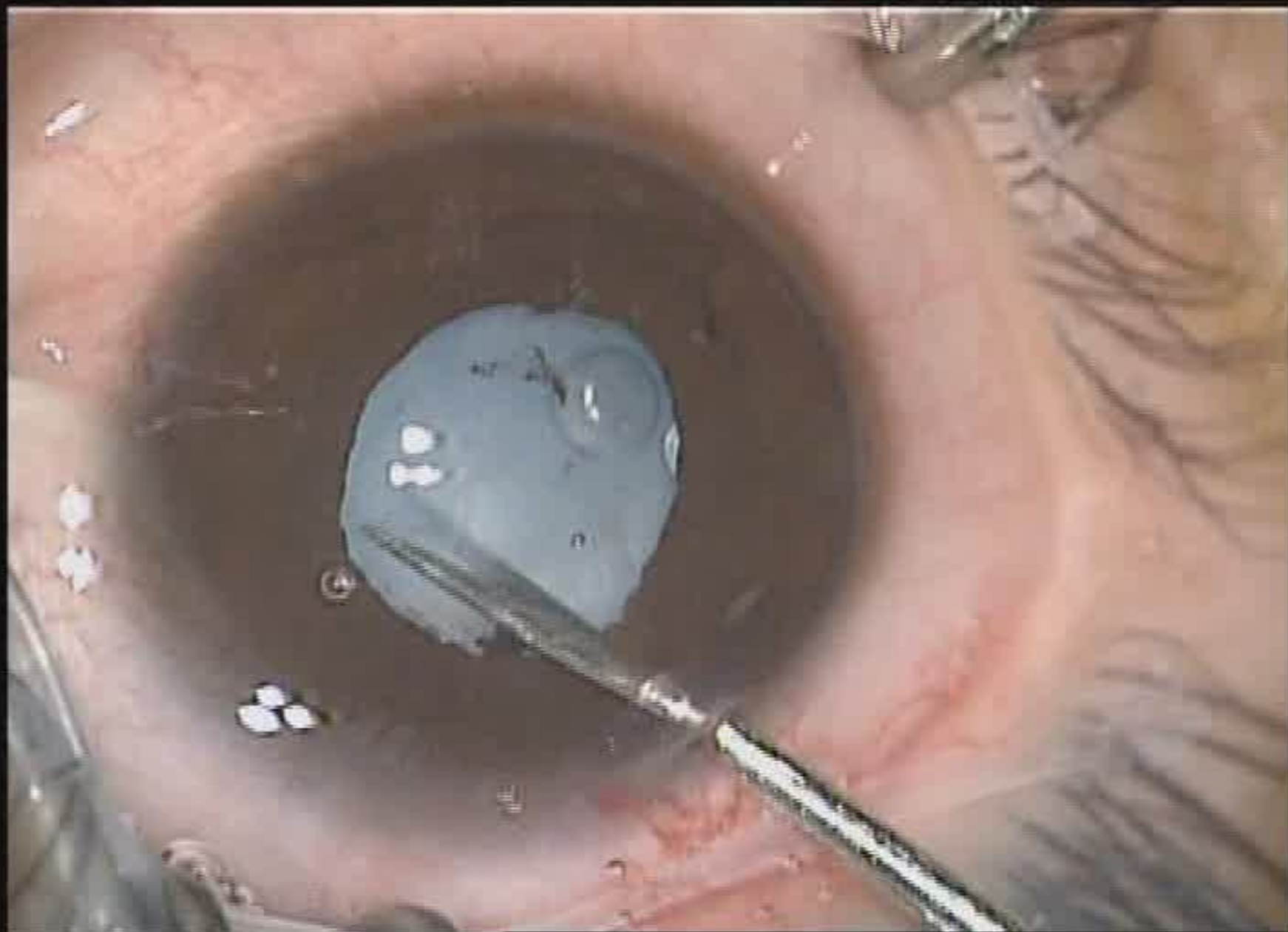

EOS 202
EGYPTIAN OP

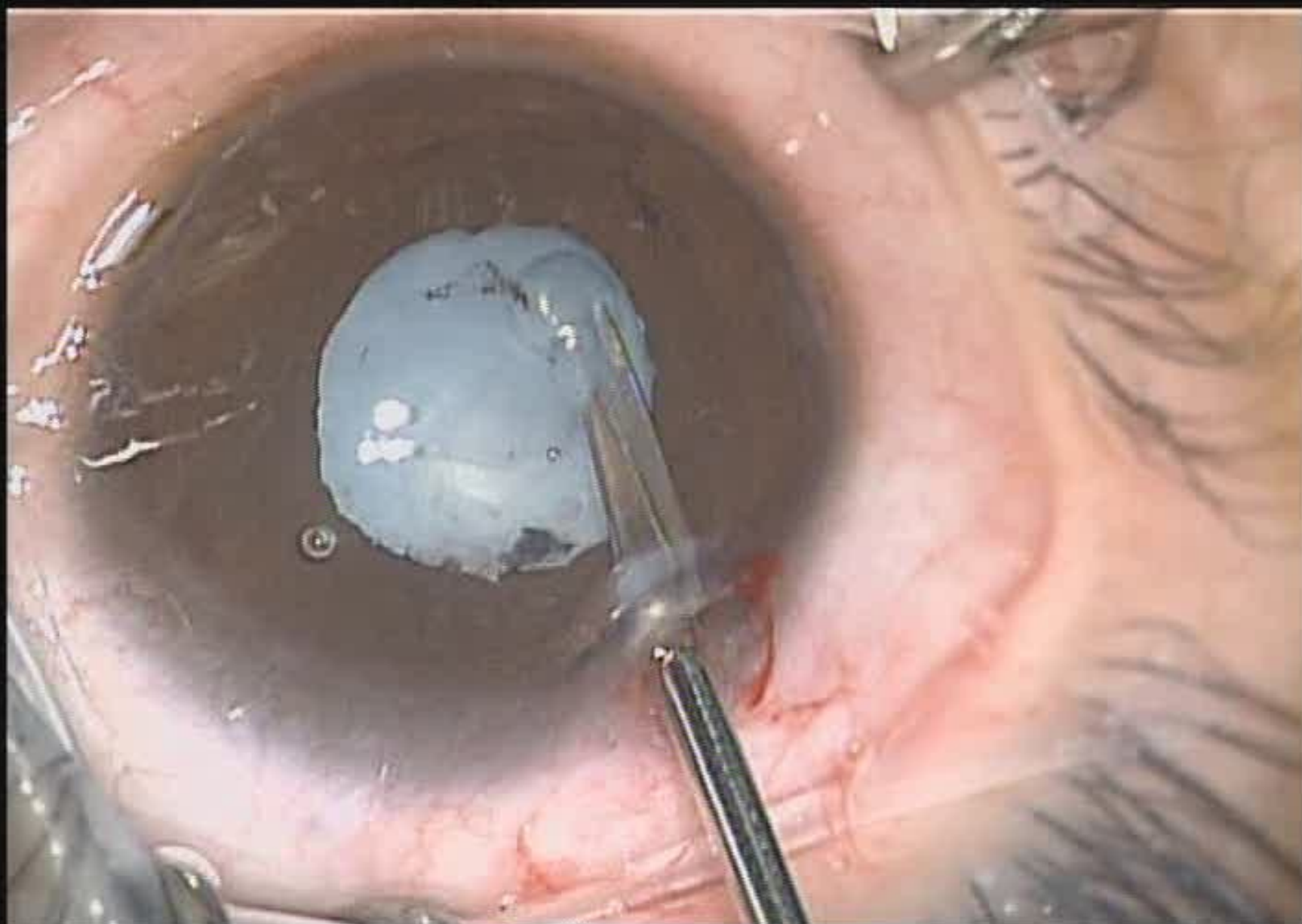

EOS 2025
EGYPTIAN OPH



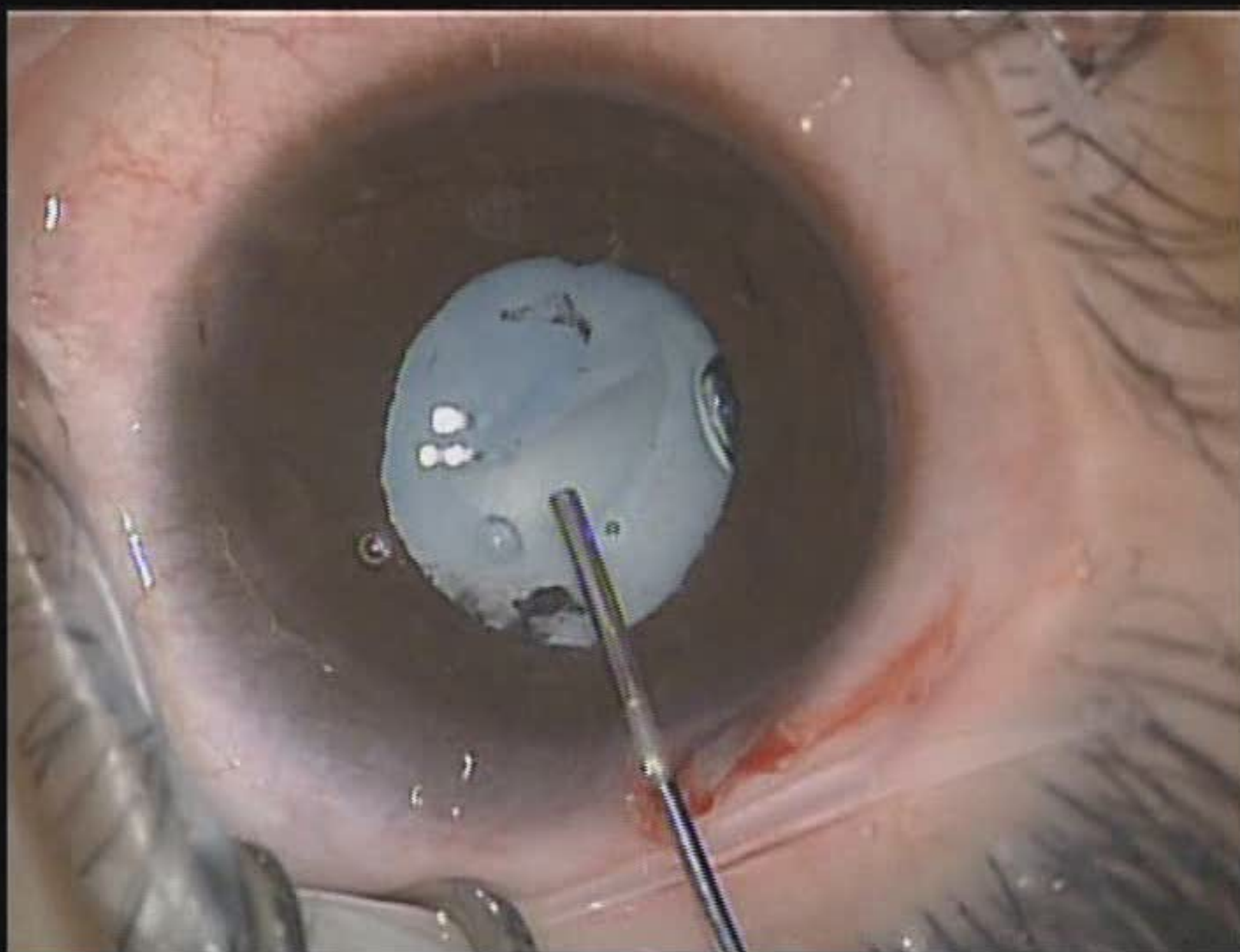

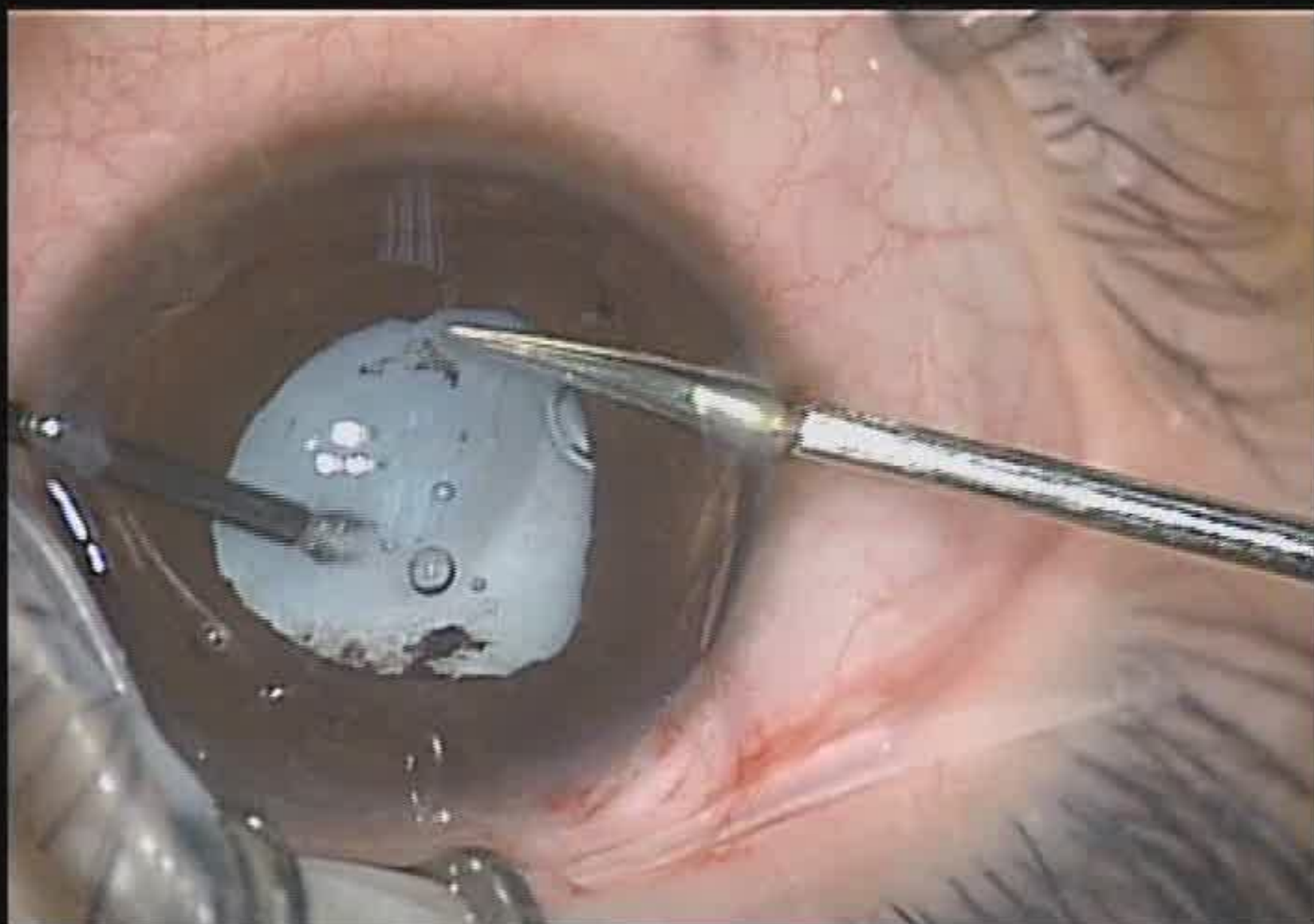

EOS 202
EGYPTIAN OF

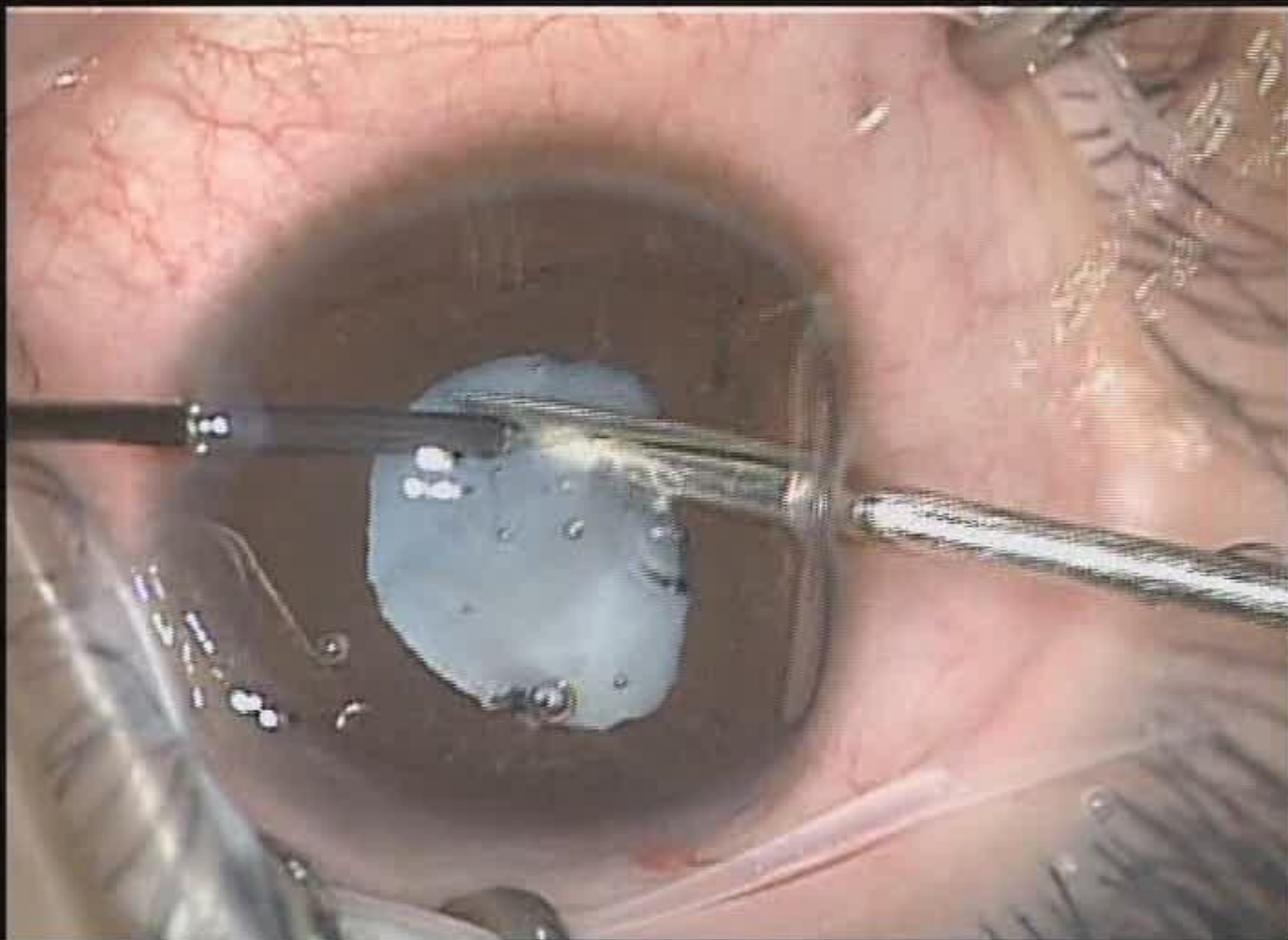

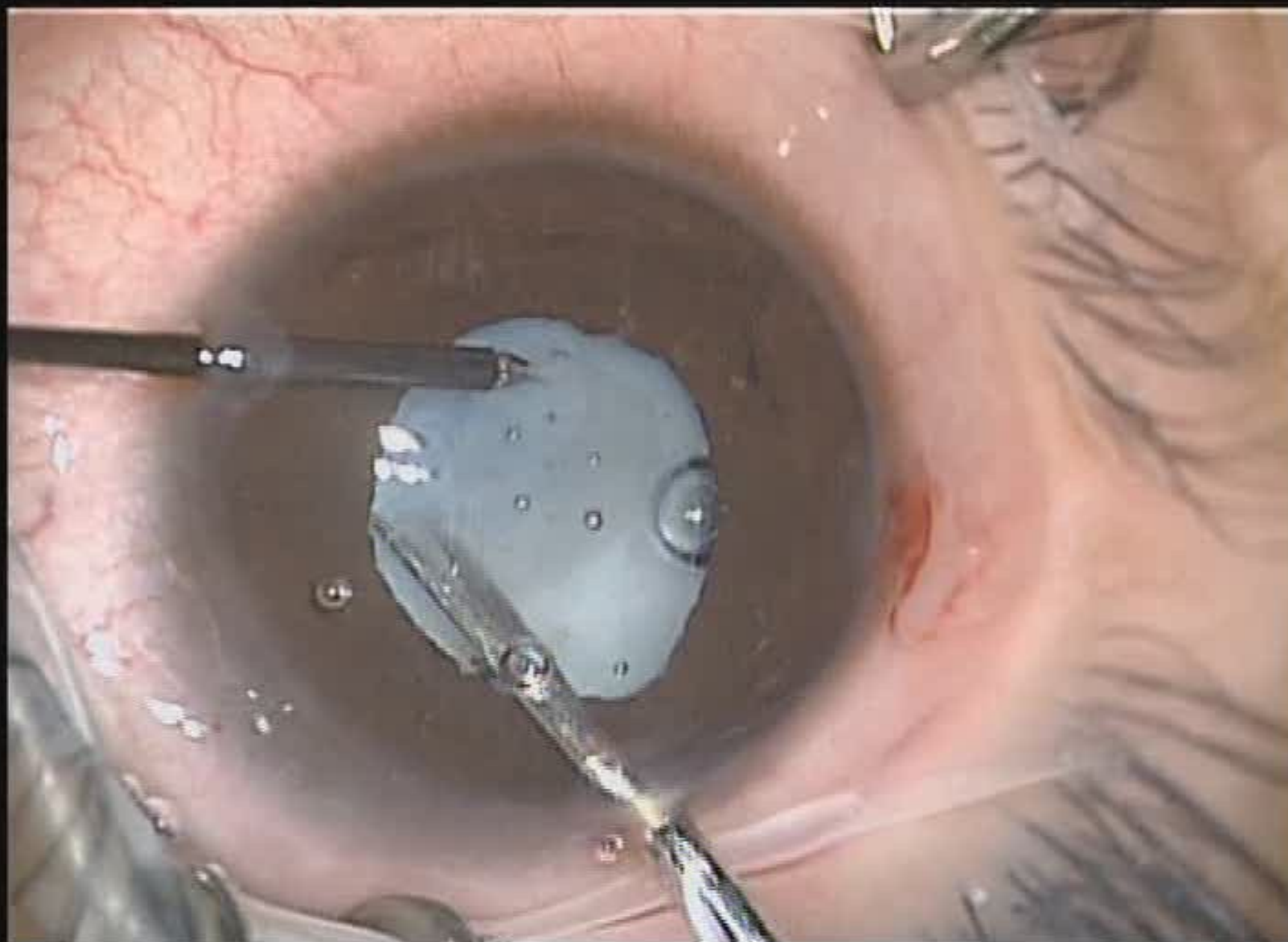

EOS 202
EGYPTIAN OP

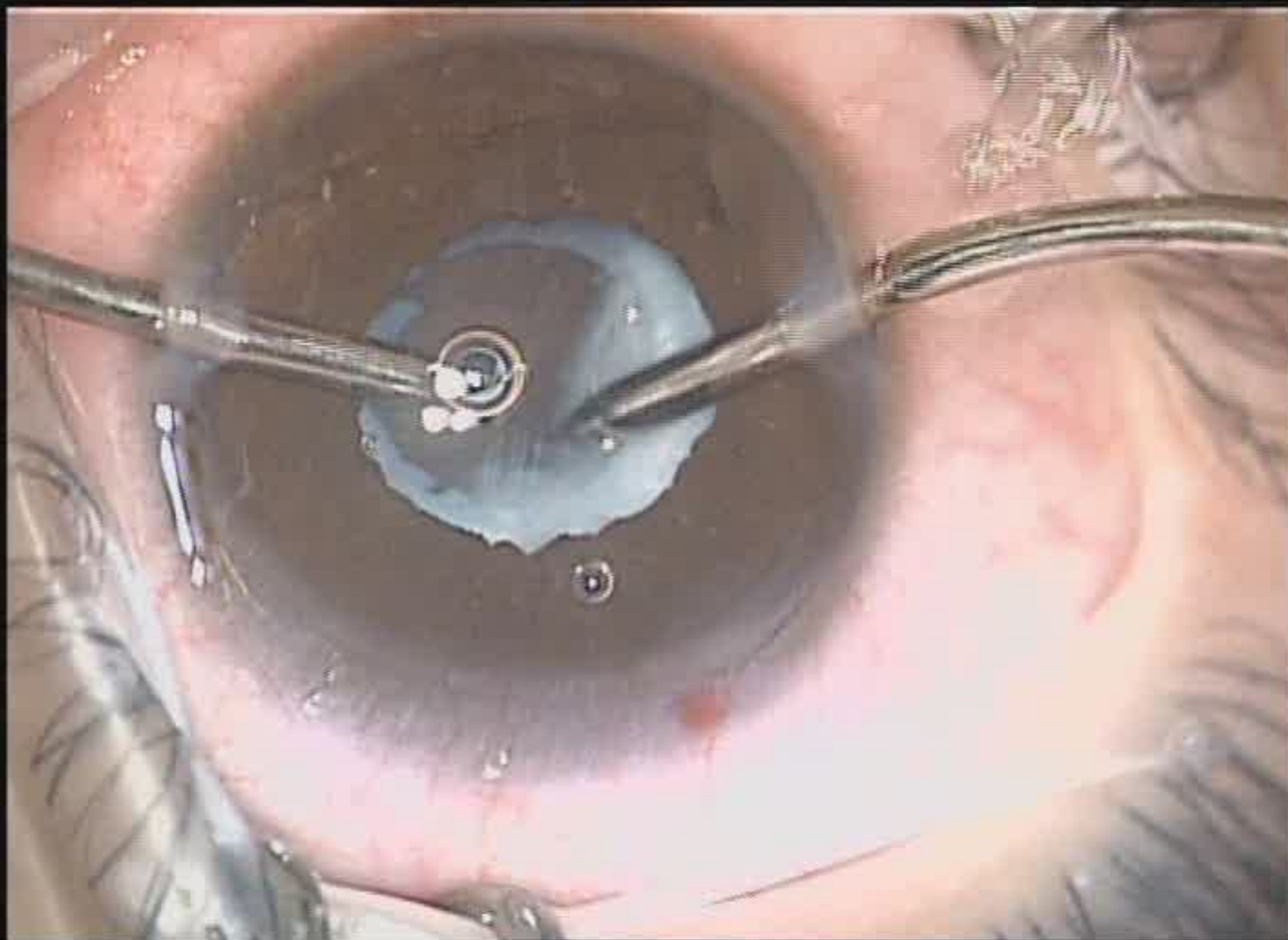

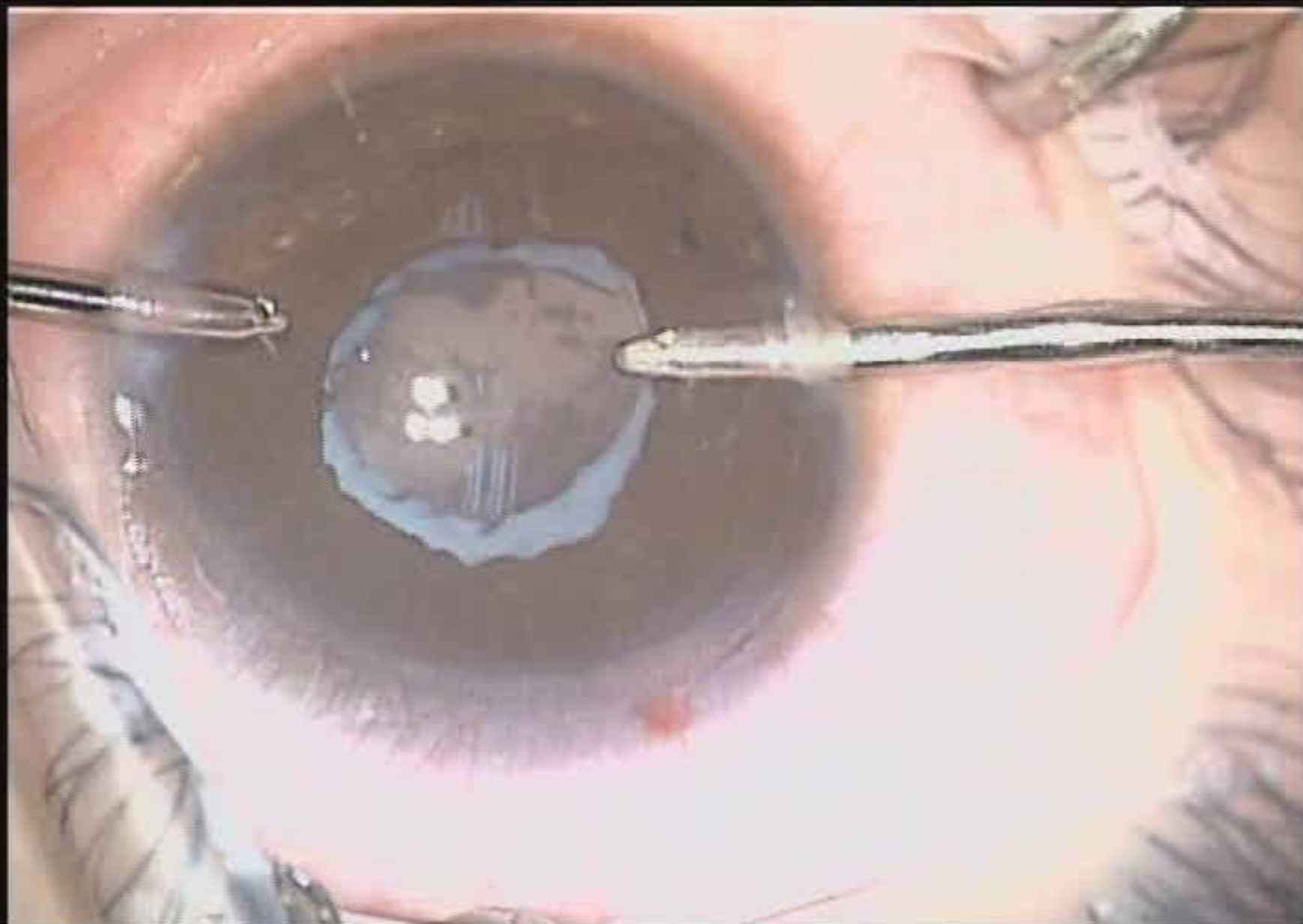

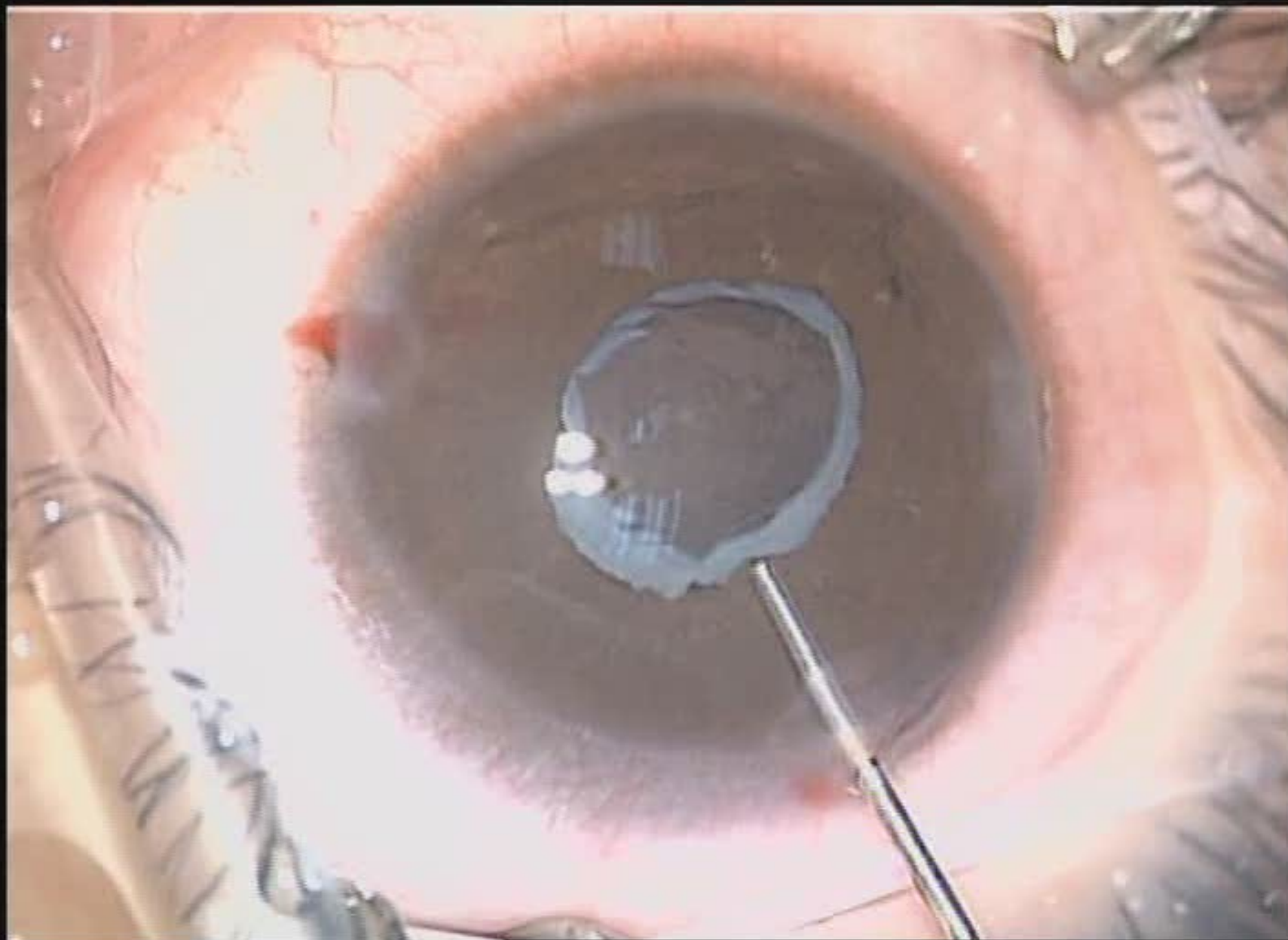

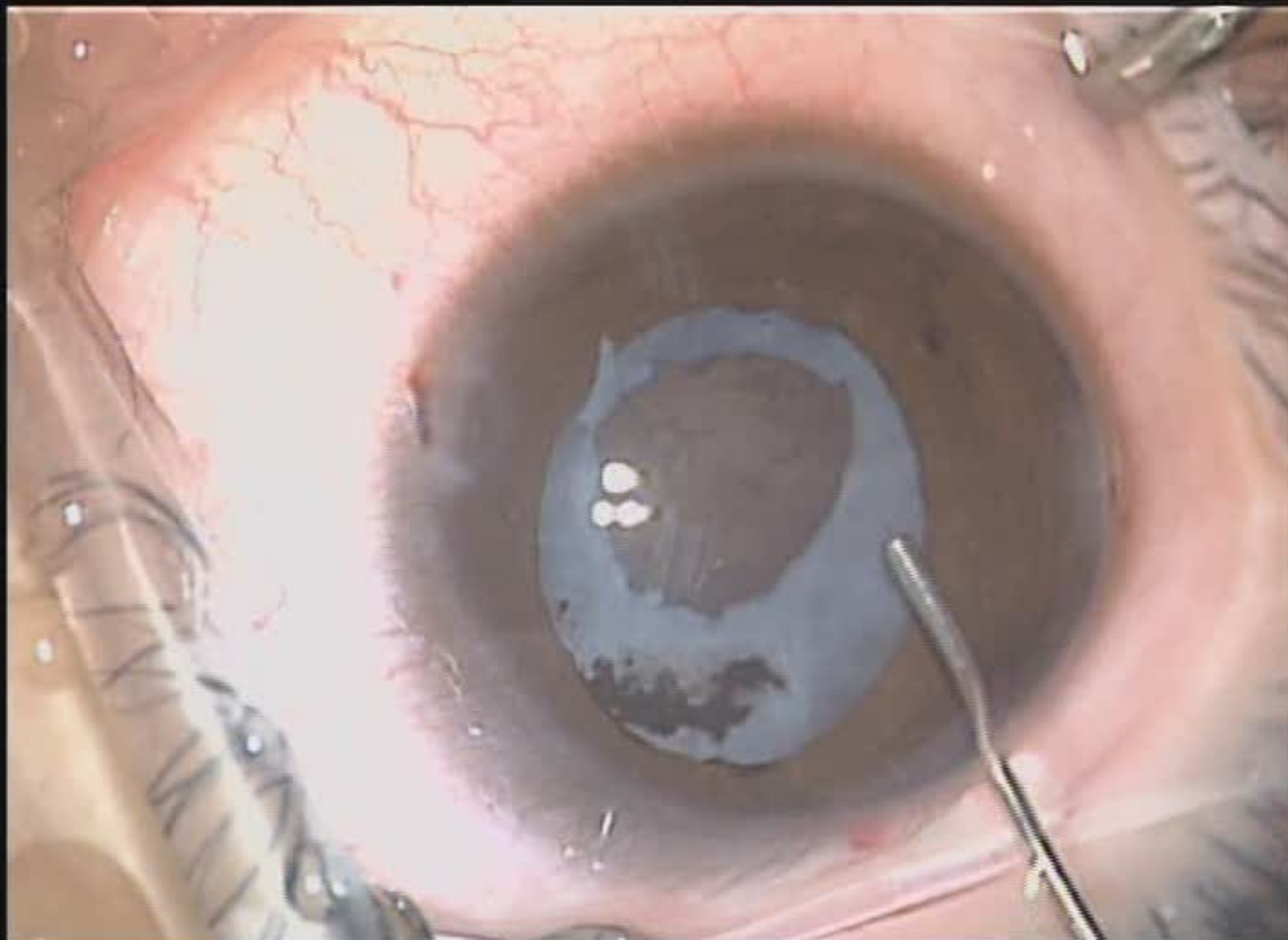

EOS 2024
EGYPTIAN OPH



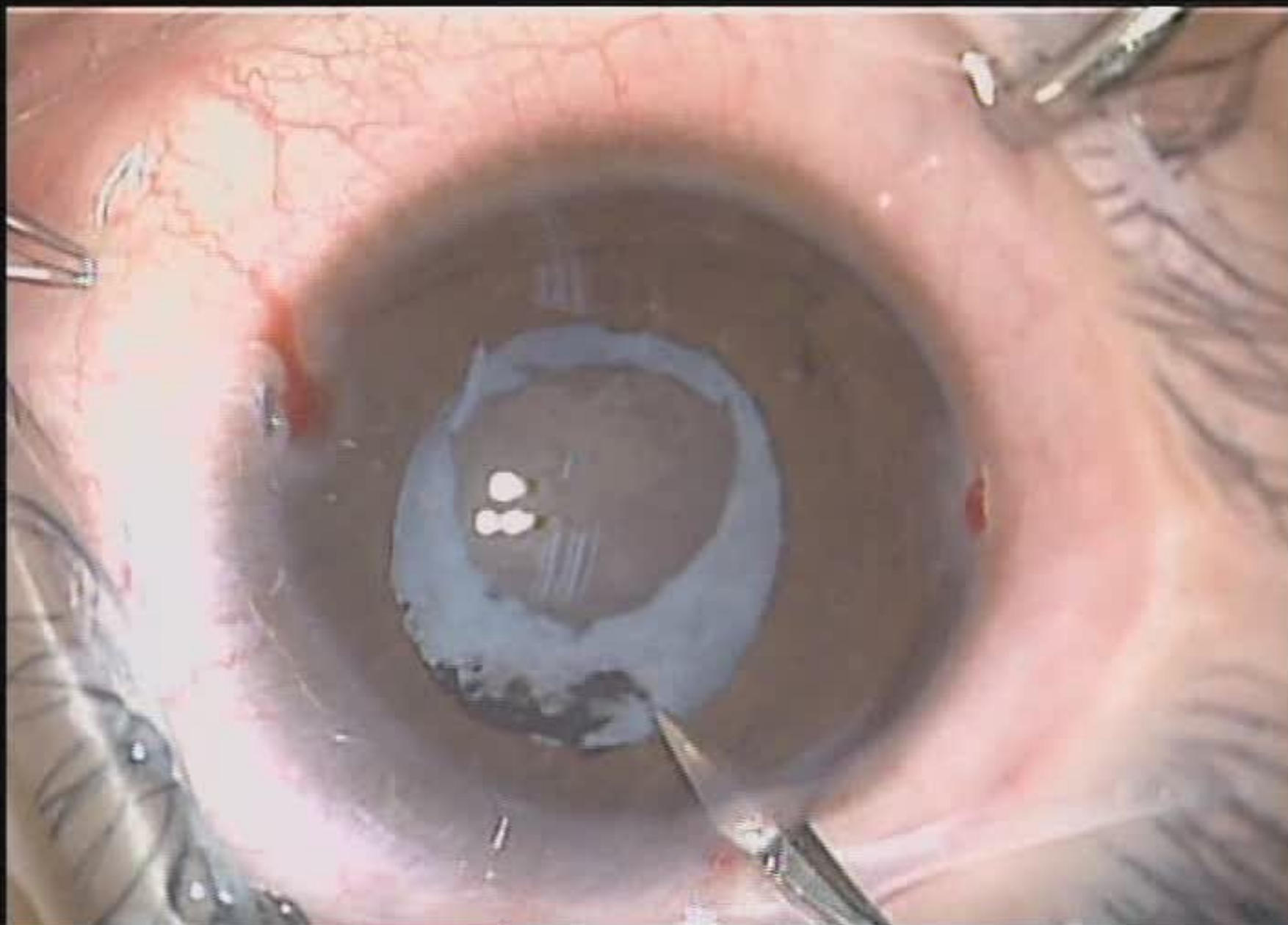

EOS 202
EGYPTIAN OP



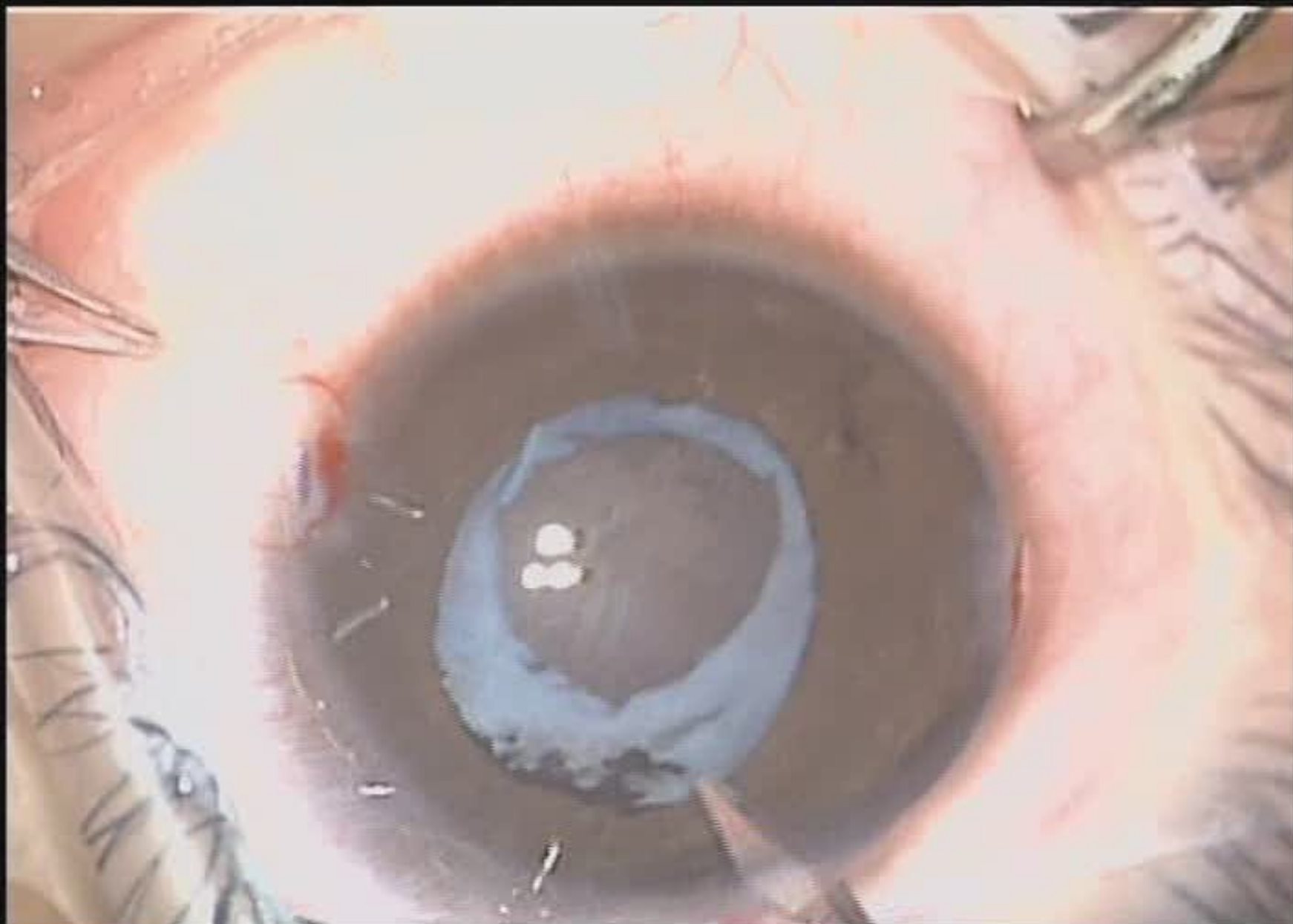

EOS 202
EGYPTIAN OP



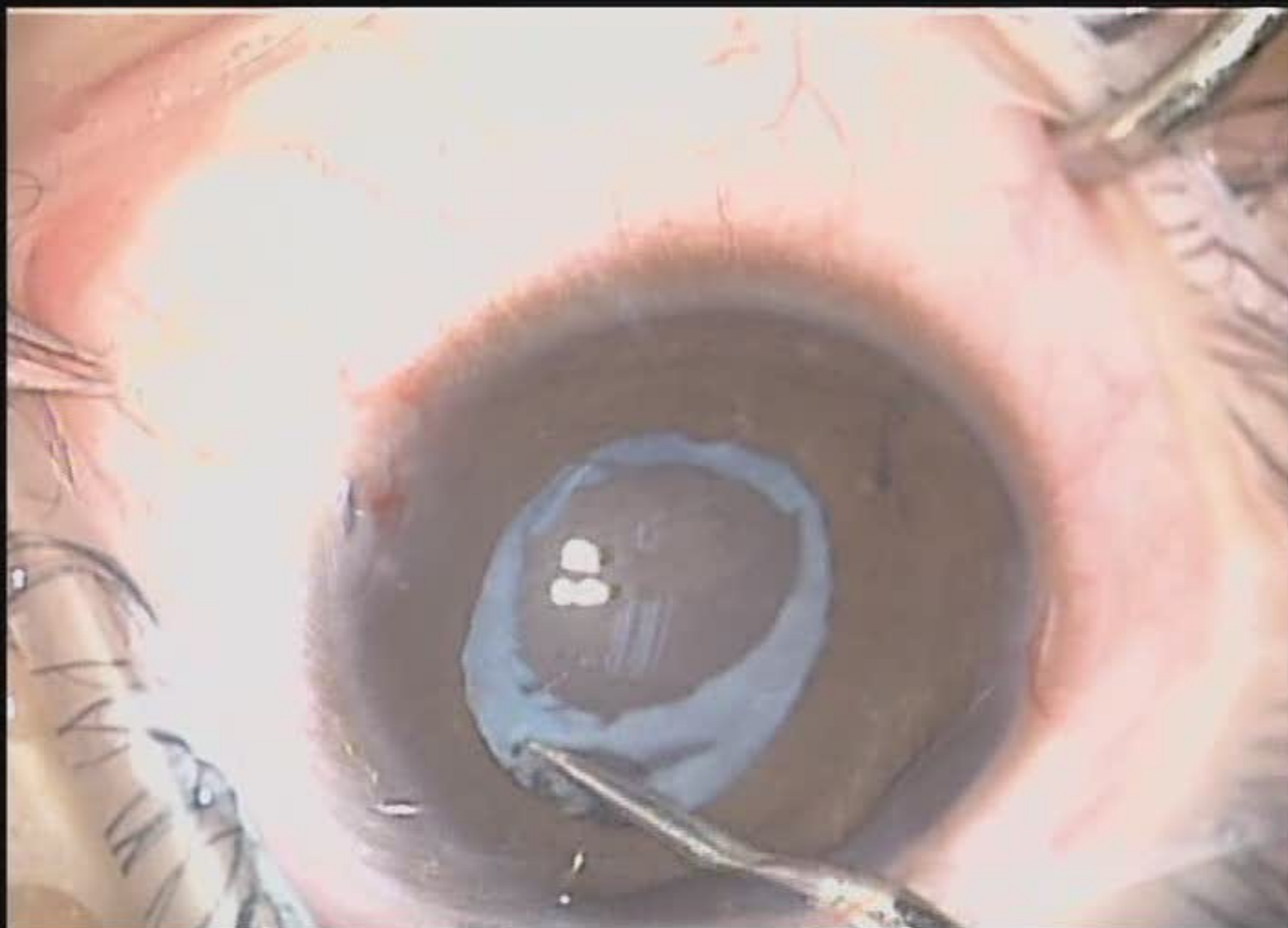

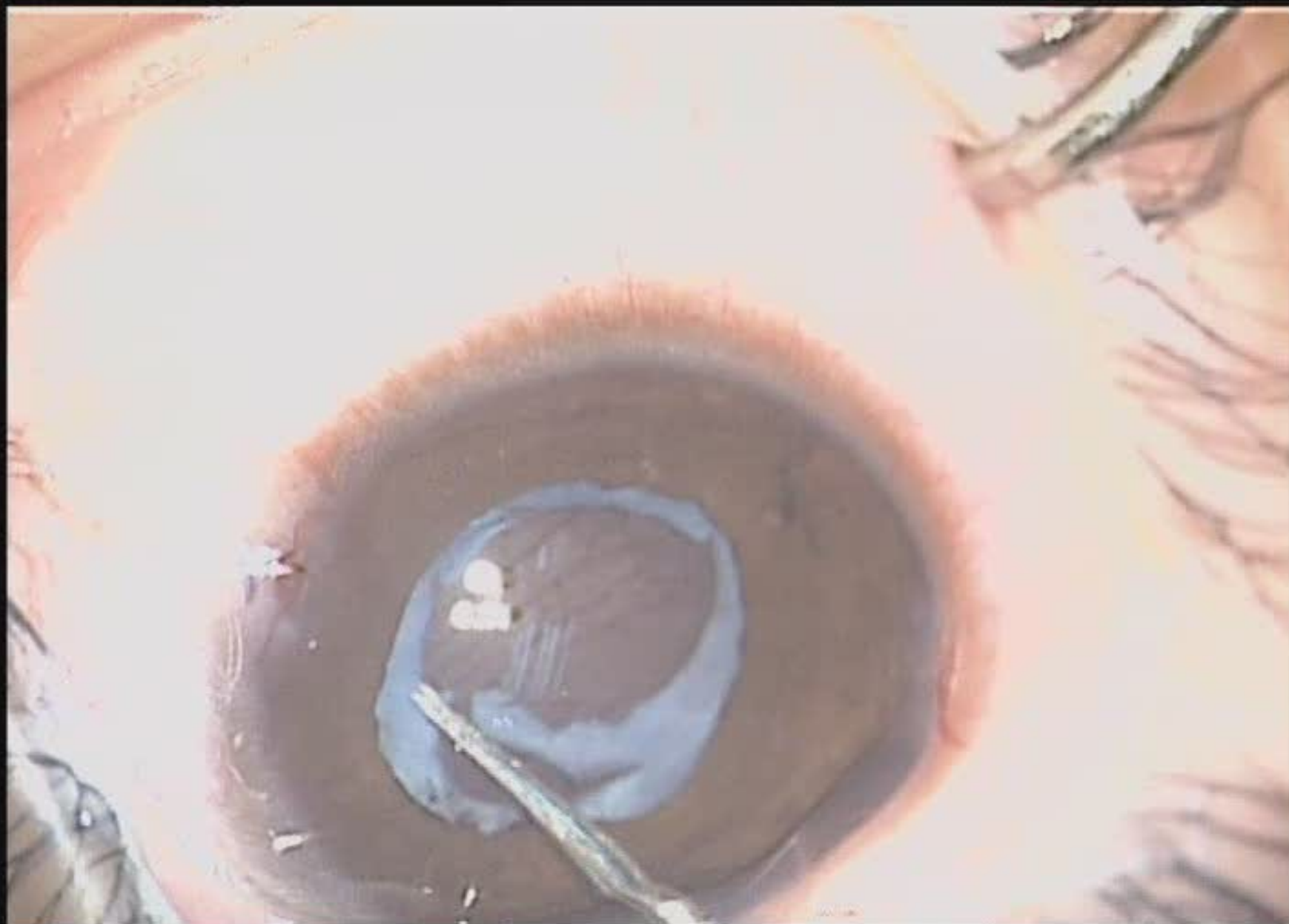

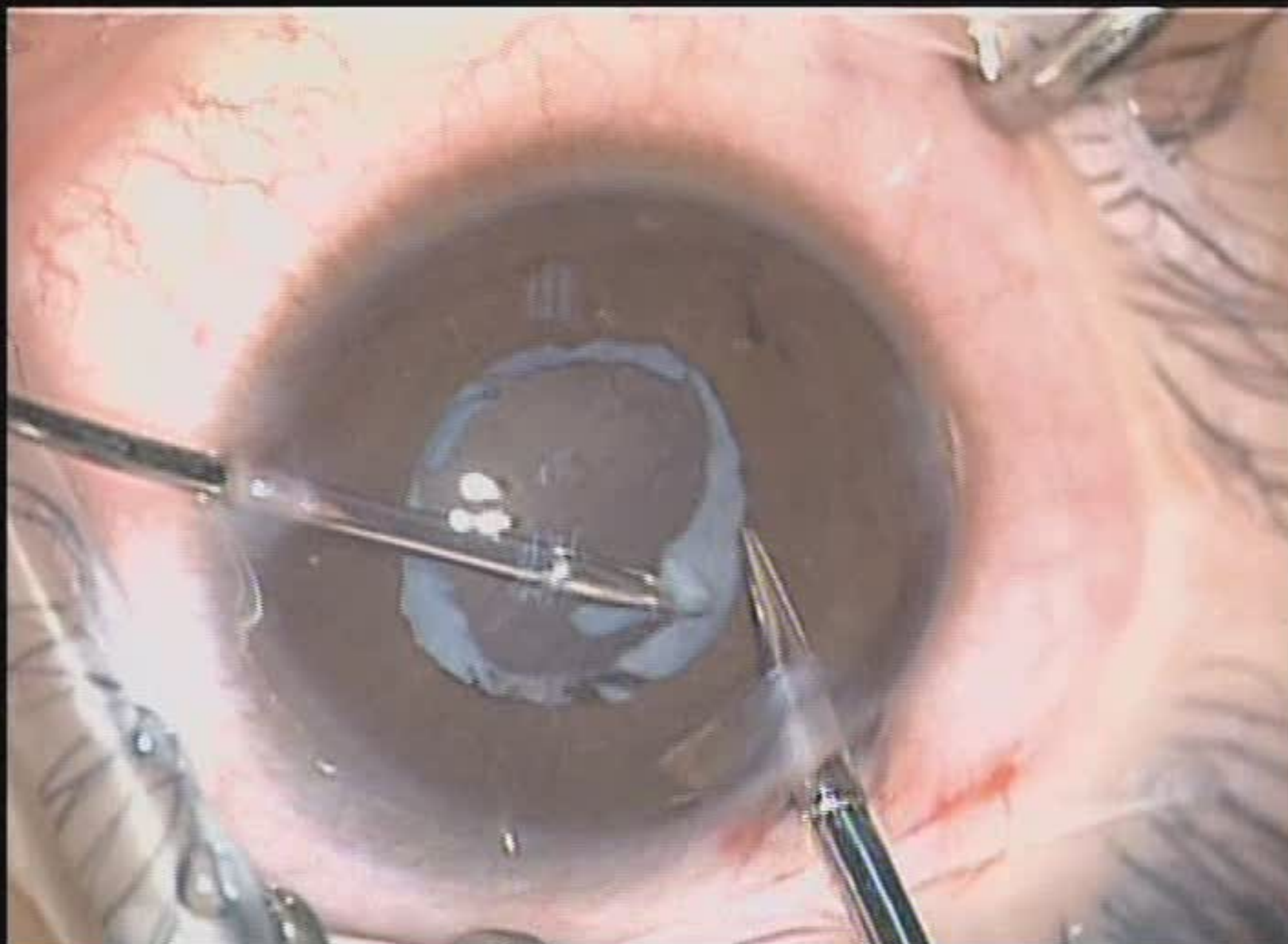

EOS 2023
EGYPTIAN OPHTHALMOLOGY SOCIETY

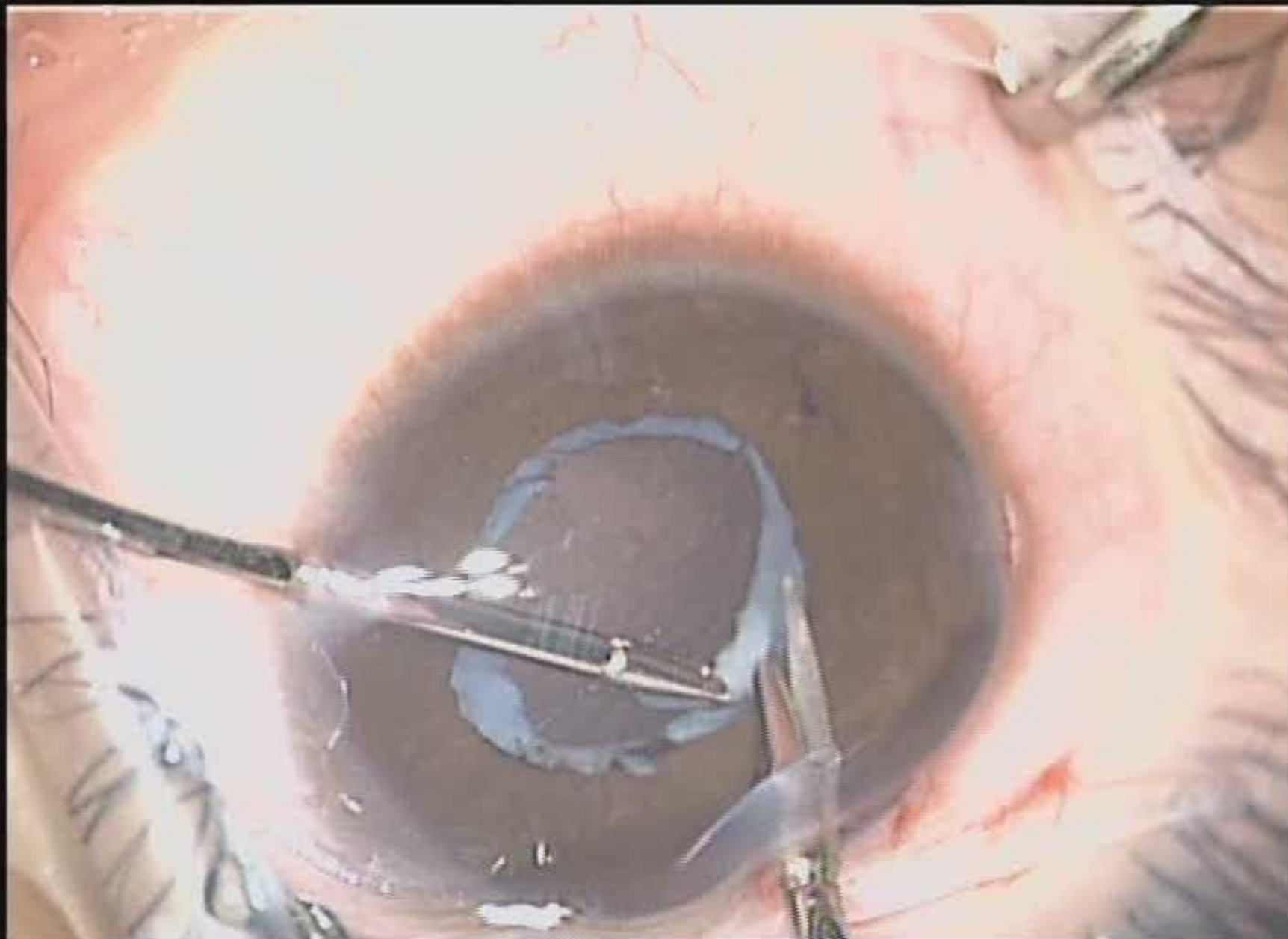

EOS 2024
EGYPTIAN OPTIC



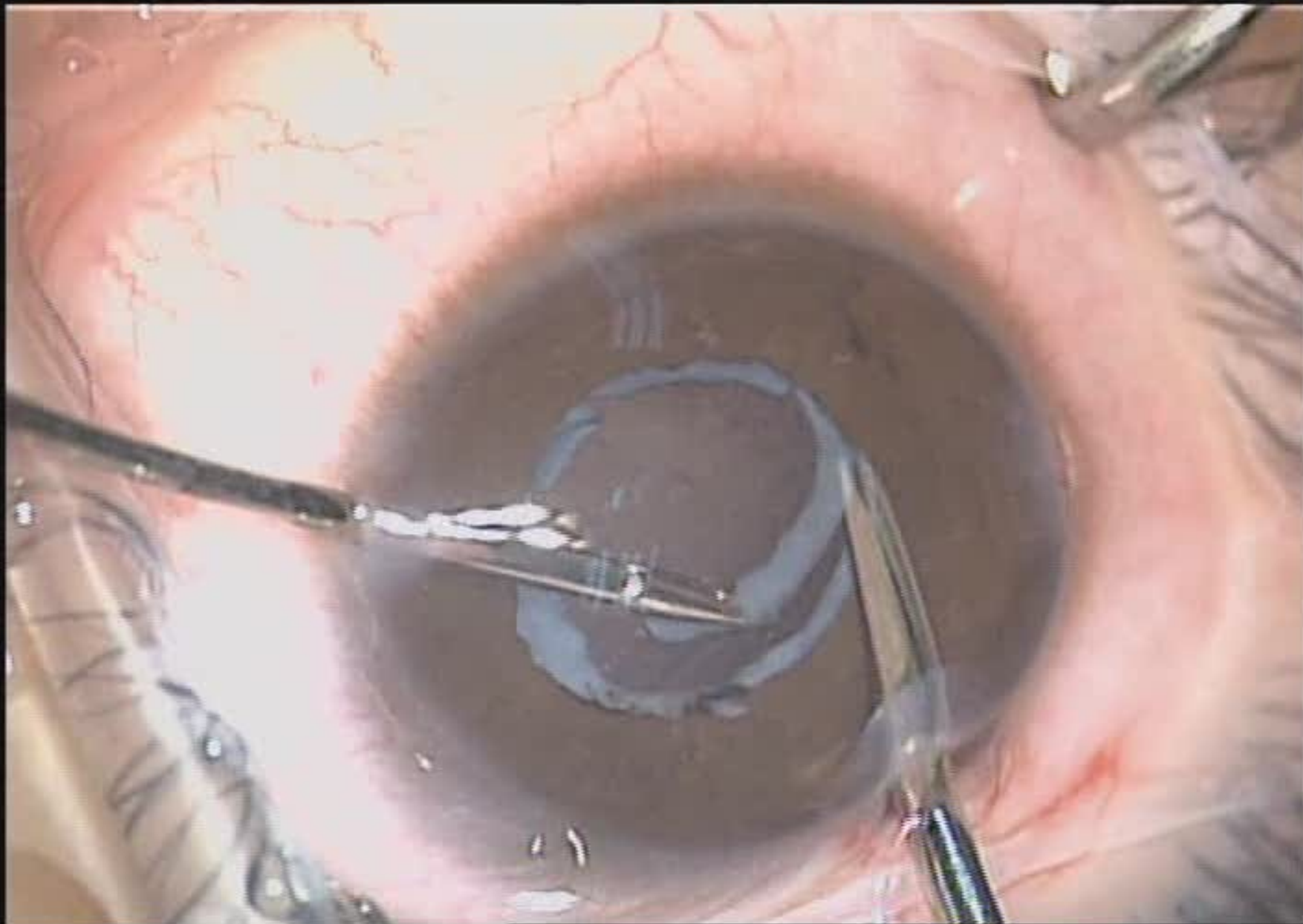

EOS 202
EGYPTIAN OP





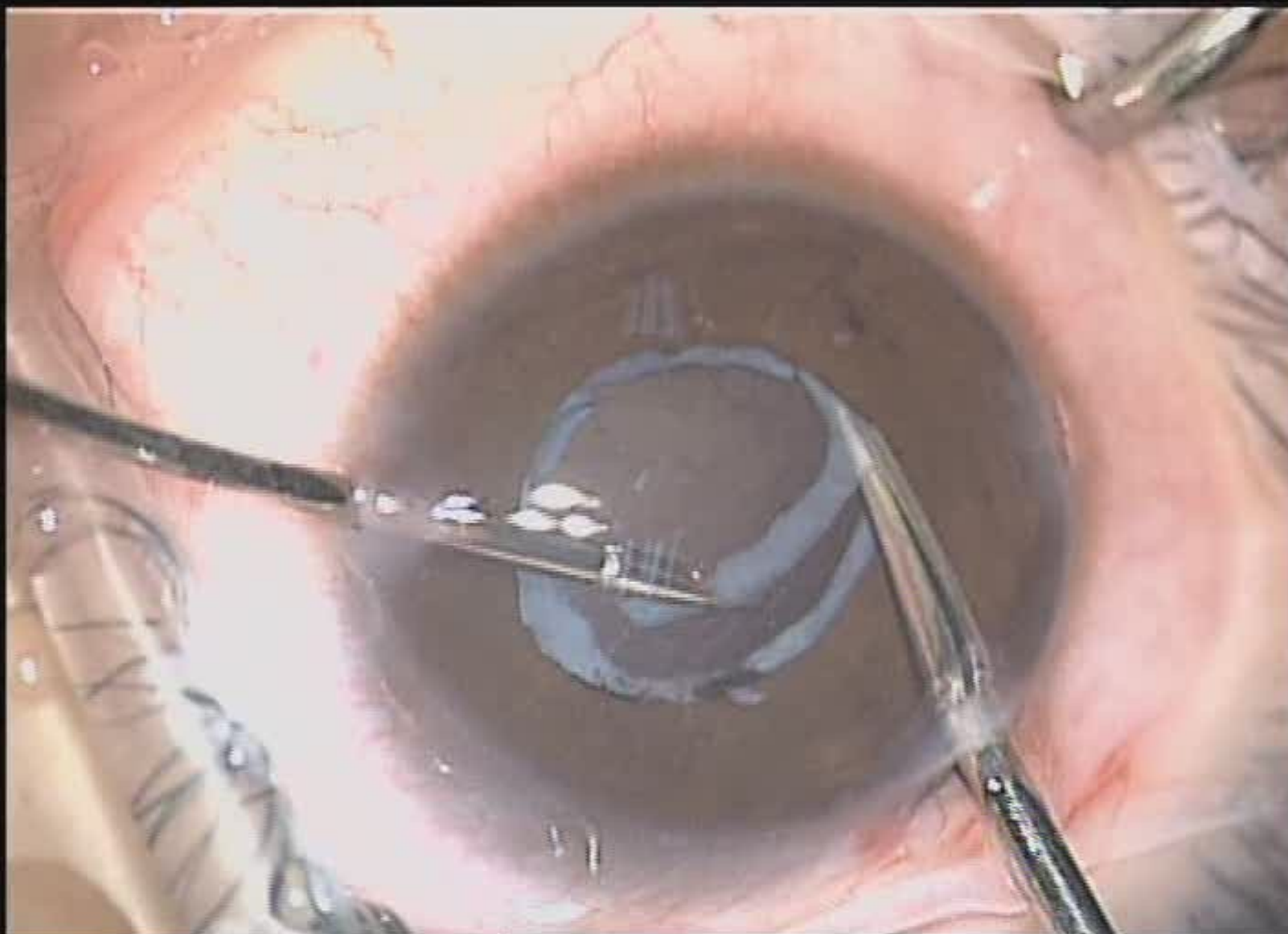

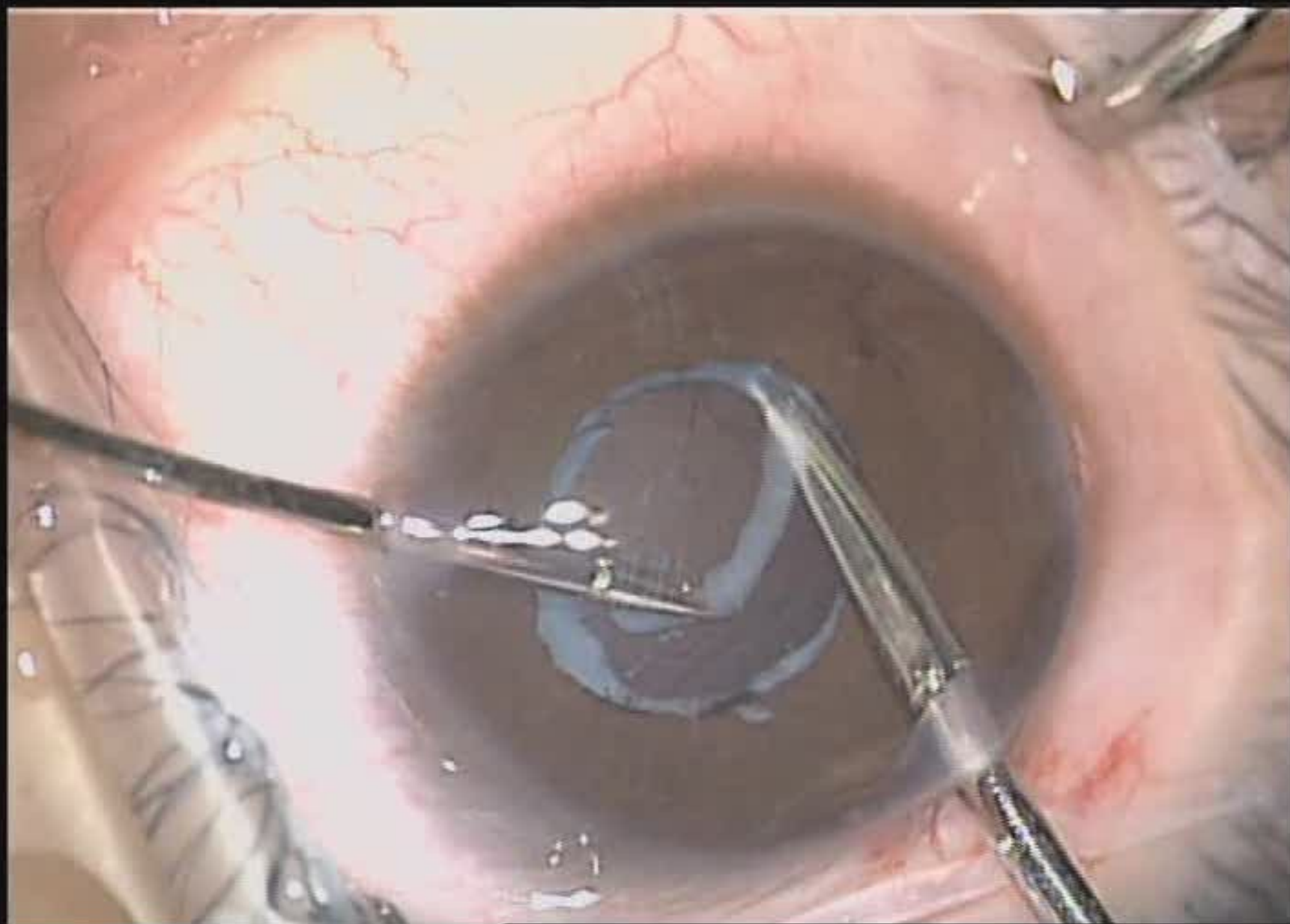

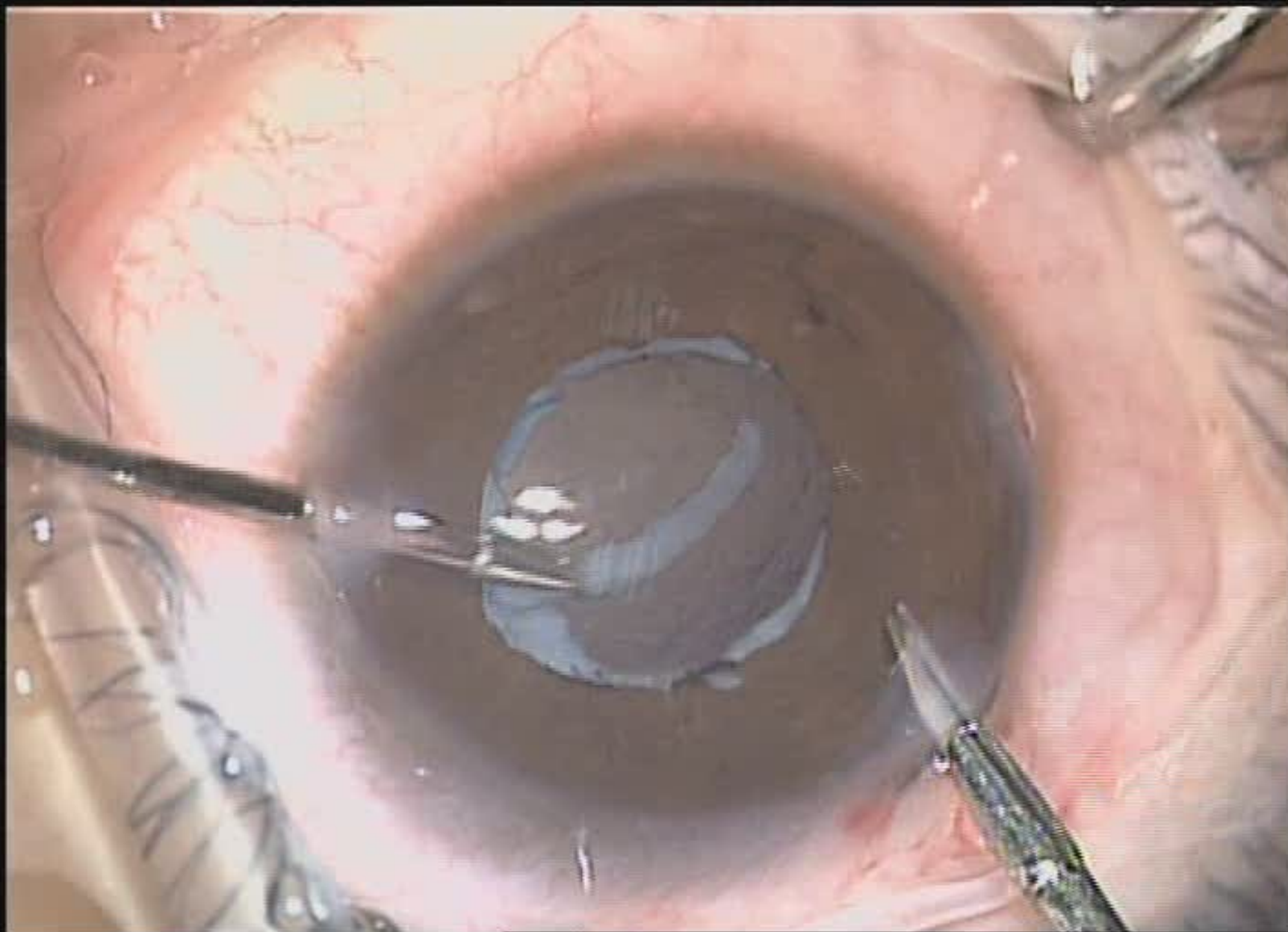

EOS 202
EGYPTIAN OP

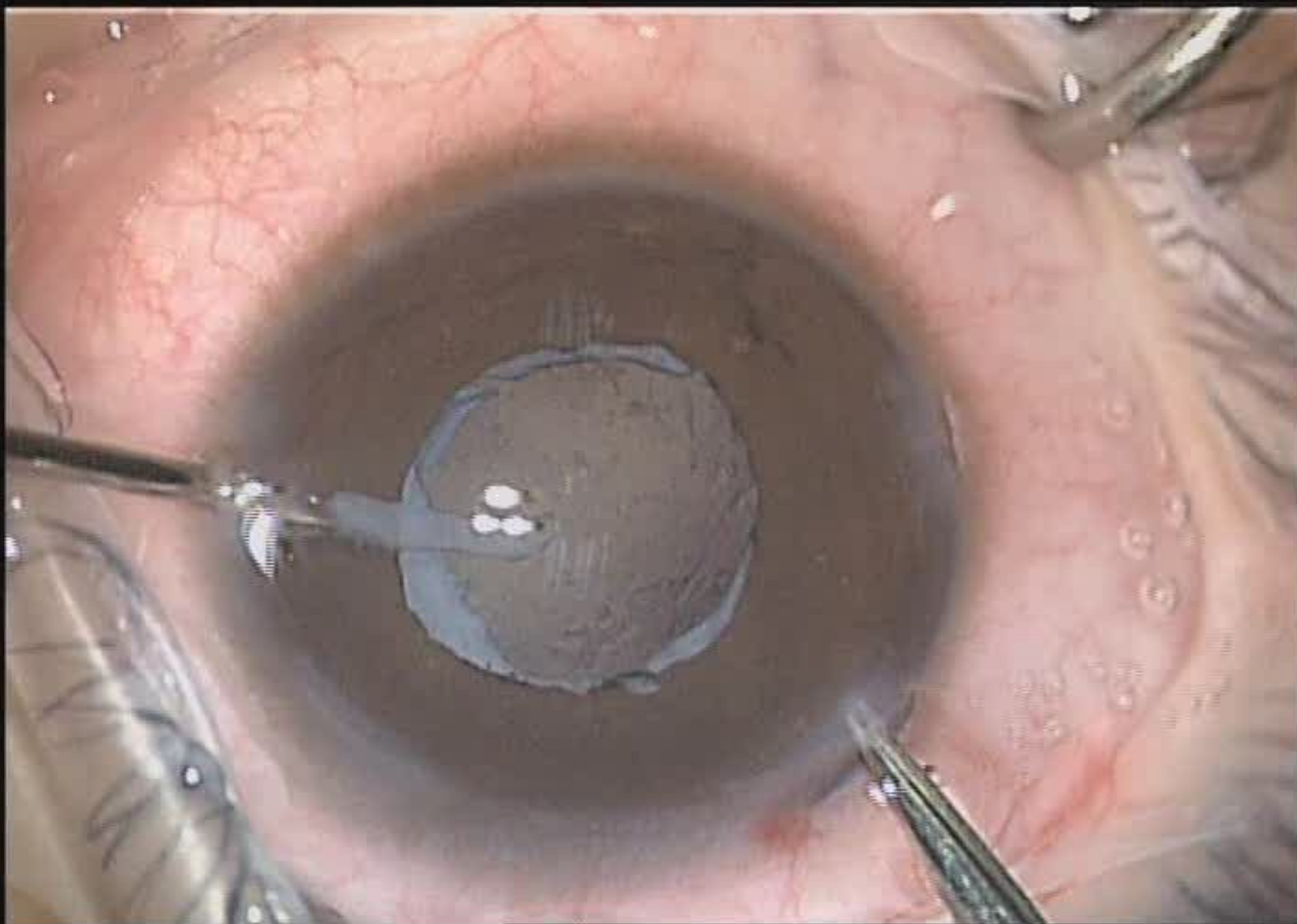

EOS 2025
EGYPTIAN OPH





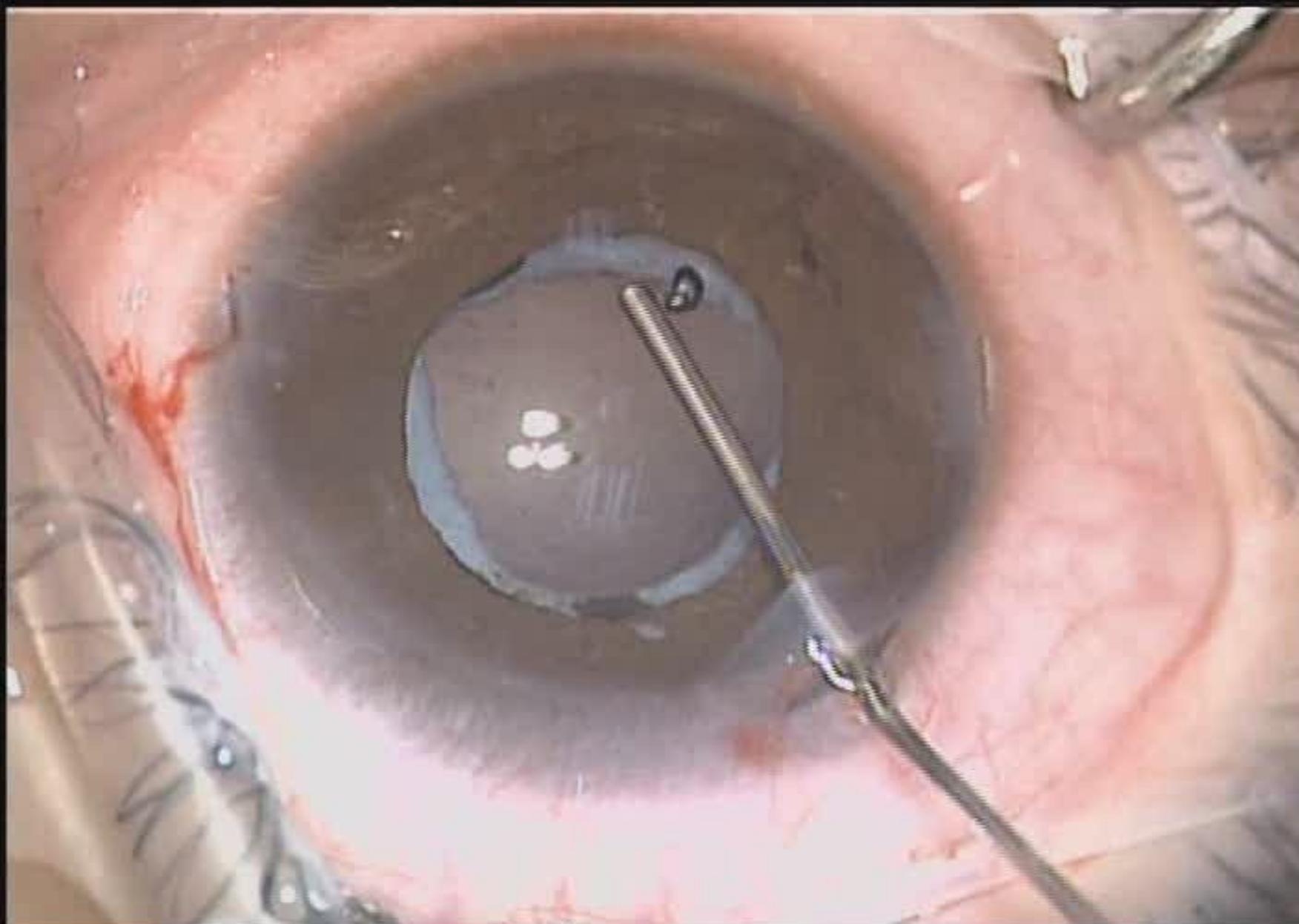

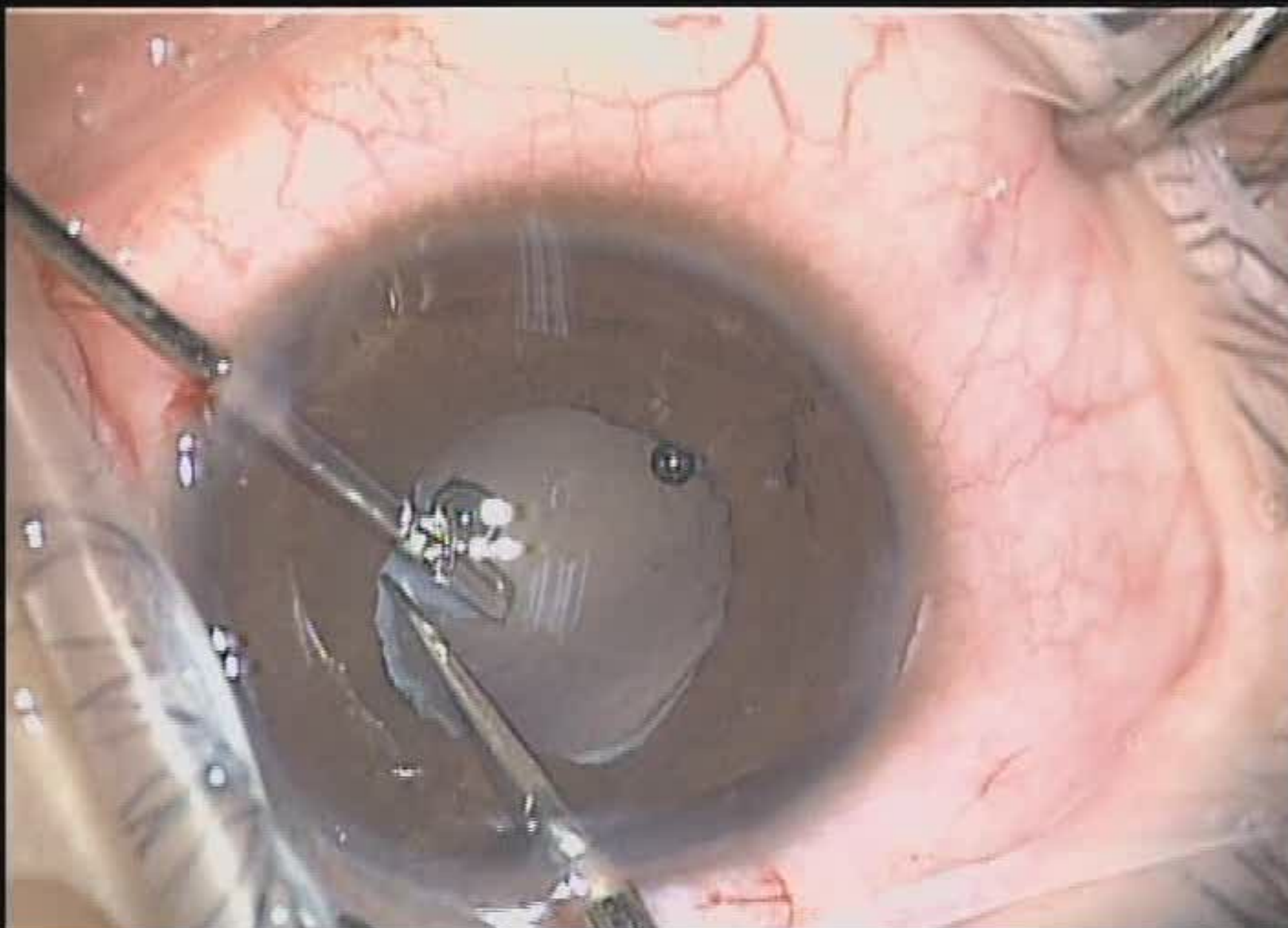

EOS 202
EGYPTIAN OPTIC



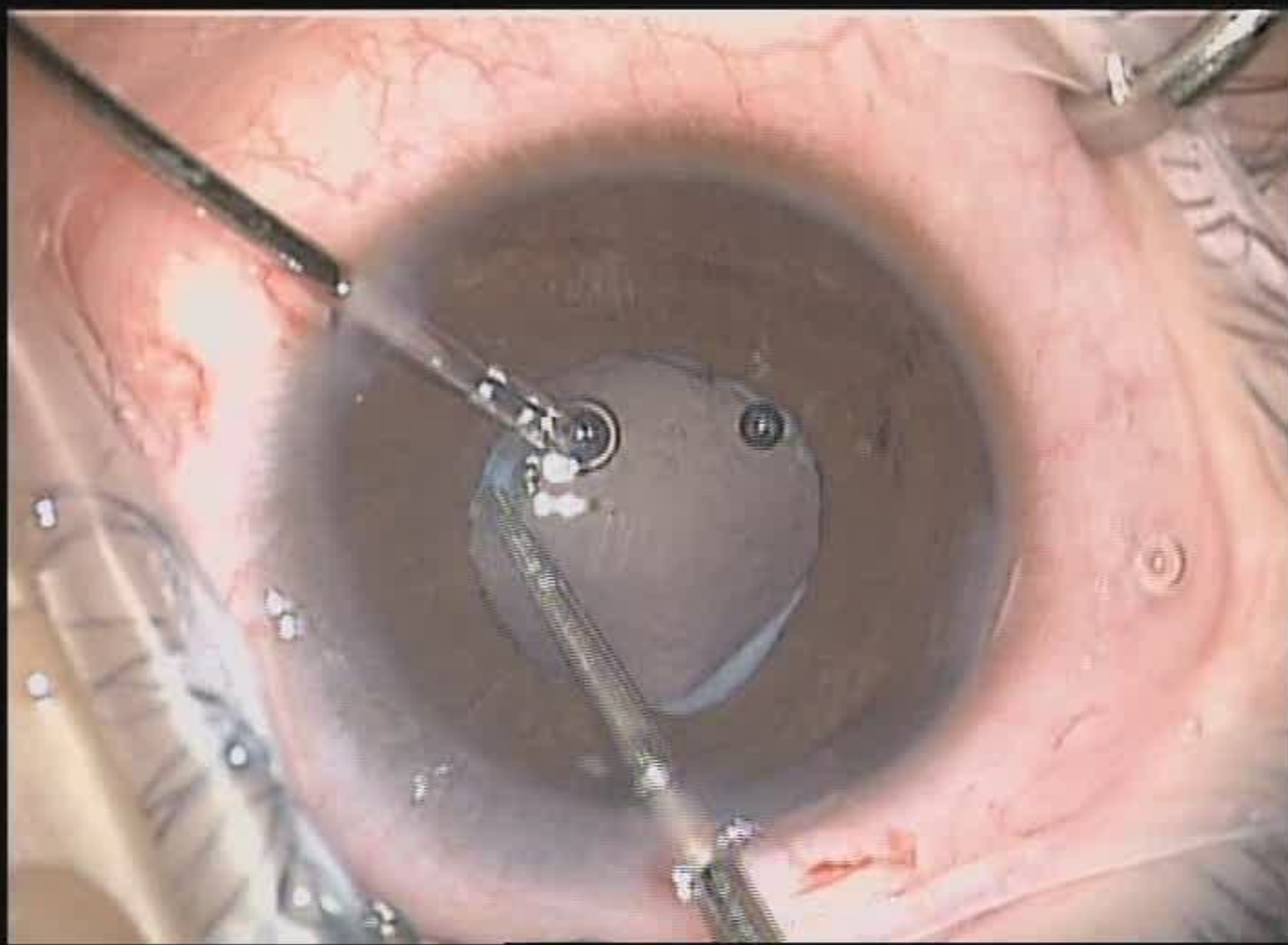

EOS 2023
EGYPTIAN OPHTHALMOLOGY SOCIETY





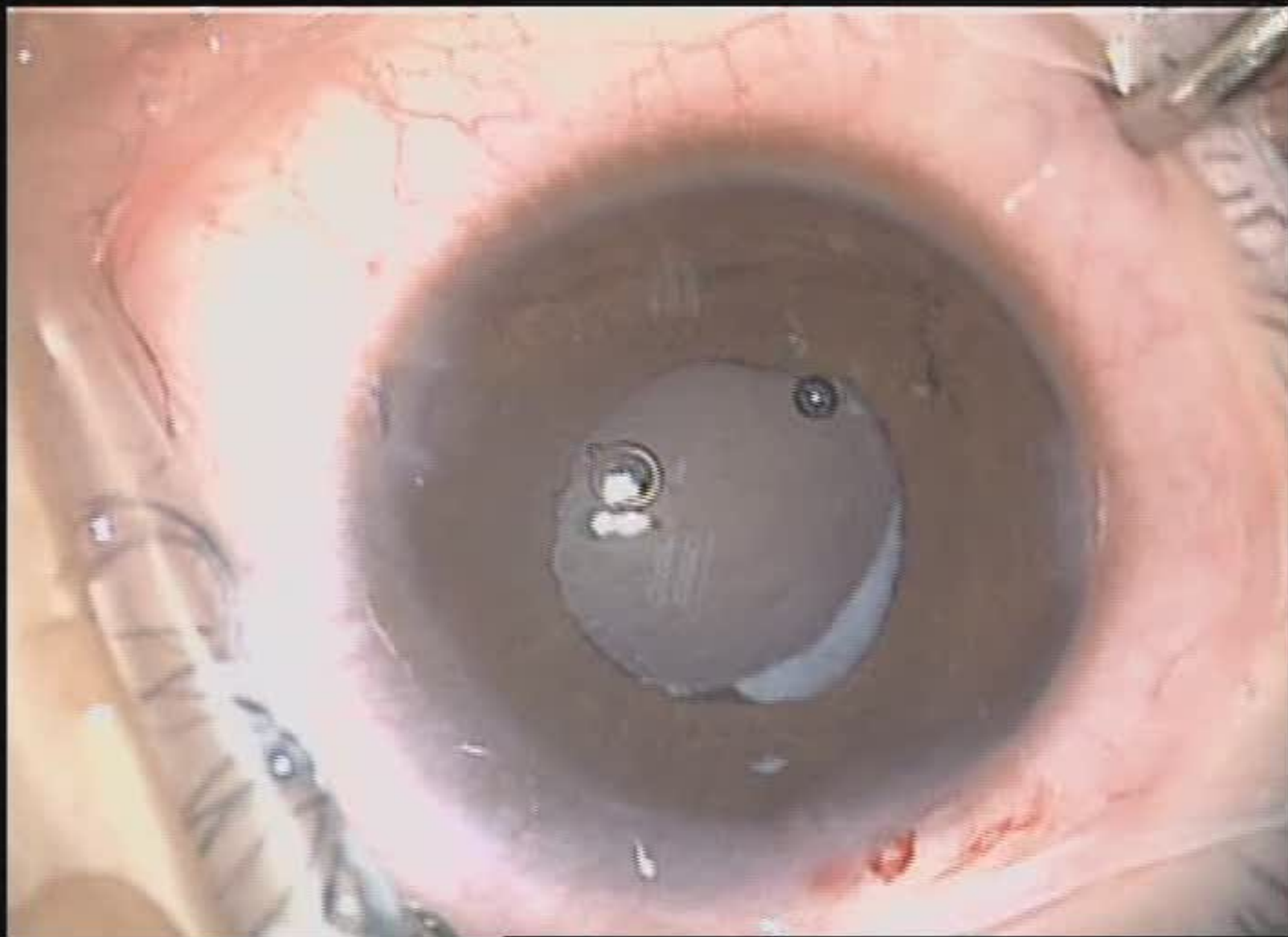

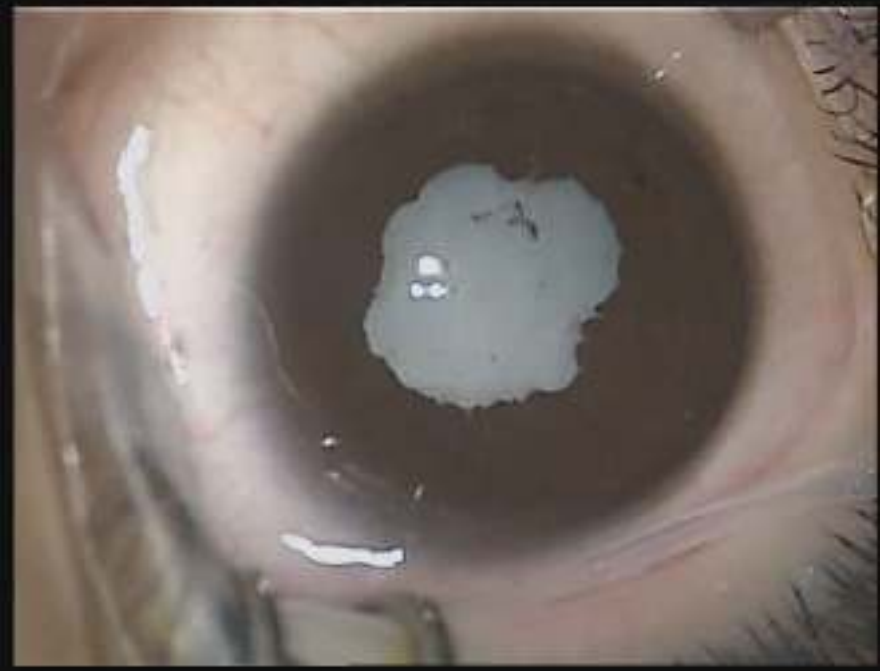

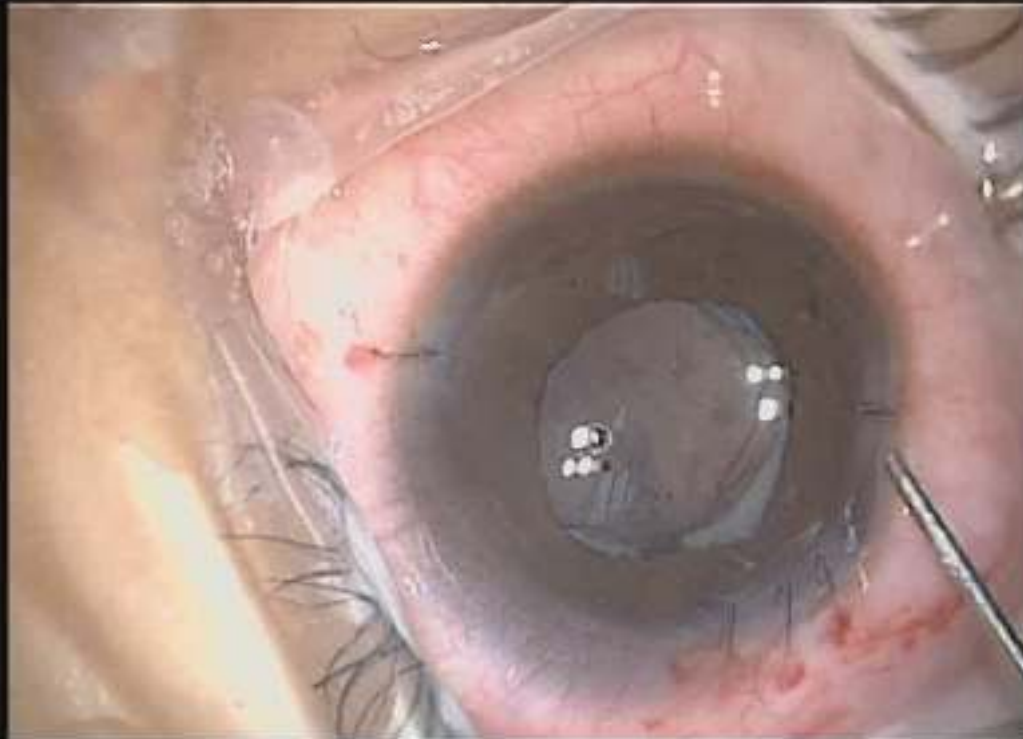

EOS 20
EGYPTIAN

Total post. Synechia with fibrotic calcified anterior capsule





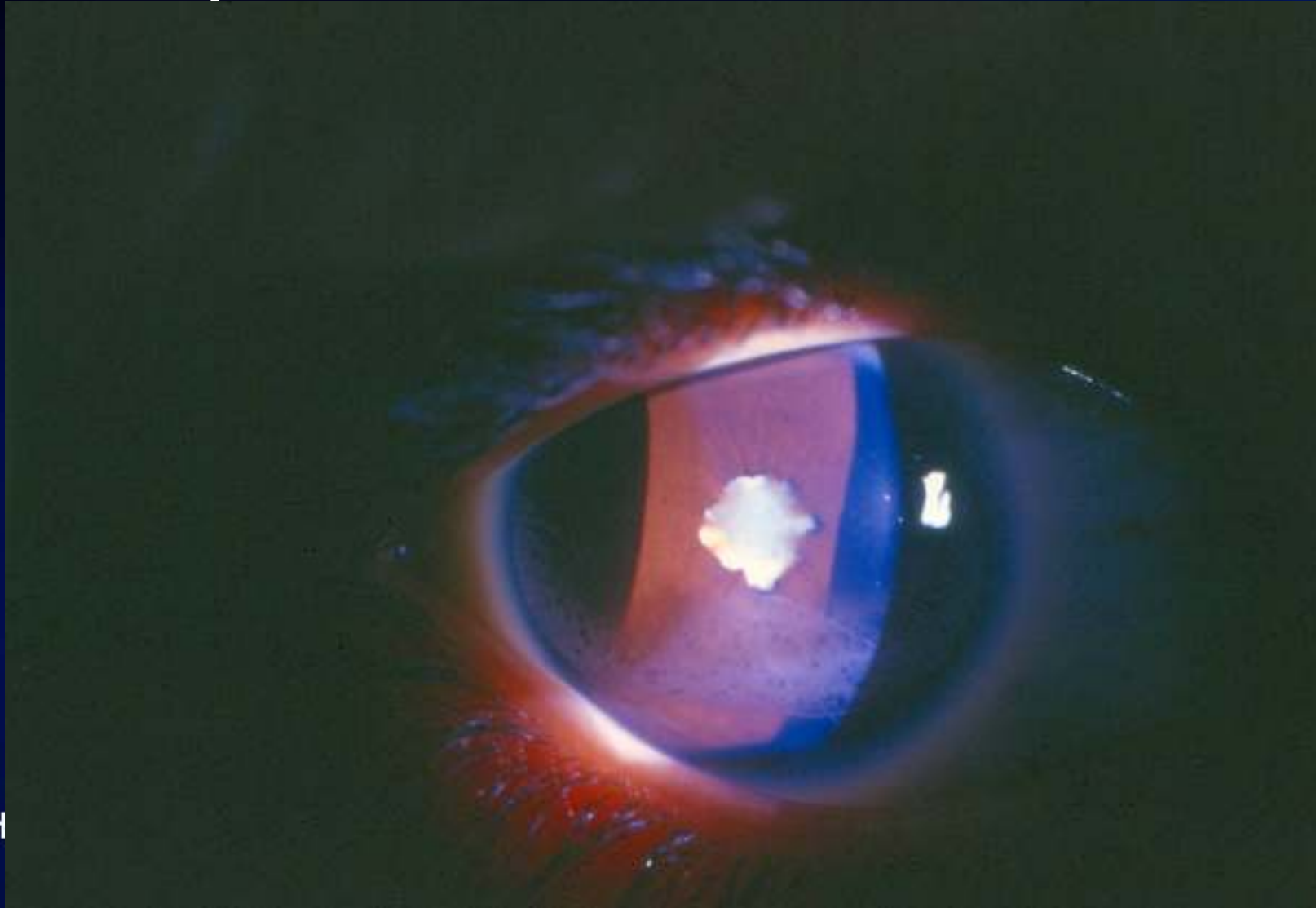

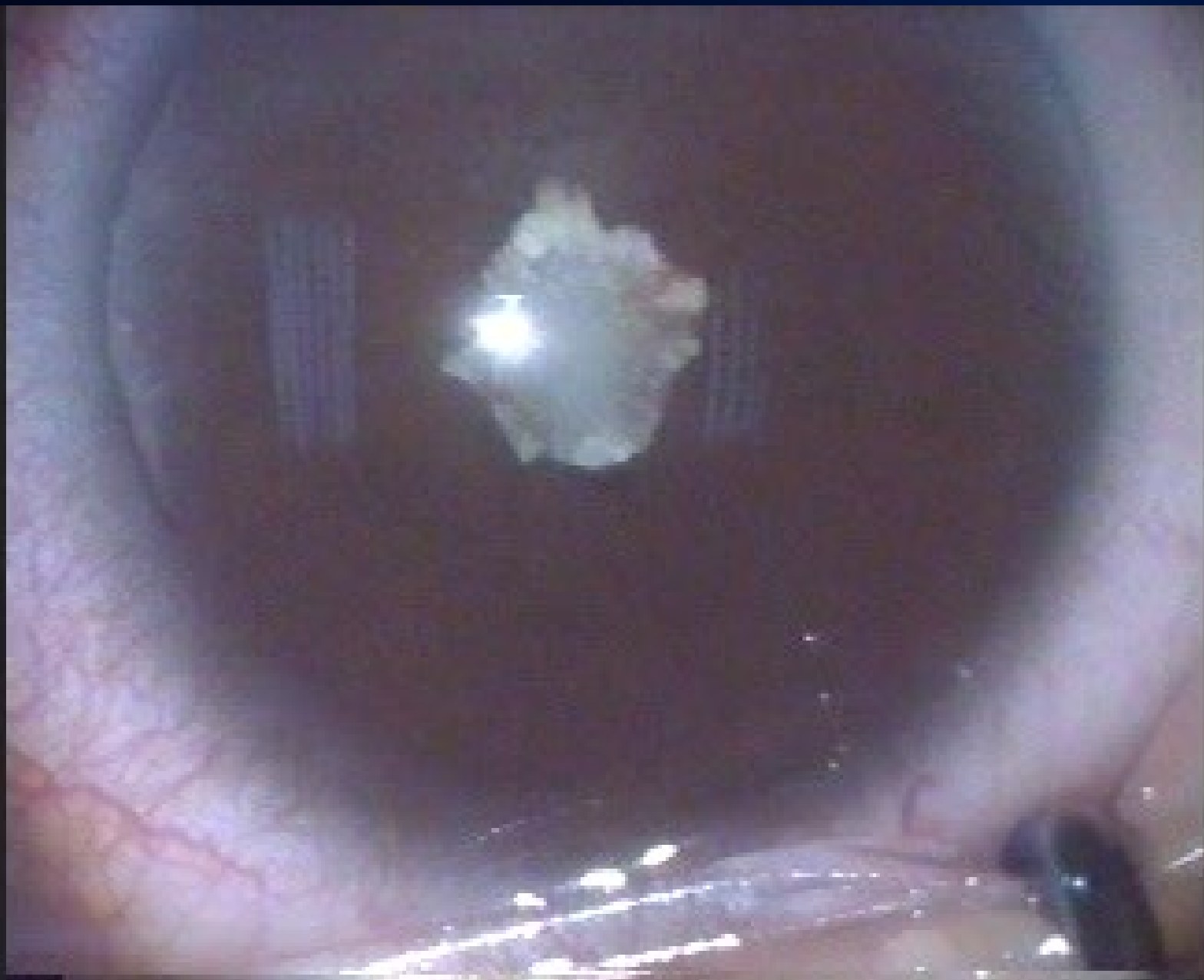

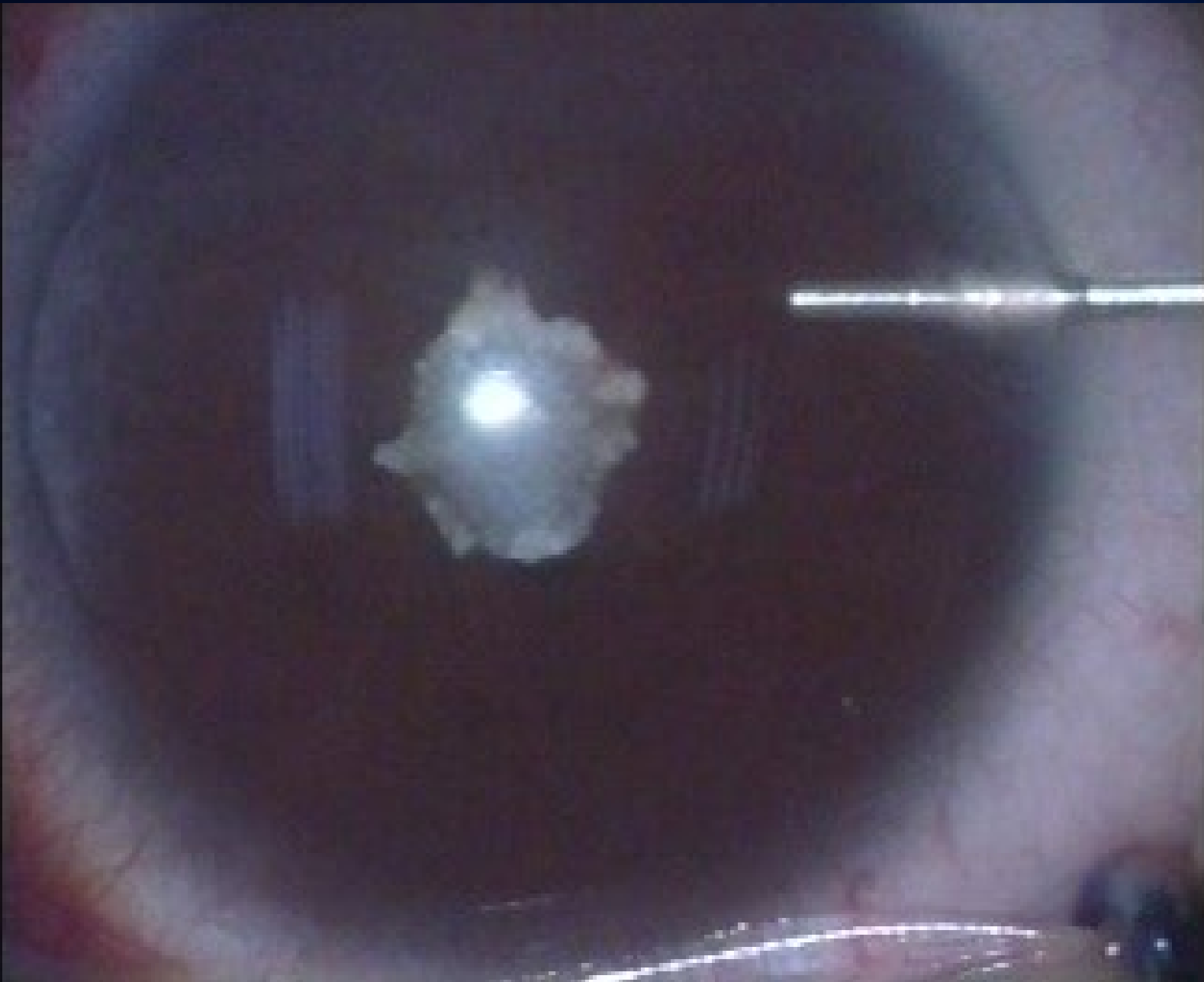

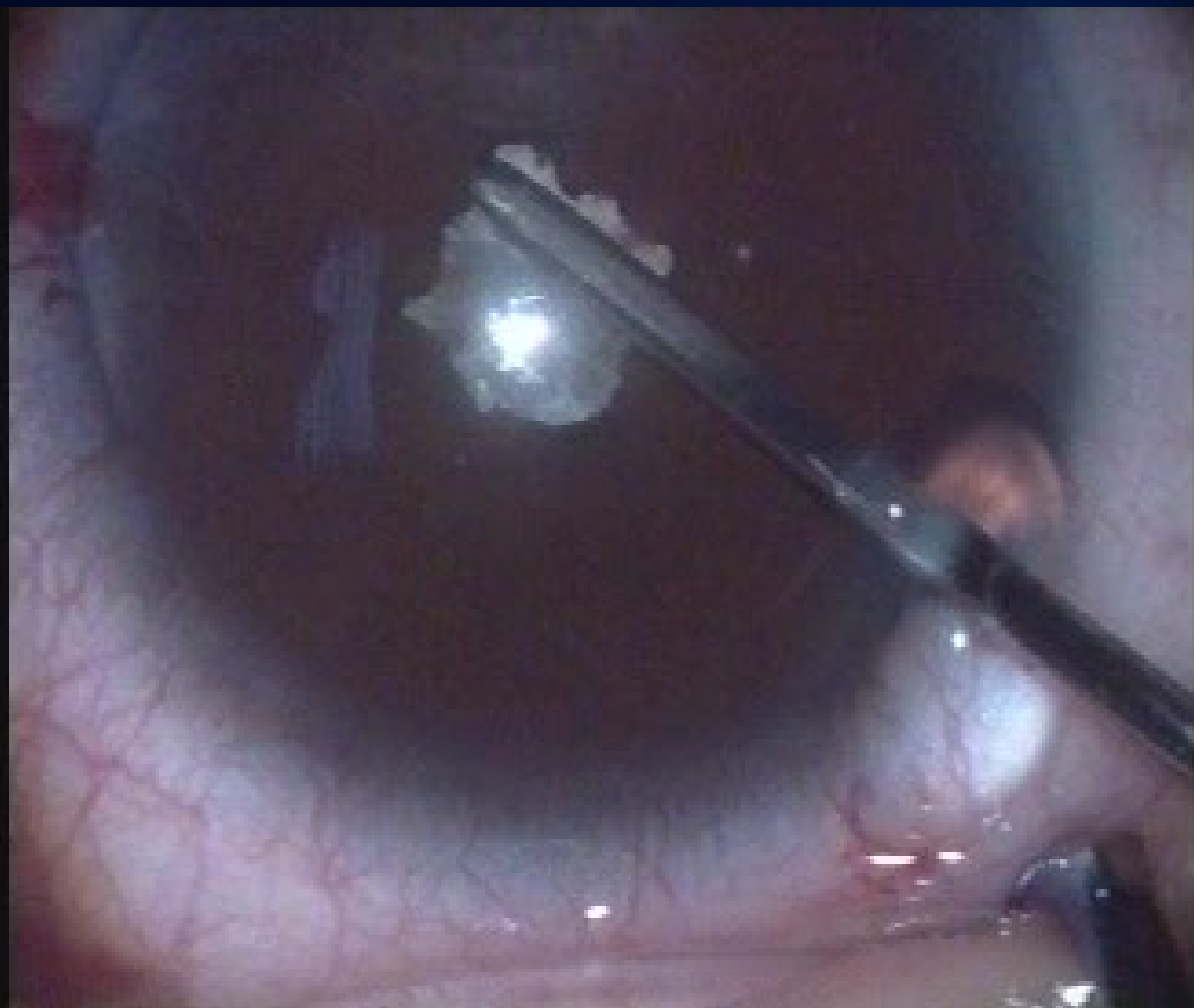

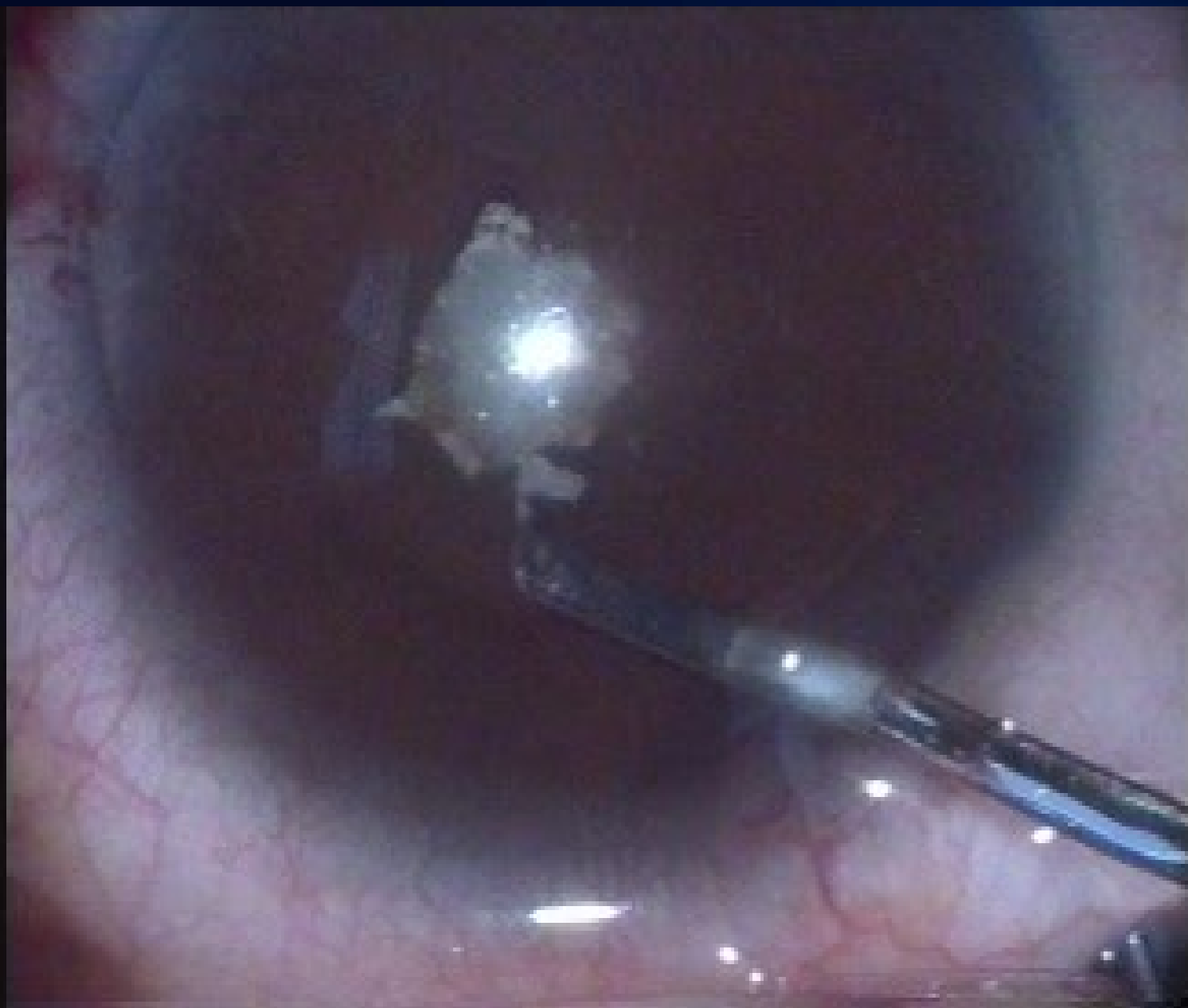

EOS 2025

EGYPTIAN OPHTHALMOLOGICAL SOCIETY



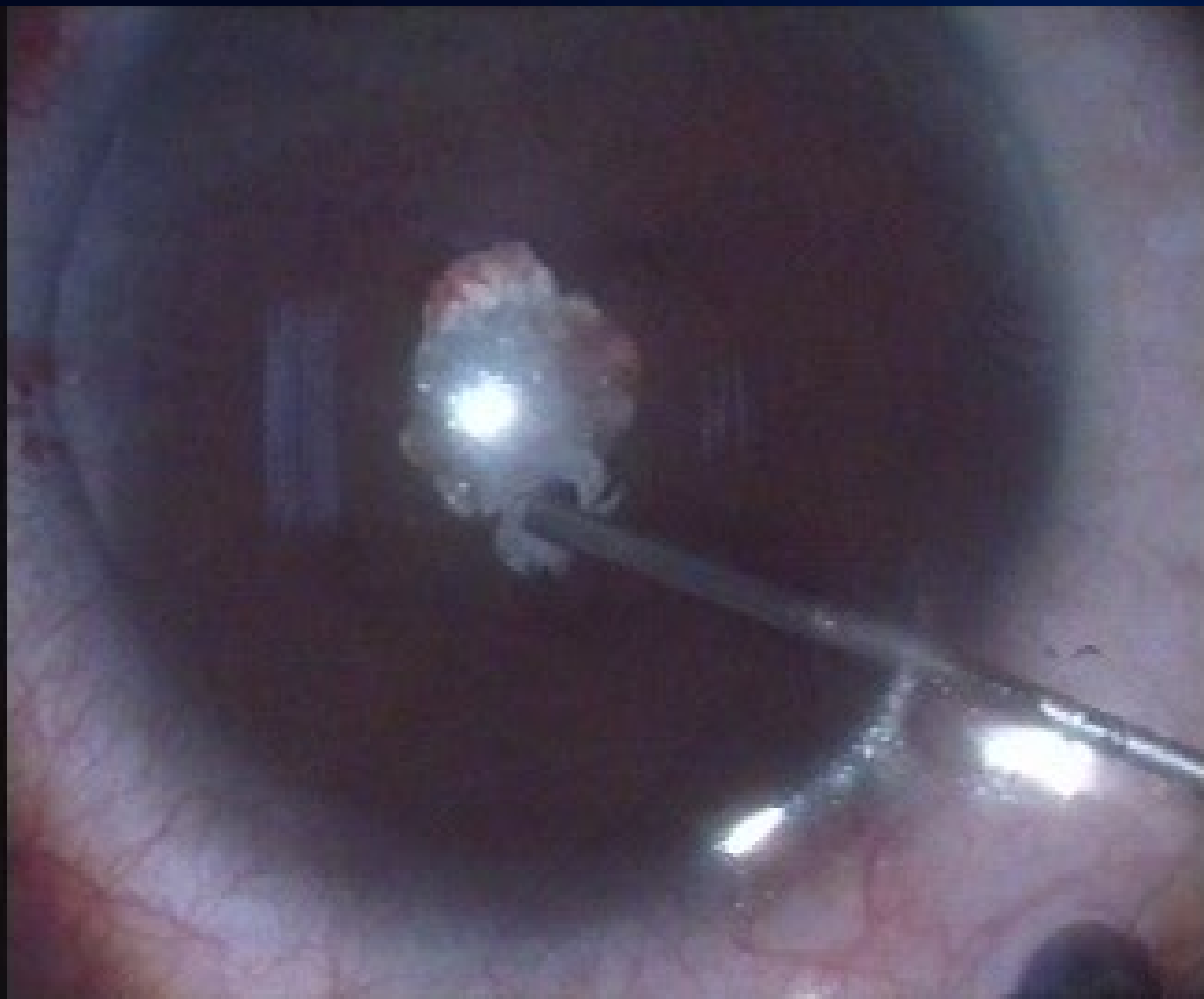

EOS 2025
EGYPTIAN OPHTH/





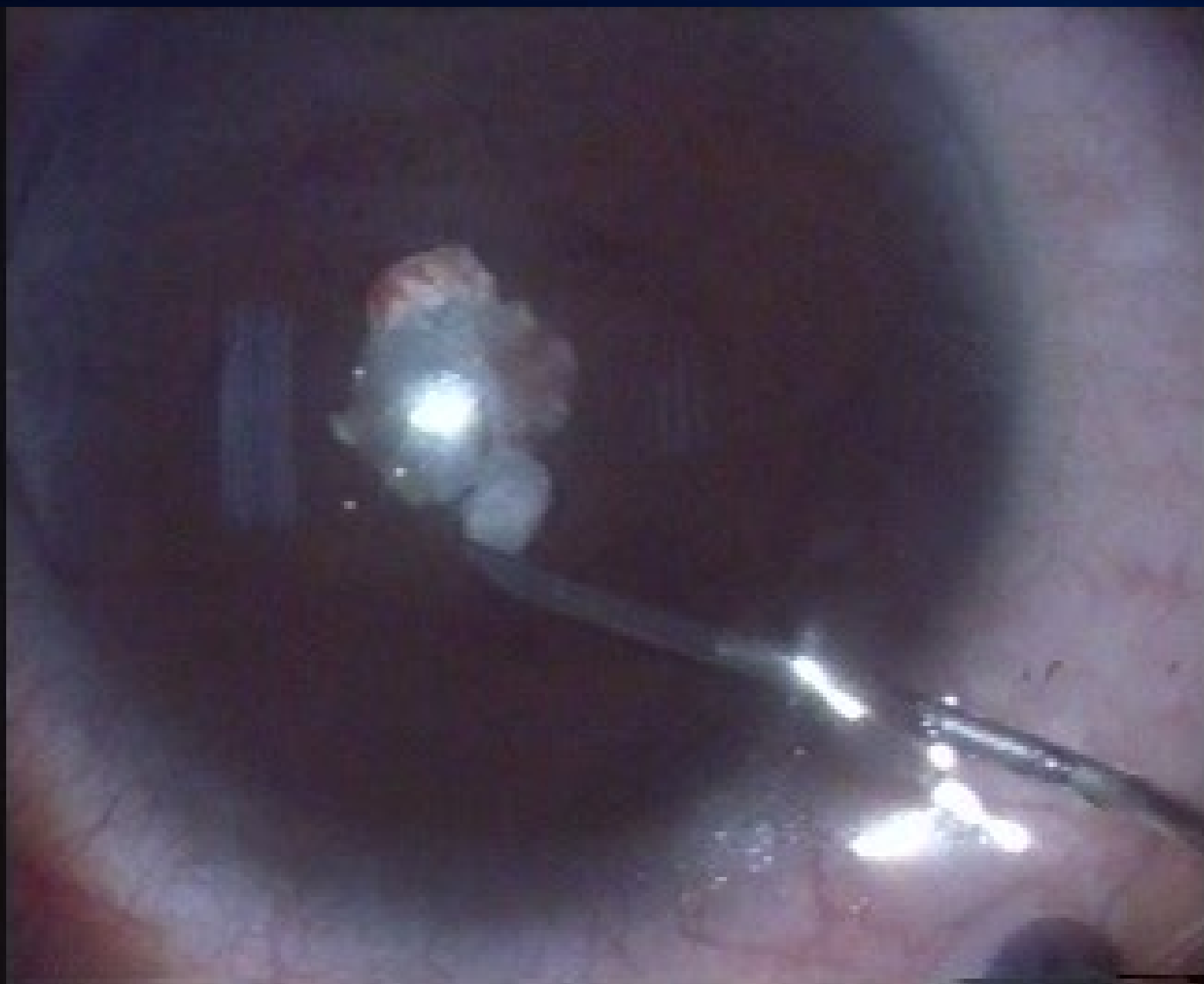

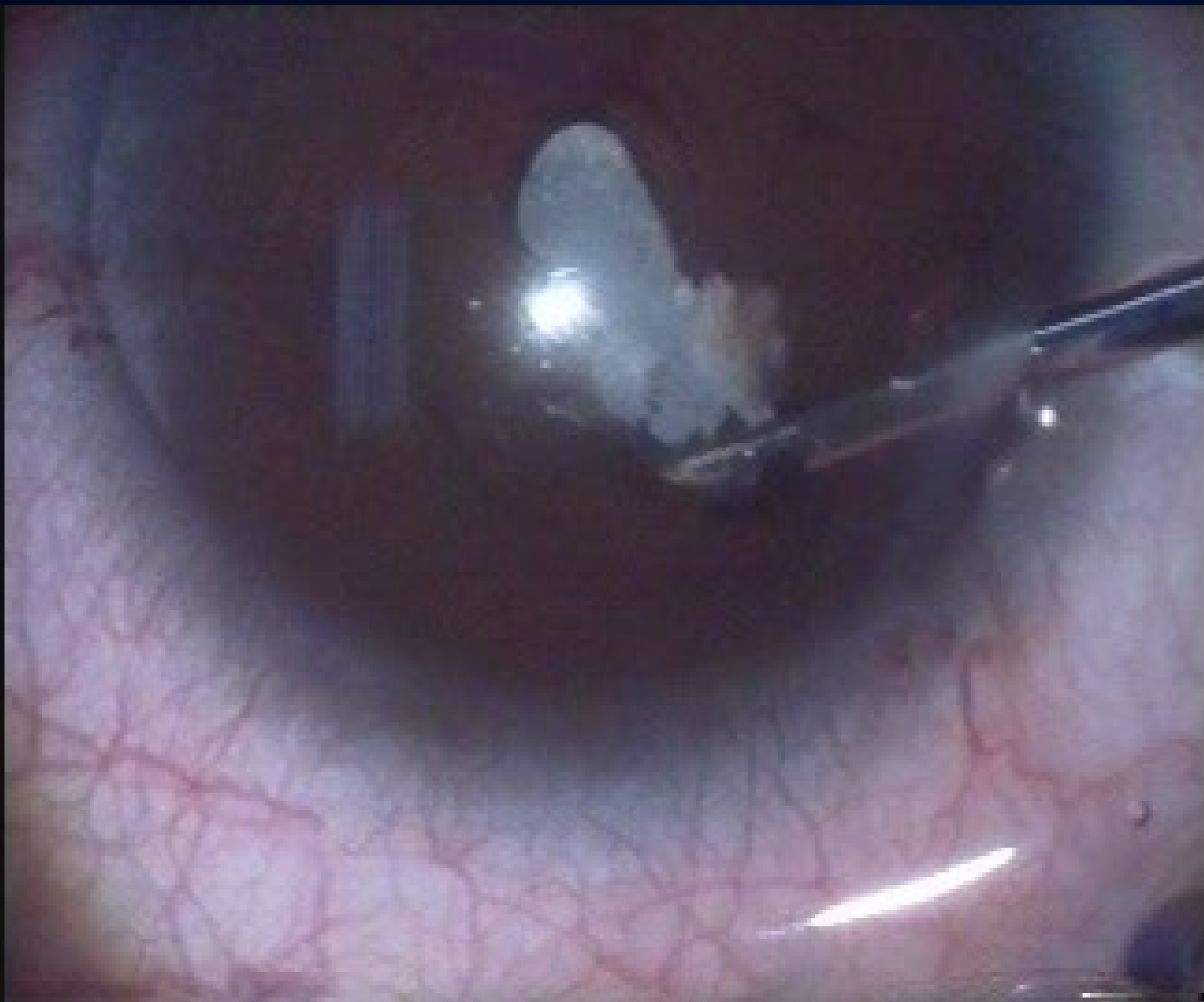

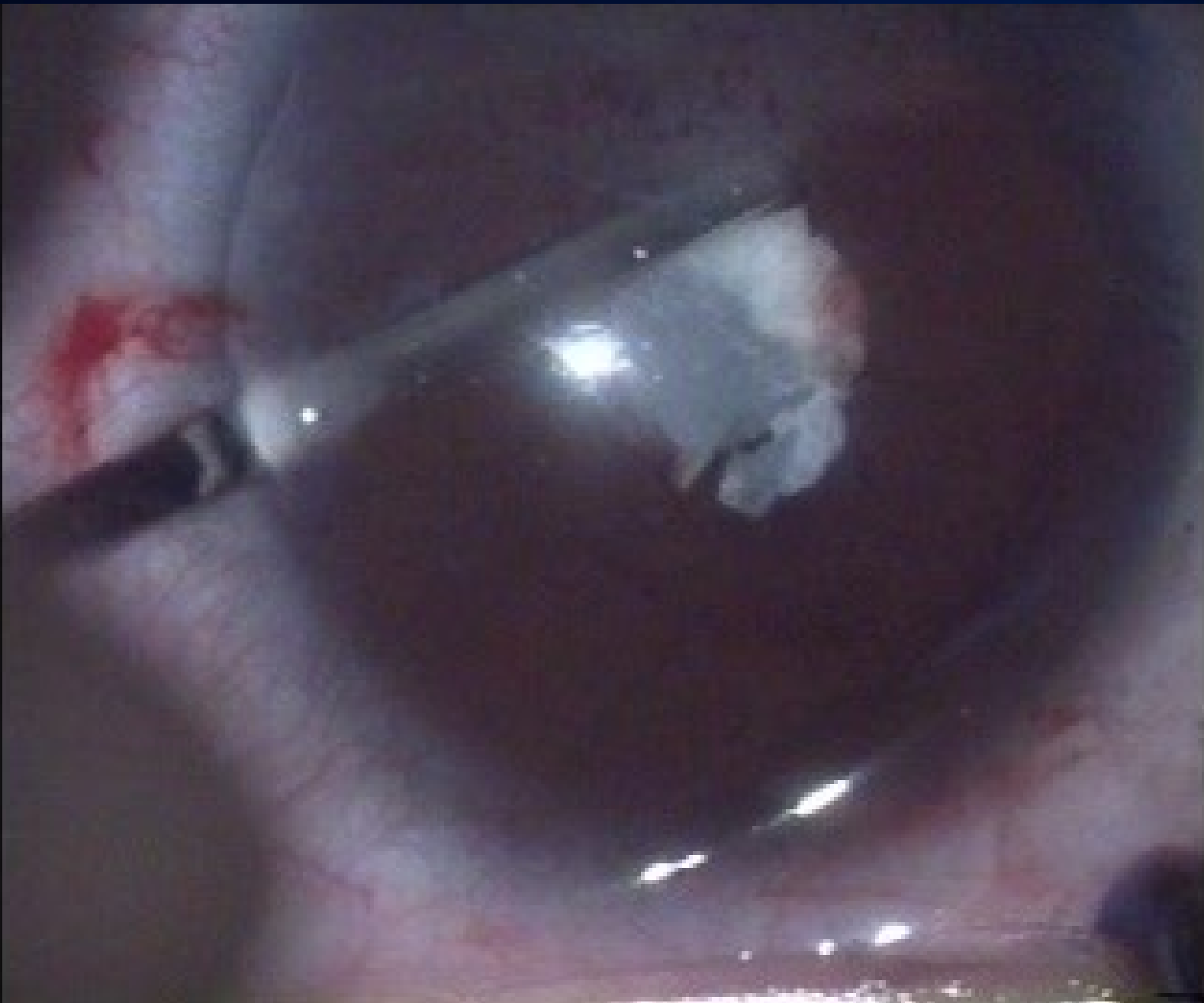

EOS 2025
EGYPTIAN OPH



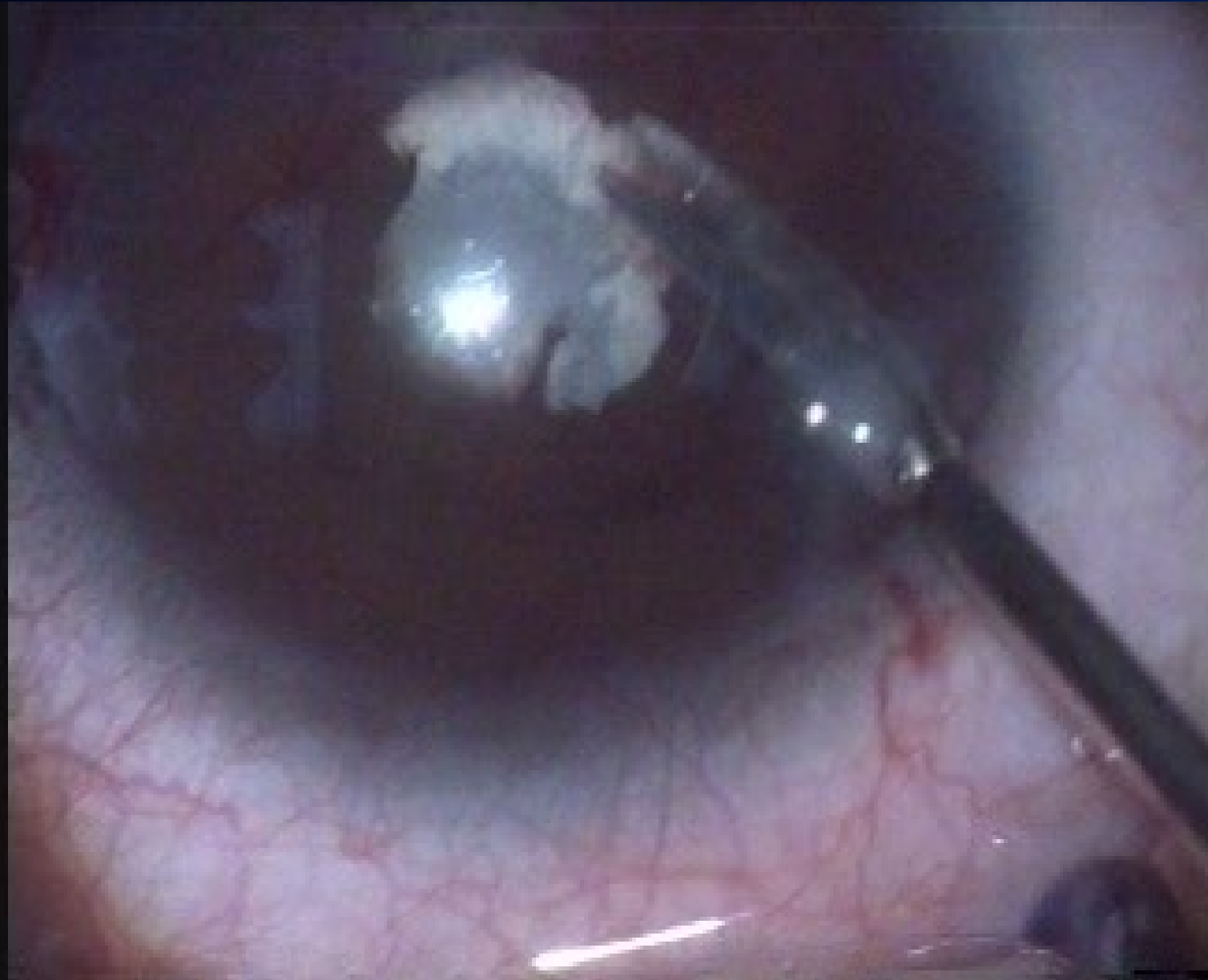

EOS 2025

EGYPTIAN OPHTHALMOLOGICAL SOCIETY



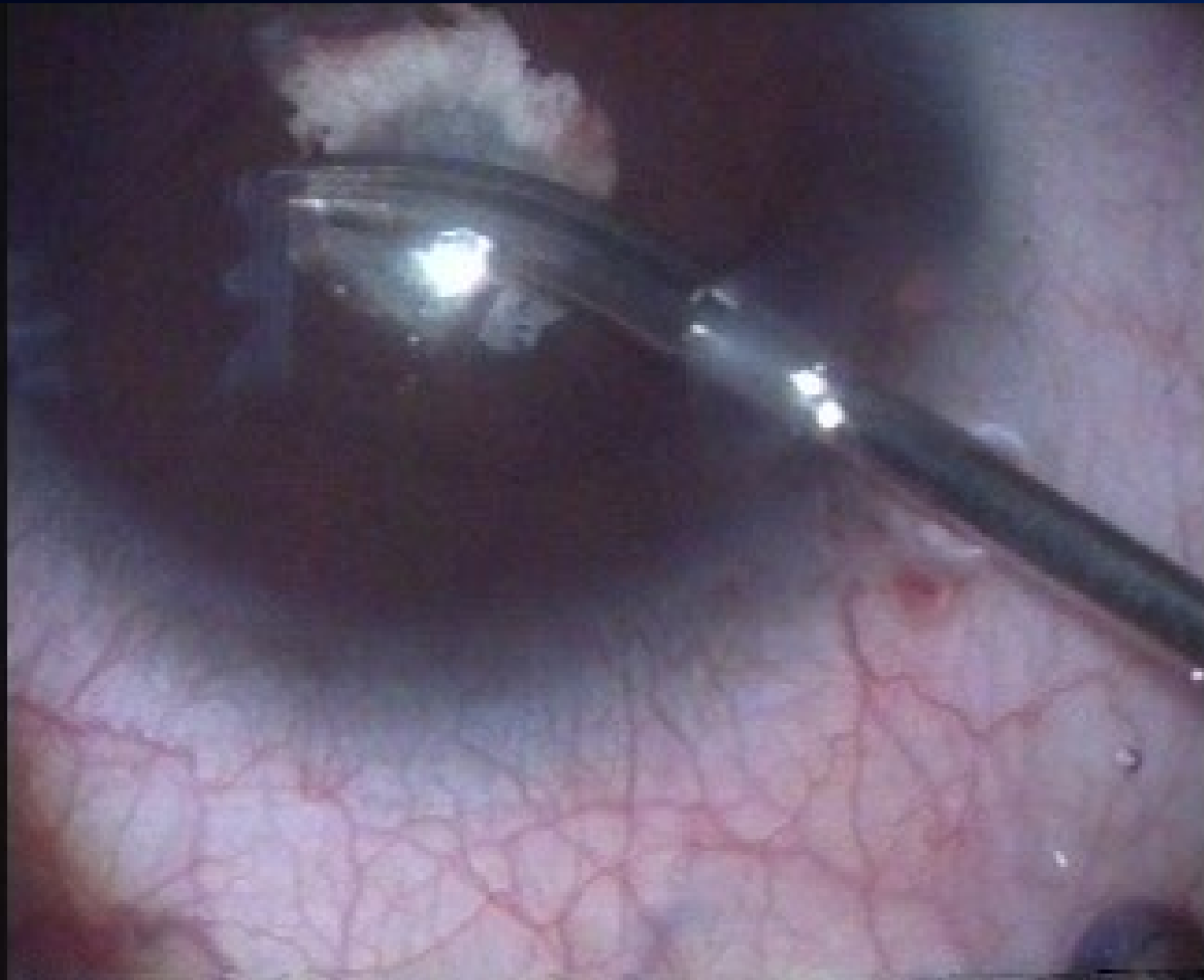

EOS 2025

EGYPTIAN OPHTHALMOLOGICAL SOCIETY

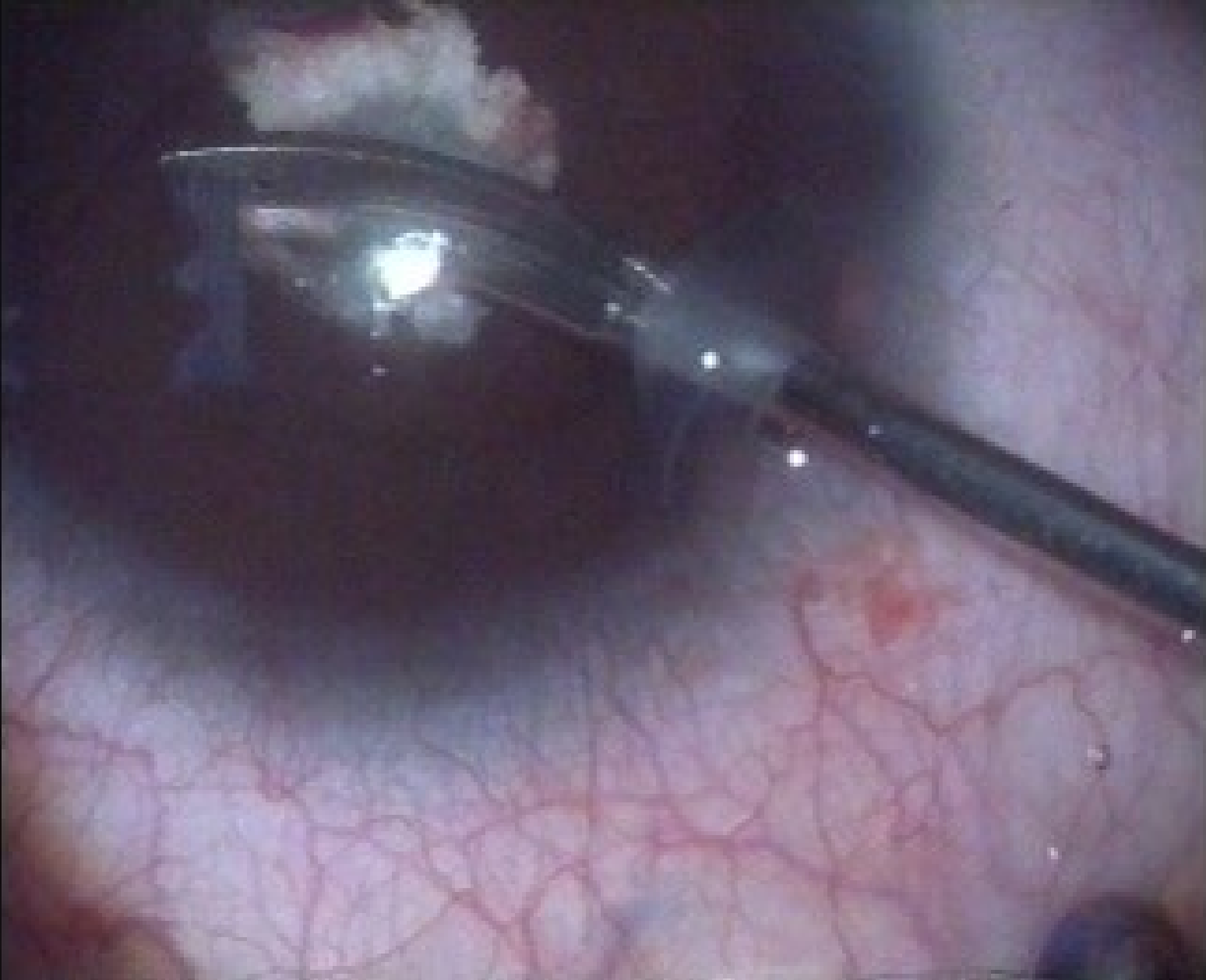

EOS 2025
EGYPTIAN OPH

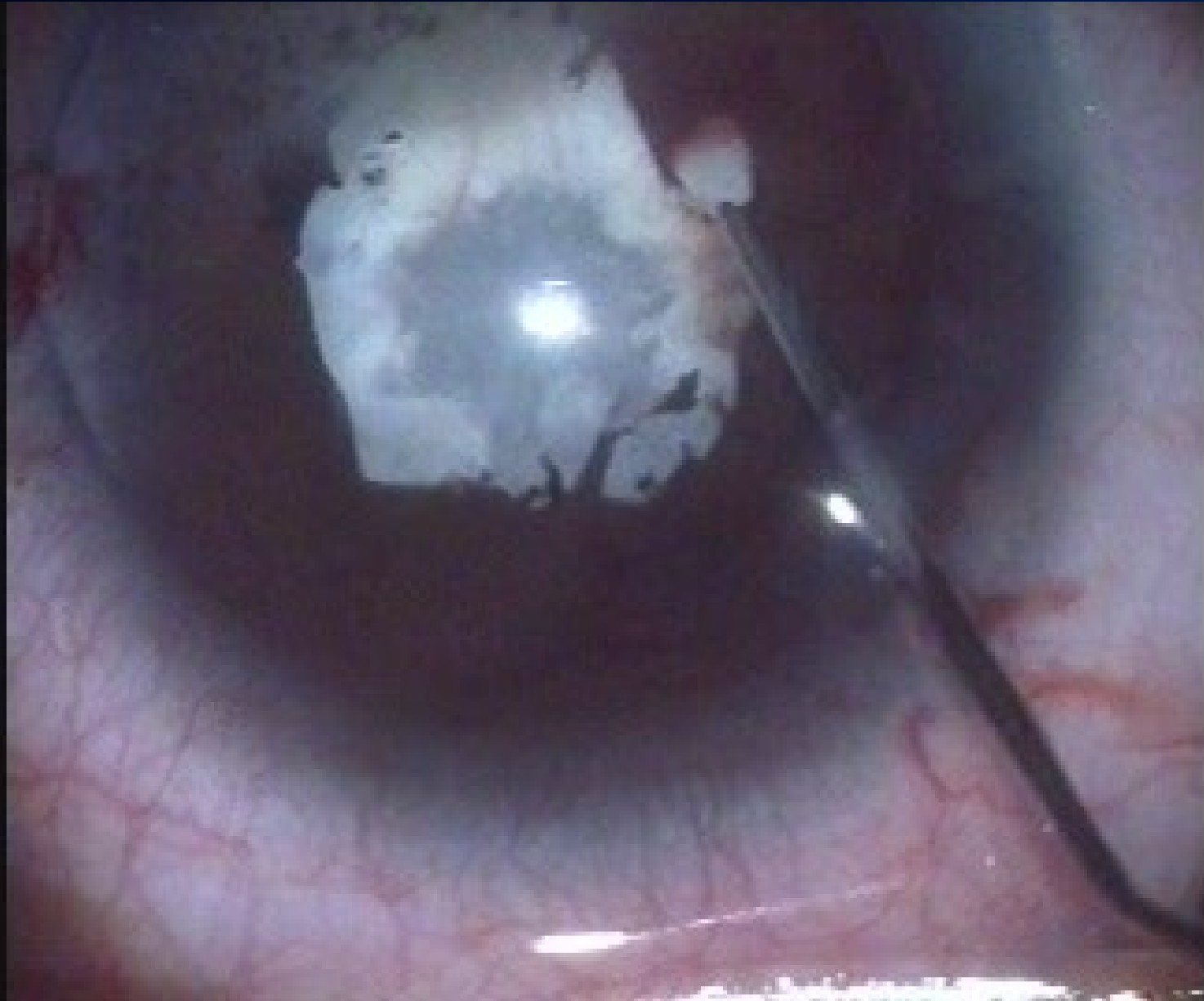

EOS 2025

EGYPTIAN OPHTHALMOLOGICAL SOCIETY



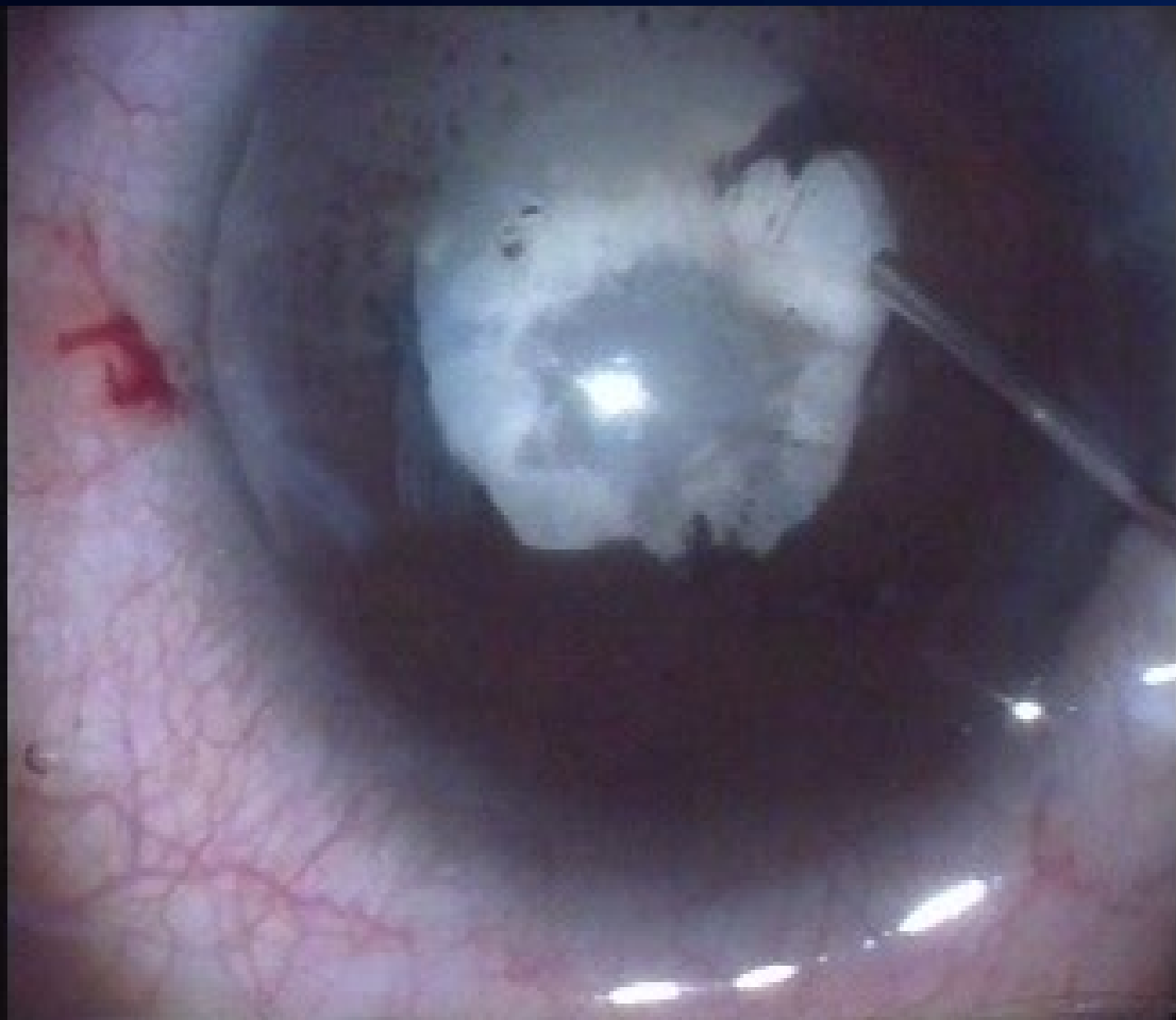

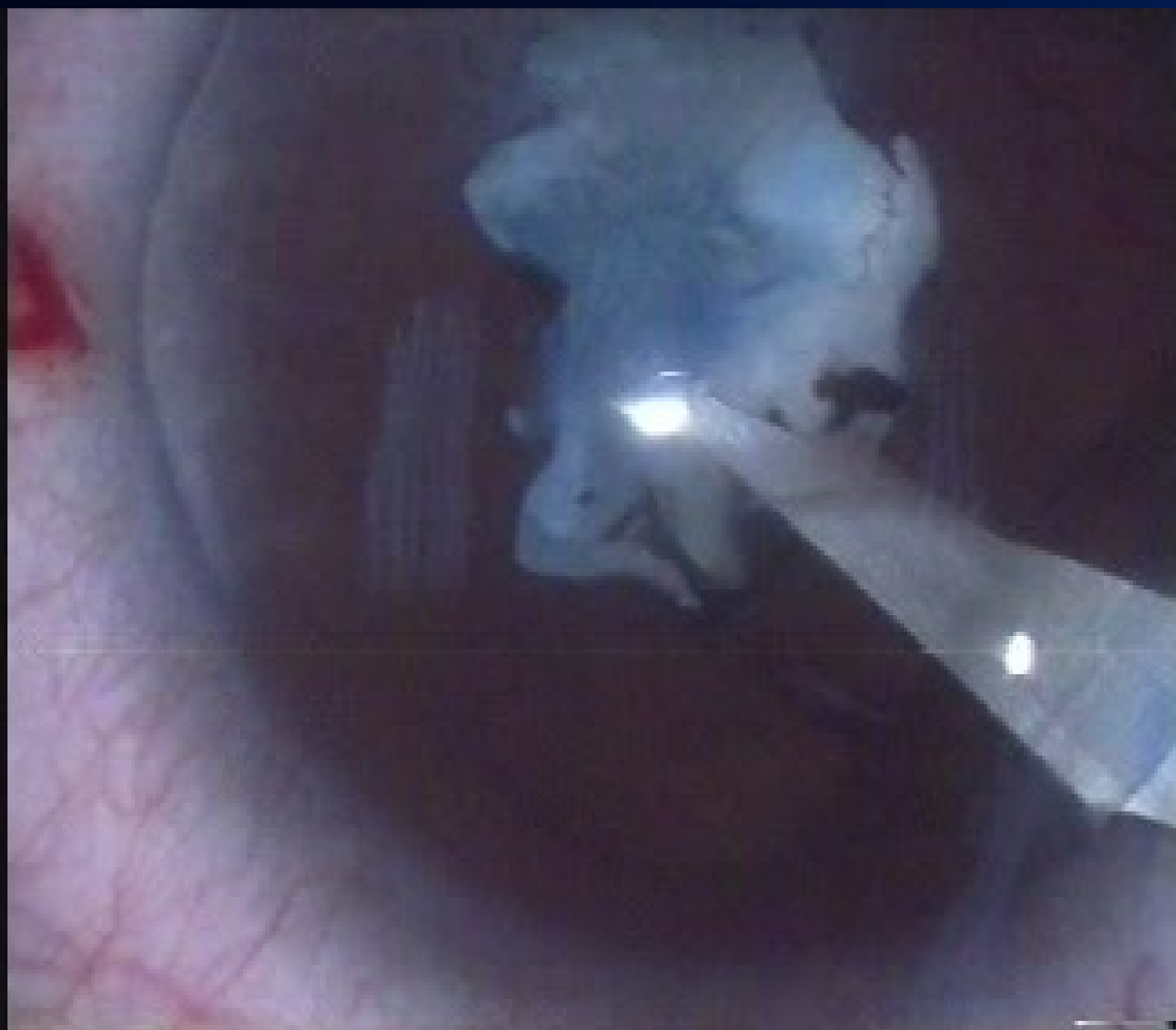

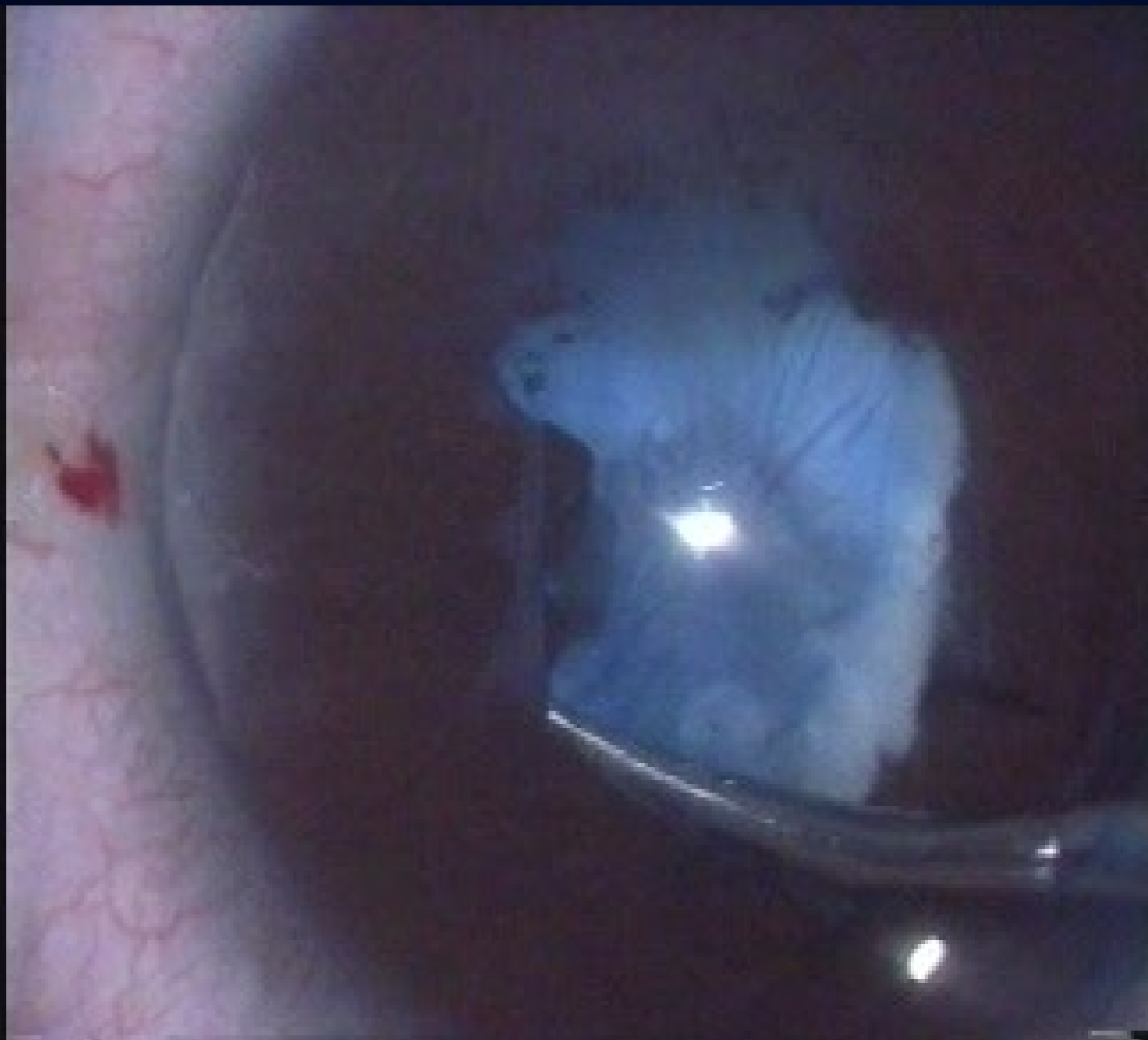

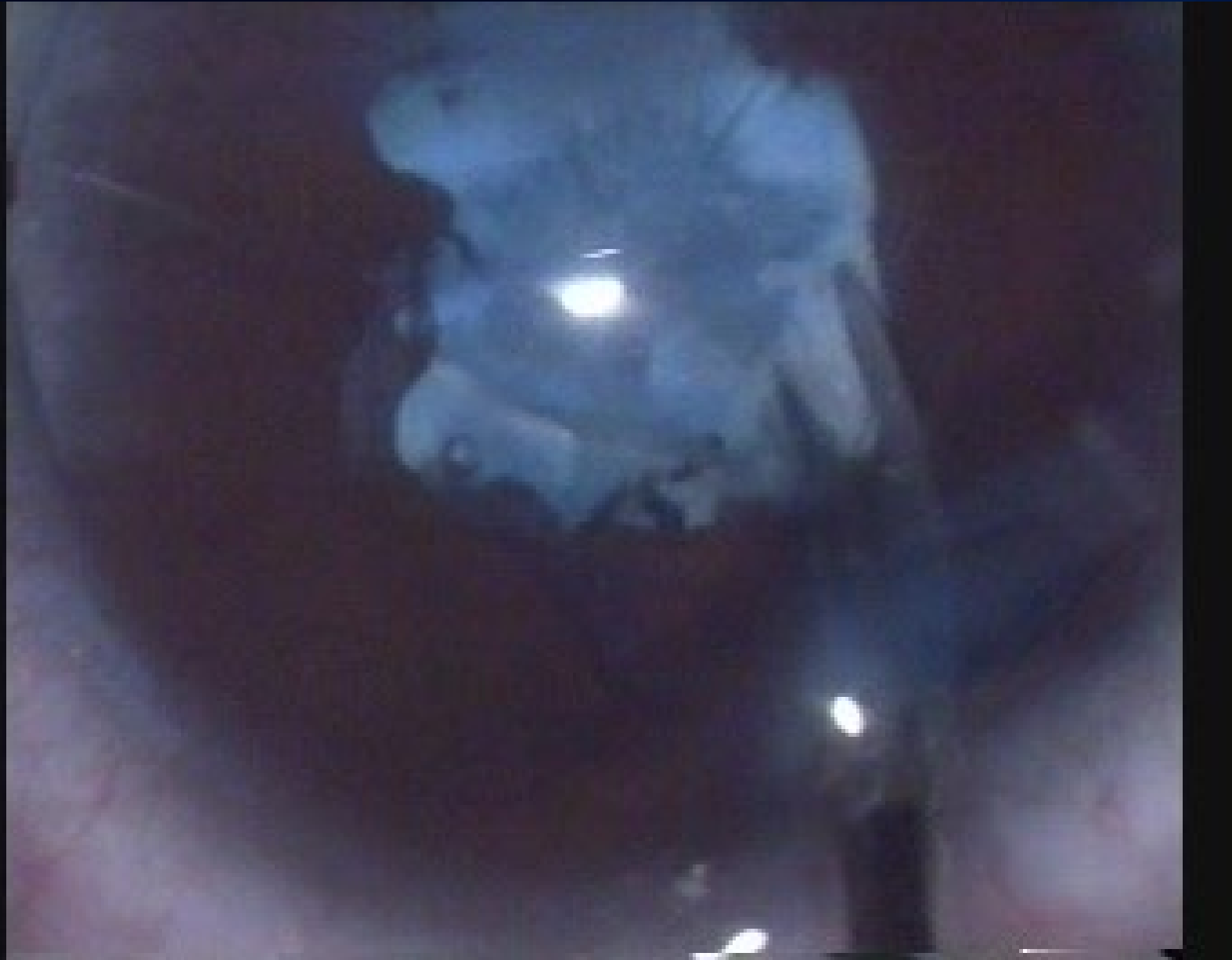

EOS 2025

EGYPTIAN OPHTHALMOLOGICAL SOCIETY



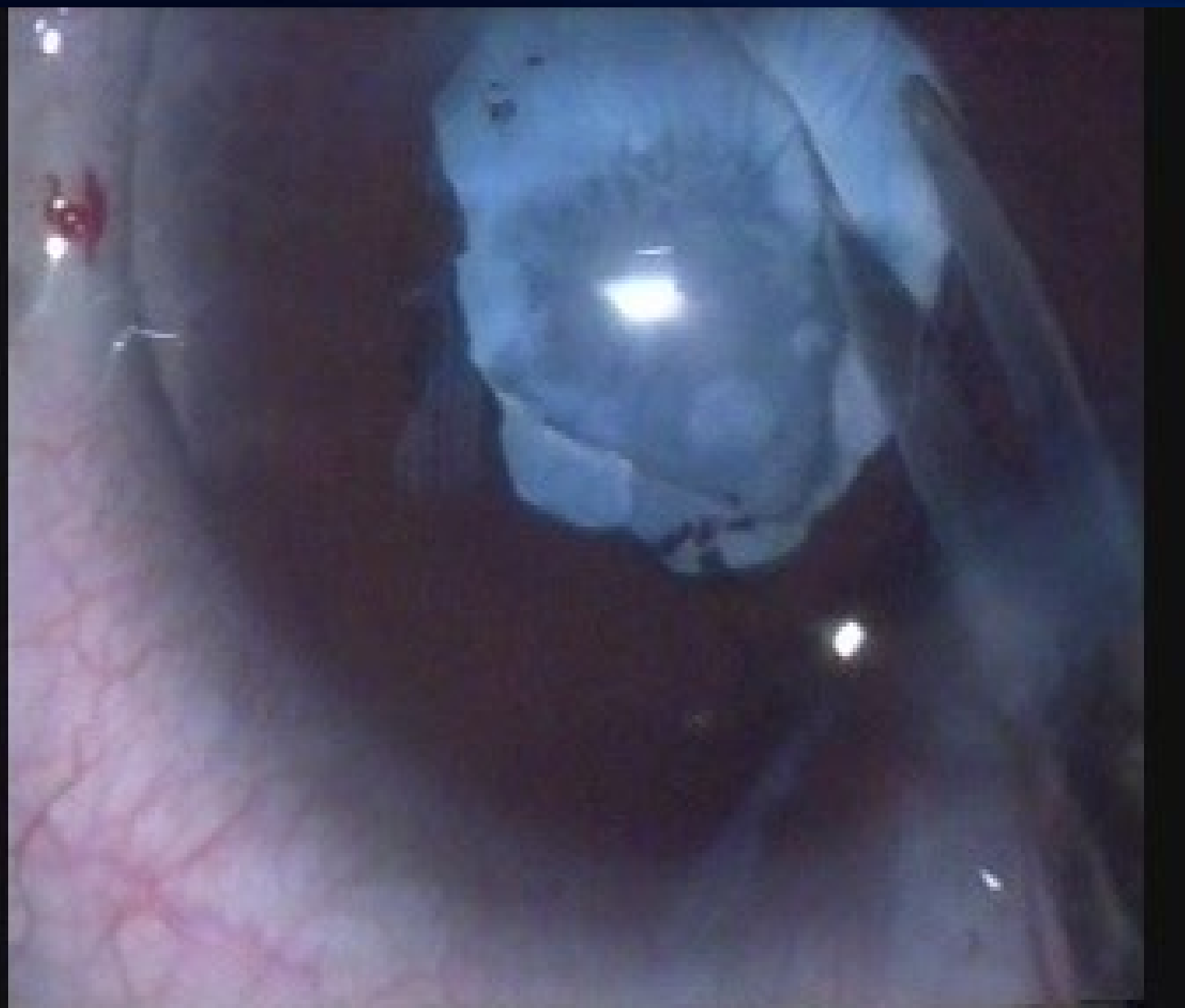

EOS 2025

EGYPTIAN OPHTHALMOLOGICAL SOCIETY



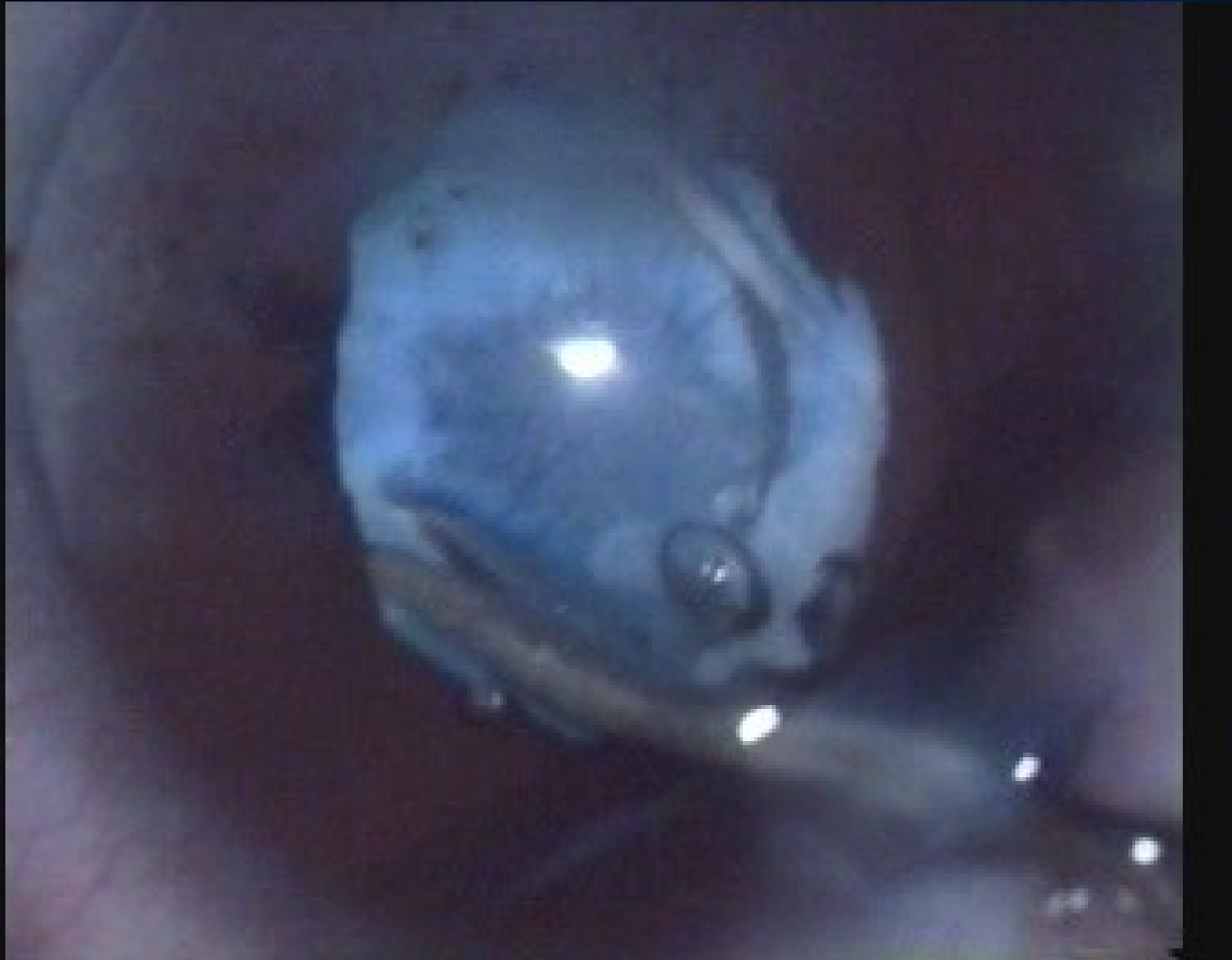

EOS 2025
EGYPTIAN OPHT



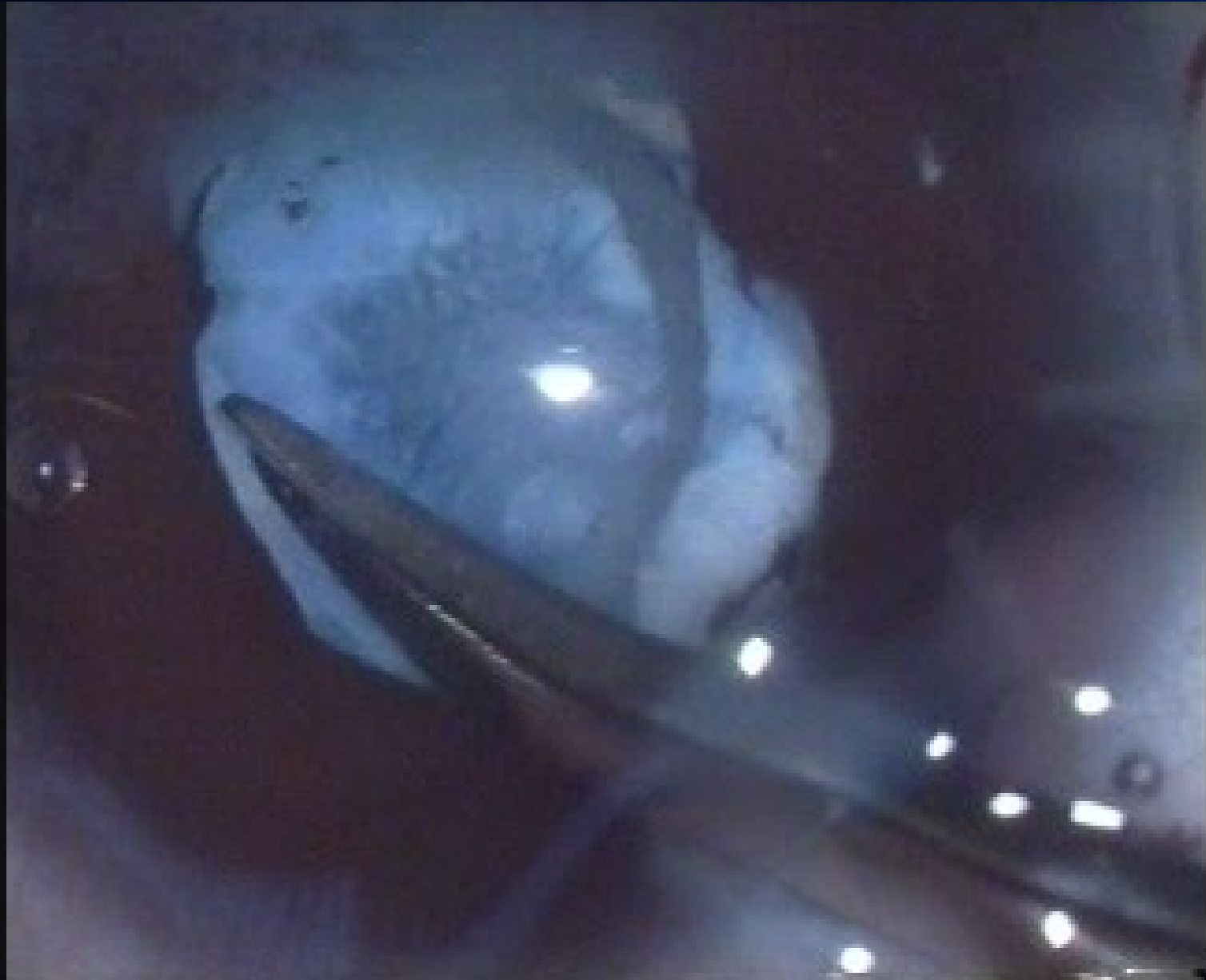

EOS 2025

EGYPTIAN OPHTHALMOLOGICAL SOCIETY



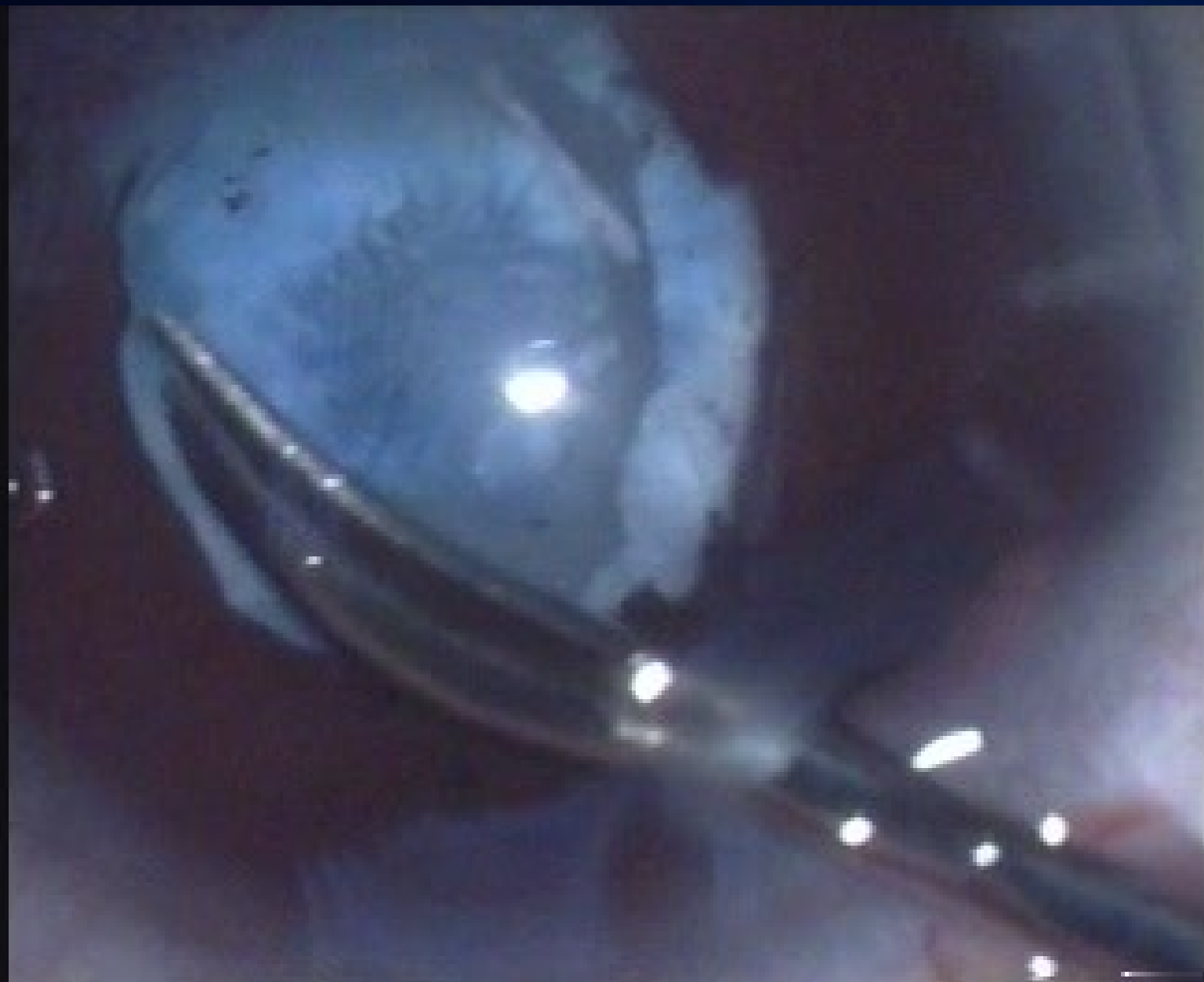

EOS 2025

EGYPTIAN OPHTHALMOLOGICAL SOCIETY



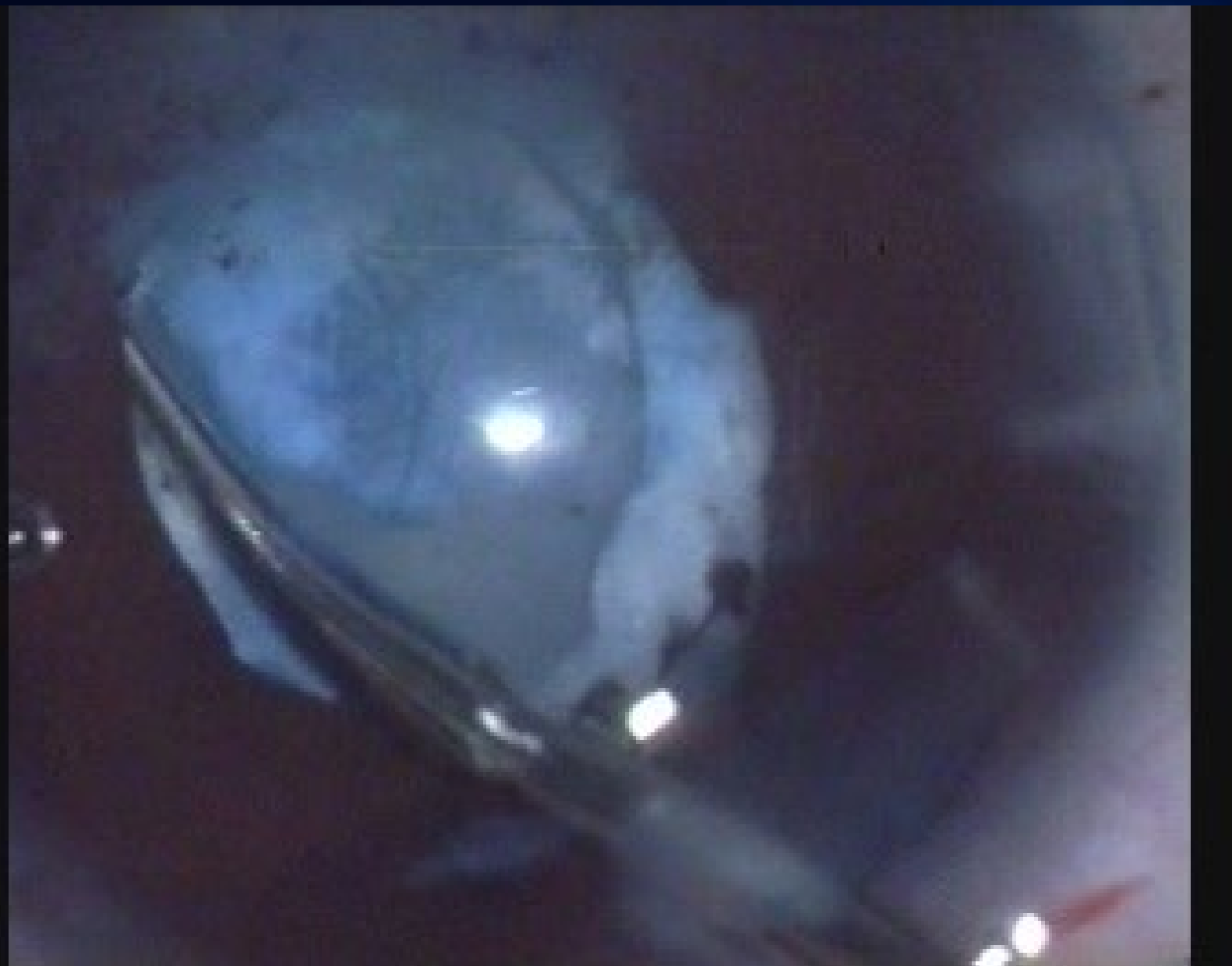

EOS 2025

EGYPTIAN OPHTHALMOLOGICAL SOCIETY



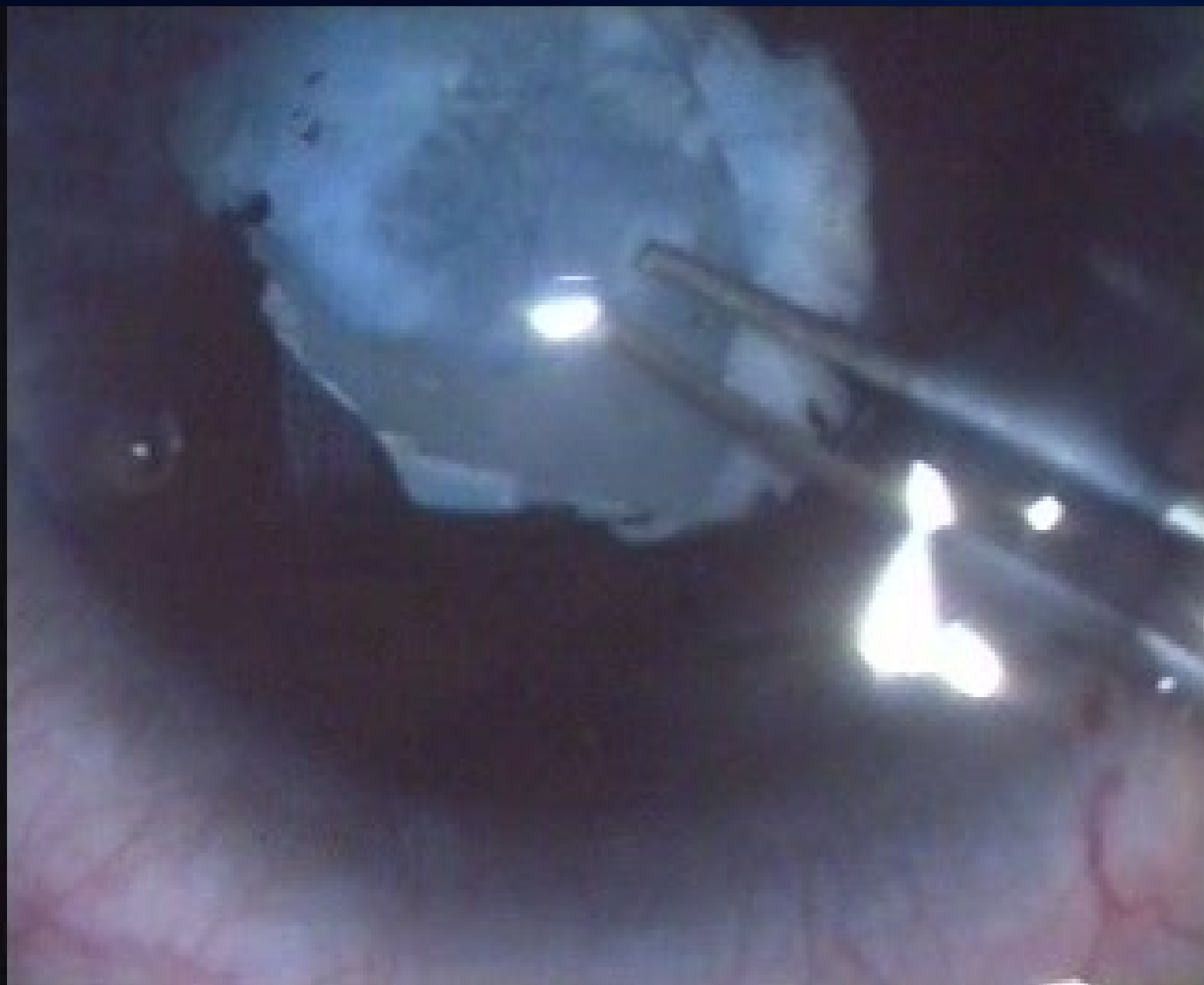

EOS 2025

EGYPTIAN OPHTHALMOLOGICAL SOCIETY



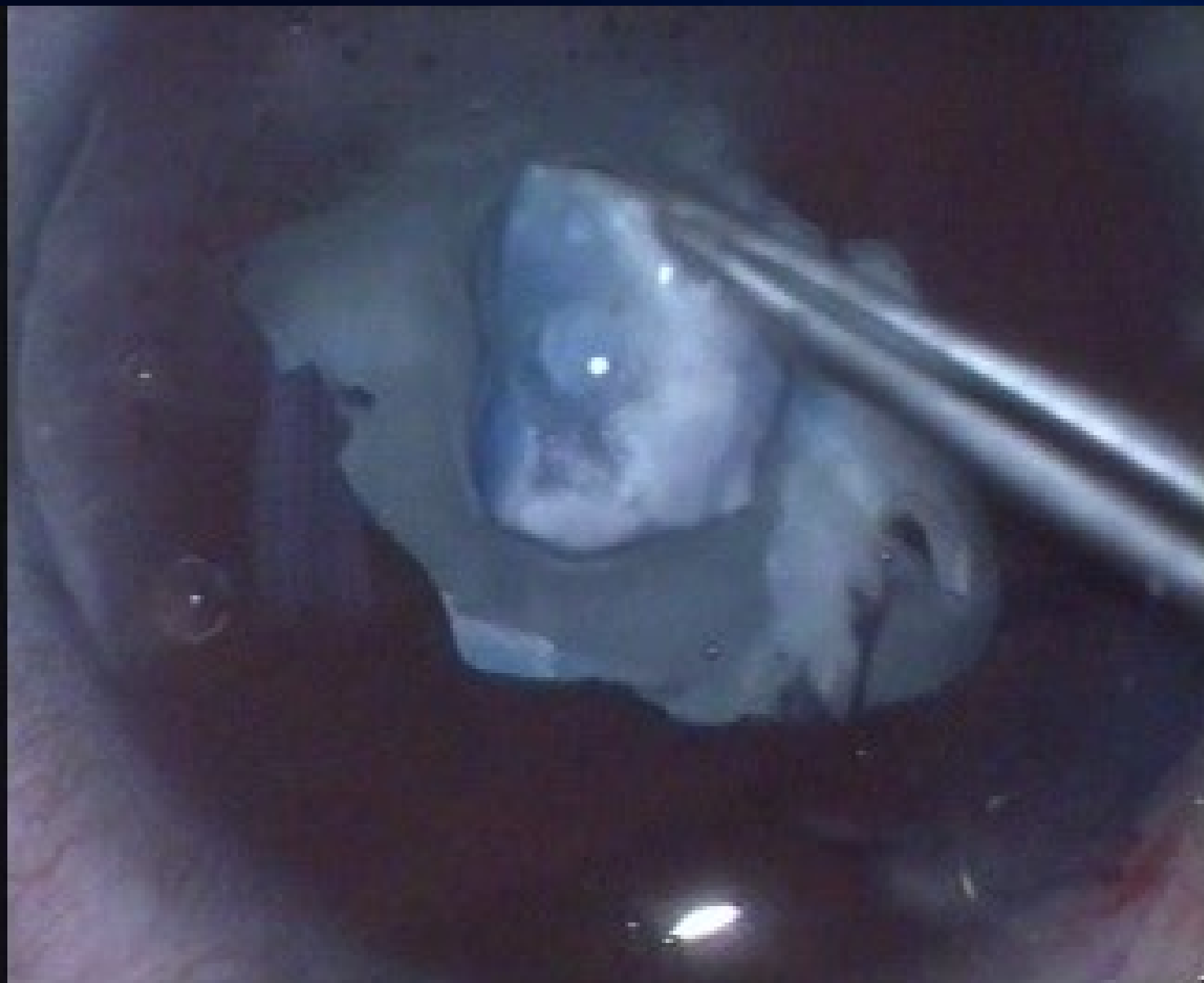

EOS 2025

EGYPTIAN OPHTHALMOLOGICAL SOCIETY



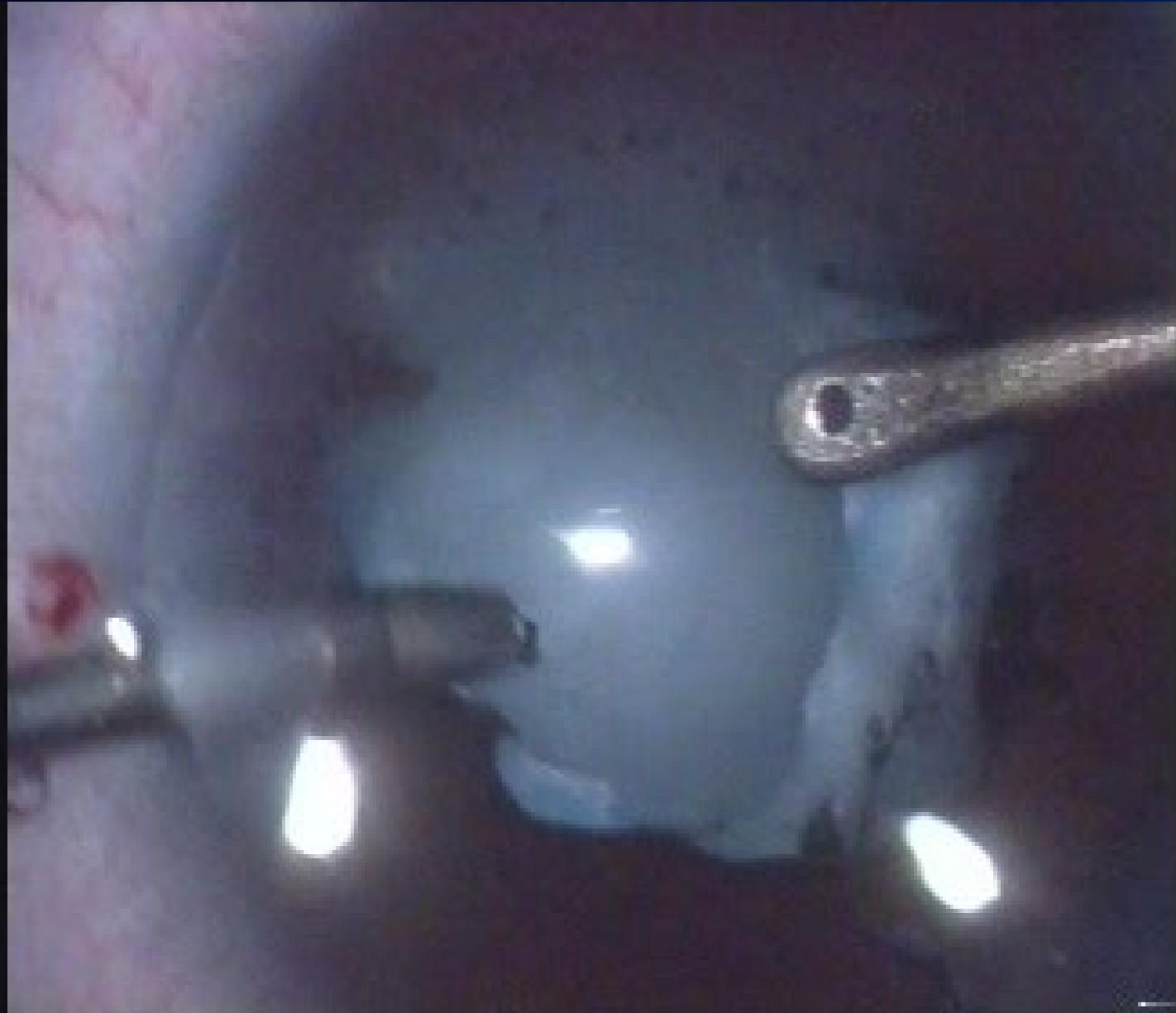

EOS 2025

EGYPTIAN OPHTHALMOLOGICAL SOCIETY



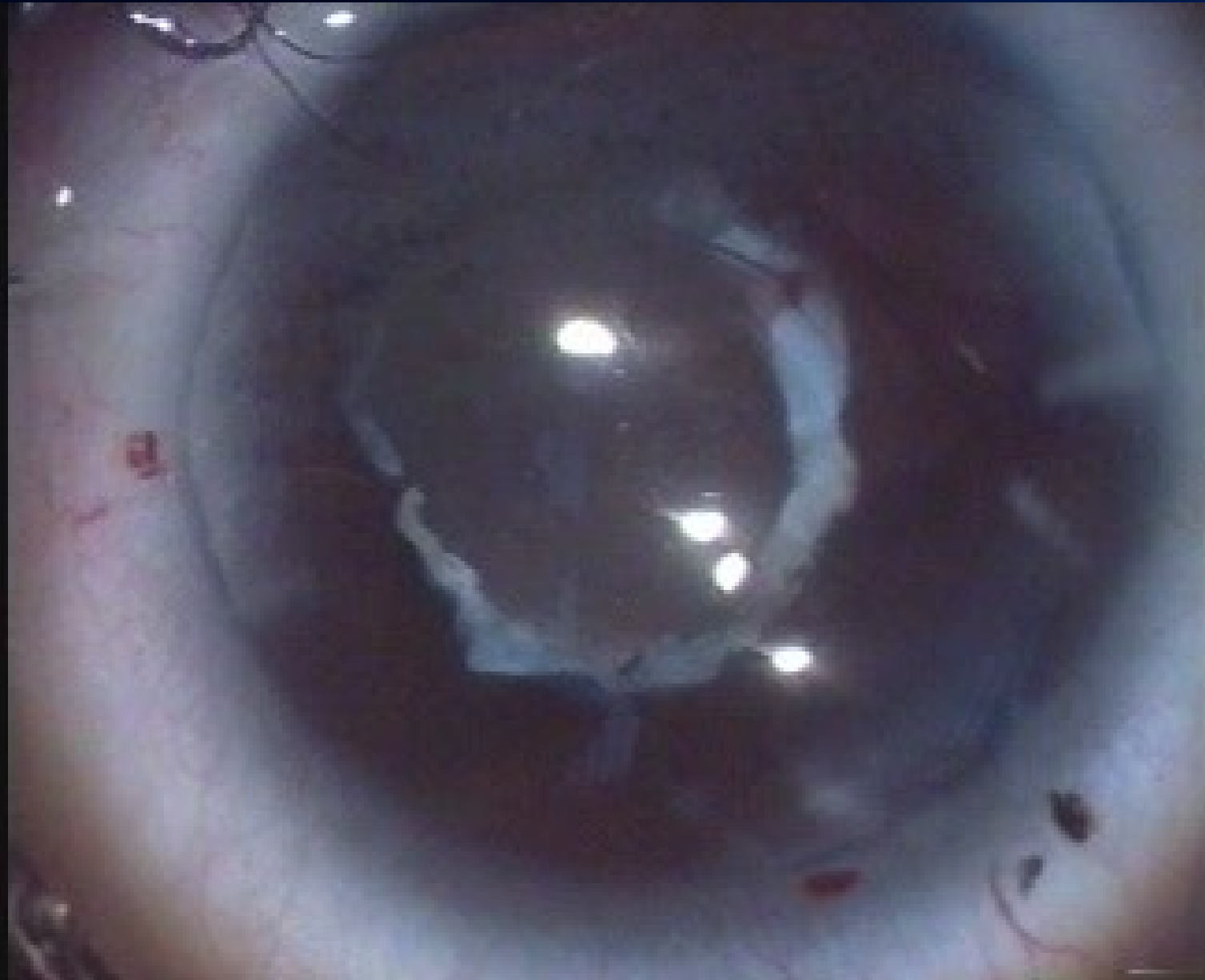

EOS 2025

EGYPTIAN OPHTHALMOLOGICAL SOCIETY



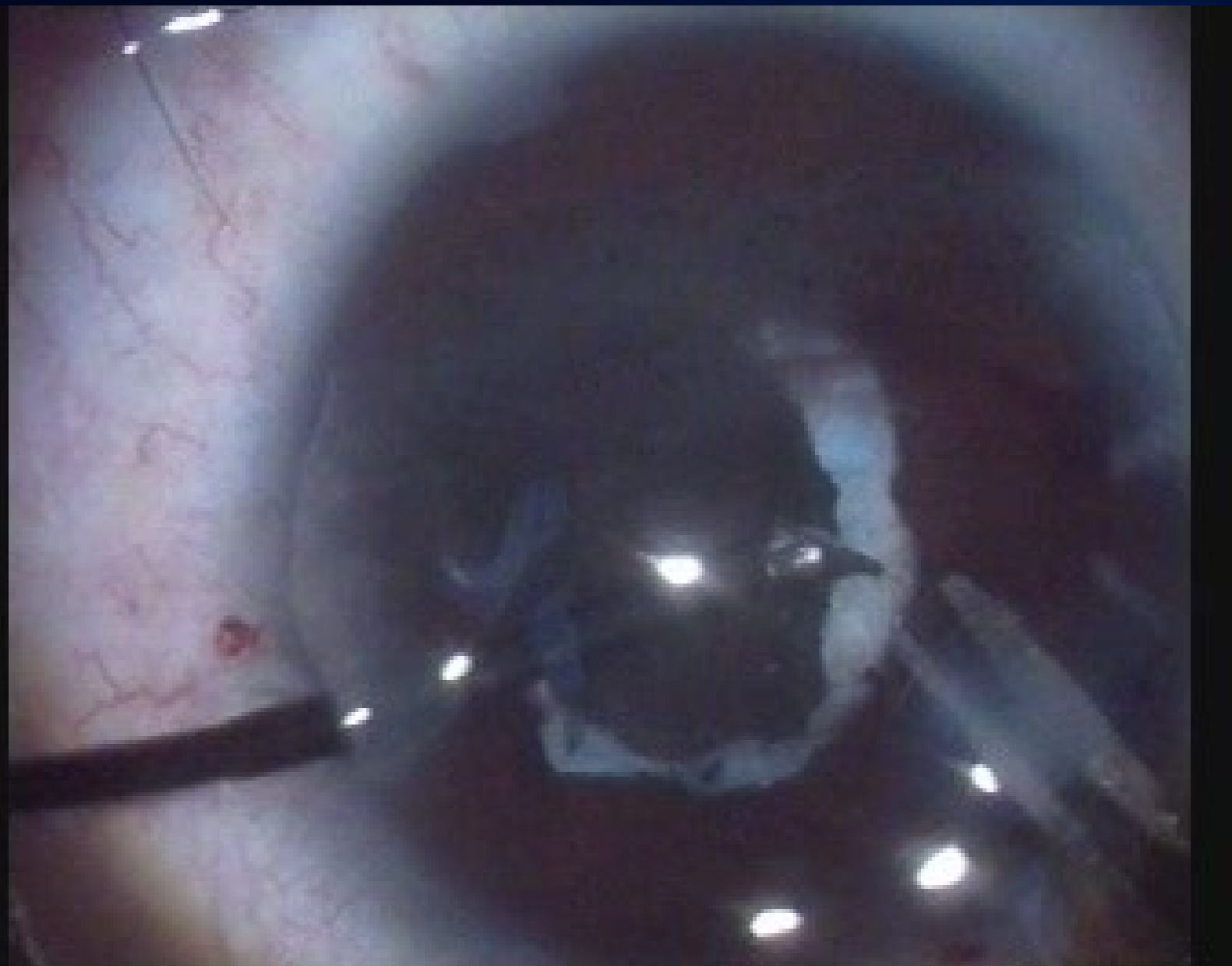

EOS 2025

EGYPTIAN OPHTHALMOLOGICAL SOCIETY



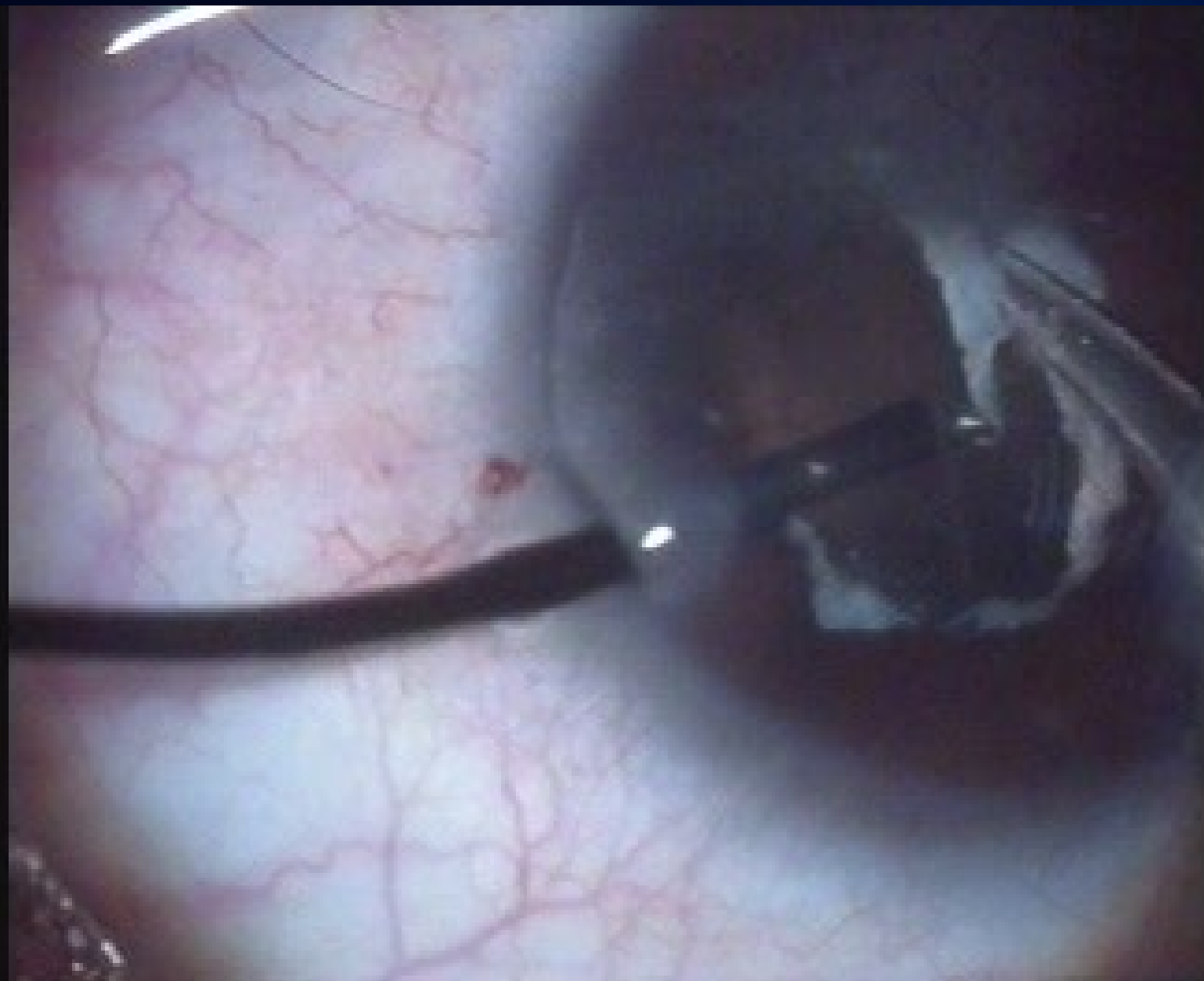

EOS 2025

EGYPTIAN OPHTHALMOLOGICAL SOCIETY



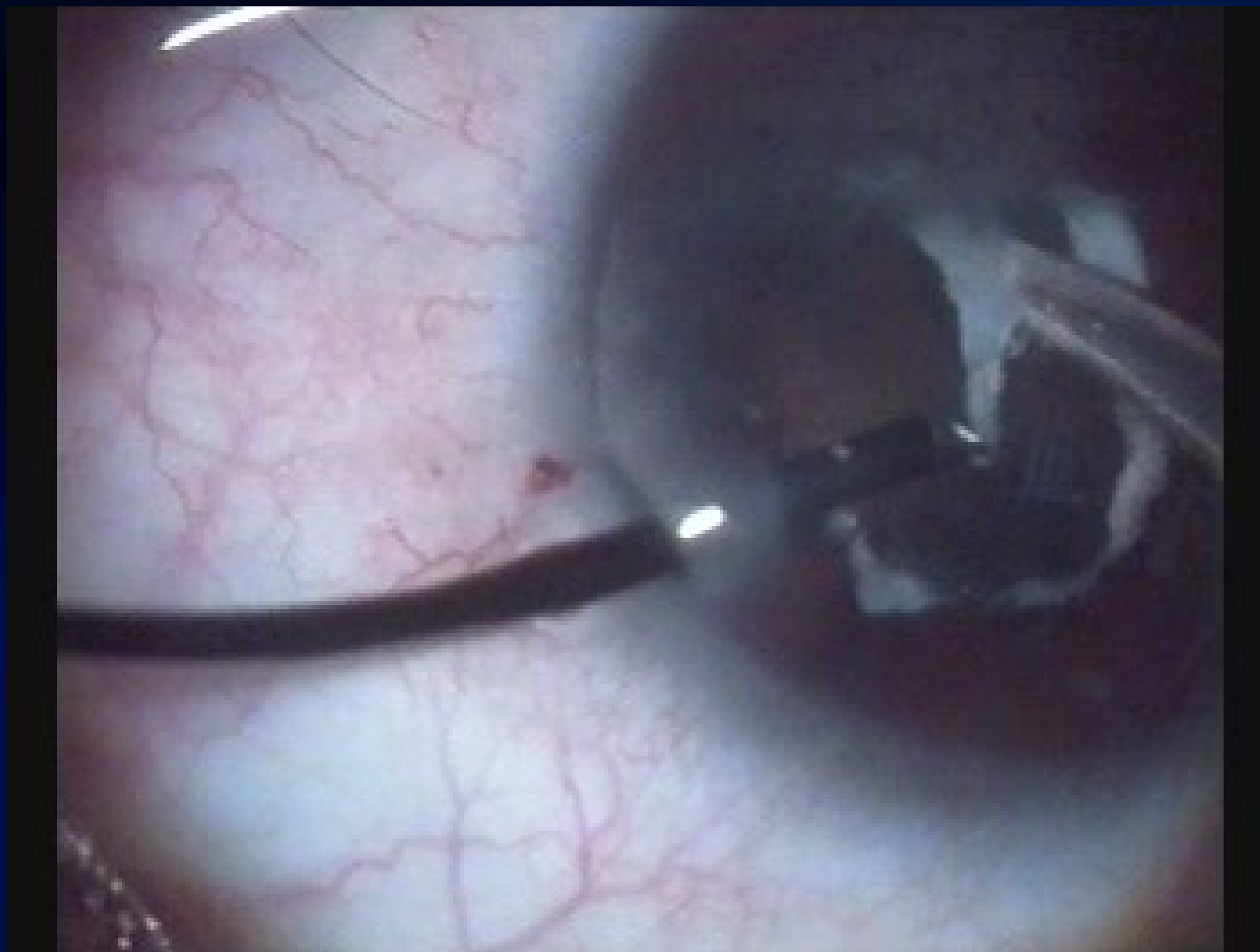

EOS 2025

EGYPTIAN OPHTHALMOLOGICAL SOCIETY



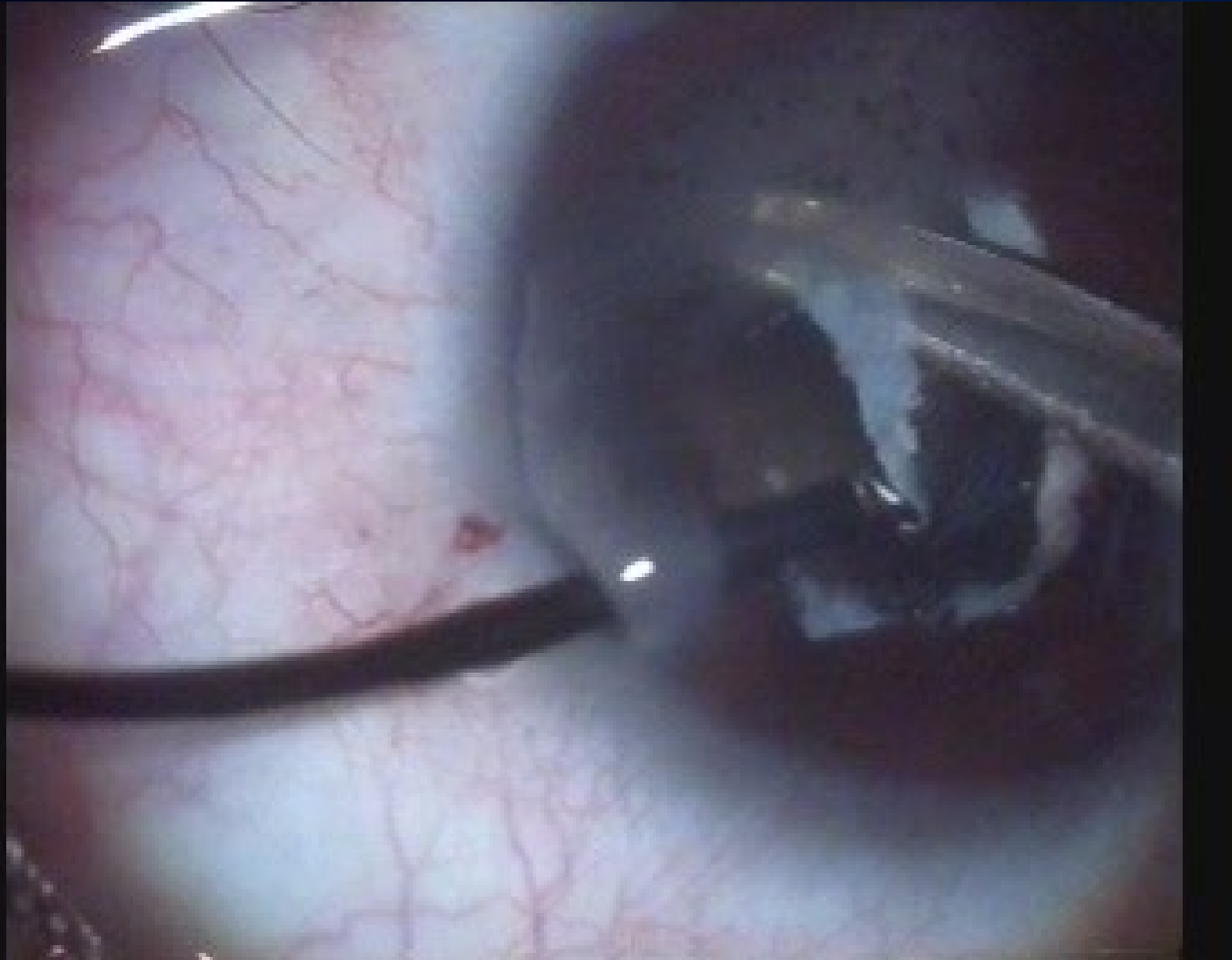

EOS 2025

EGYPTIAN OPHTHALMOLOGICAL SOCIETY



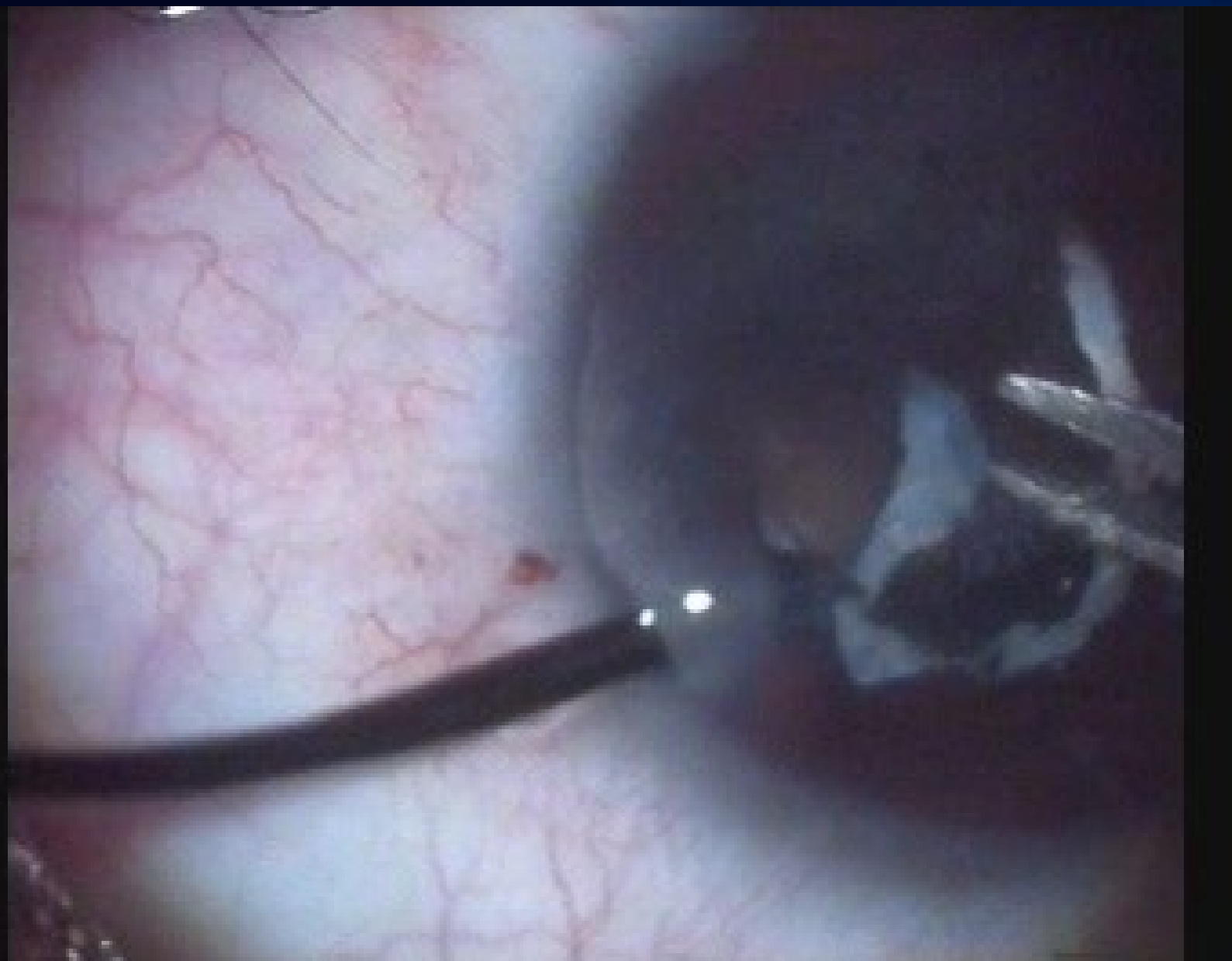

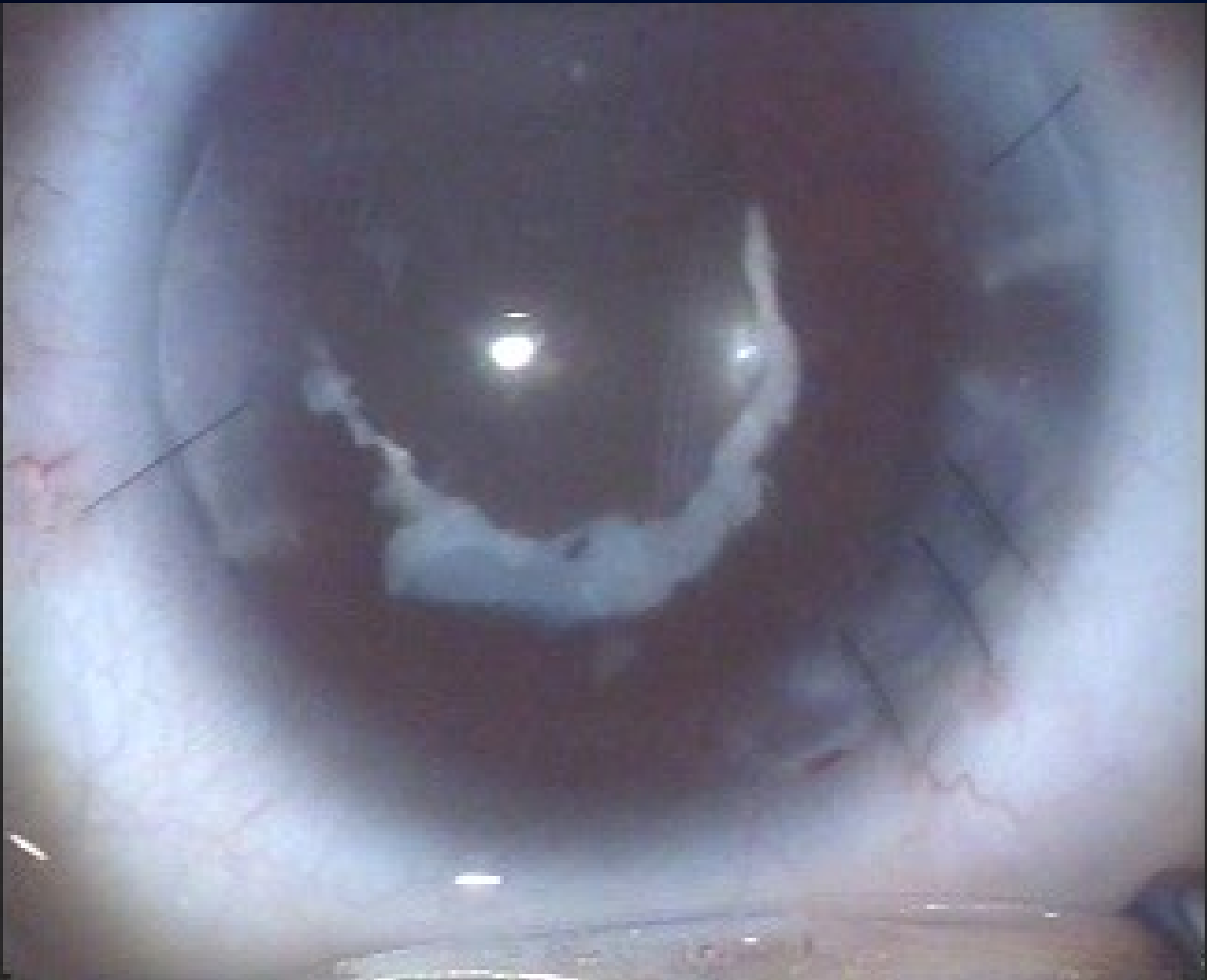

EOS 2025
EGYPTIAN OPH

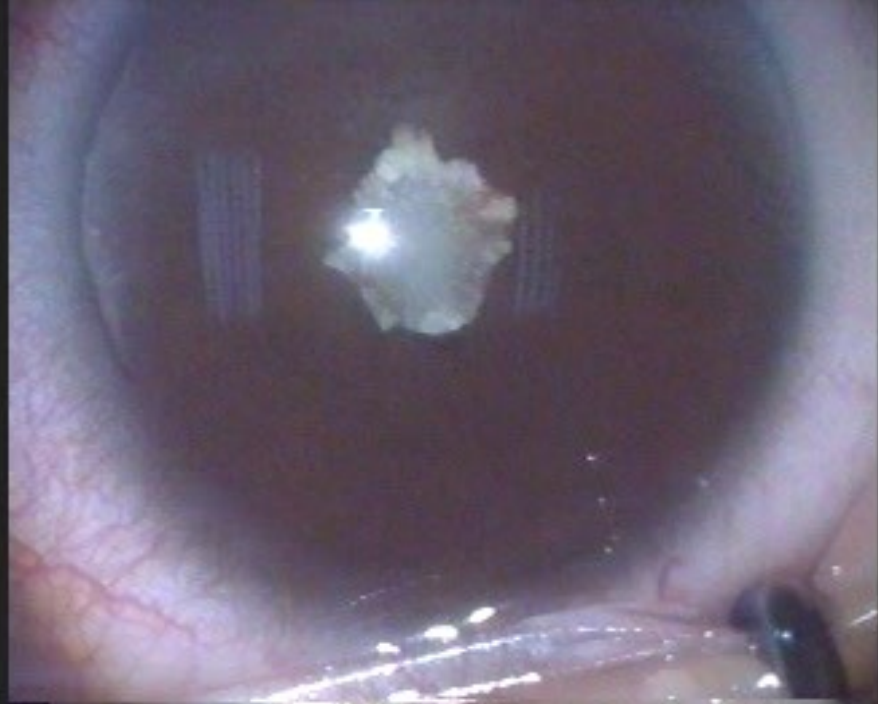

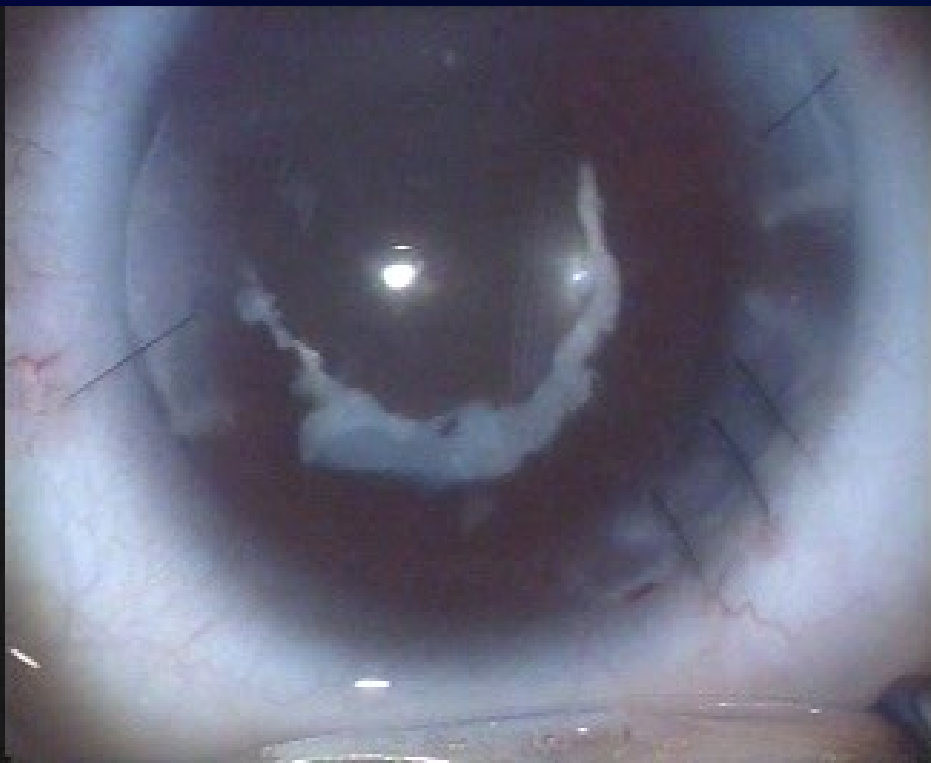

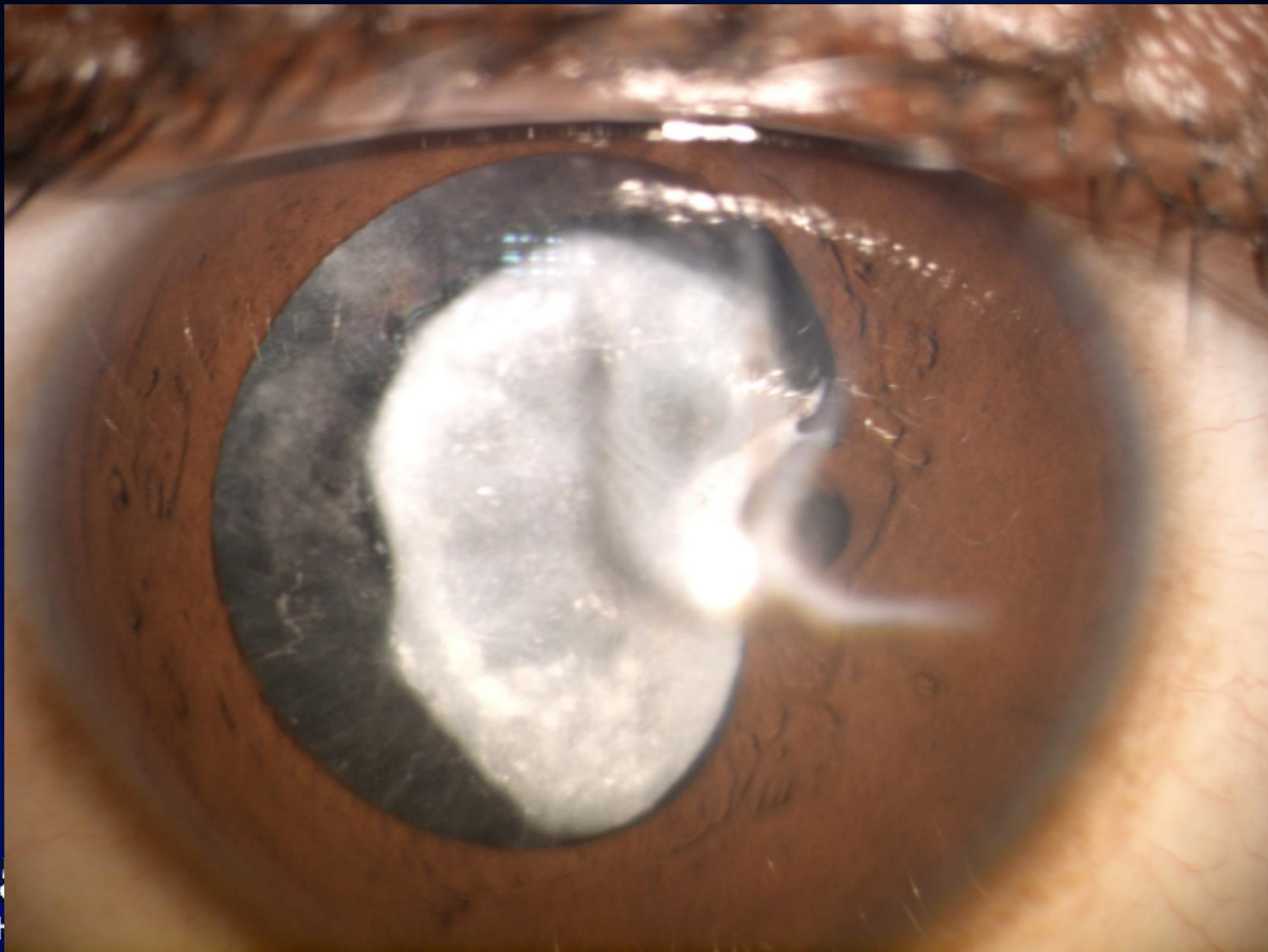

EOS 2023
EGYPTIAN OPHTHALMOLOGY SOCIETY





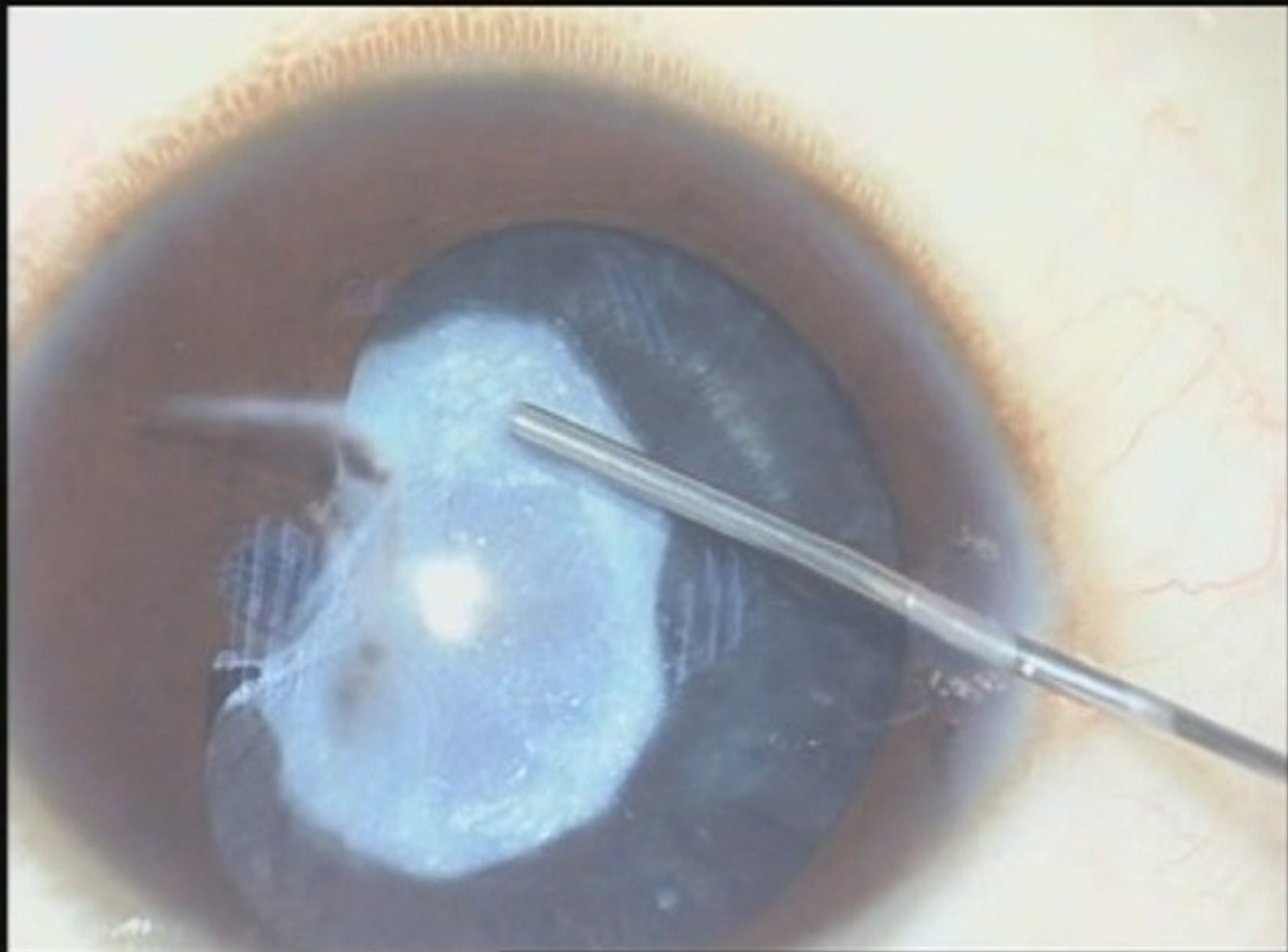

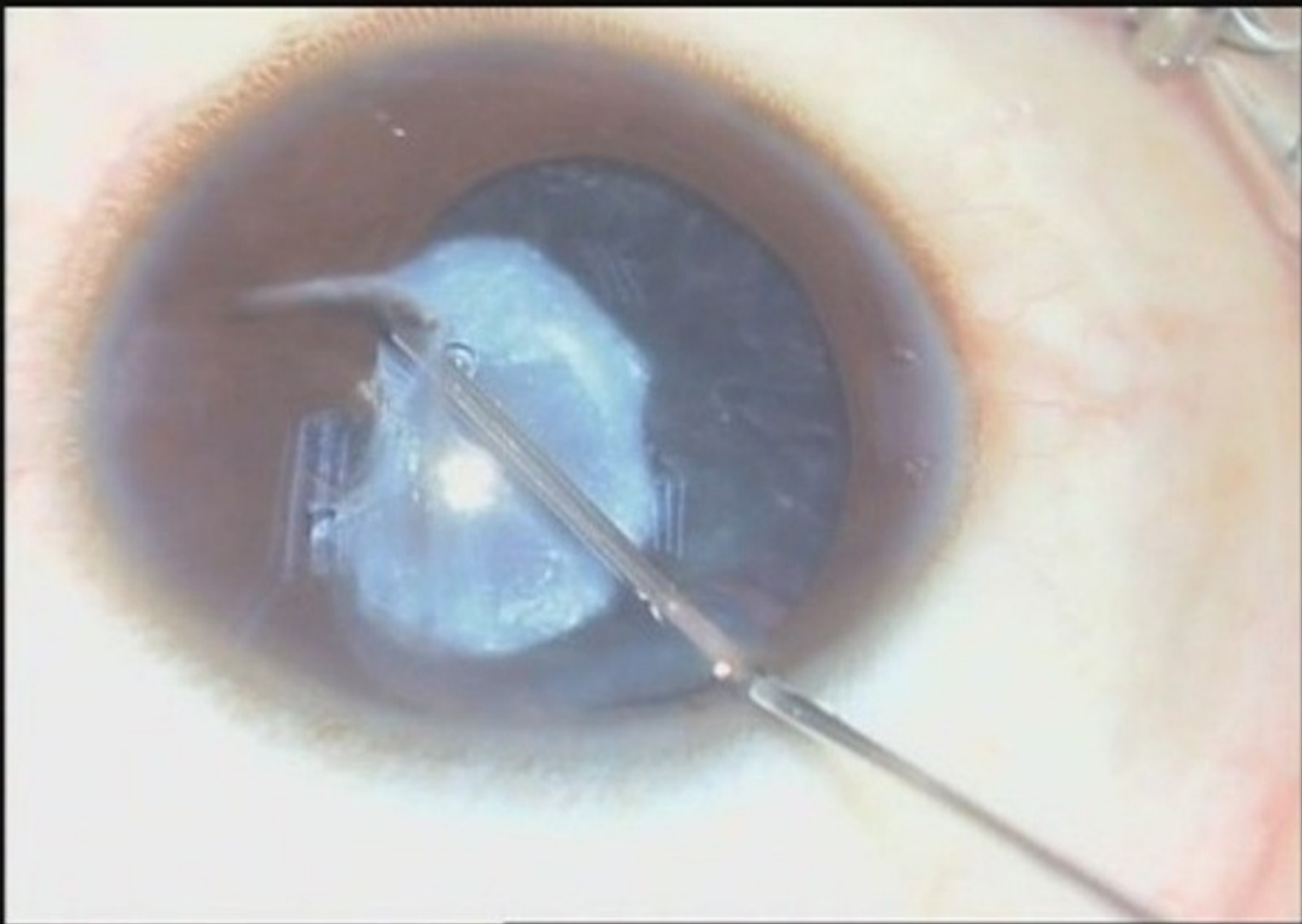

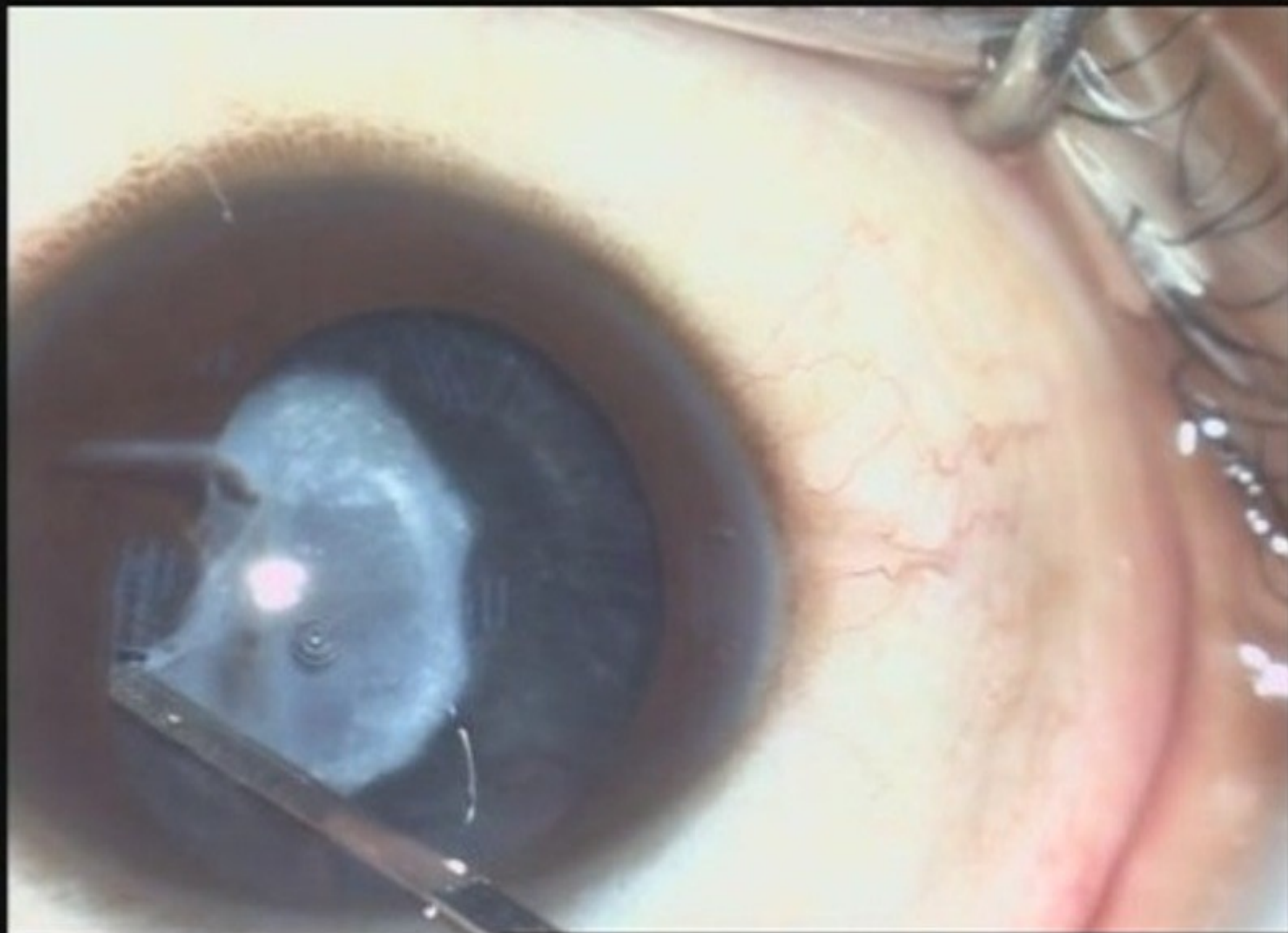

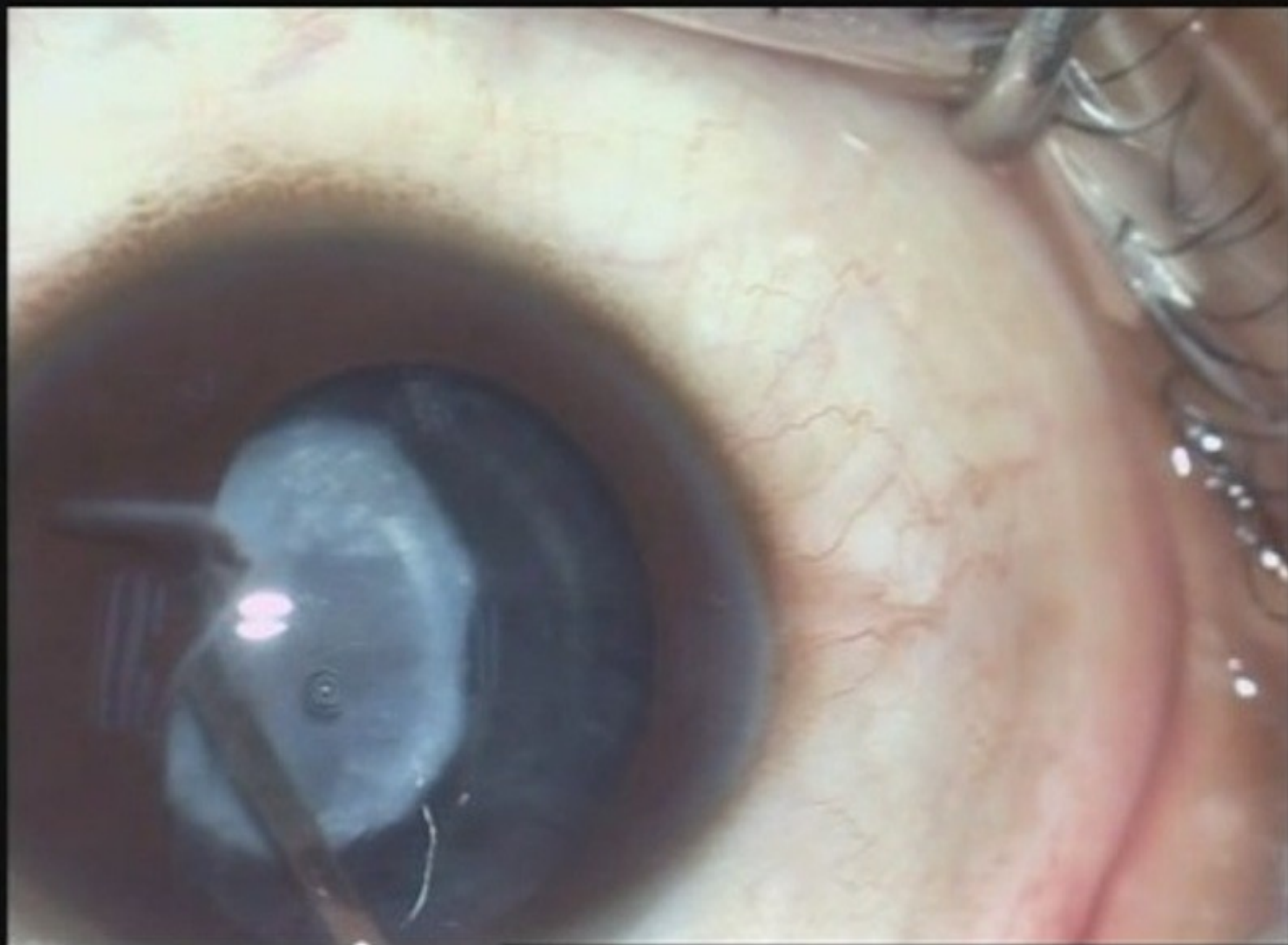

EOS 202
EGYPTIAN OP



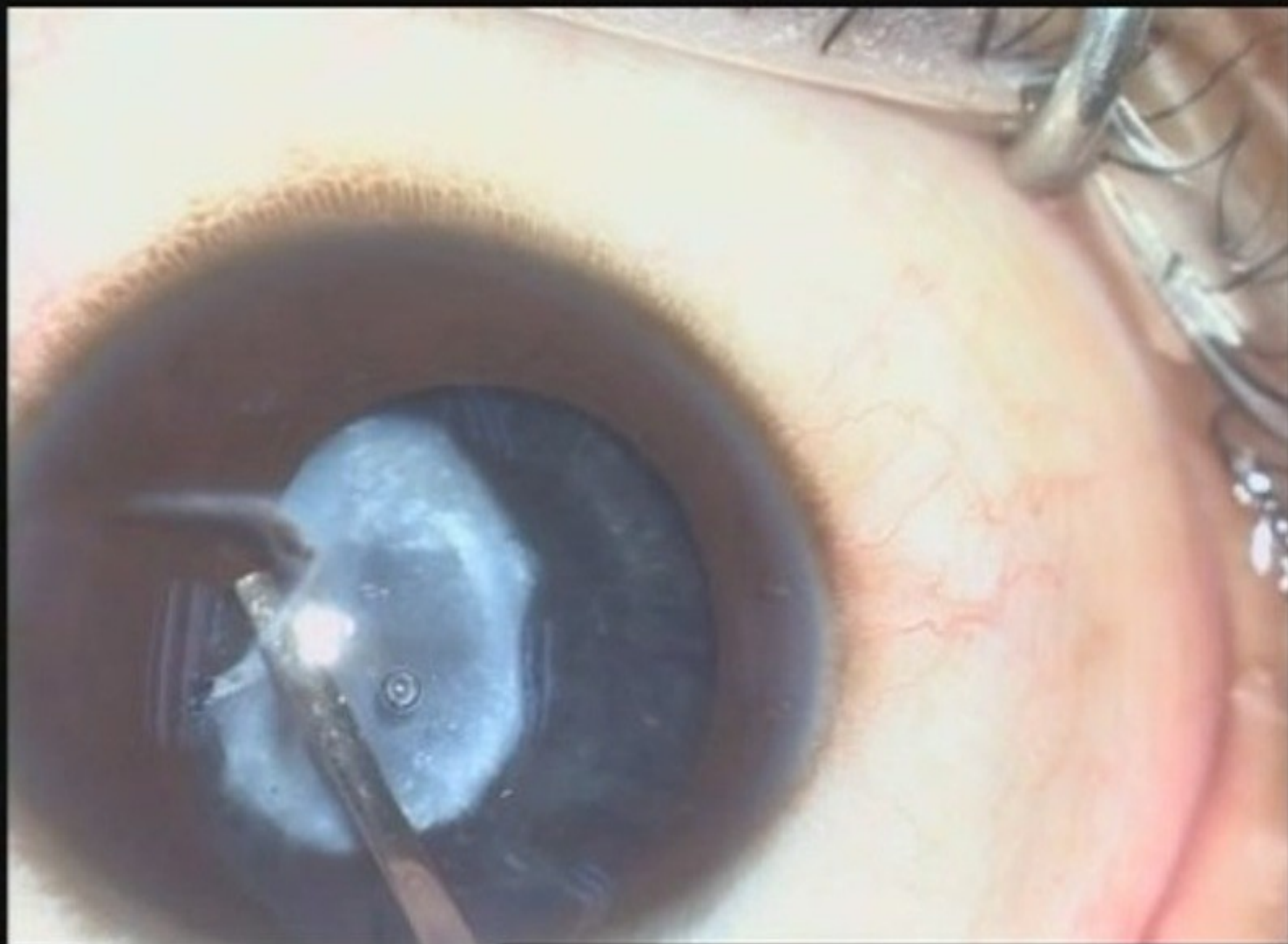

EOS 202
EGYPTIAN OP

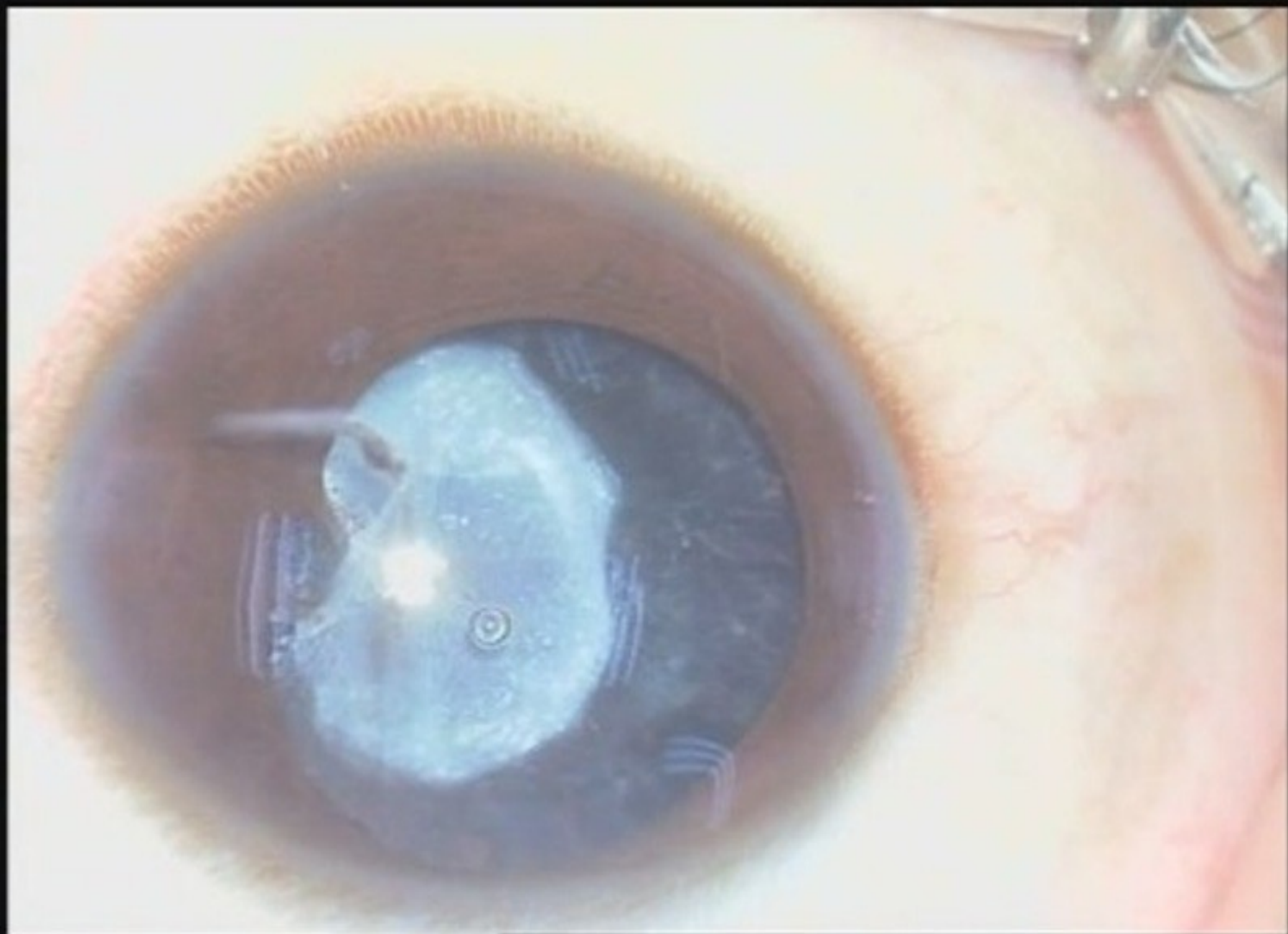

EOS 202
EGYPTIAN OP

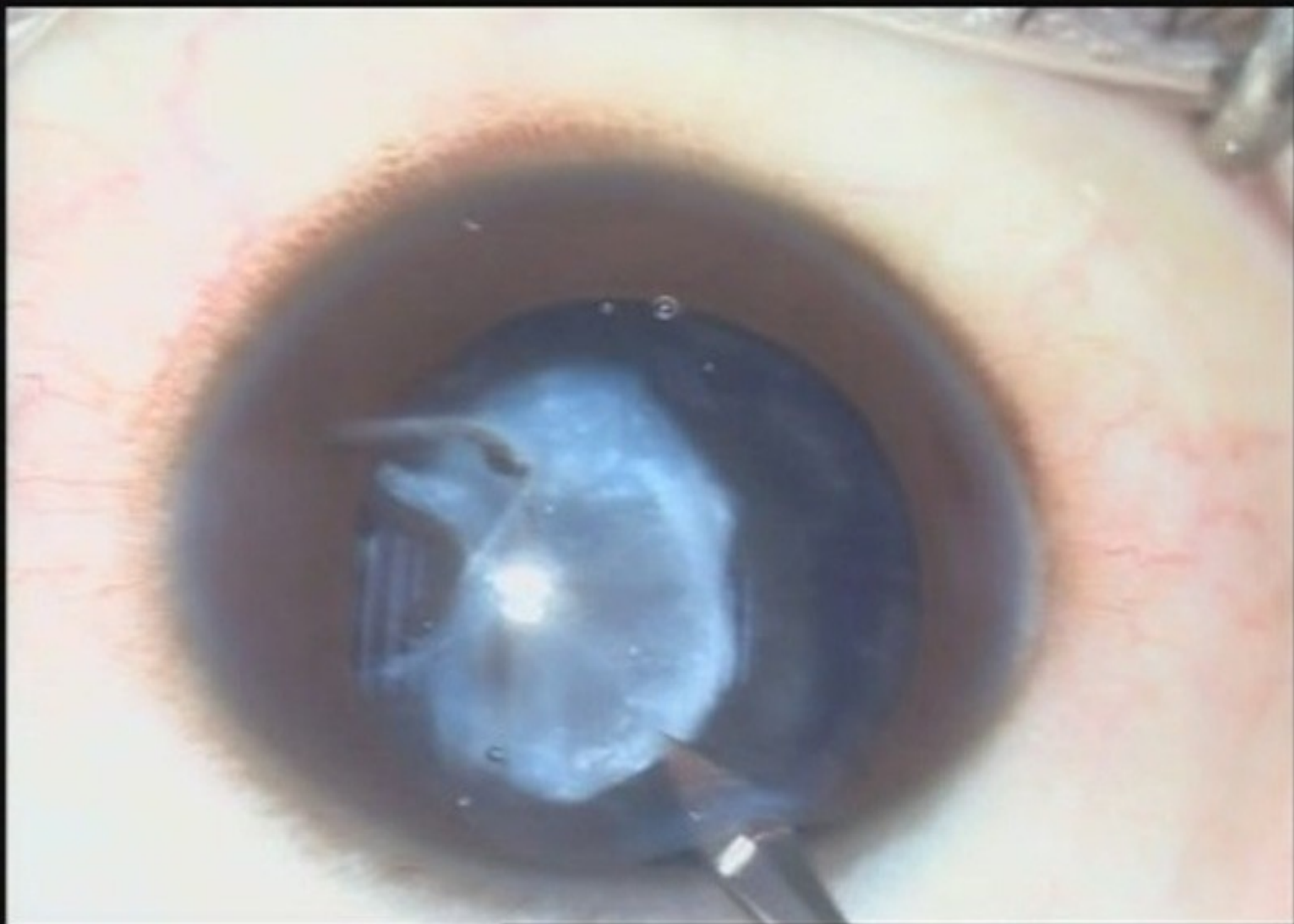

EOS 20
EGYPTIAN C

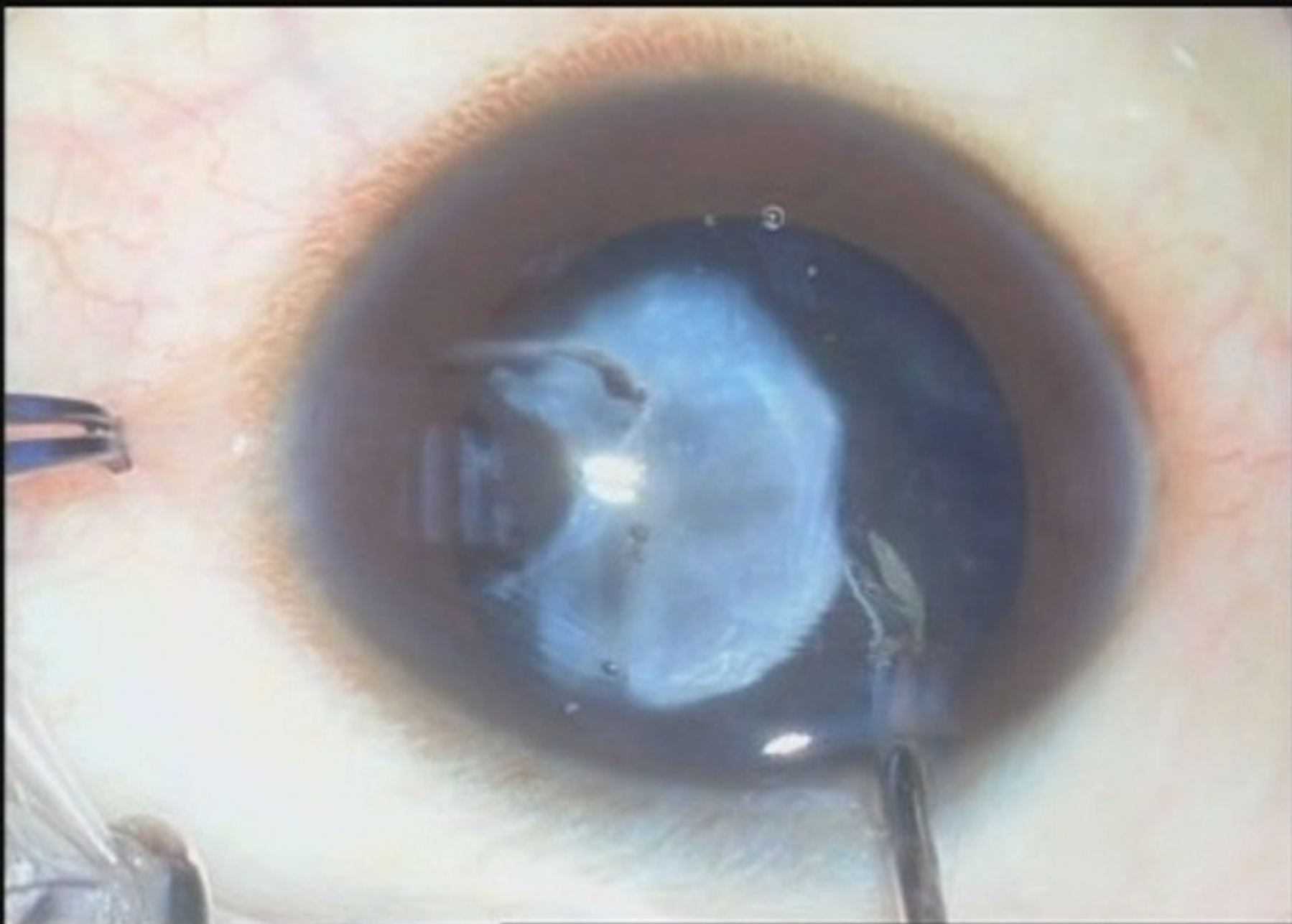

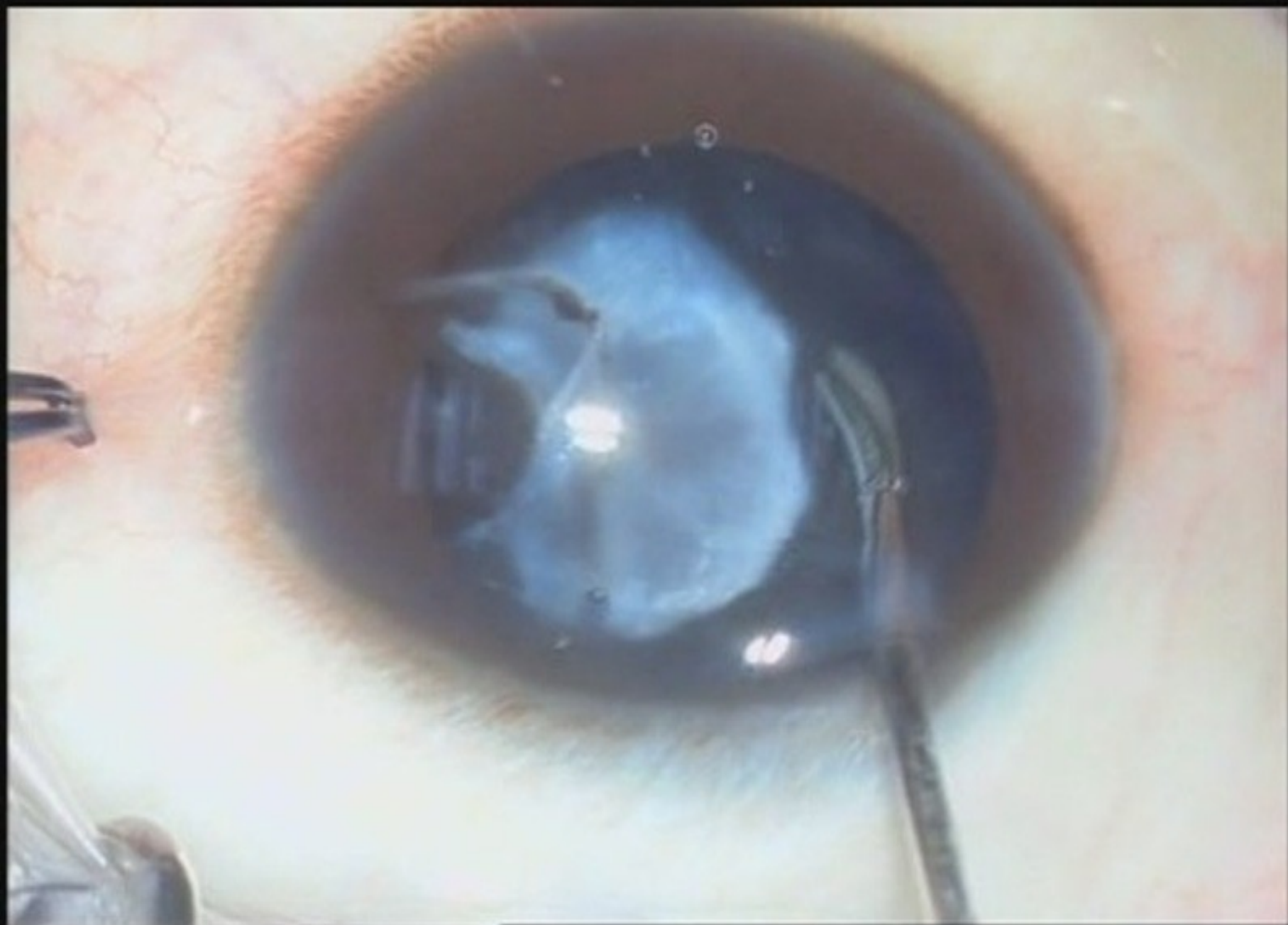

EOS 202
EGYPTIAN OP

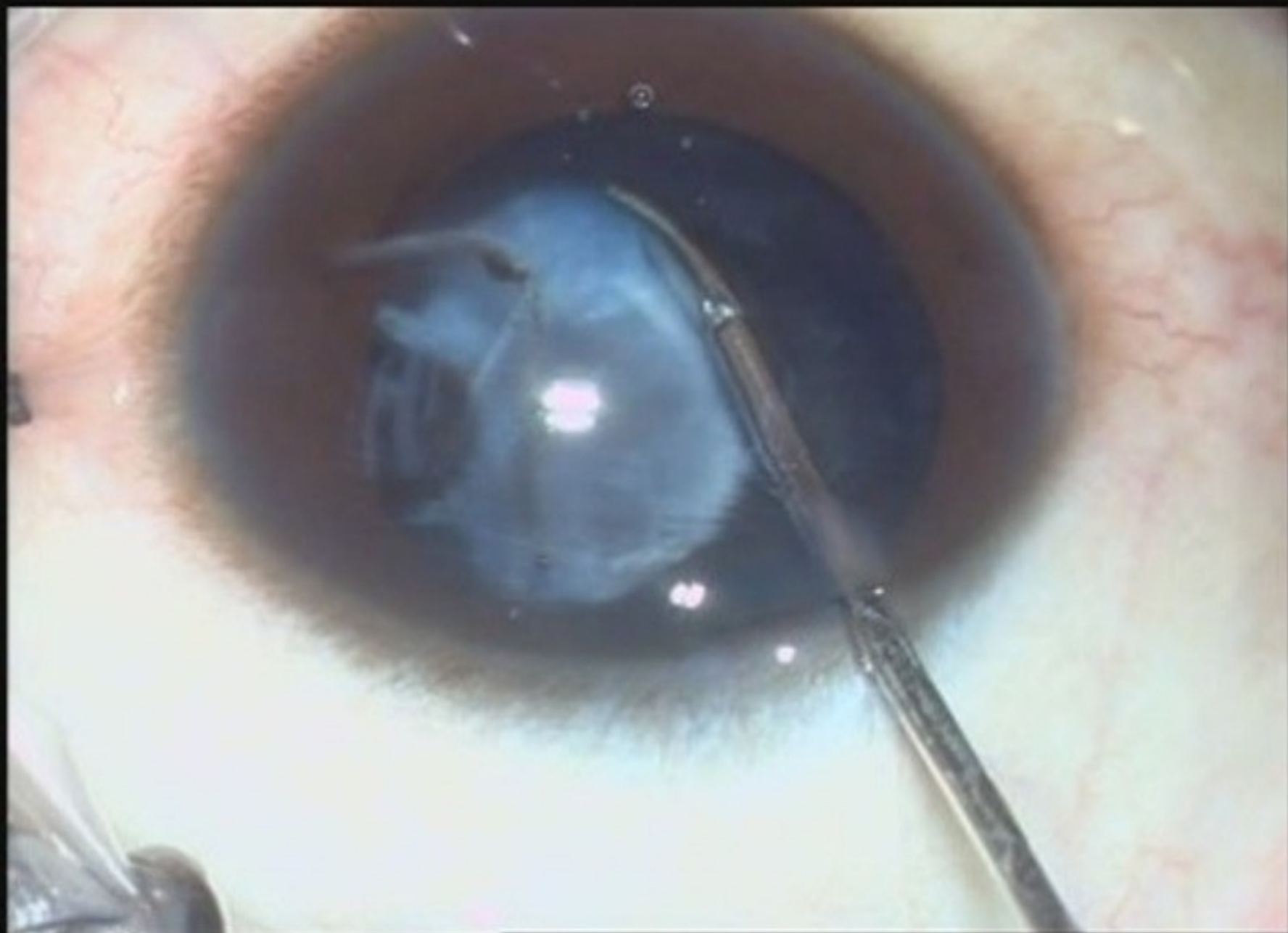

EOS 202
EGYPTIAN OP

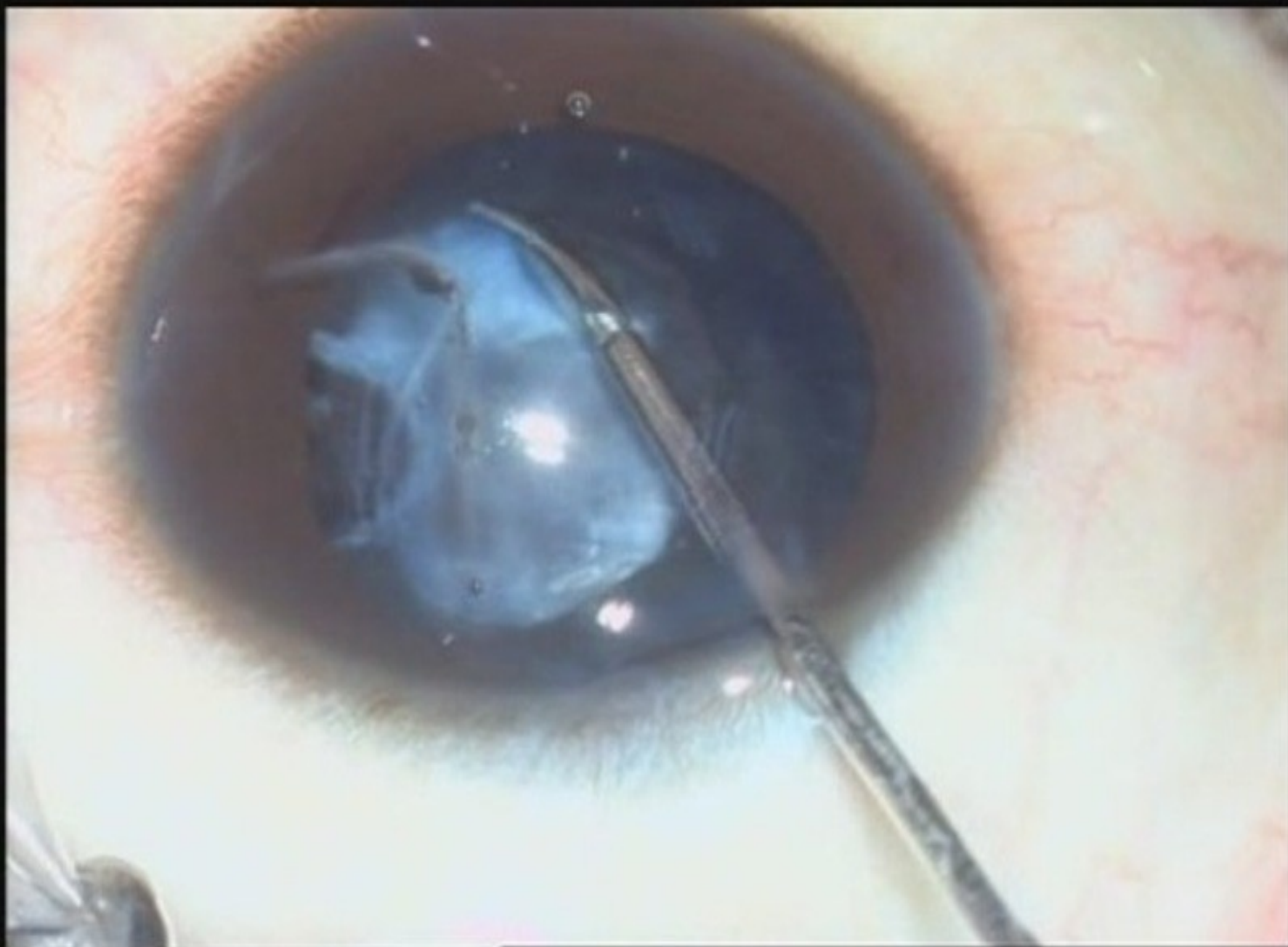

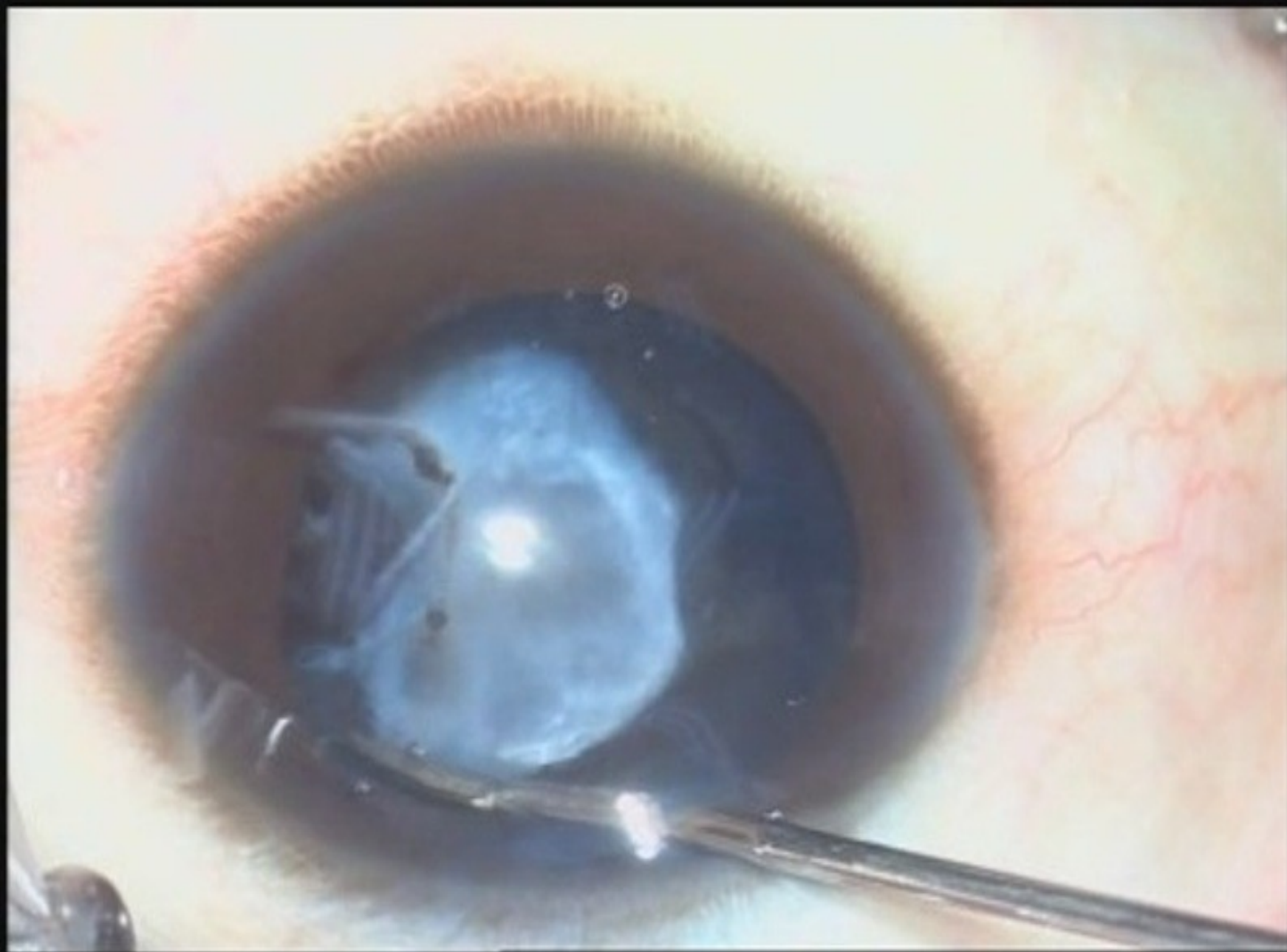

EOS 202
EGYPTIAN OPH



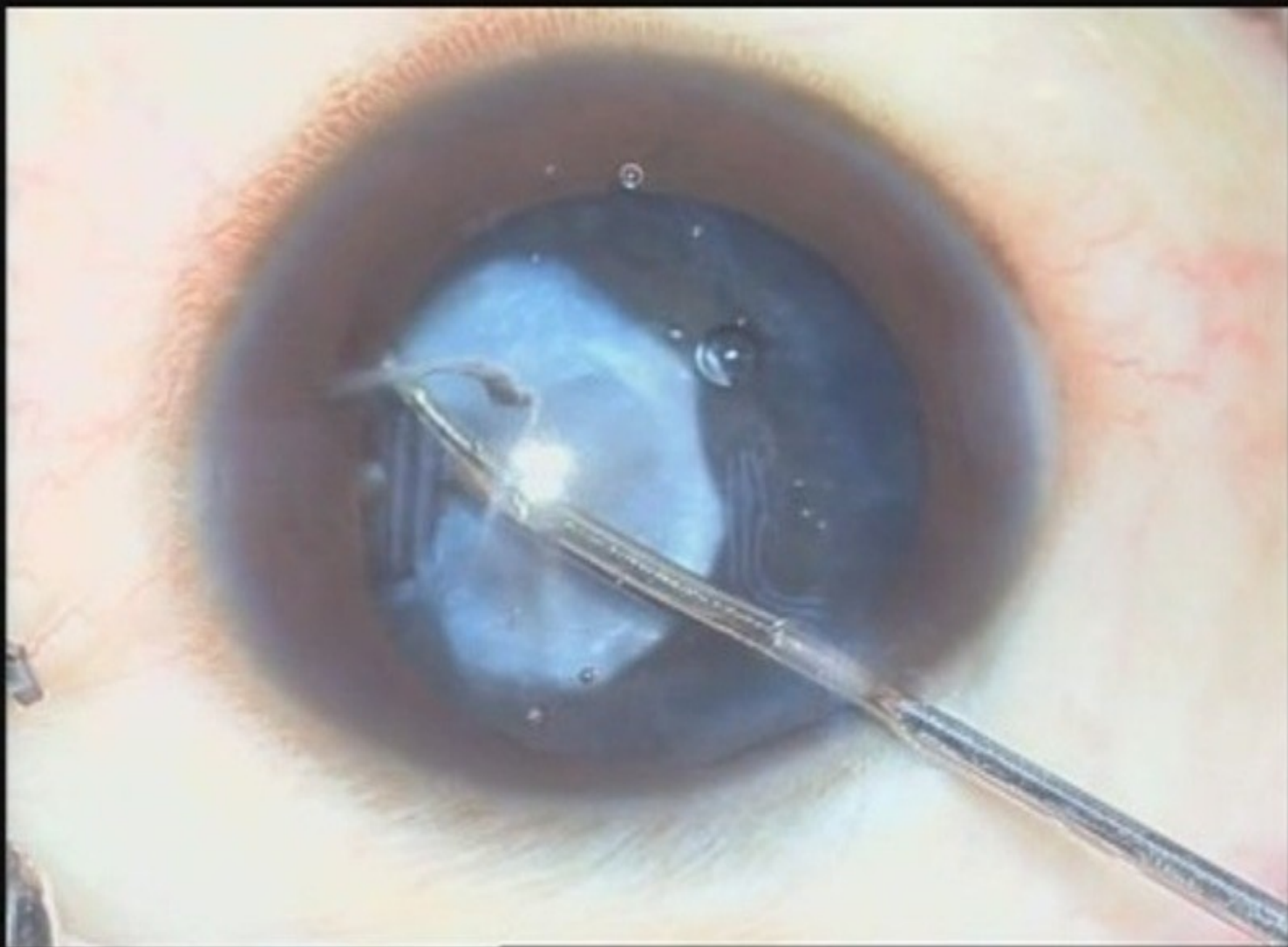

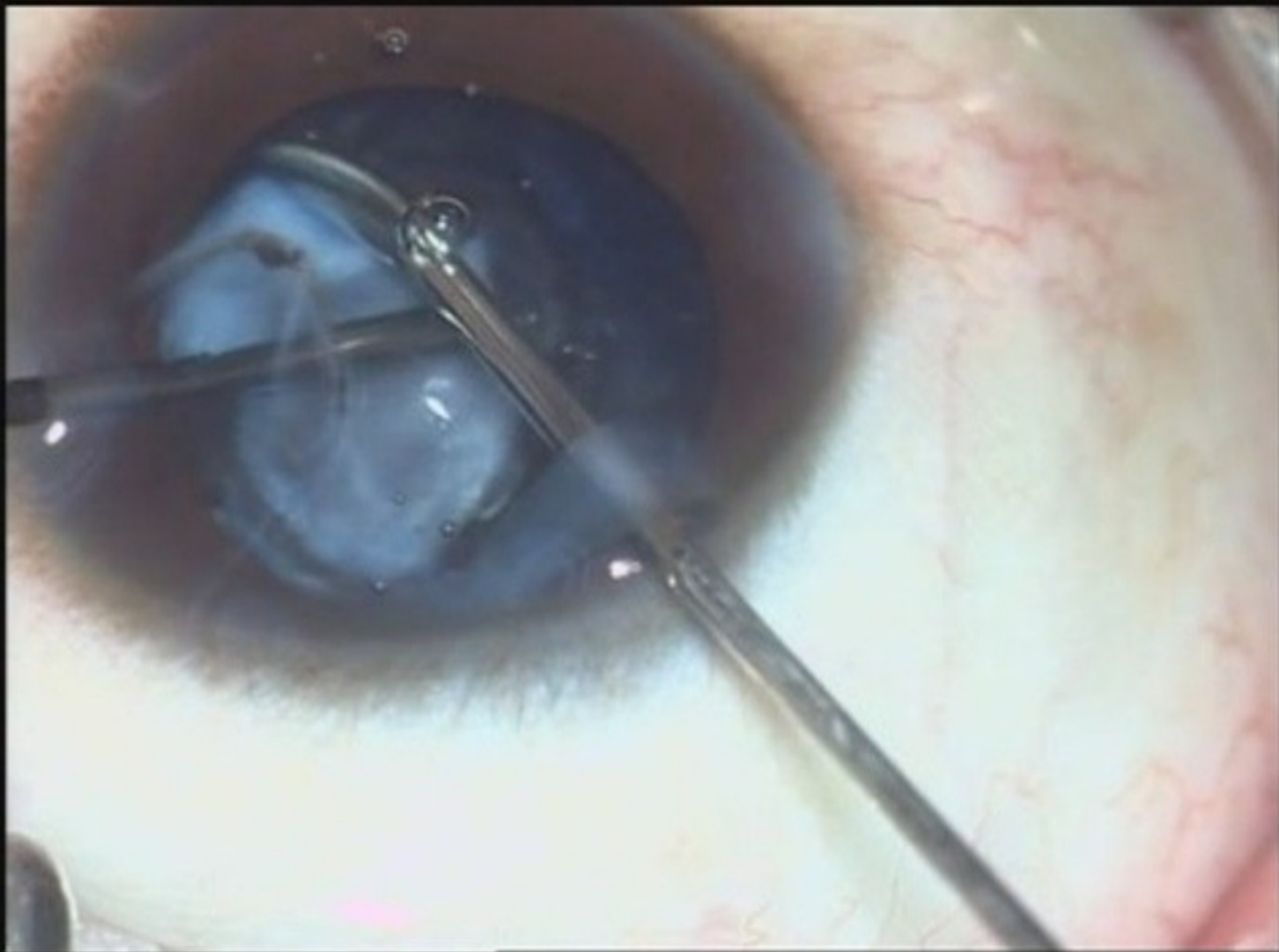

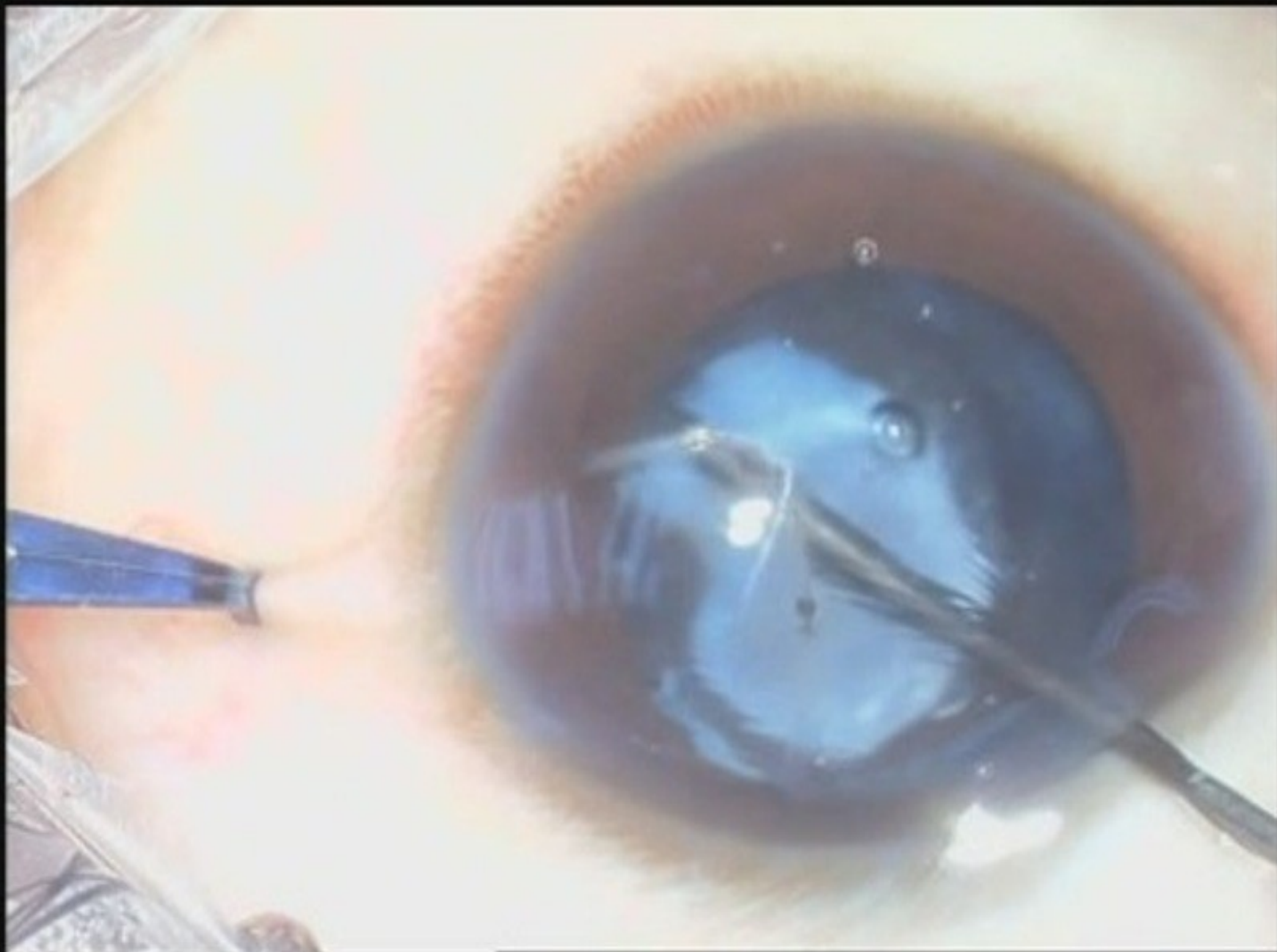

EOS 202
EGYPTIAN O



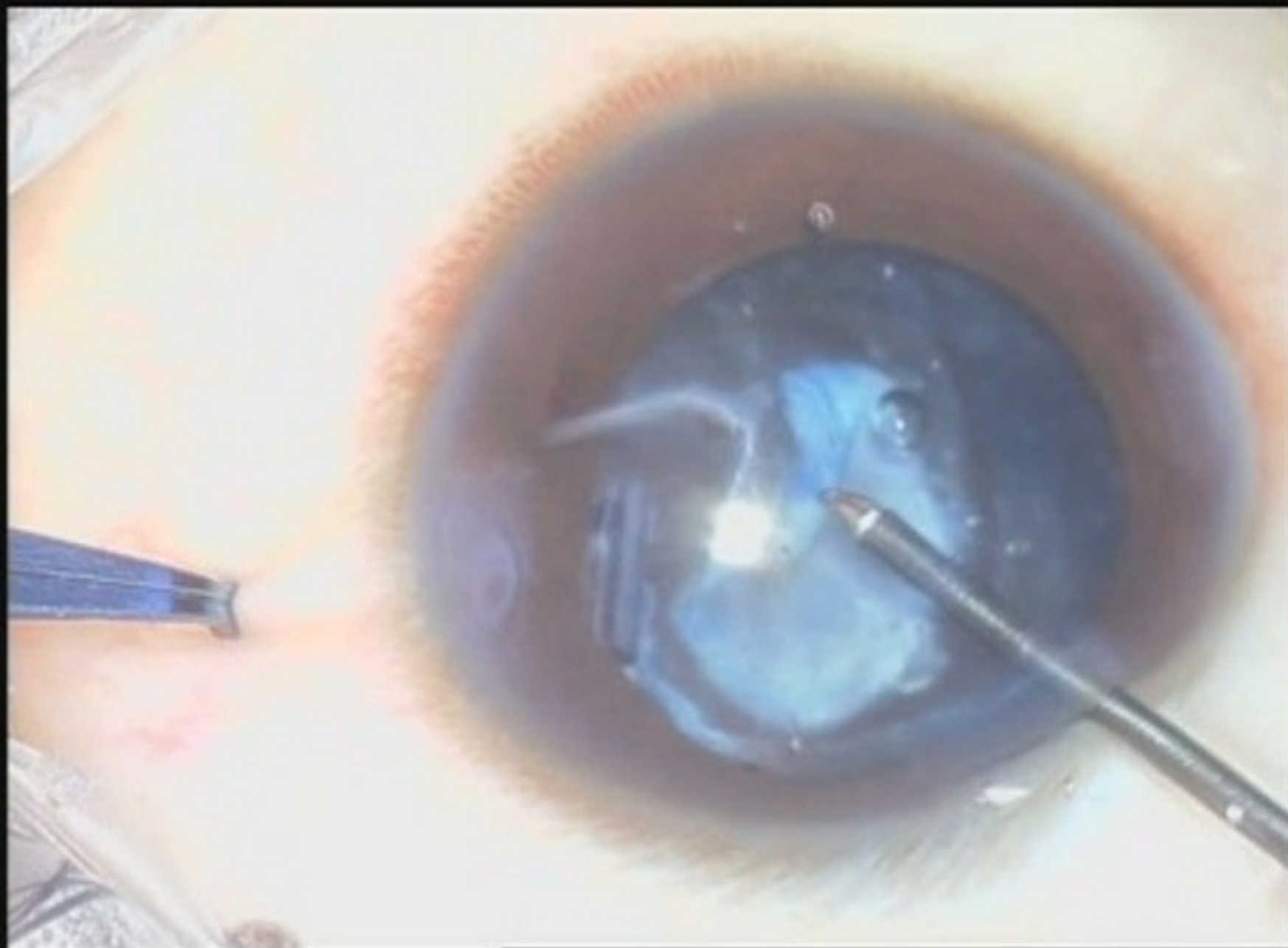

EOS 202
EGYPTIAN OPT



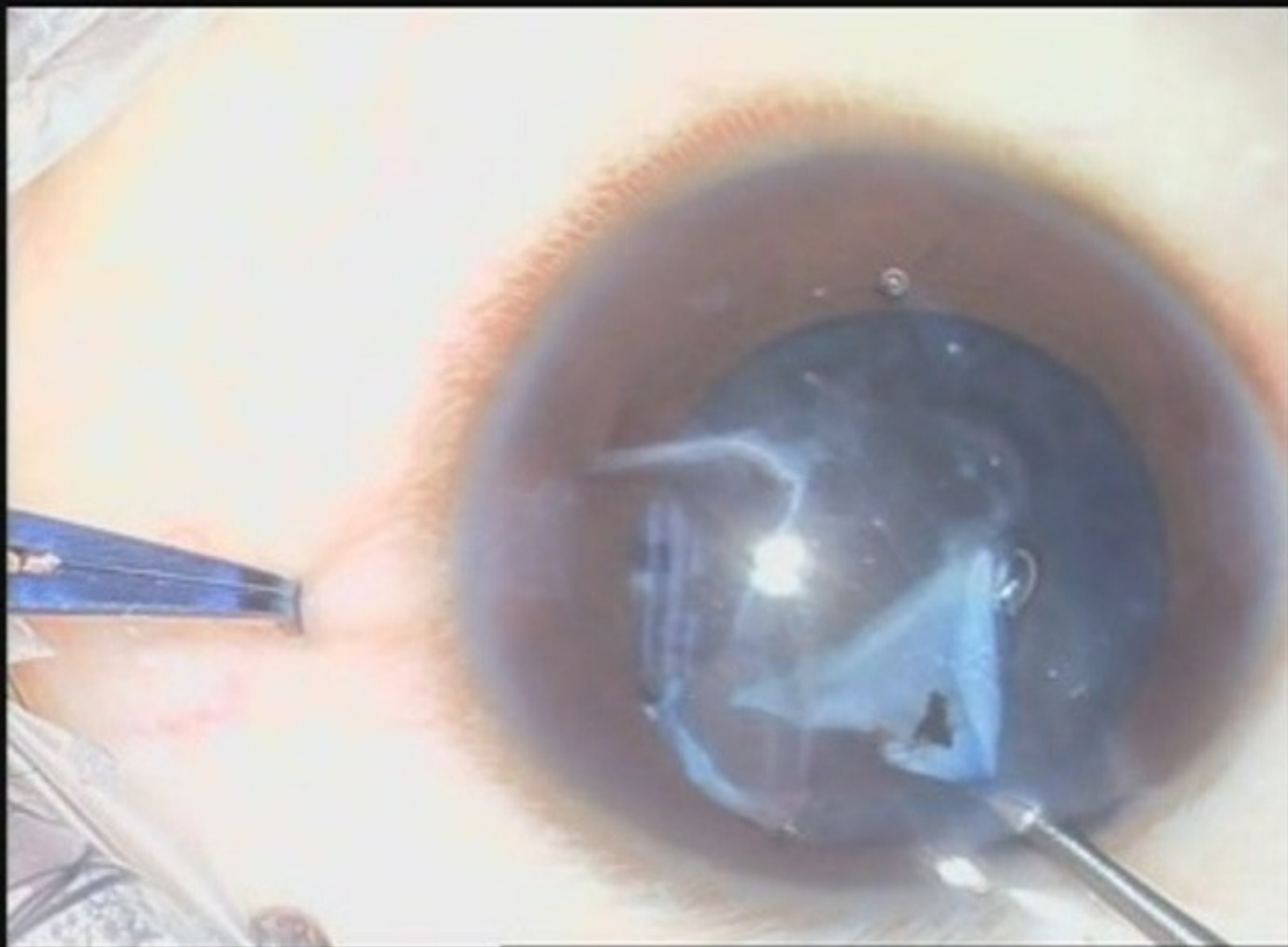

EOS 2023
EGYPTIAN OPTIC







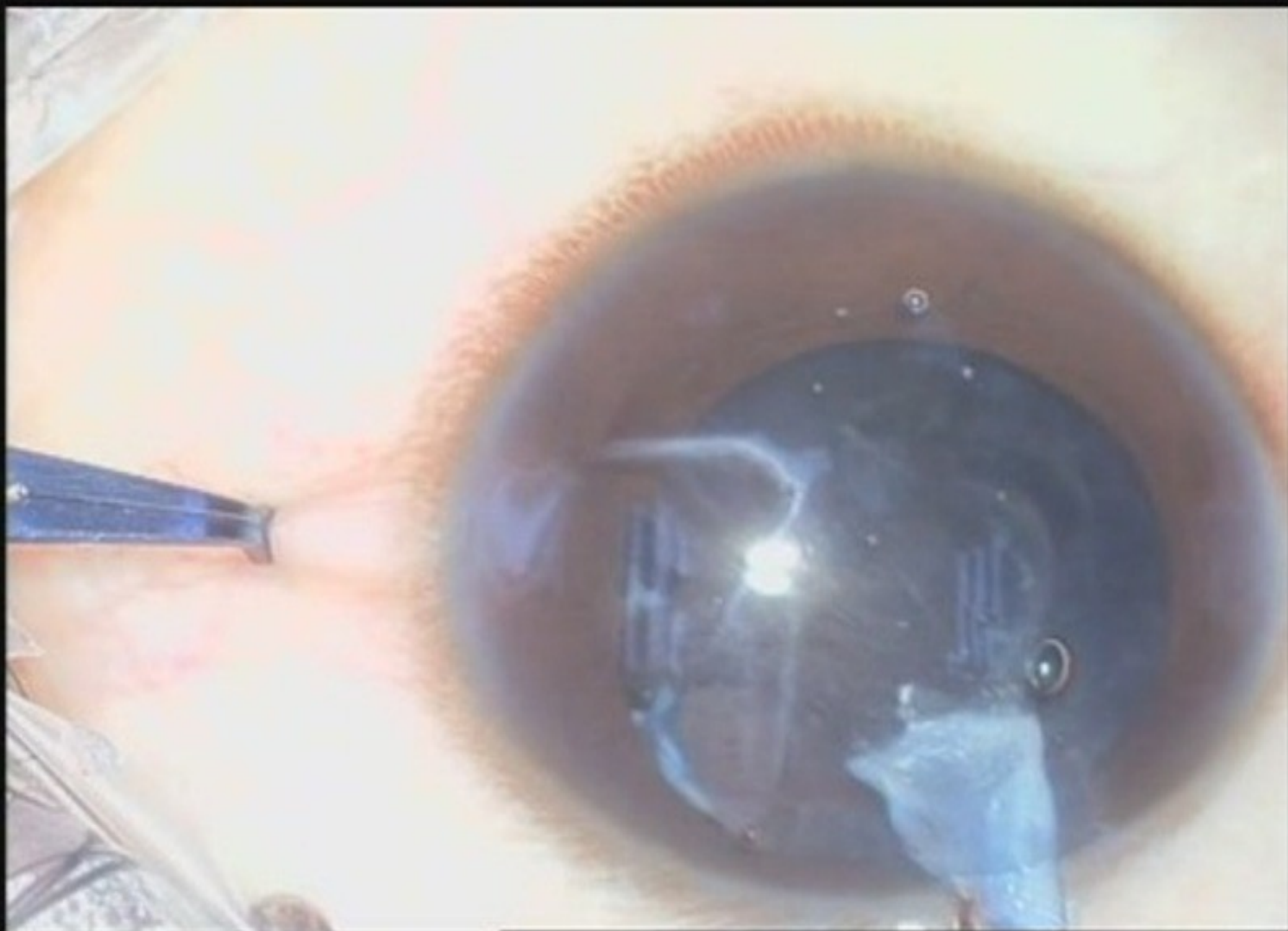

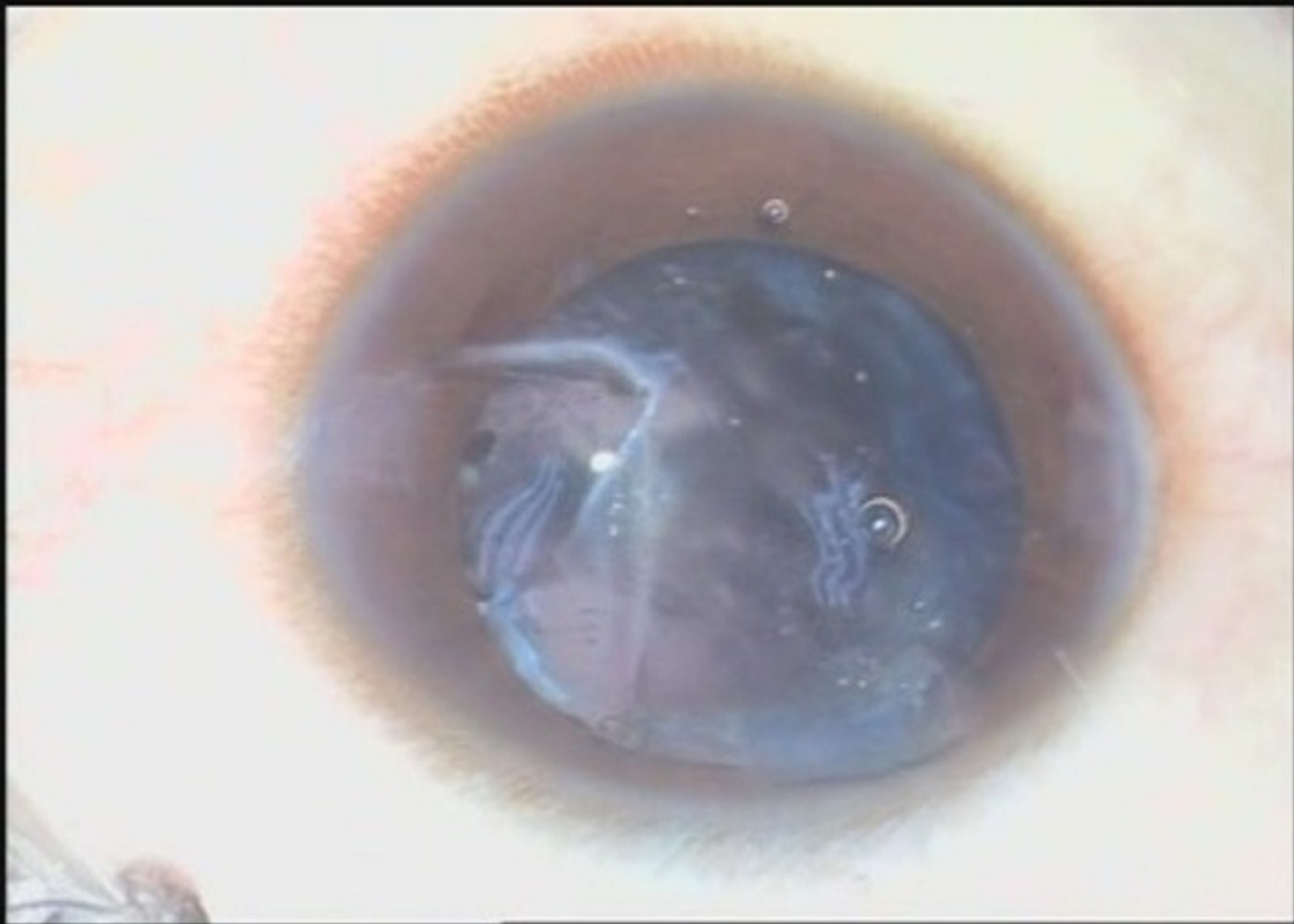

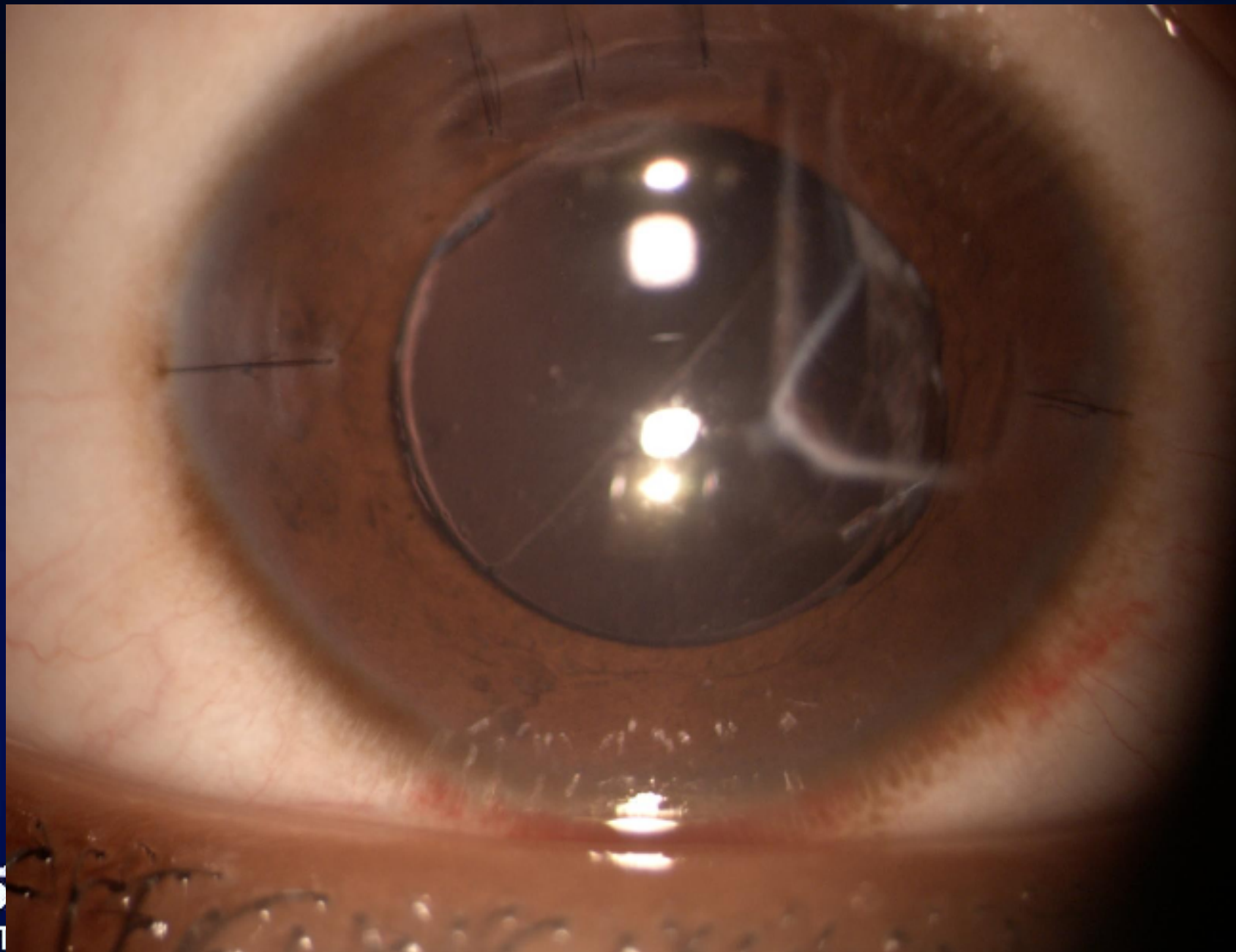

EOS 2025
EGYPTIAN OPHT

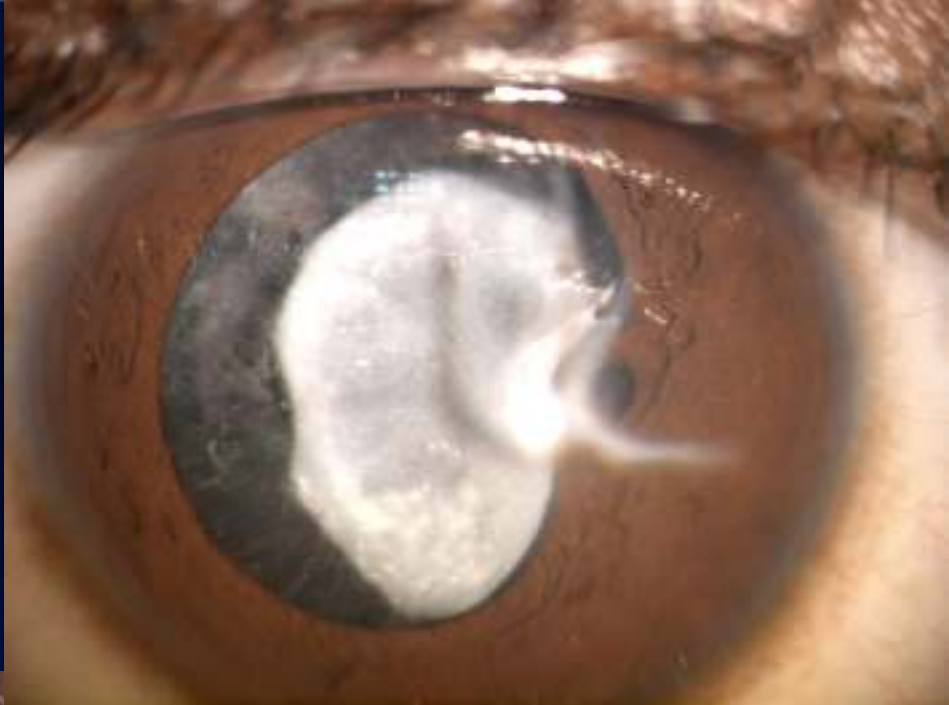

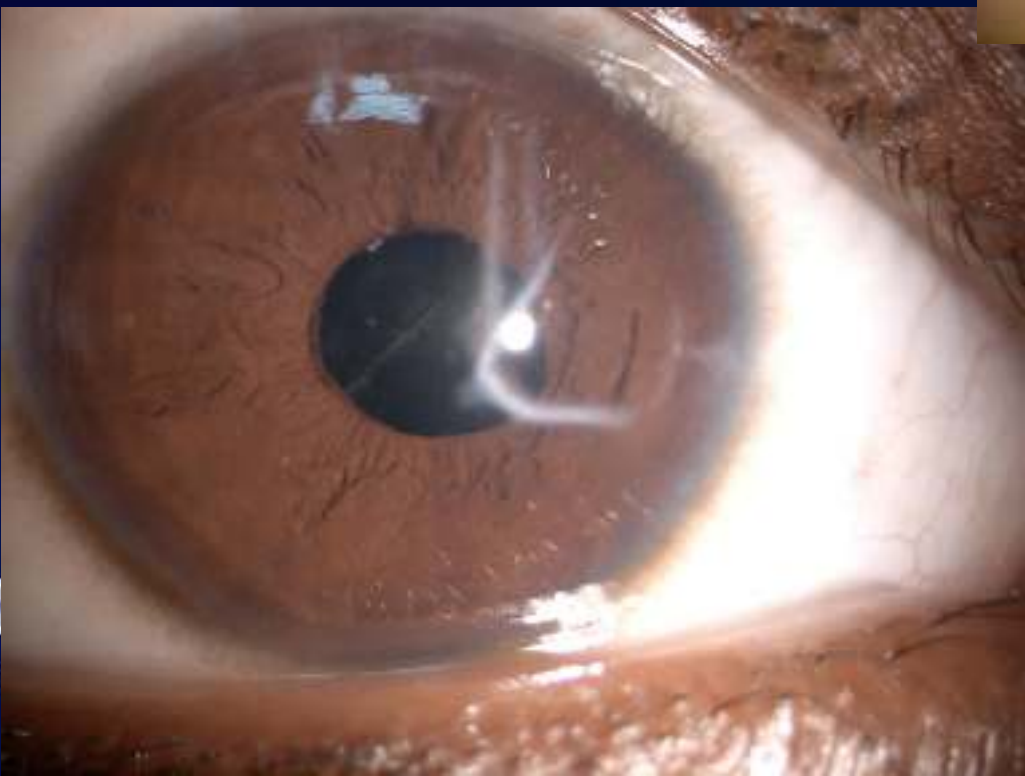

EOS 20
EGYPTIAN

Conclusions

EOS 2025

EGYPTIAN OPHTHALMOLOGICAL SOCIETY









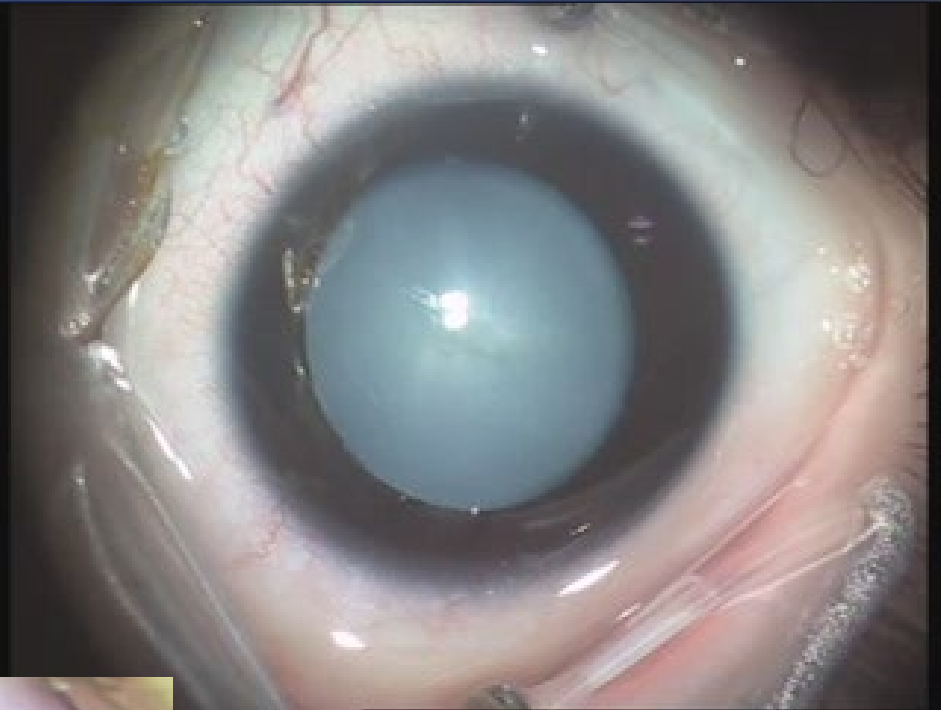

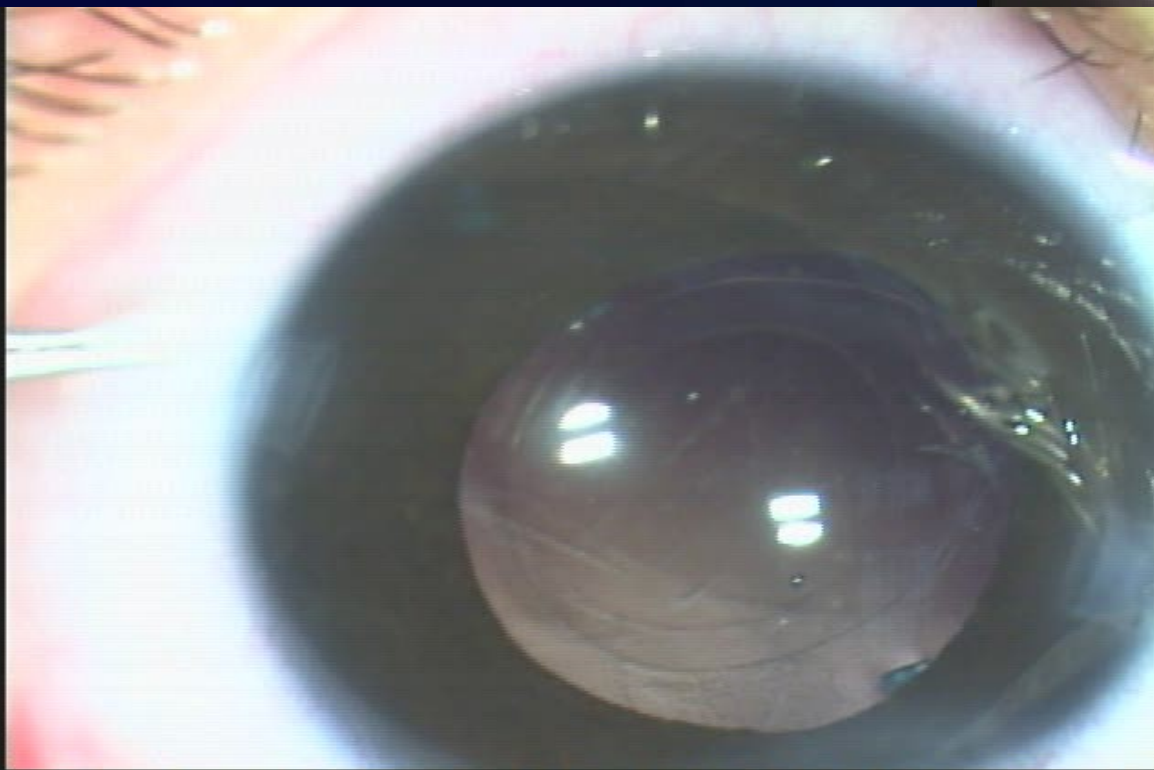

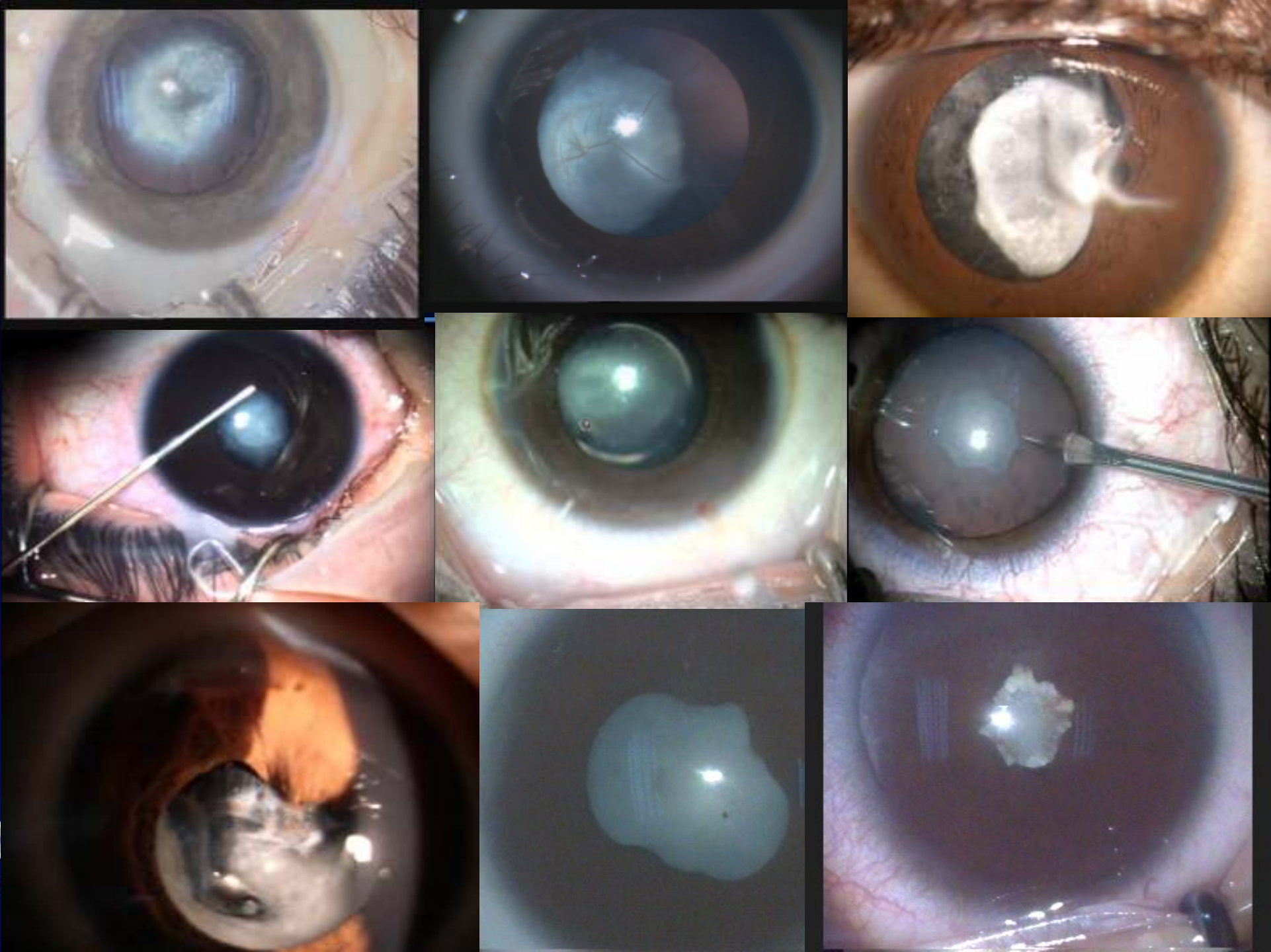

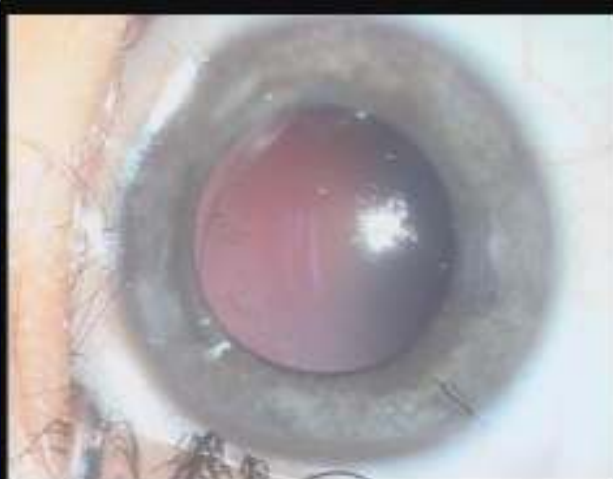

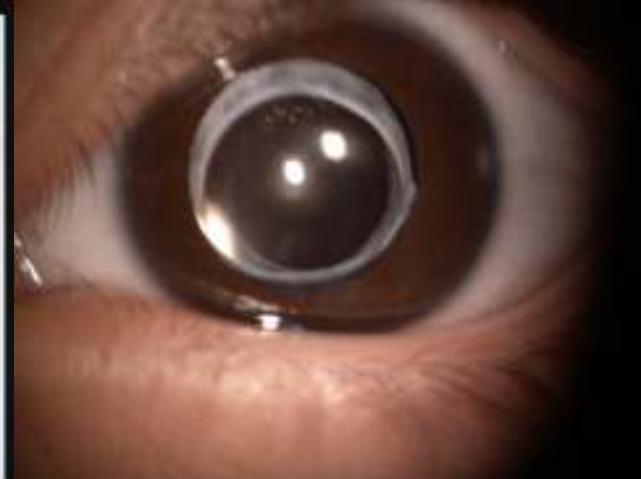

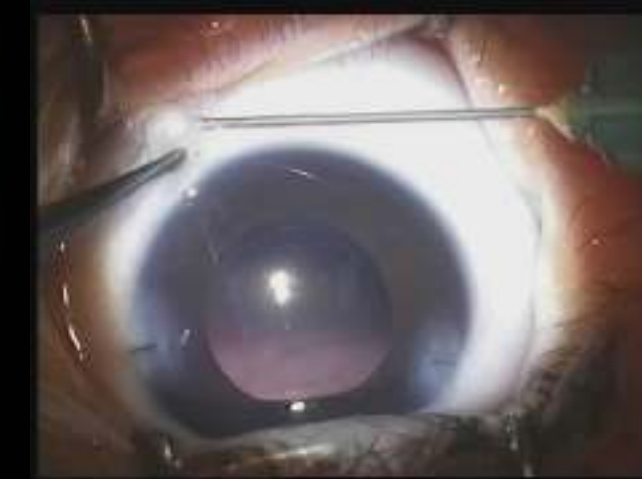

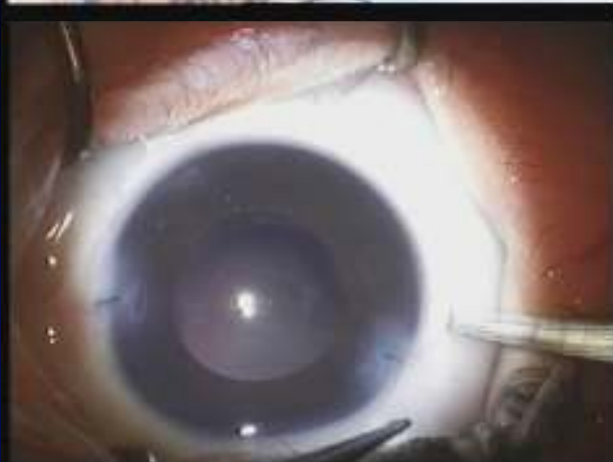

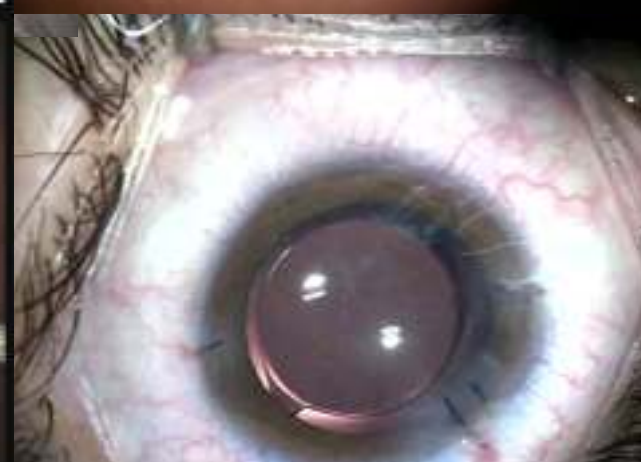

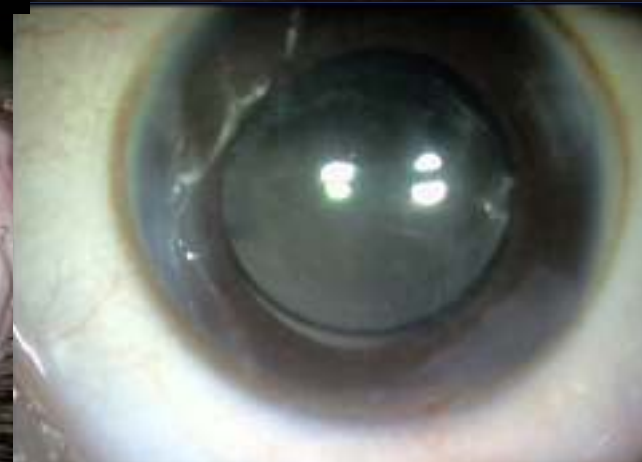

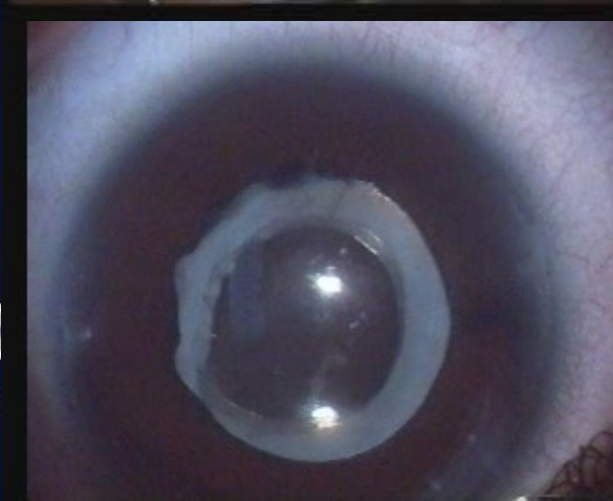

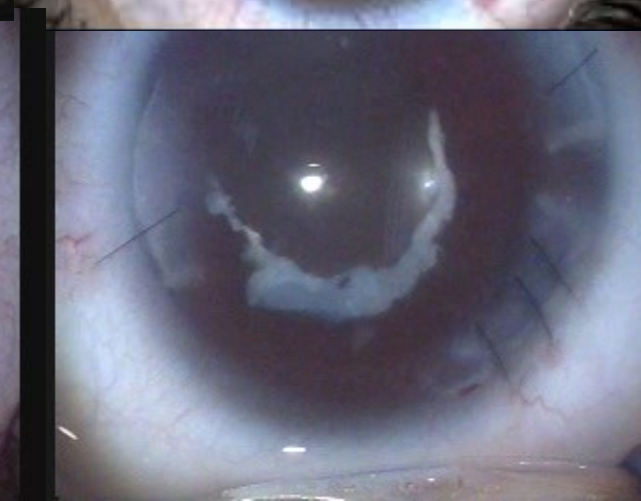

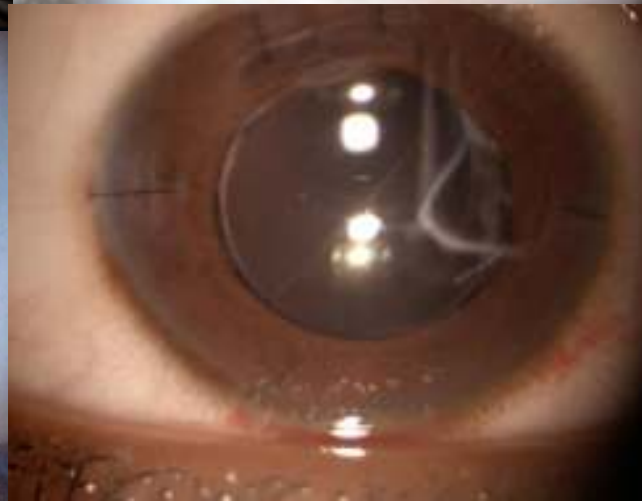

EOS 20
EGYPTIAN



Thank
you