

“Pupil Snap” Sign Recognizing the Unseen in Pupil Behavior

.AHMED GHONEIM,MD

Prof. of Ophthalmology
Tanta University
EGYPT
EOS president 2025



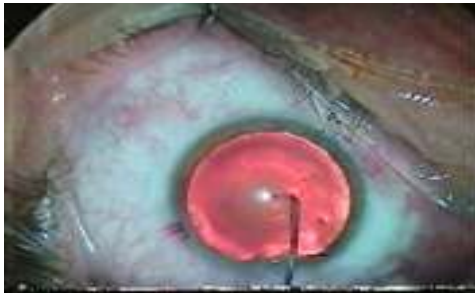

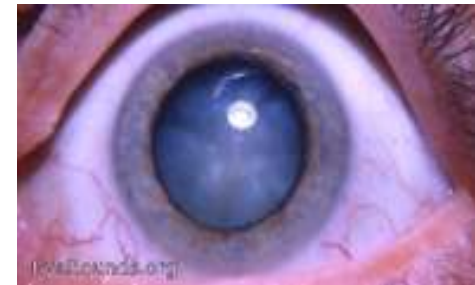

Even in the early beginning

DR A.Ghoneim

White Swan
Signature

ELLIPSE



Asp Rate



Vacuum

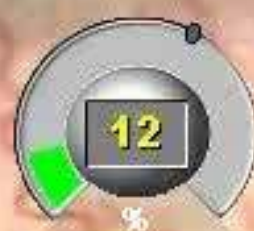

Power

32% AVG

Short Pulse (40 pps)

Look very carefully ??



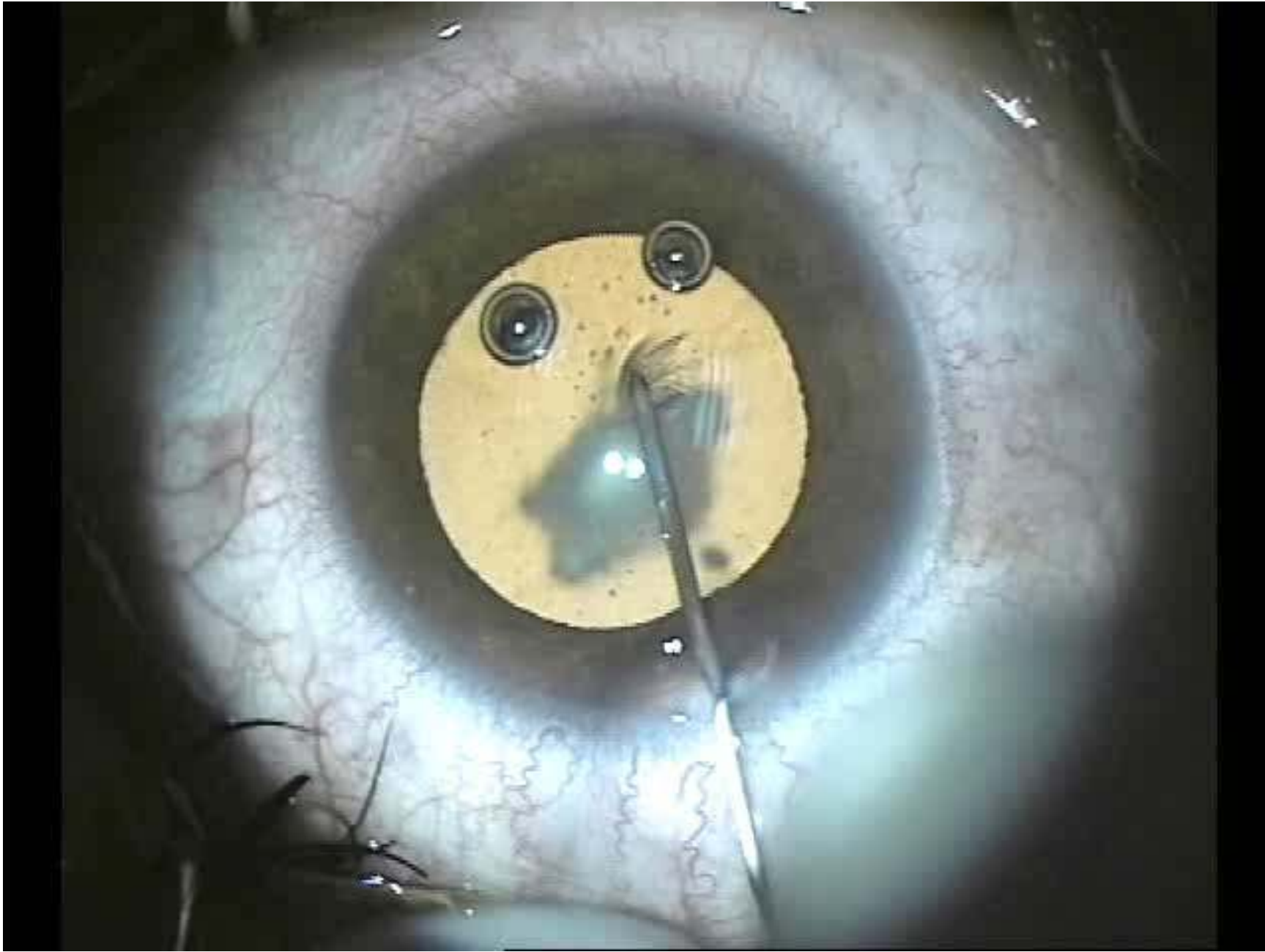

Use your other hand..



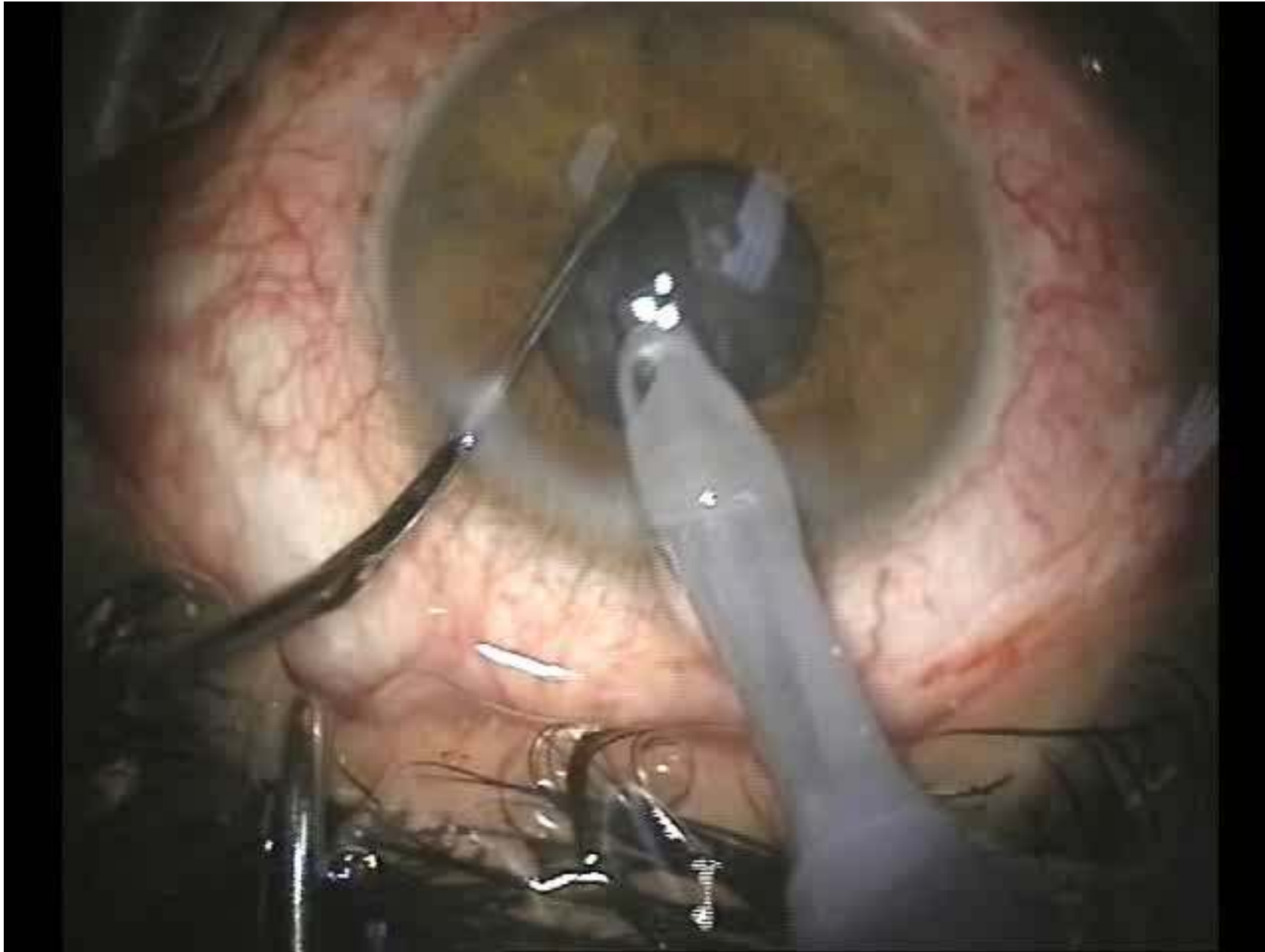

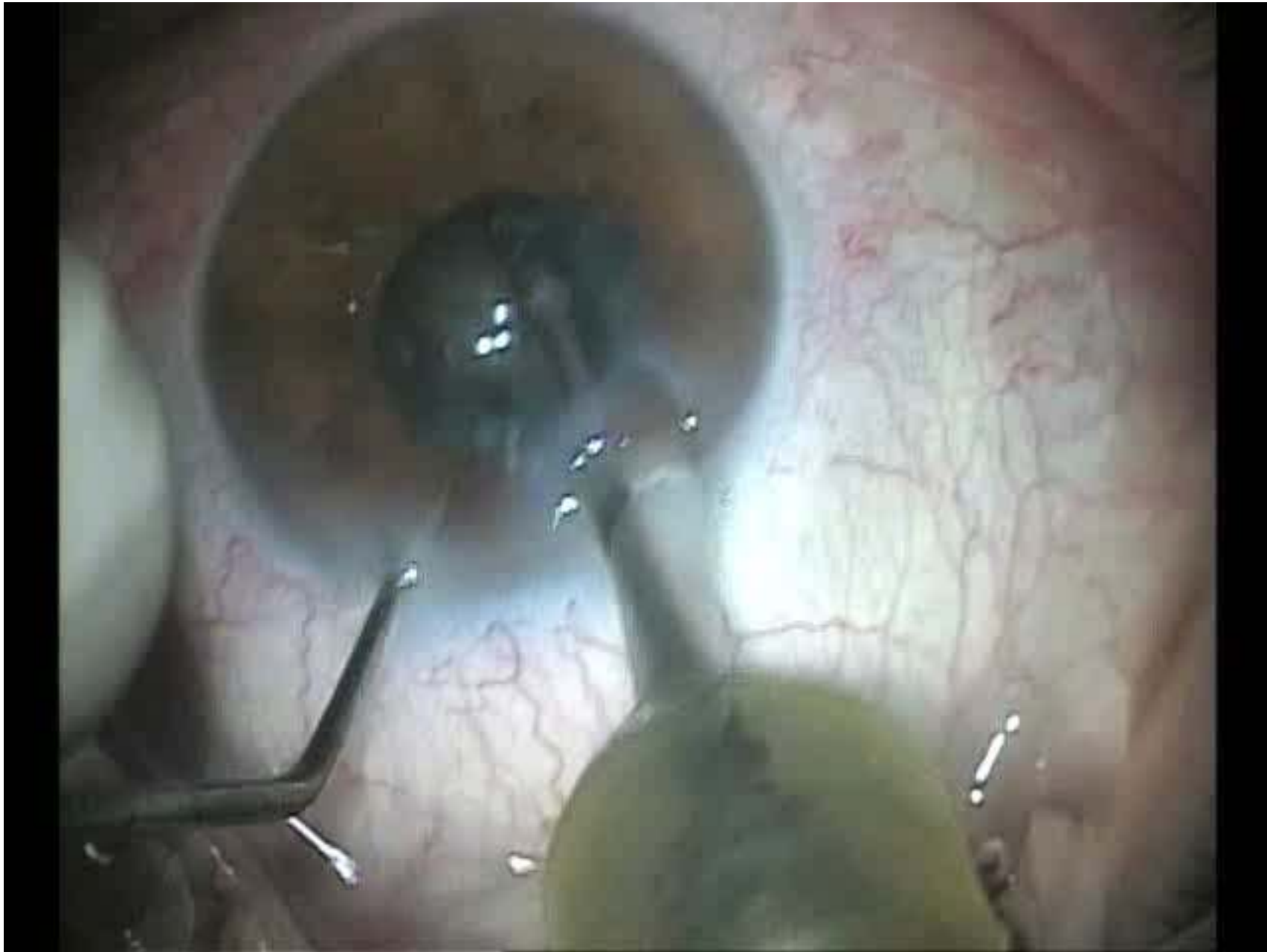

Slow Motion...



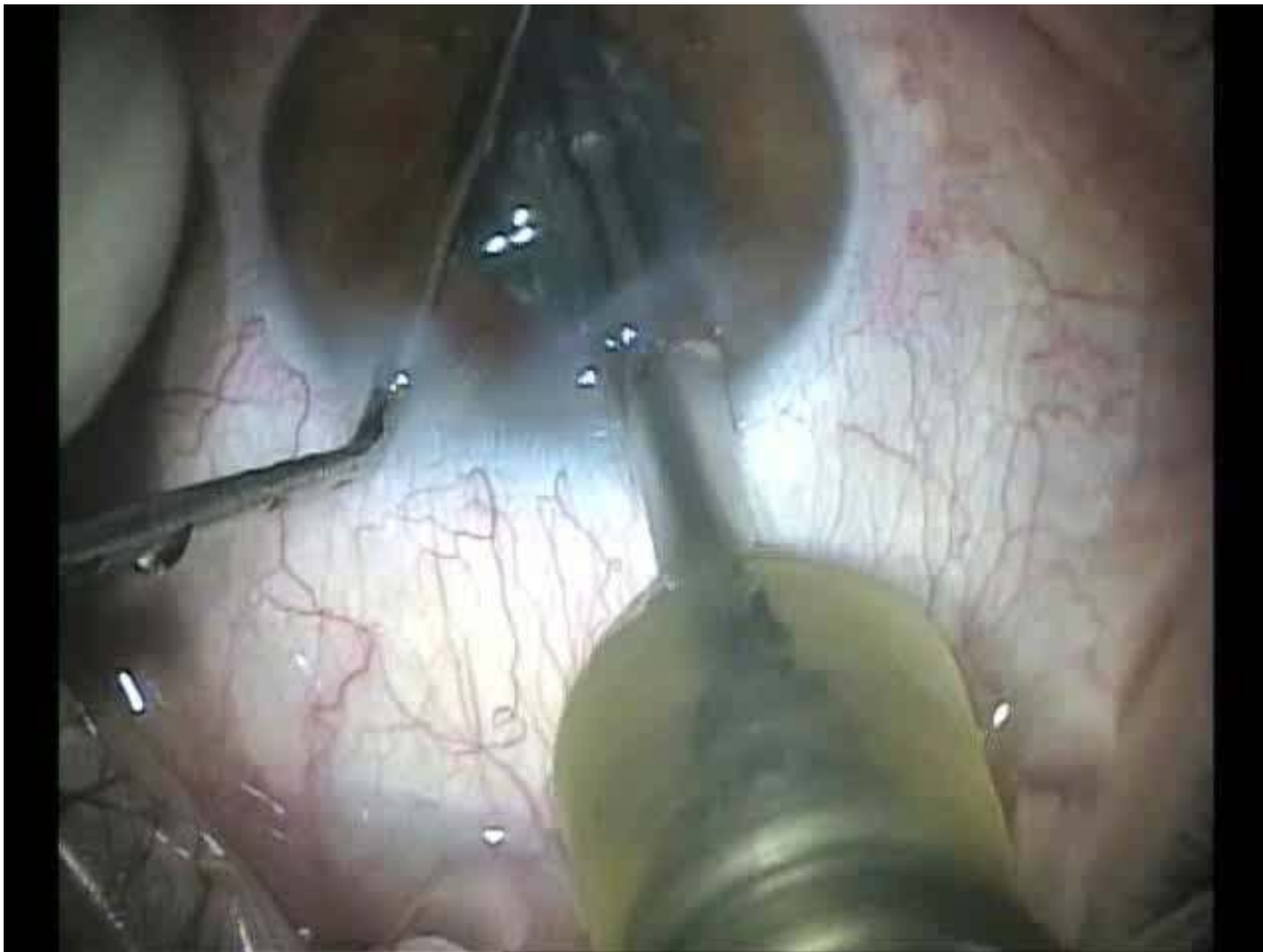

Slow motion

Ahmed Ghoneim,MD

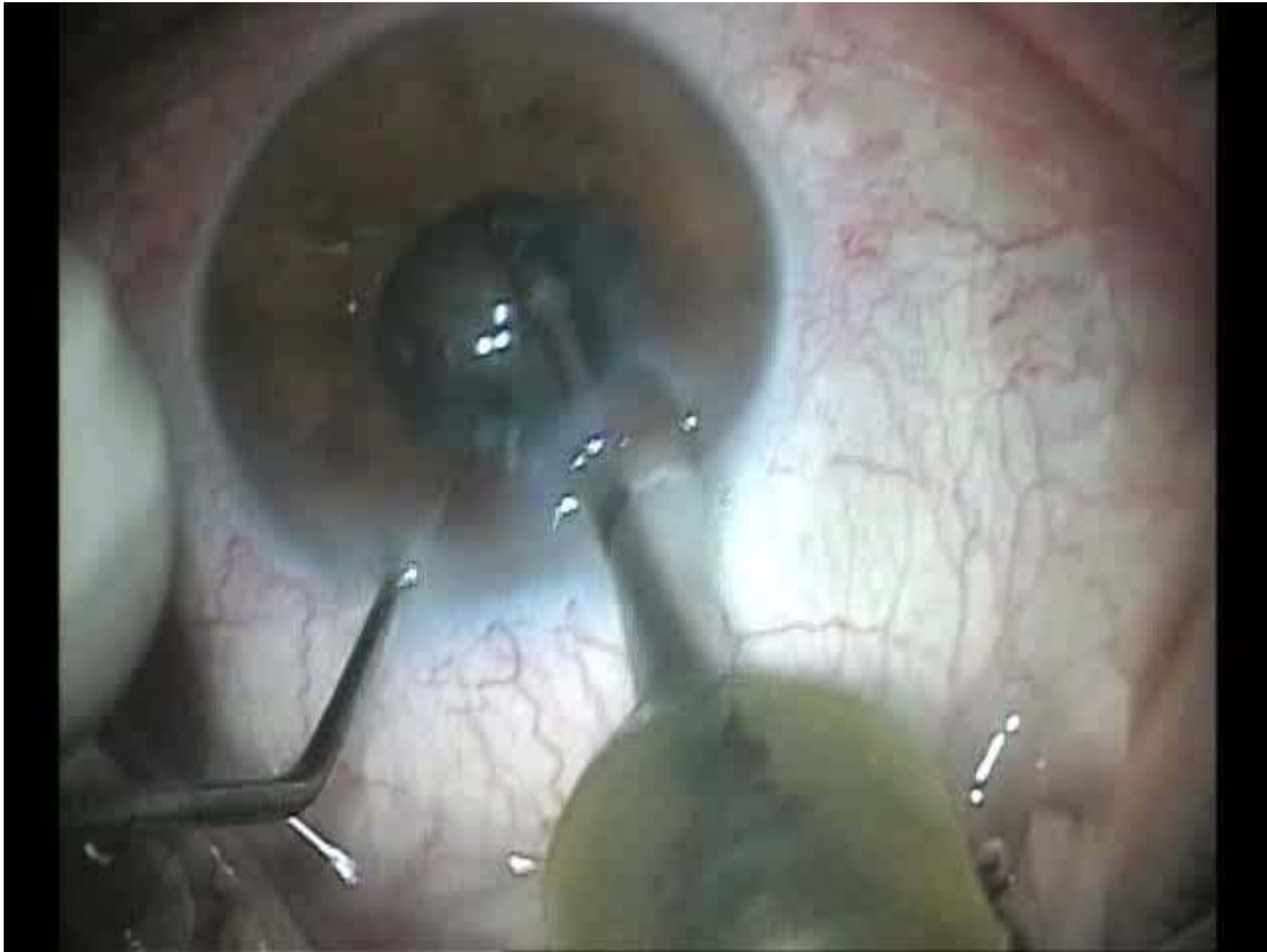

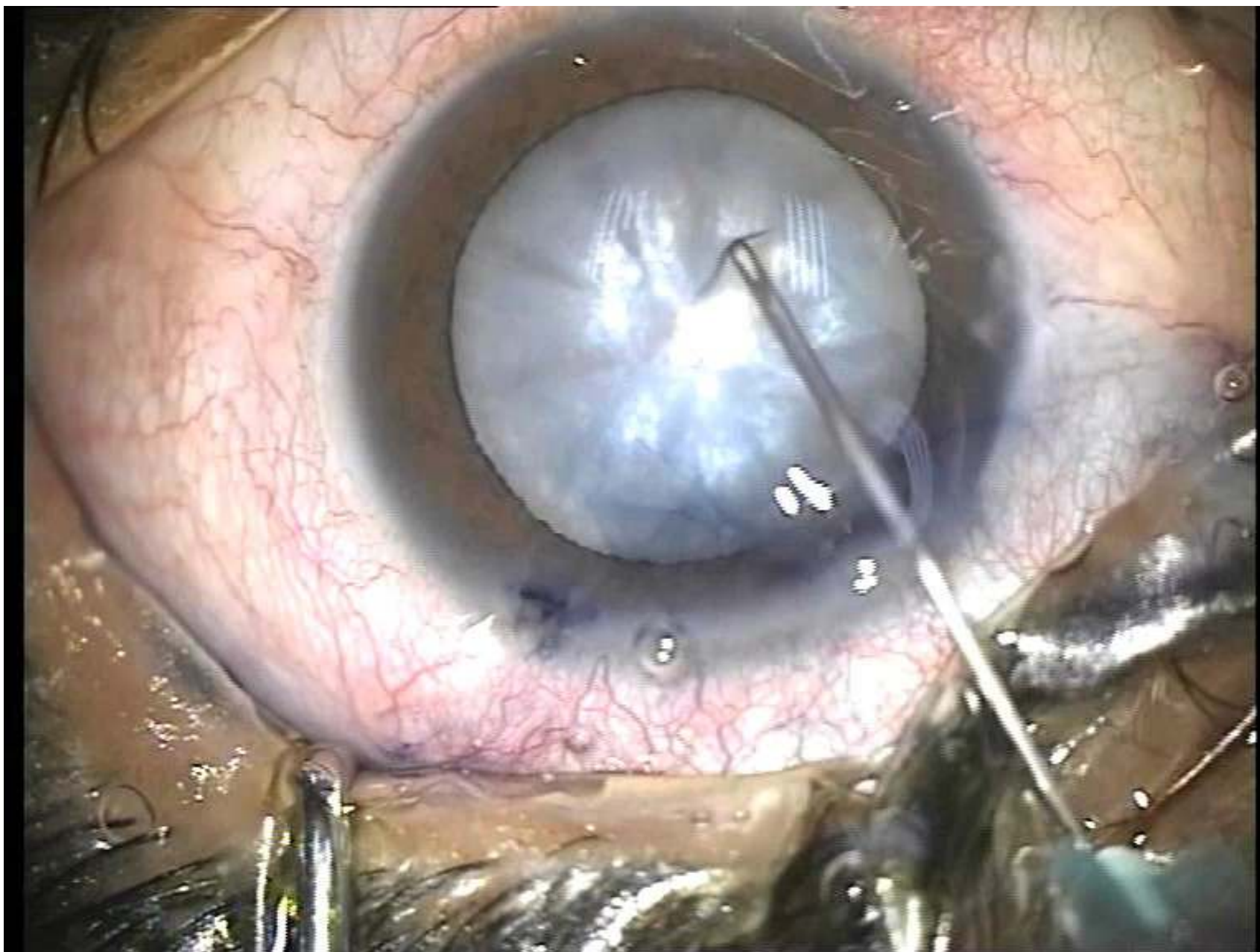

Ahmed ghoneim, MD



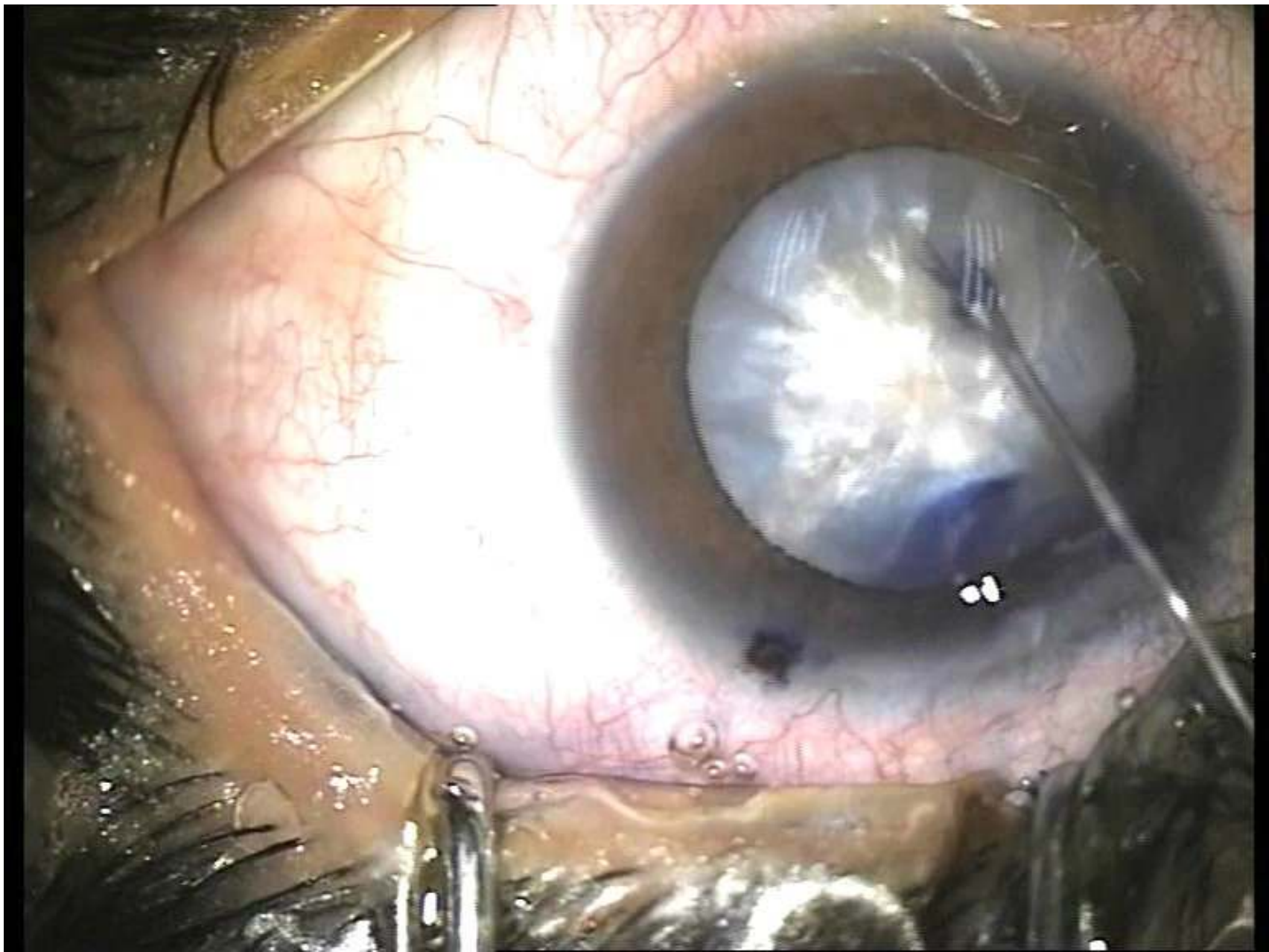

Ahmed ghoneim,MD







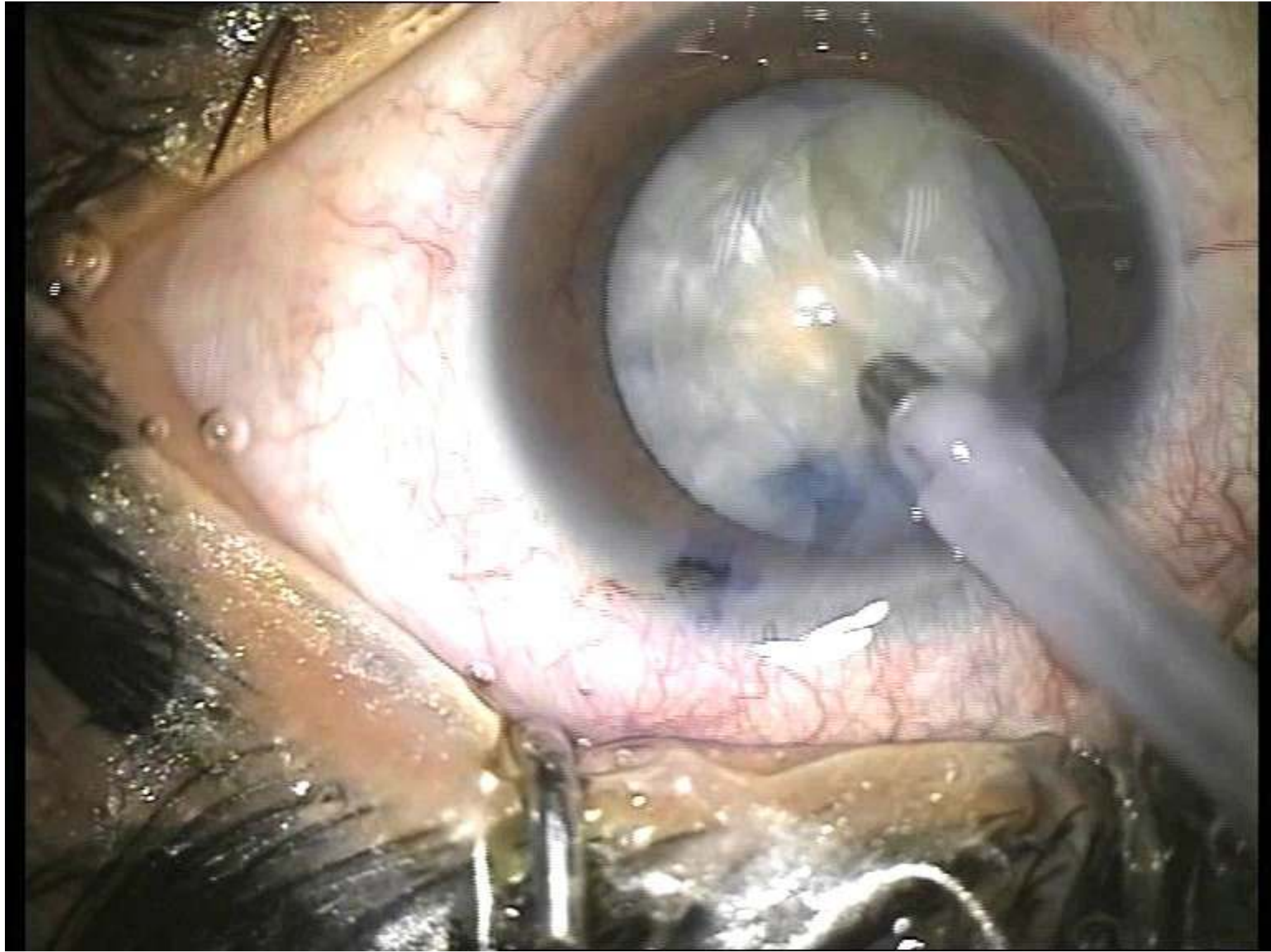

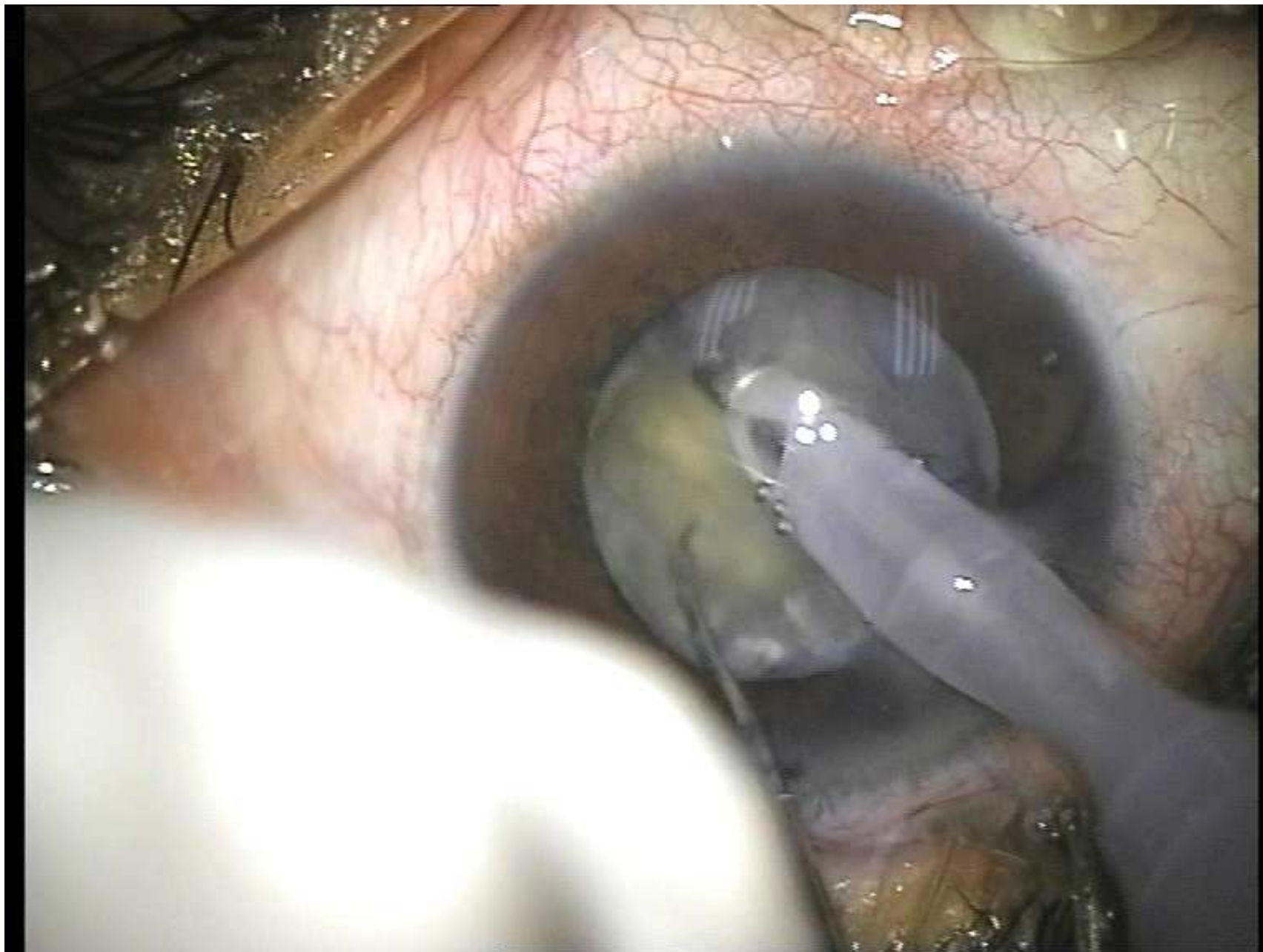

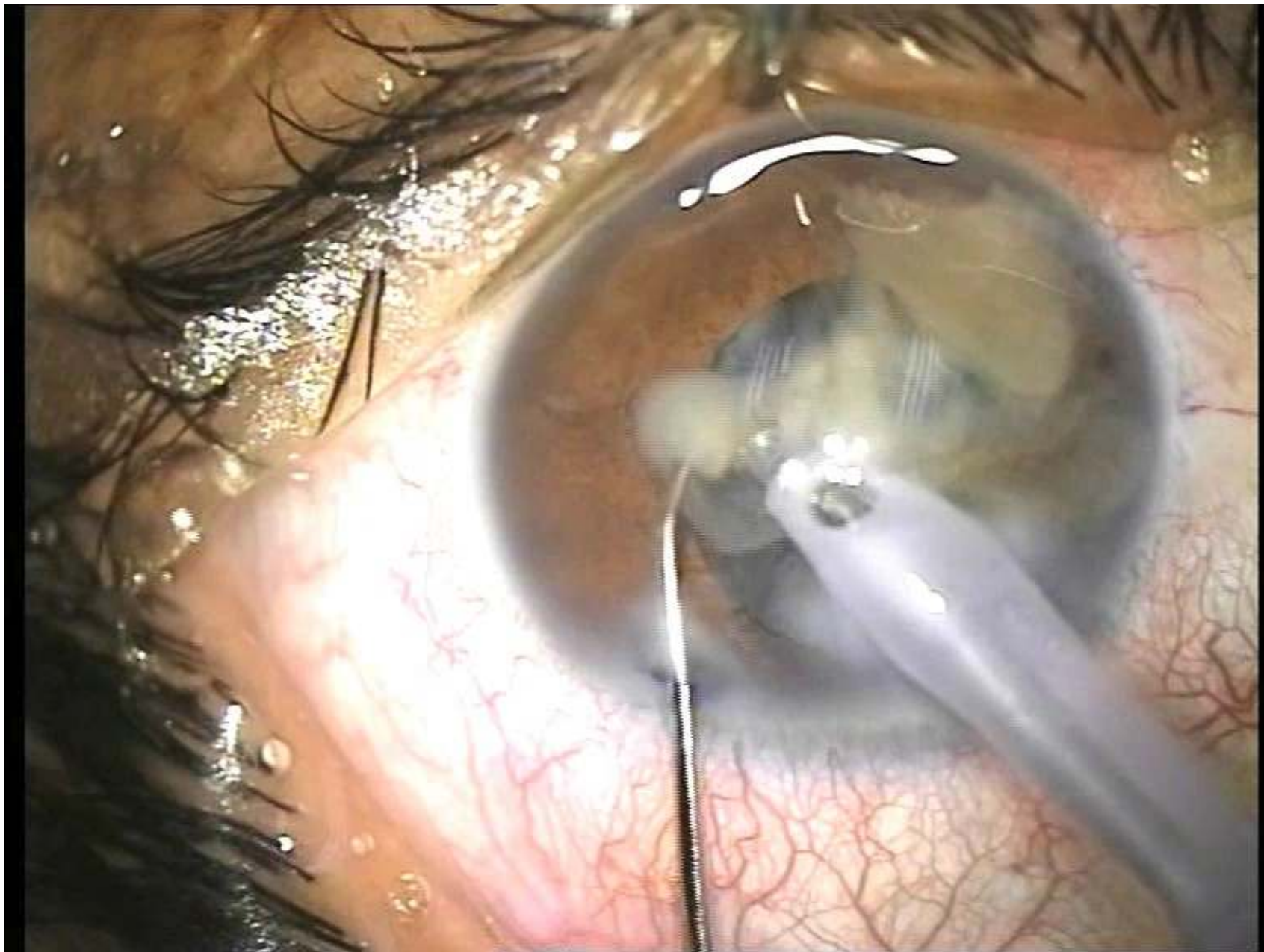

Ahmed ghoneim, MD



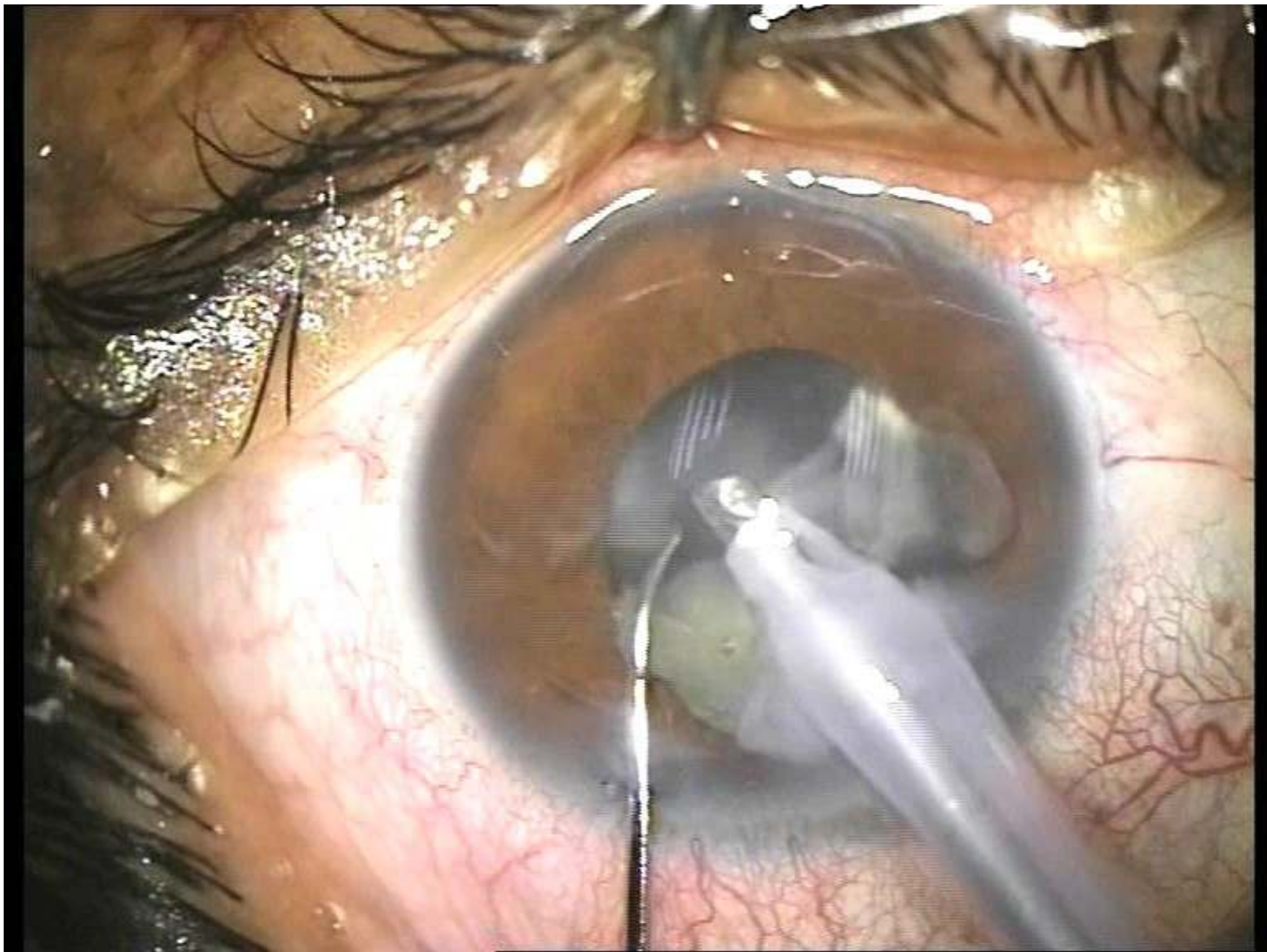

Ahmed ghoneim,MD

Flap motility: a sign in anterior capsular tears - Video abstract ID 1...

Dove Medical Press

RELATION OF POSTERIOR CAPSULE RUPTURE AND INVERTED NATURE OF FLAP

FLAP INVERTED	POSTERIOR CAPSULE RUPTURE			p-Value
	YES	NO	TOTAL	
YES	4 (100%)	0	4	<0.001
NO	0	21 (100%)	21	
TOTAL	4	21	25	

1:30 / 2:57



More videos
Tap or swipe up to see all



veritas
Vision System

Dr.Ahmed Ghoneim

IA



Asp



Vac



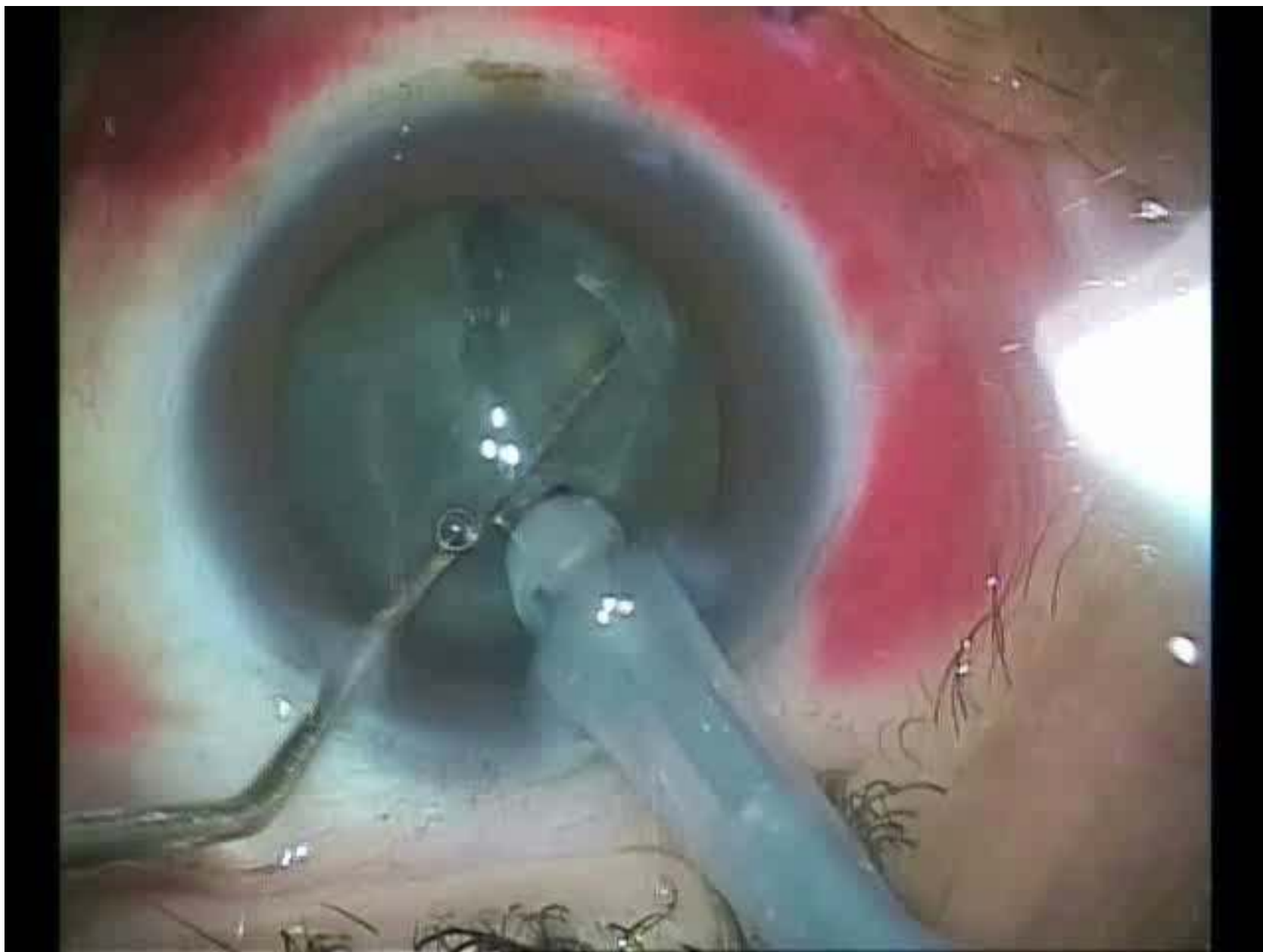

Slow Motion...



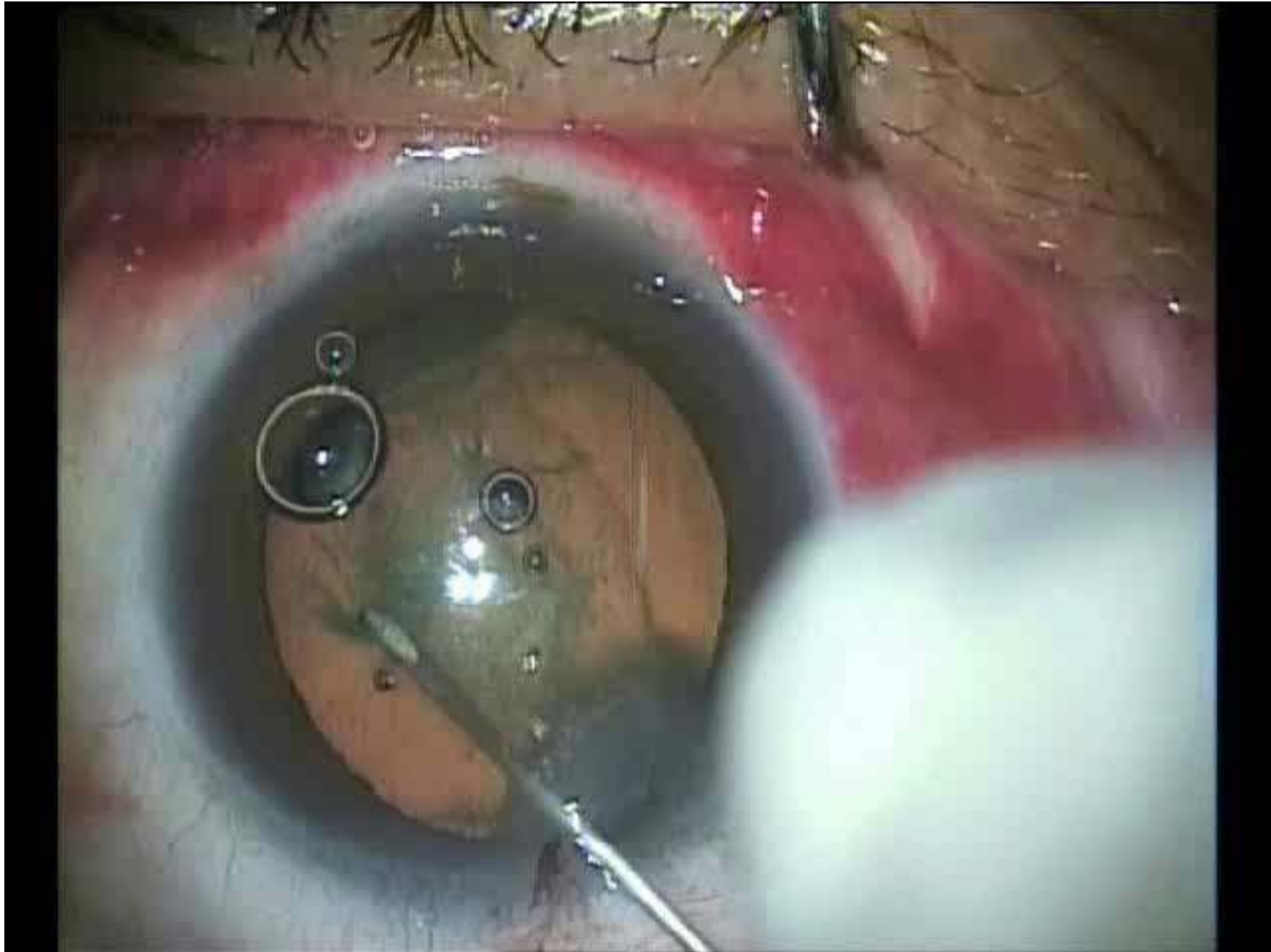

Now See It Again



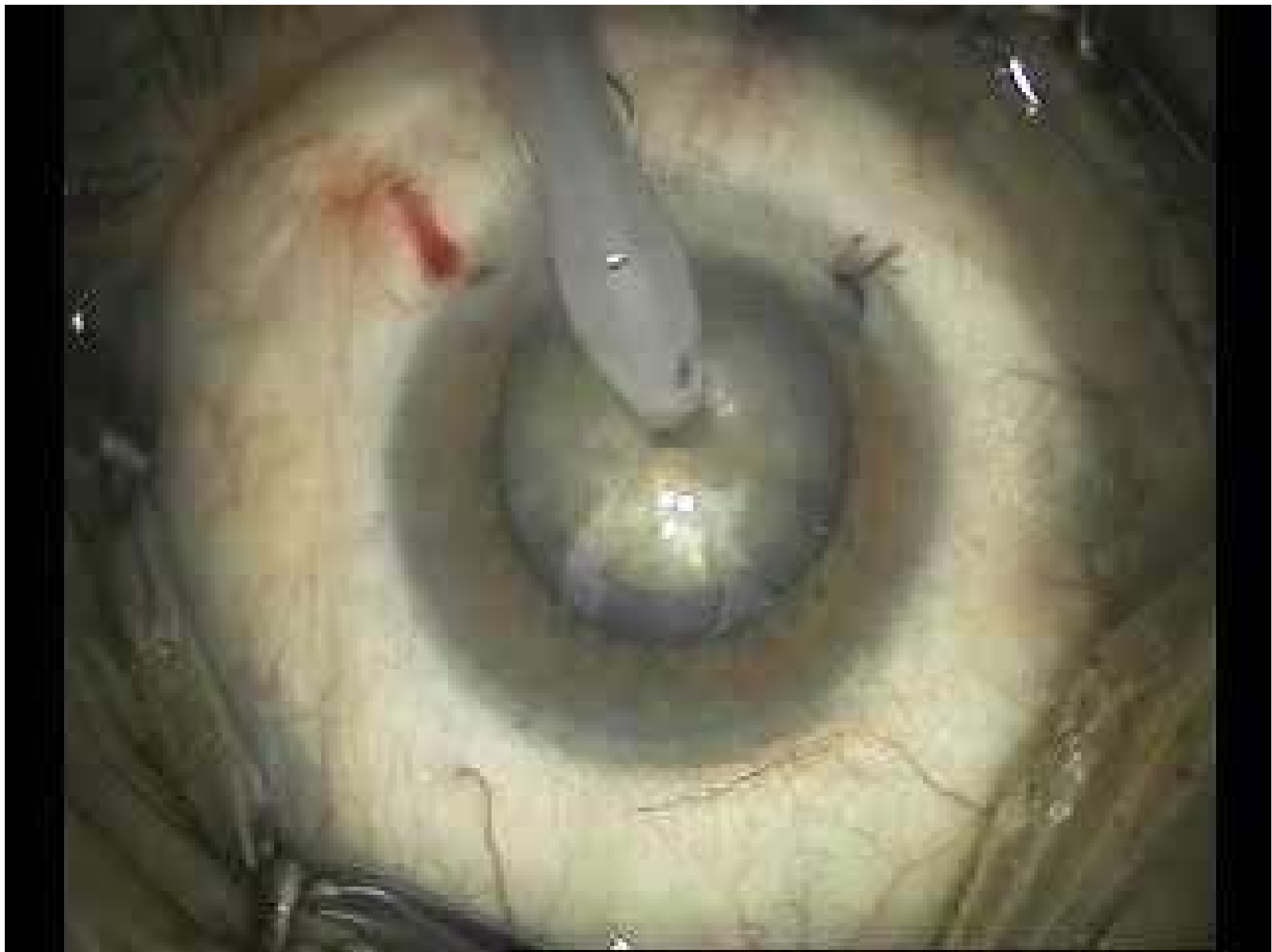

Slow Motion...



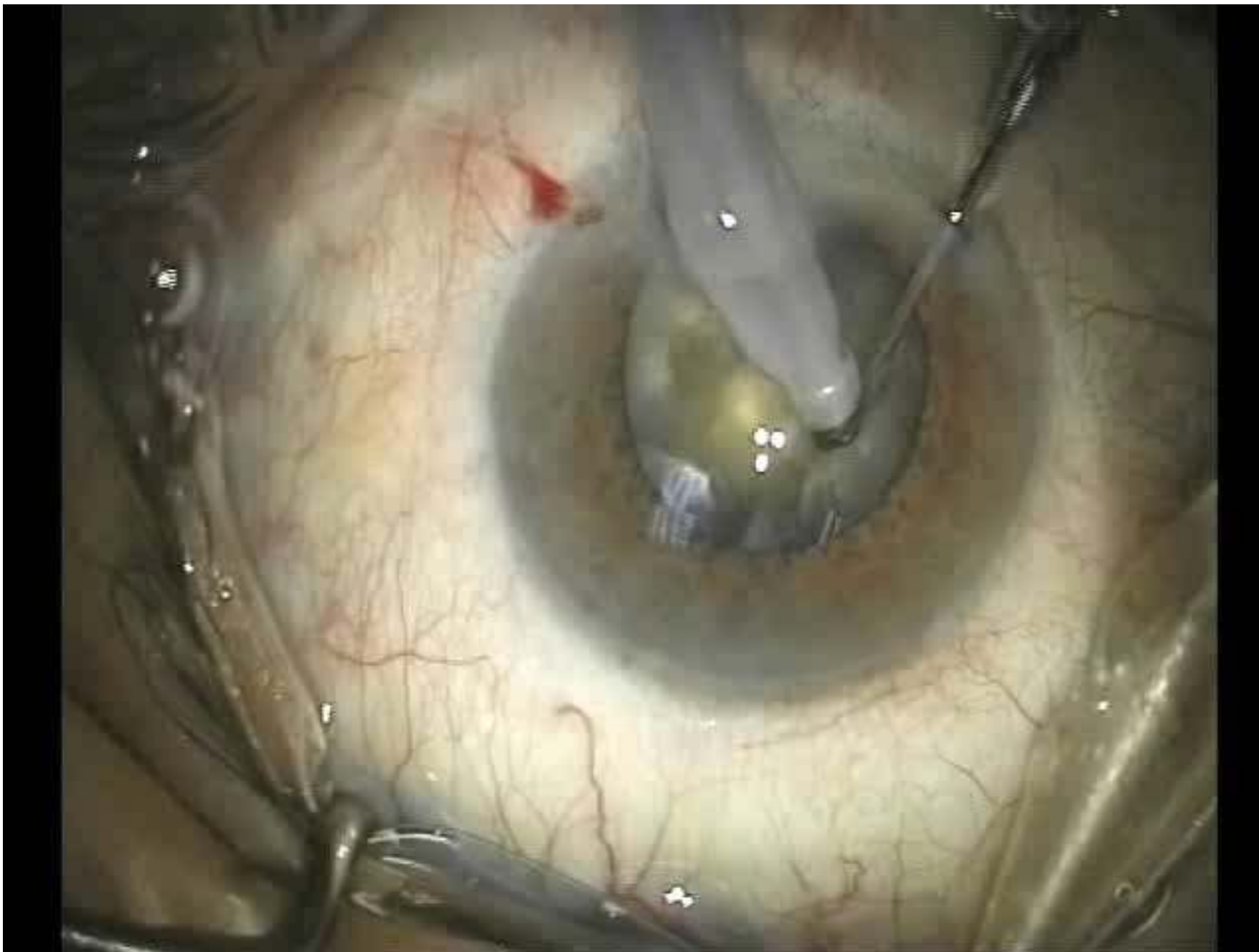

Slow motion

Ahmed Ghoneim, MD





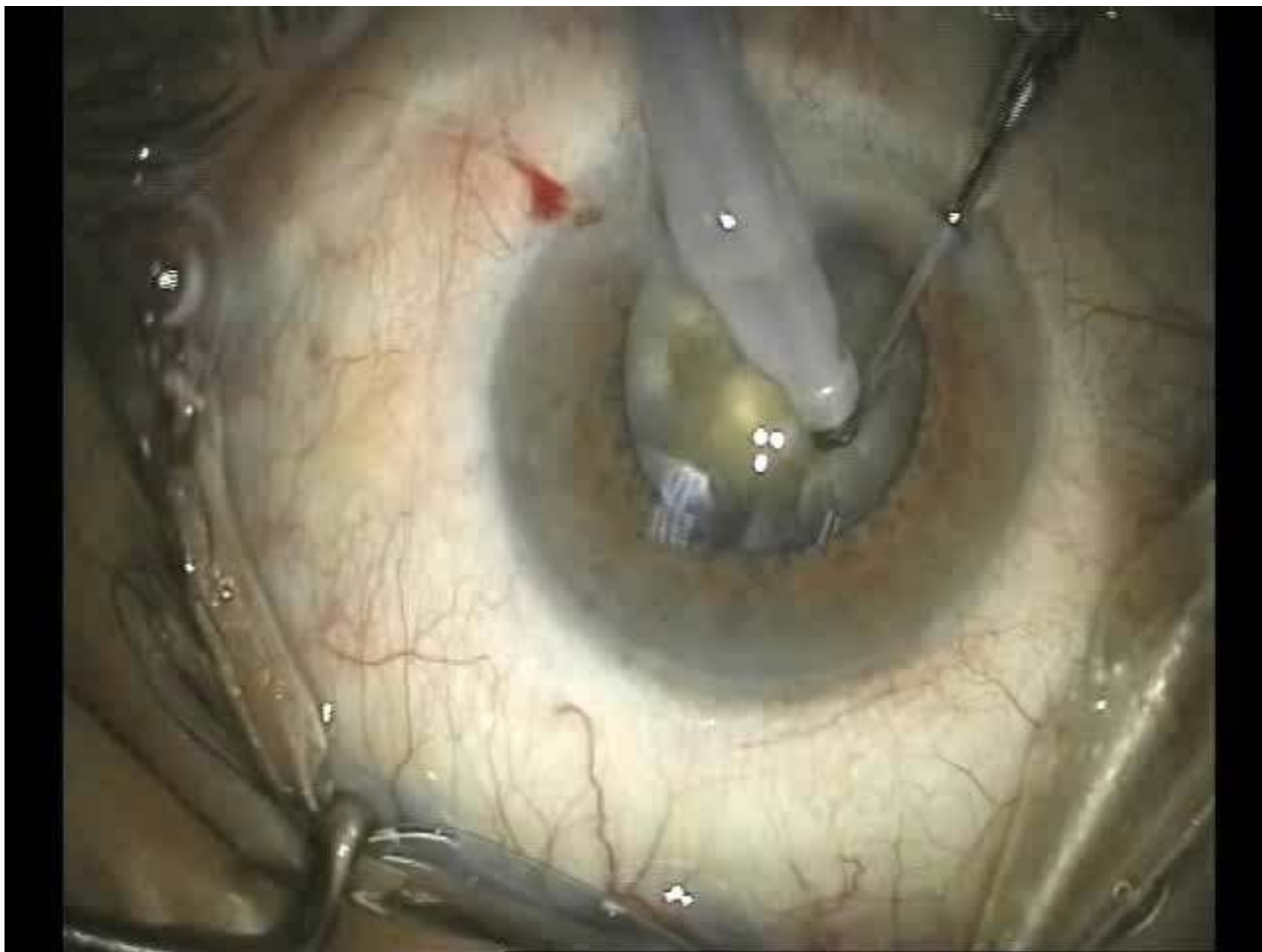

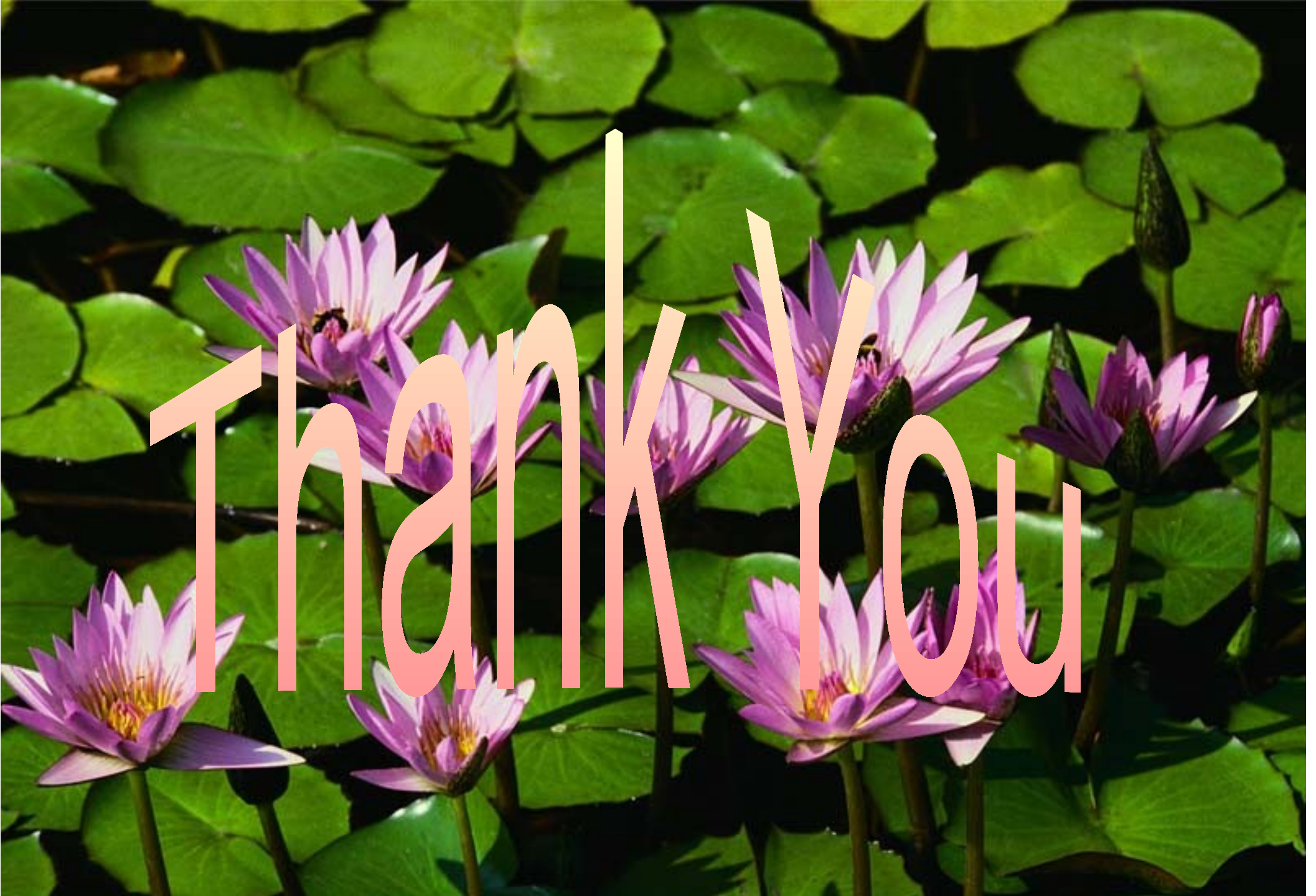

Thank You