

From Dissatisfaction to Delight

Ahmed Ghoneim, MD
Professor of Ophthalmology
Tanta University
President of EOS

Rupture post. Capsule during I/A III

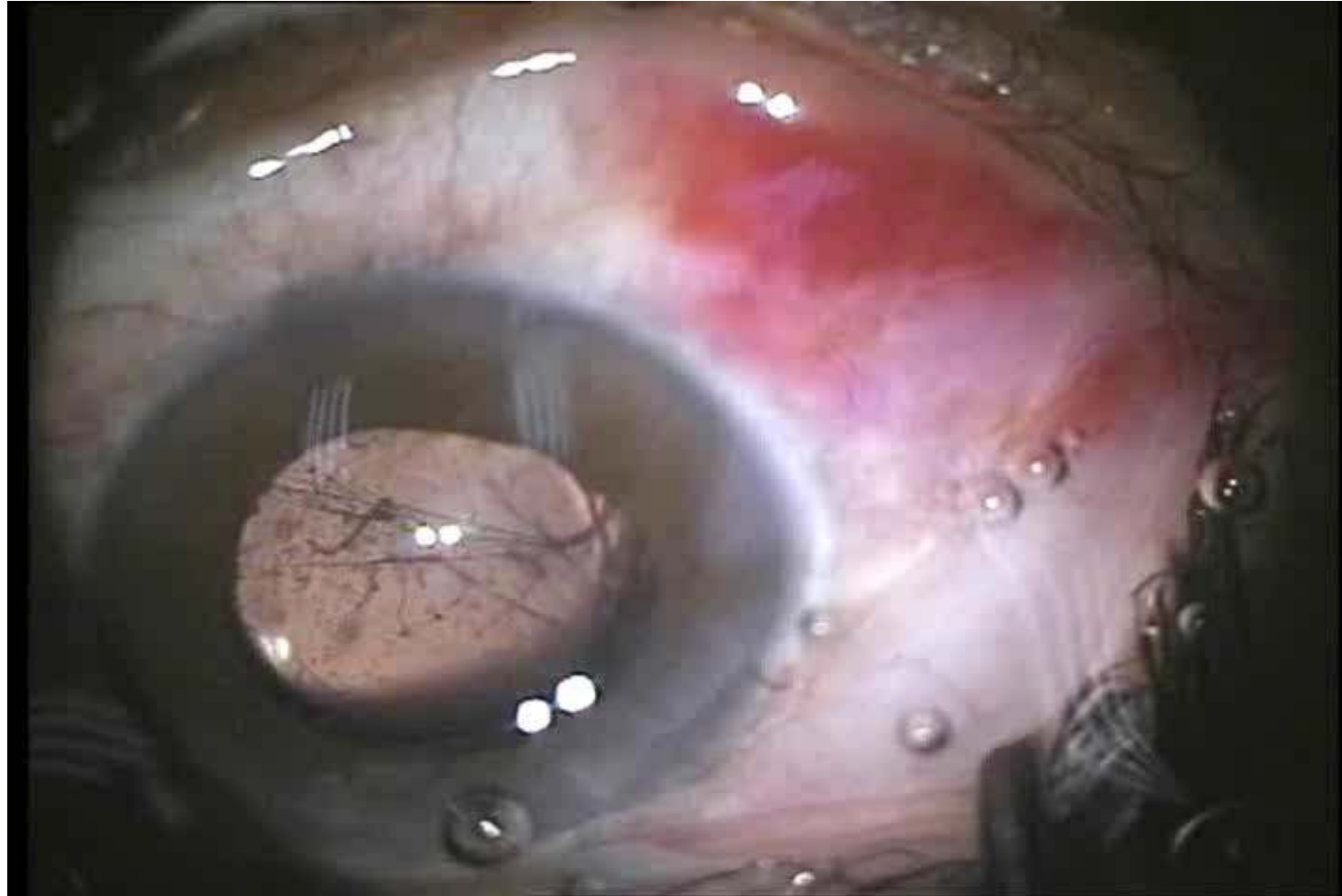

Case No.2











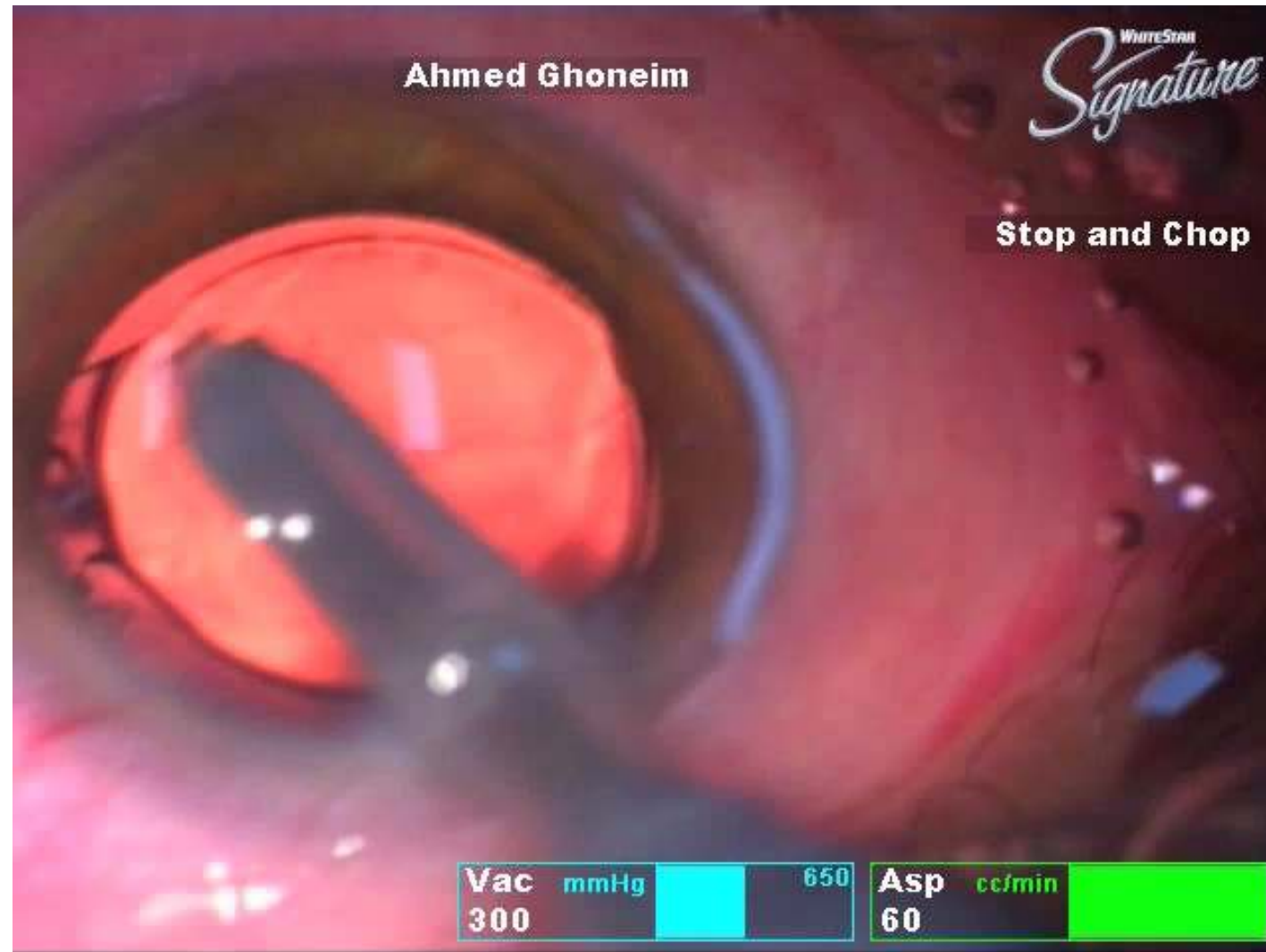

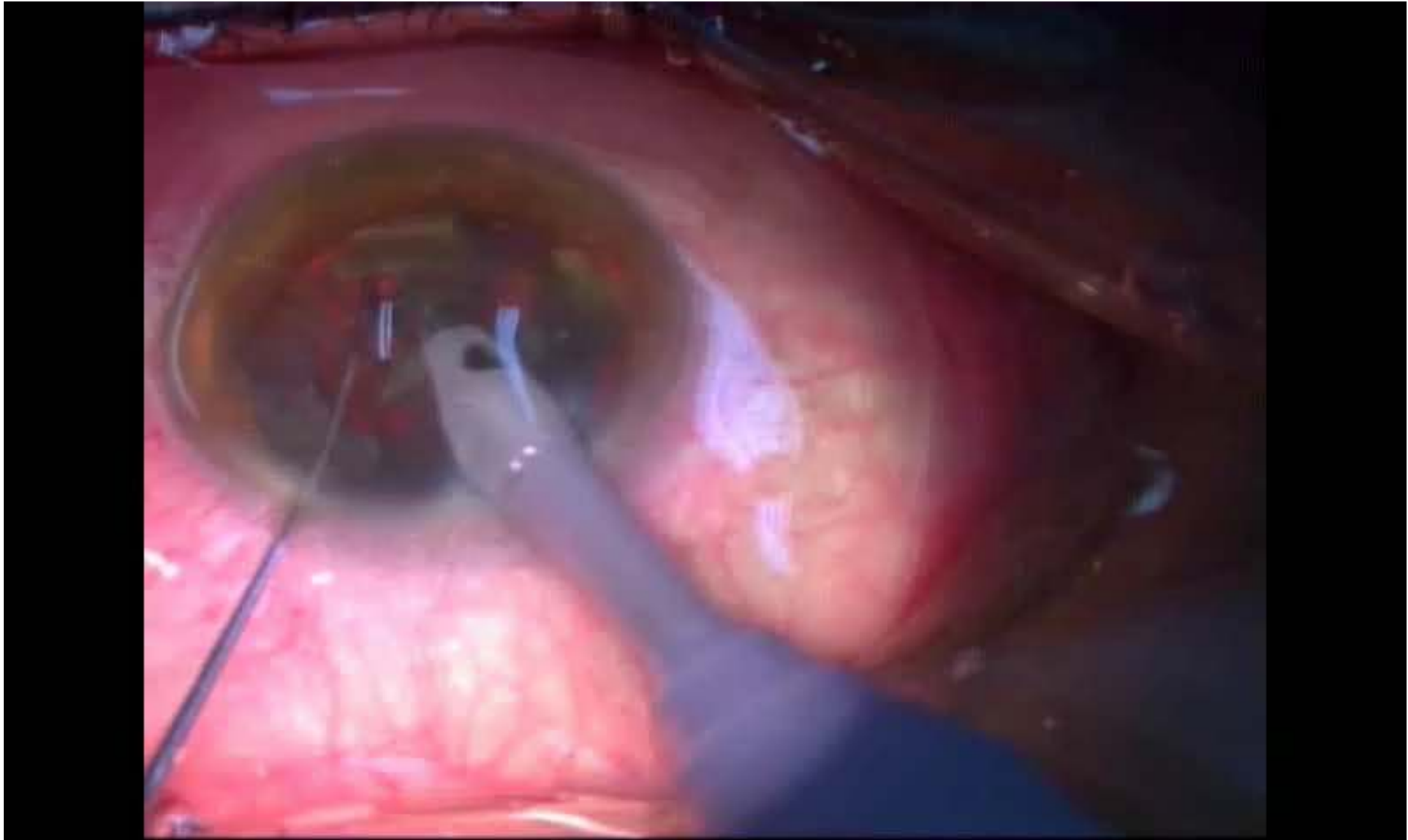

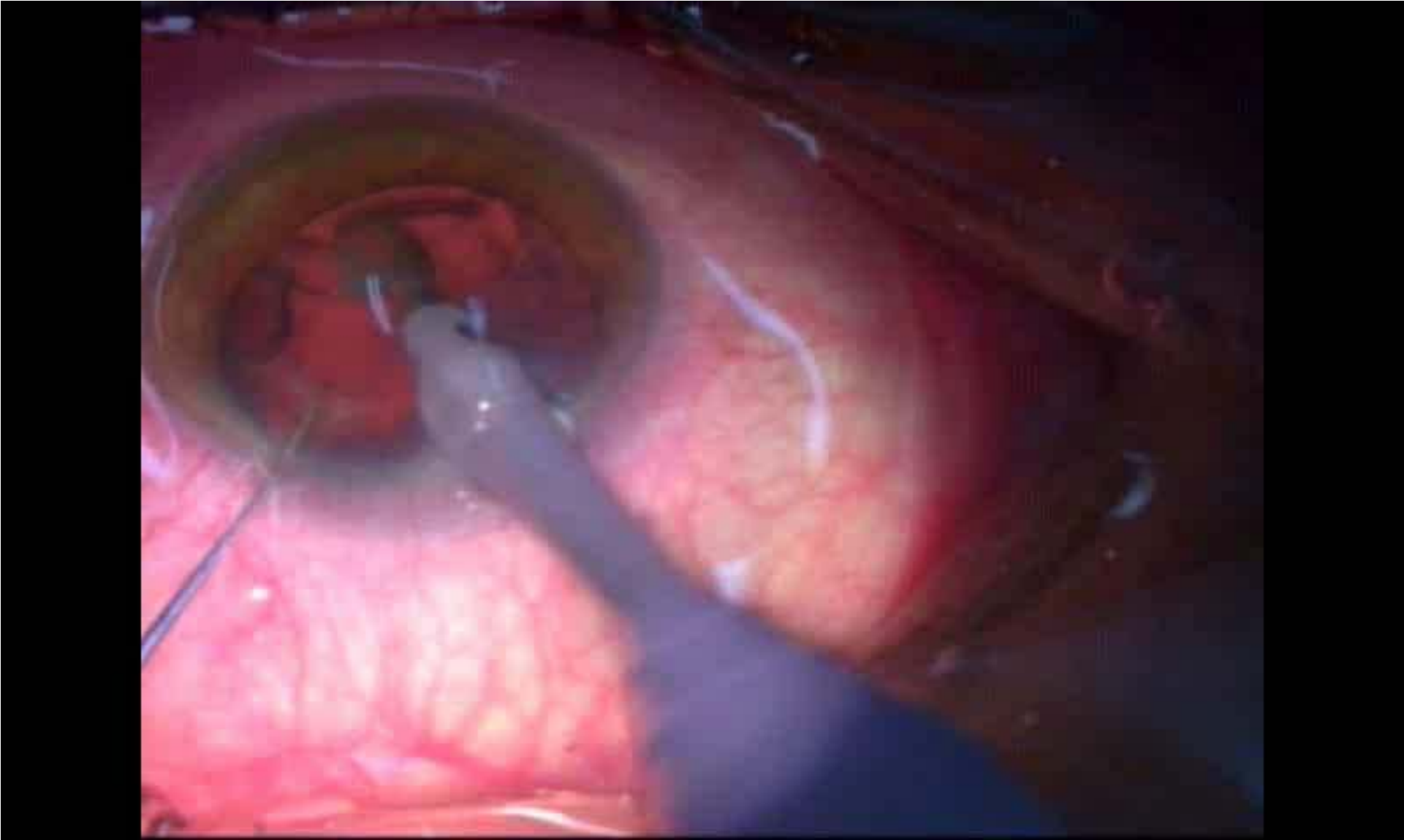

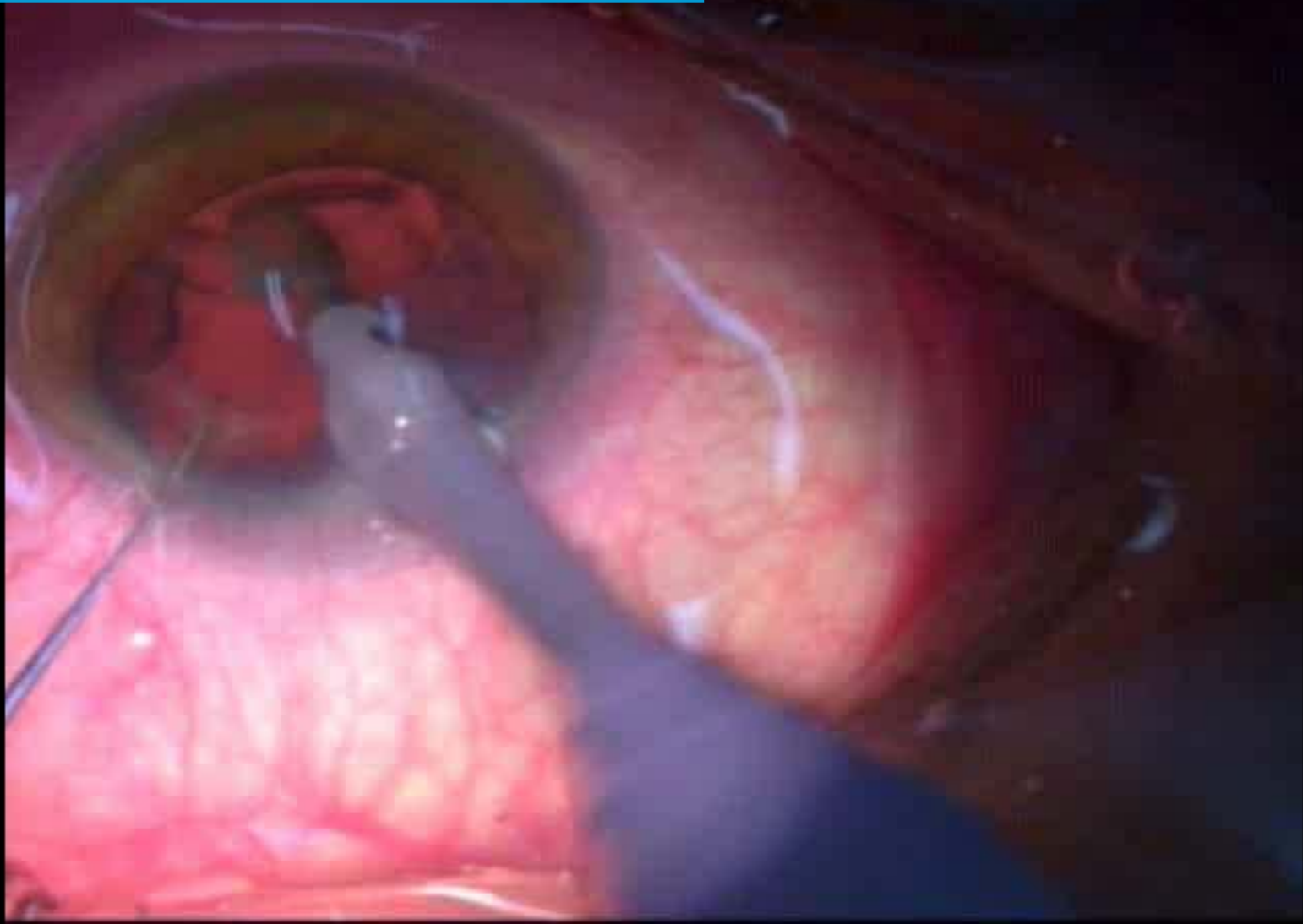

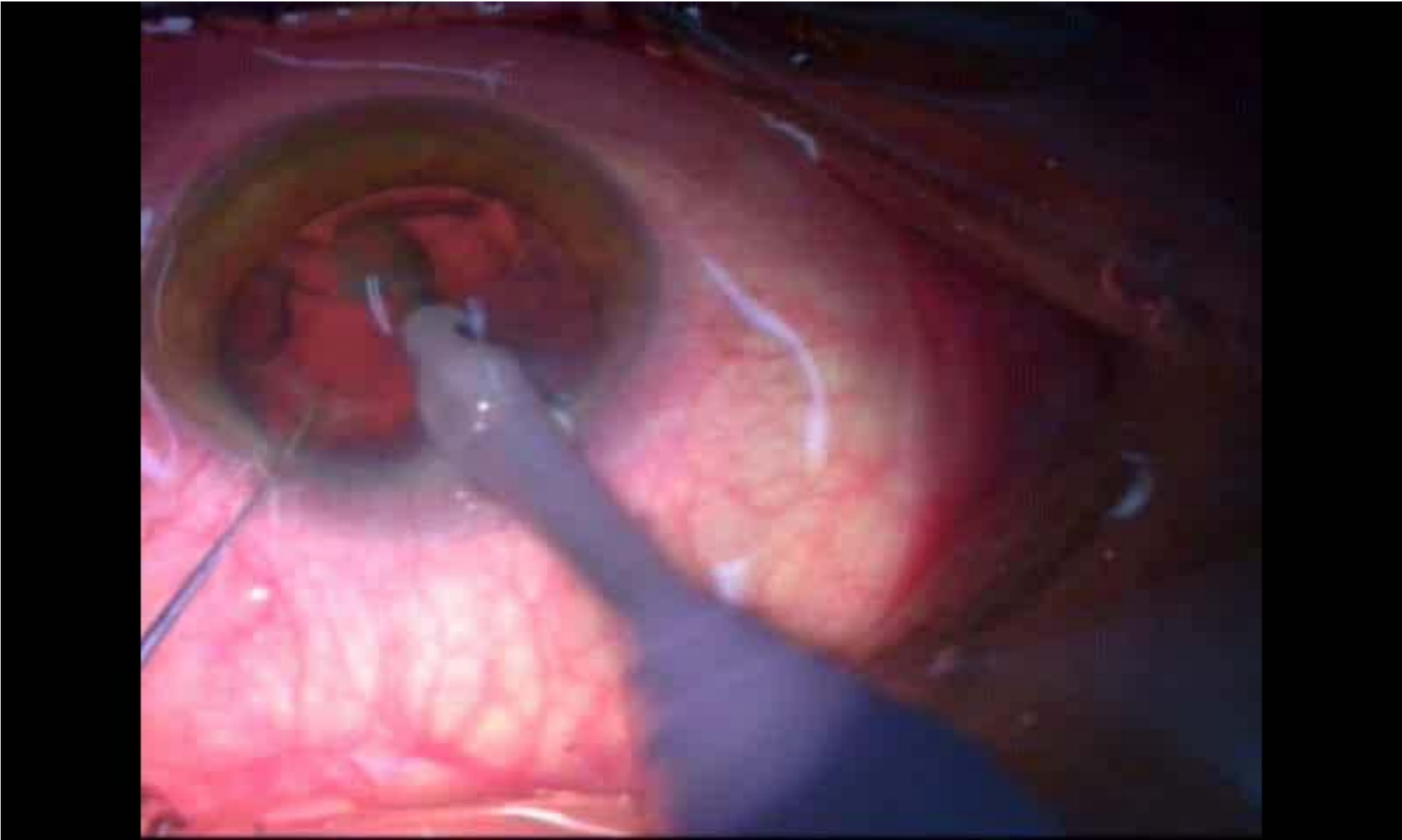

veritas
Vision System

Dr.Ahmed Ghoneim

VIT



Asp



Vac



Cut



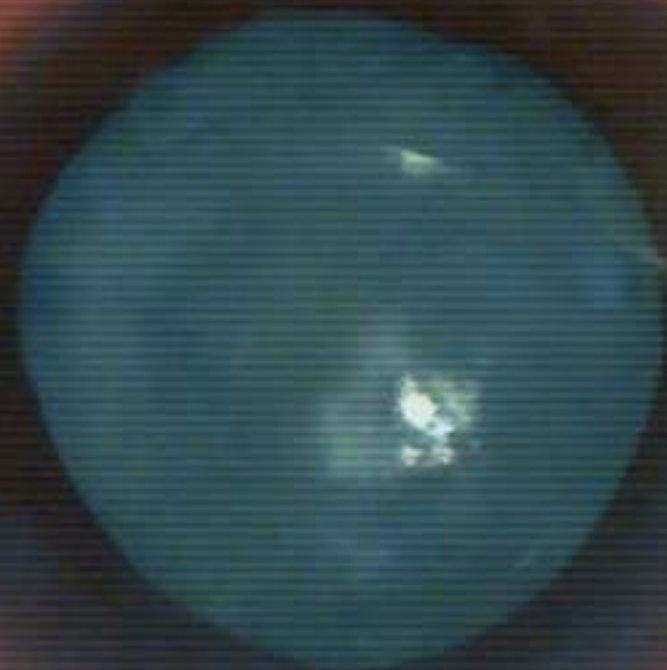

veritas
Vision System

Dr.Ahmed Ghoneim

VIT

0

control

Asp

0

control

Vac

0

control

Cut



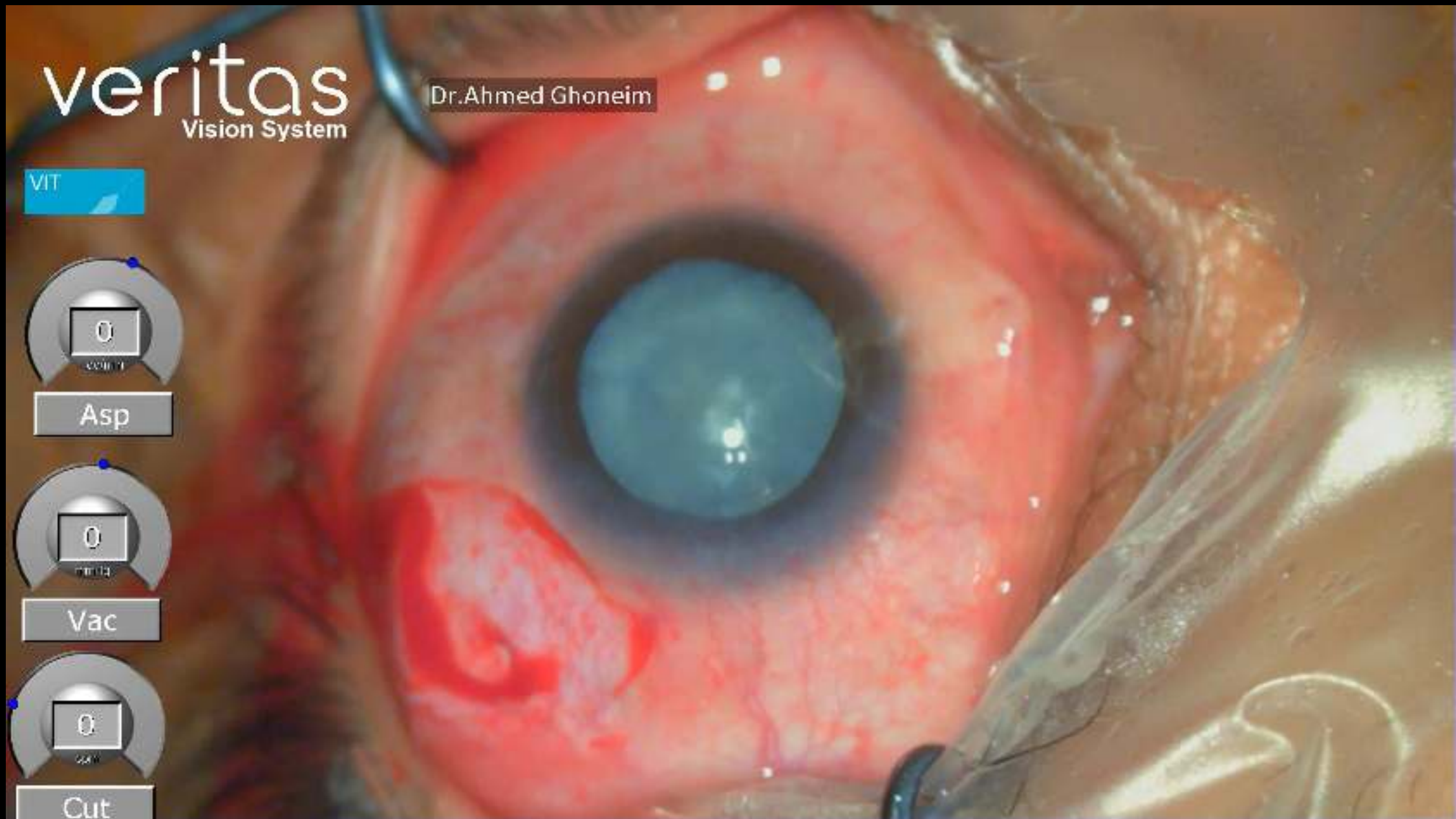

veritas
Vision System

Dr.Ahmed Ghoneim

VIT

0

Asp

0

Vac

0

Cut



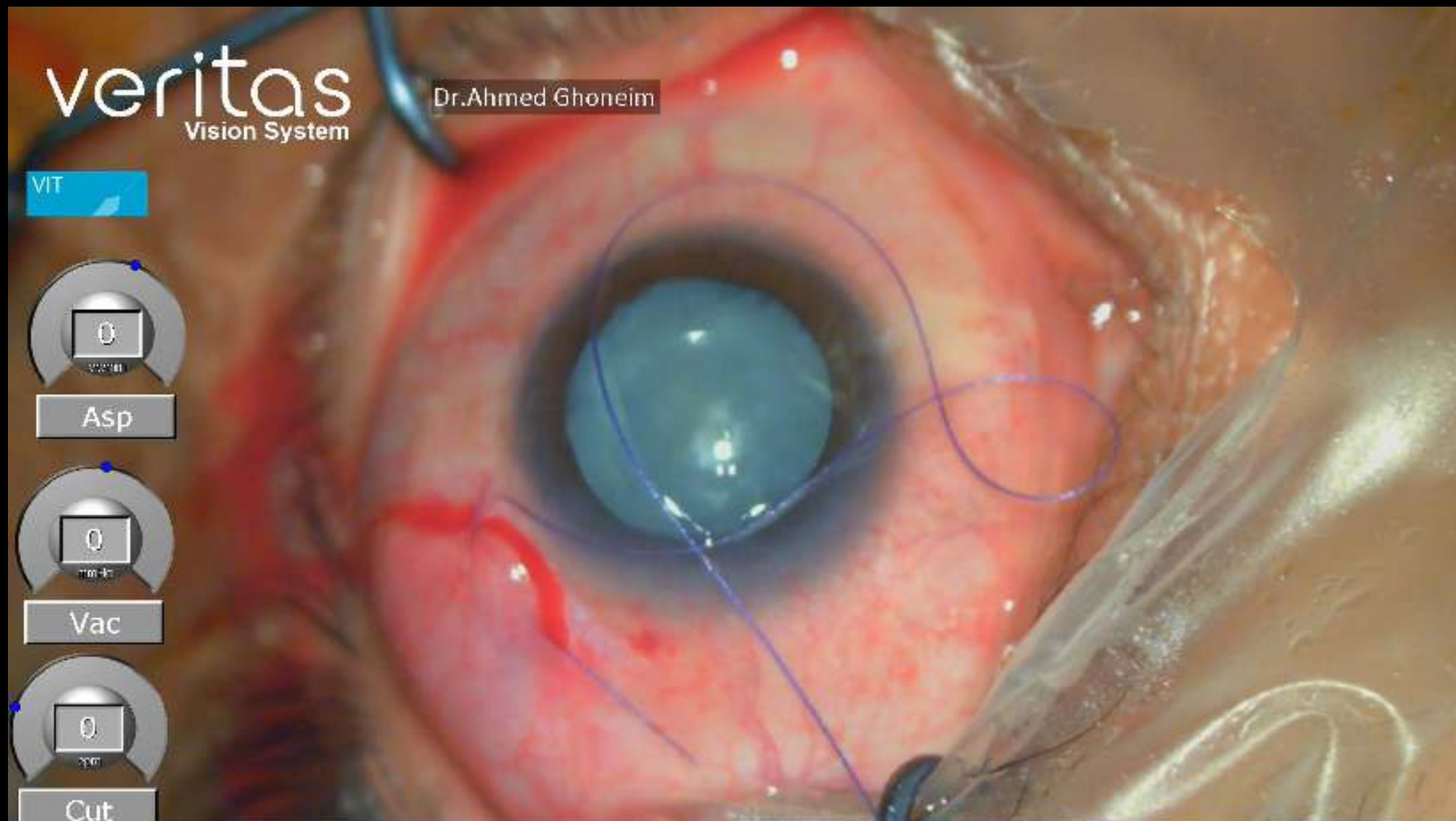

veritas
Vision System

Dr.Ahmed Ghoneim

VIT

0

Asp

0

Vac

0

Cut



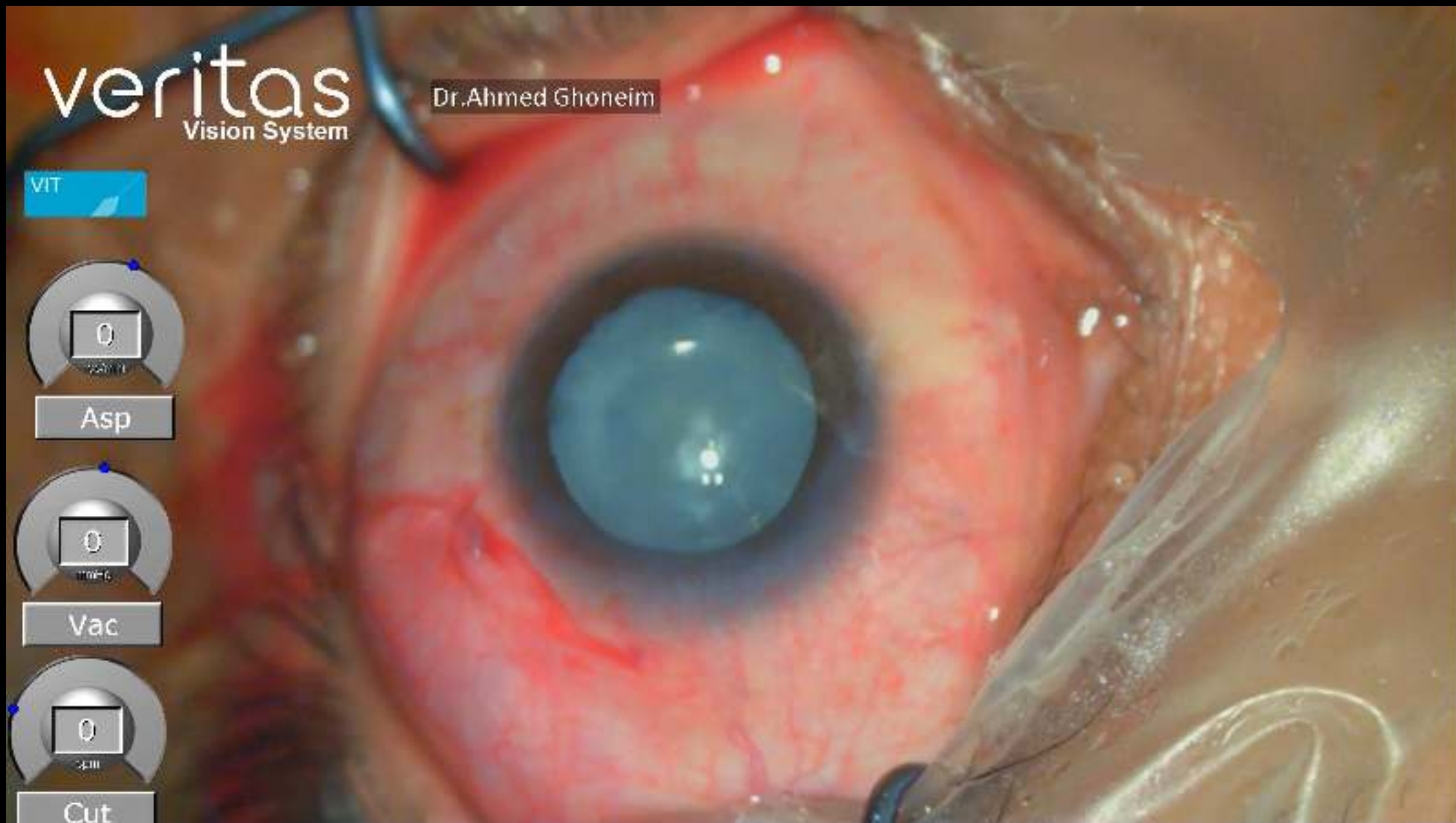

veritas
Vision System

Dr.Ahmed Ghoneim

VIT

0

mm

Asp

0

mm

Vac

0

mm

Cut



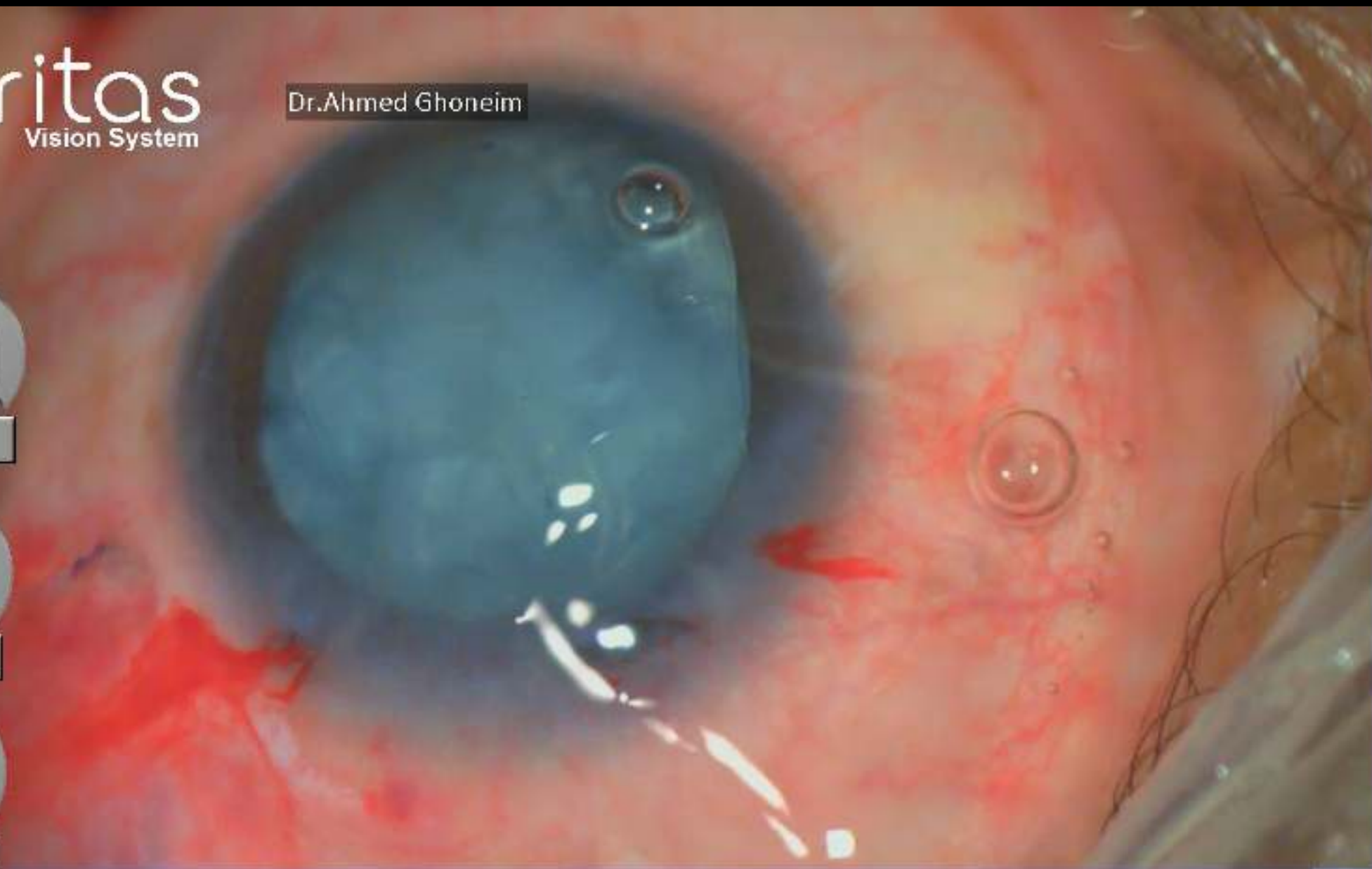

veritas
Vision System

Dr.Ahmed Ghoneim

VIT

0

SSP/11

Asp

0

mml/c

Vac

0

up/10

Cut



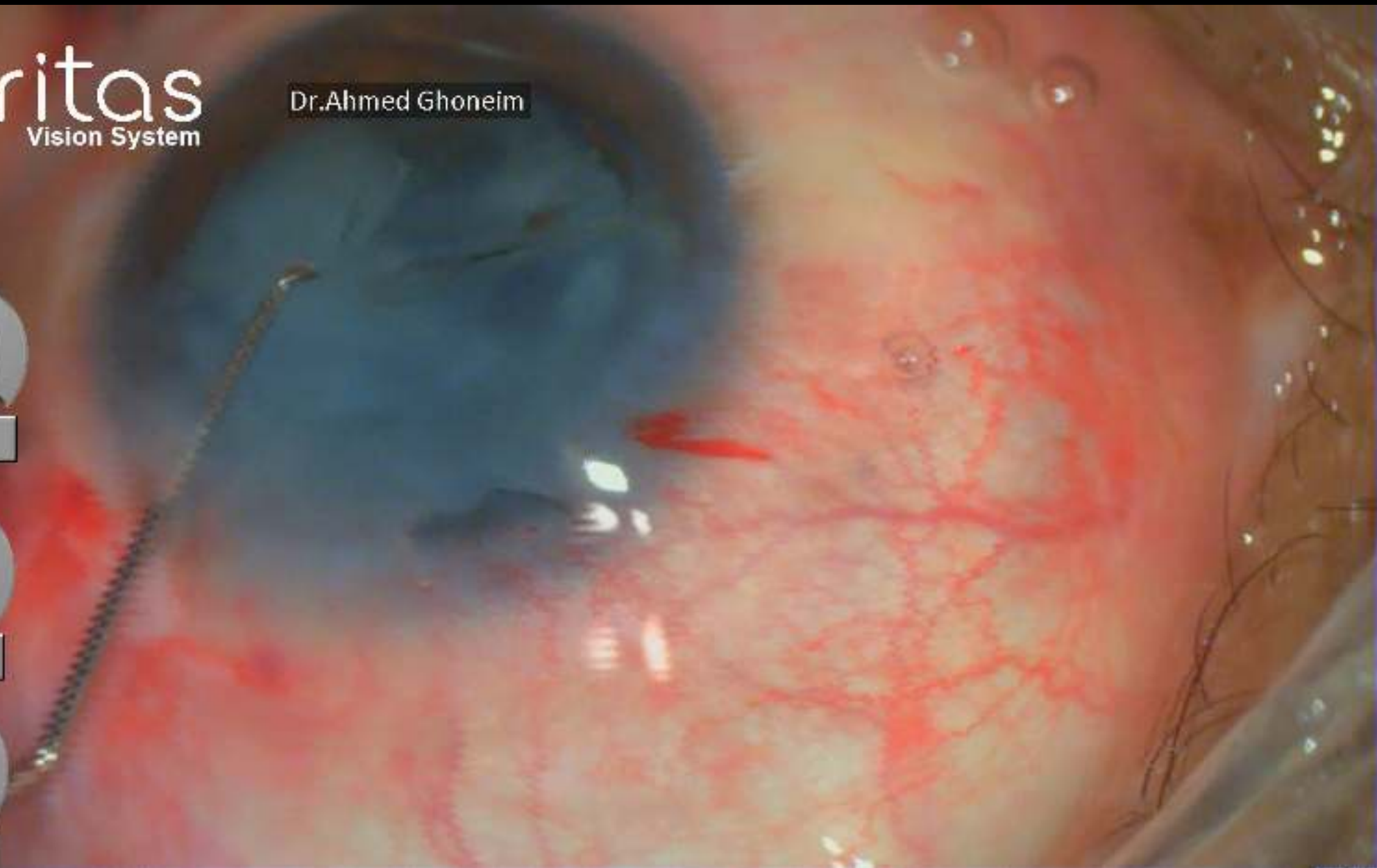

veritas
Vision System

Dr.Ahmed Ghoneim

VIT

0

center

Asp

0

center

Vac

0

center

Cut



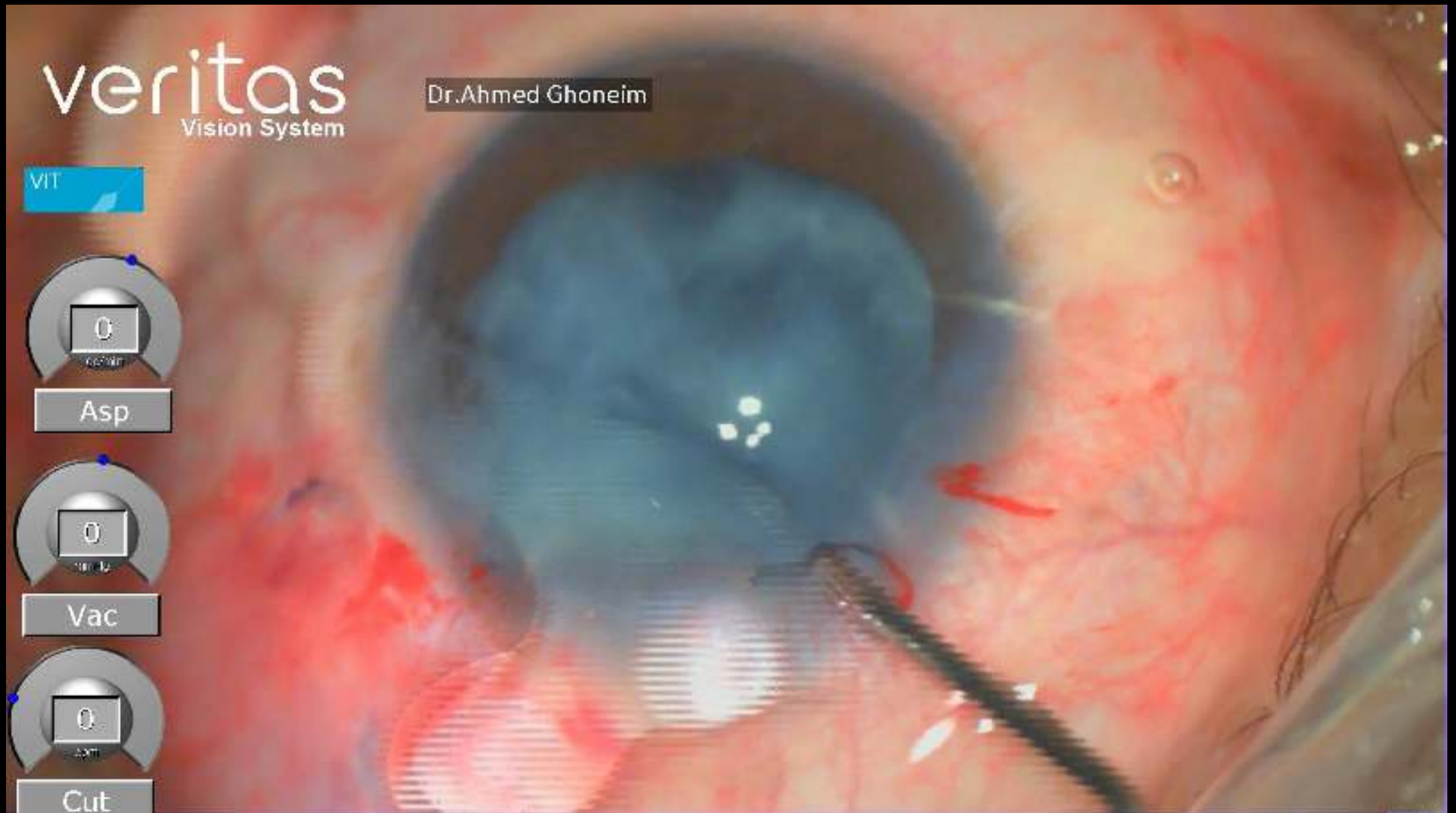

veritas
Vision System

Dr.Ahmed Ghoneim

IA



Asp

Vac



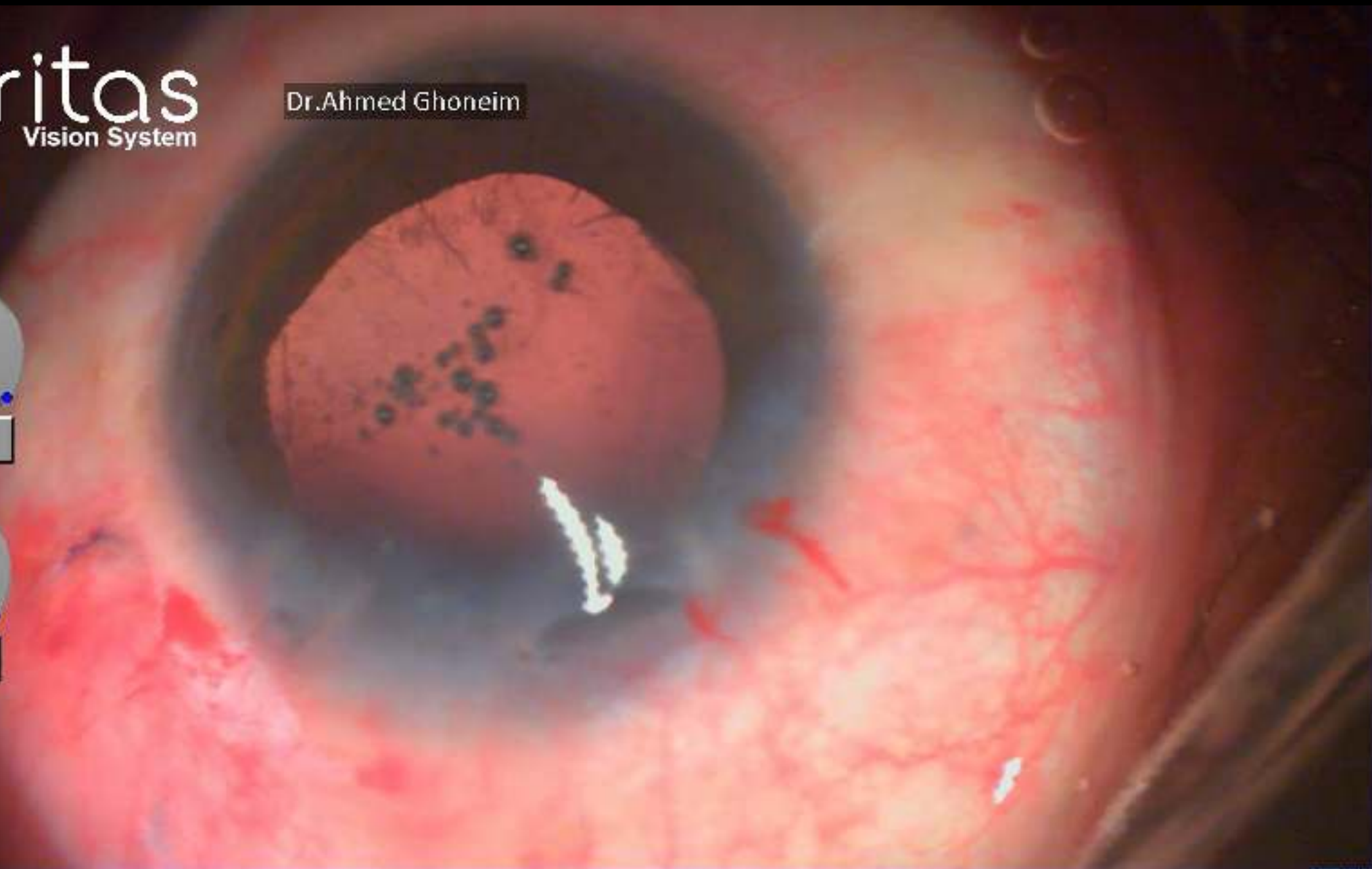

eritas
Vision System

Dr.Ahmed Ghoneim



sp



C





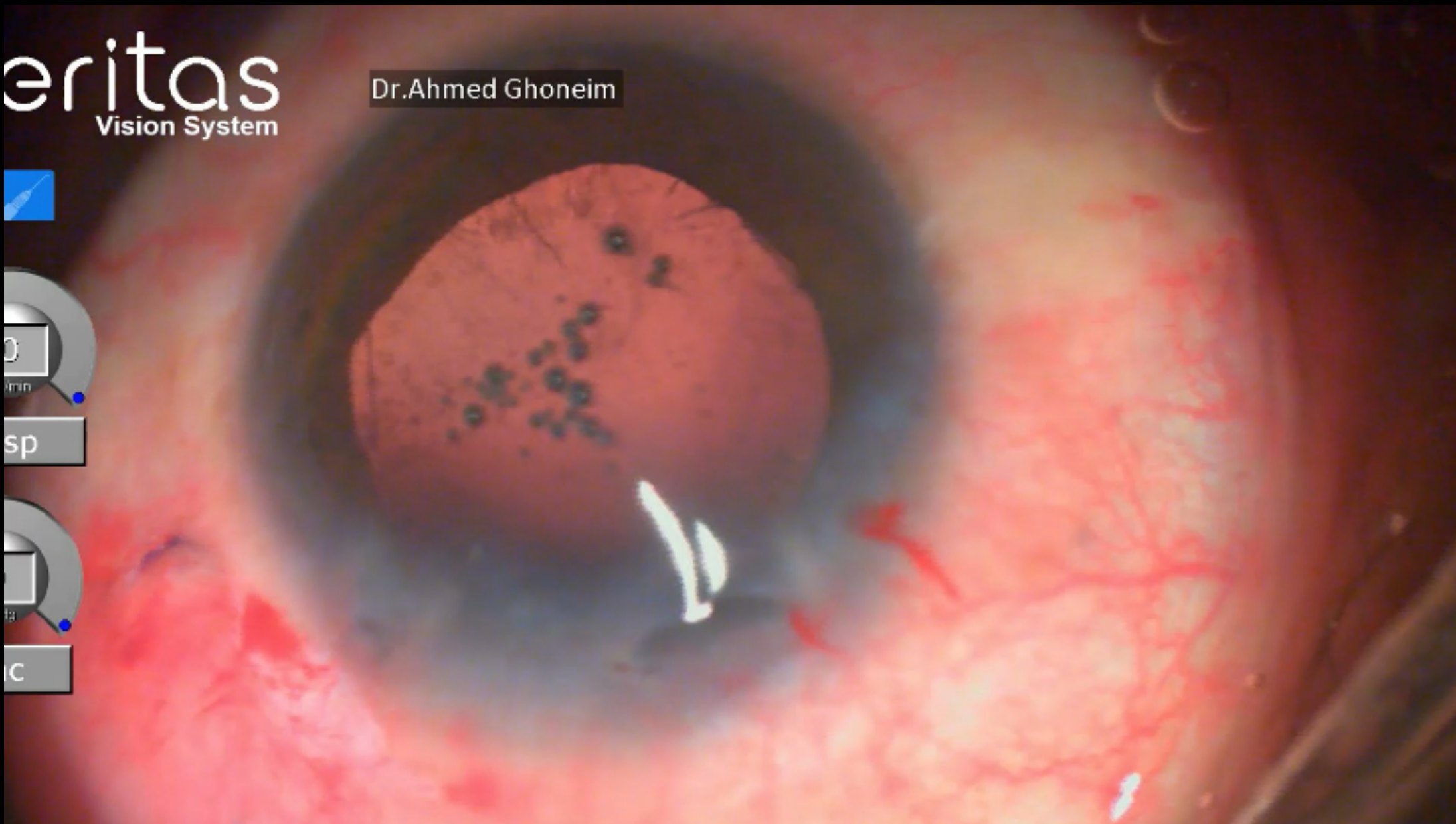

RELATION OF POSTERIOR CAPSULE RUPTURE AND INVERTED NATURE OF FLAP

FLAP INVERTED	POSTERIOR CAPSULE RUPTURE			p-Value
	YES	NO	TOTAL	
YES	4 (100%)	0	4	<0.001
NO	0	21 (100%)	21	
TOTAL	4	21	25	

1:30 / 2:57



More videos
Tap or swipe up to see all



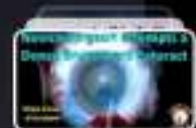

veritas
Vision System

Dr.Ahmed Ghoneim

IA



Asp



Vac

veritas
Vision System

Dr.Ahmed Ghoneim

IA



Asp



Vac



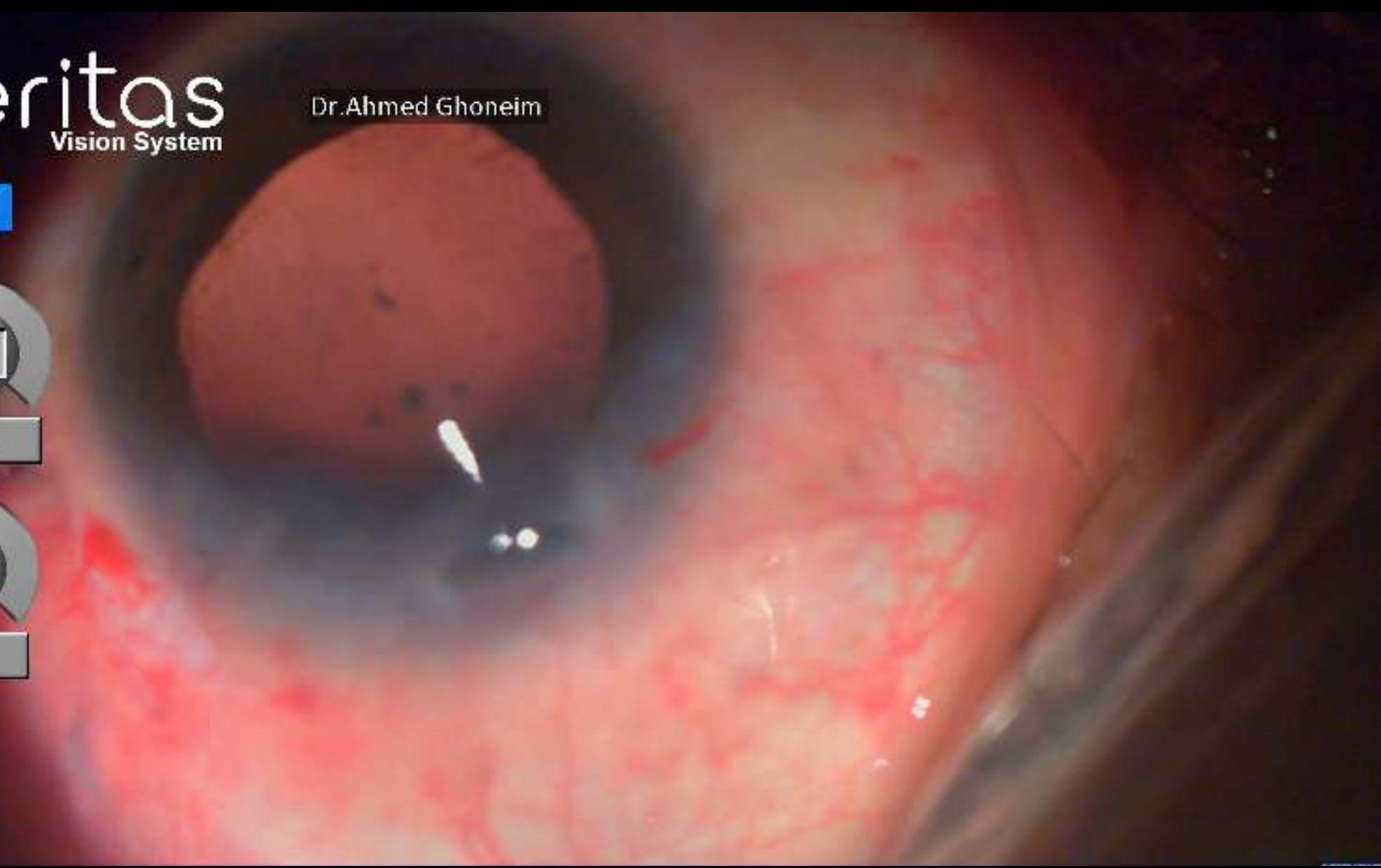

veritas
Vision System

Dr.Ahmed Ghoneim

IA



Asp



Vac



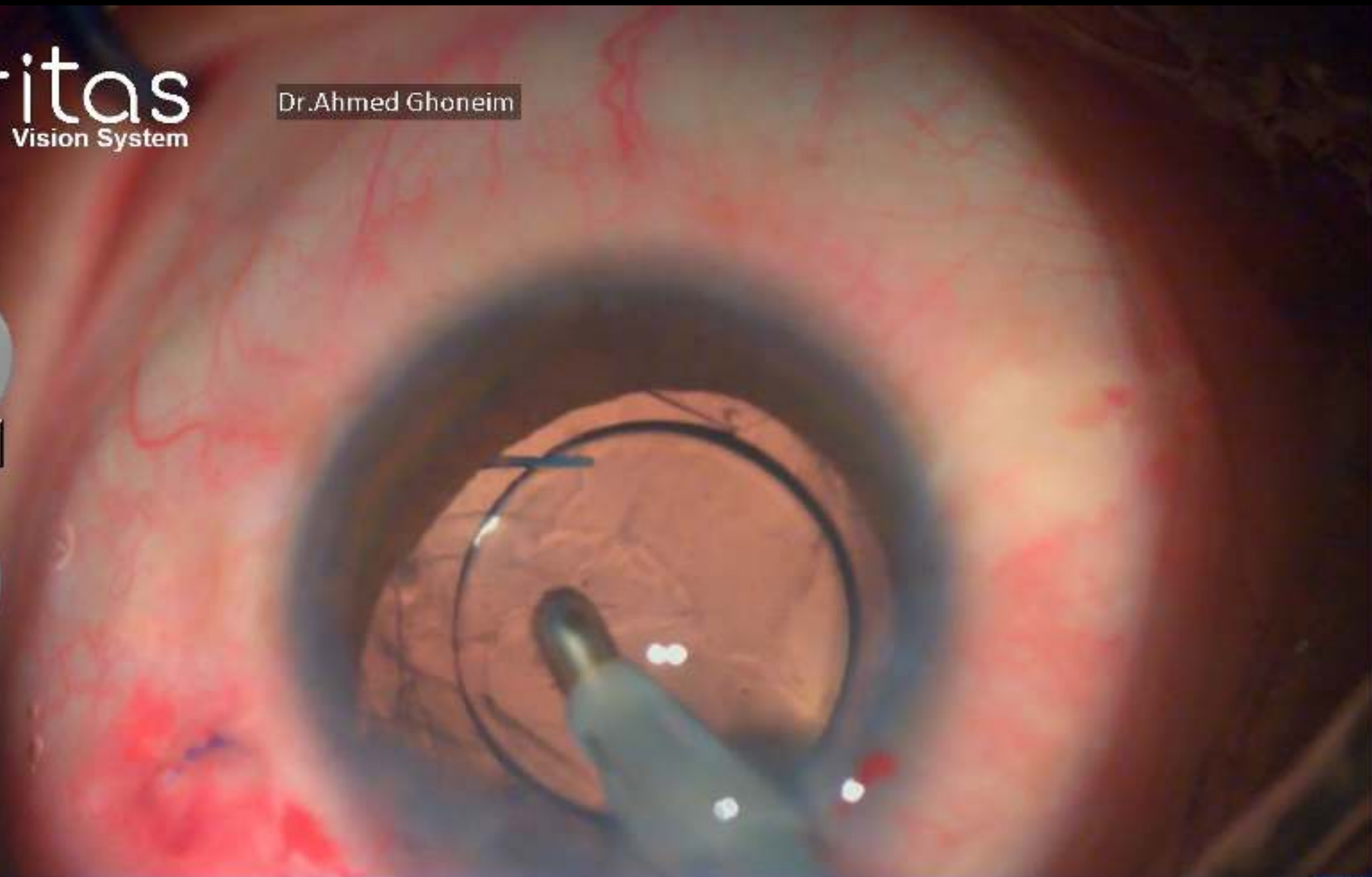

Think ...before



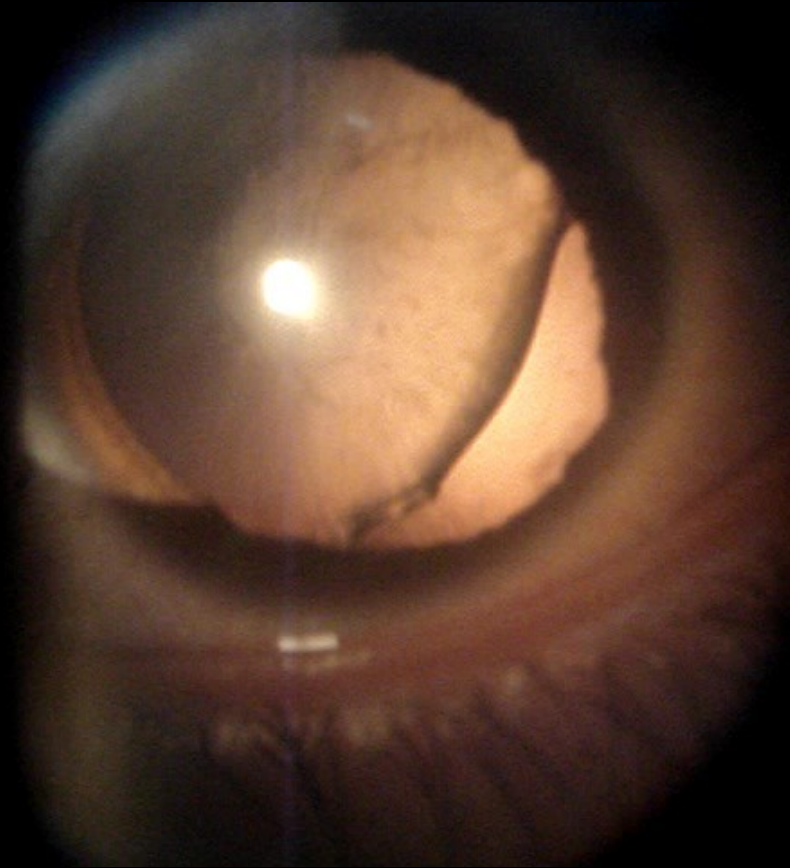

Ahmed Ghoneim,MD



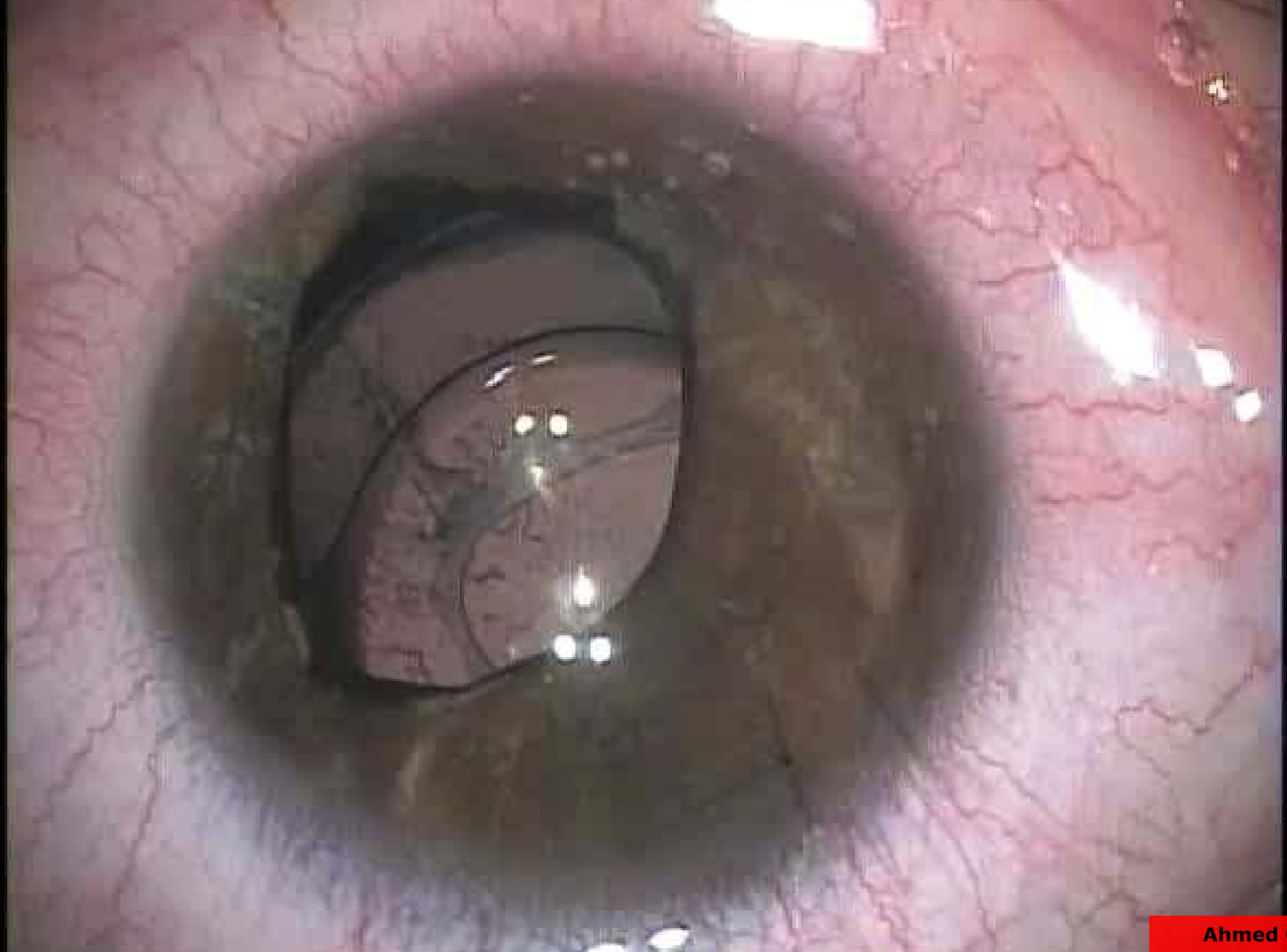

Ciooni CTR,phaco & pupiloplasty



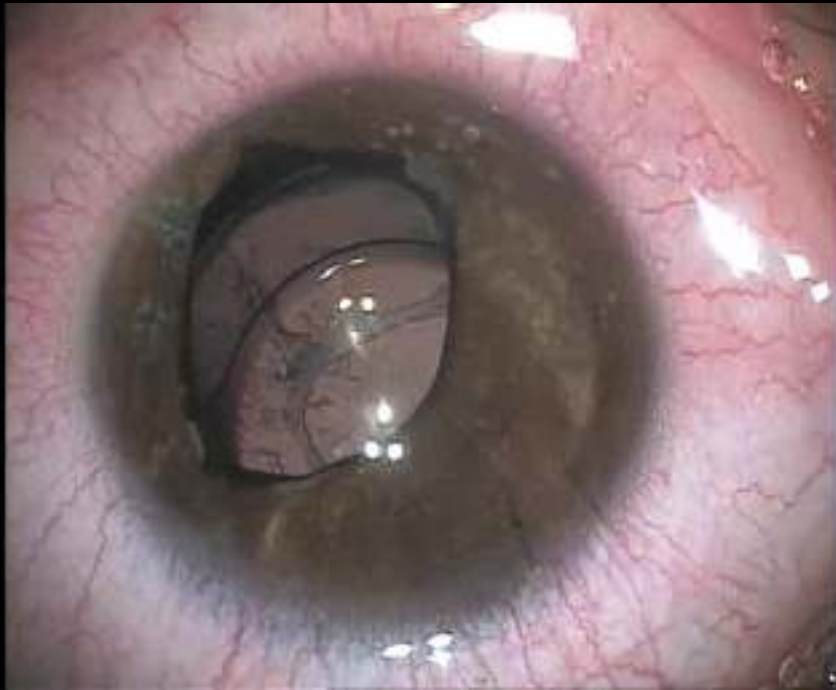

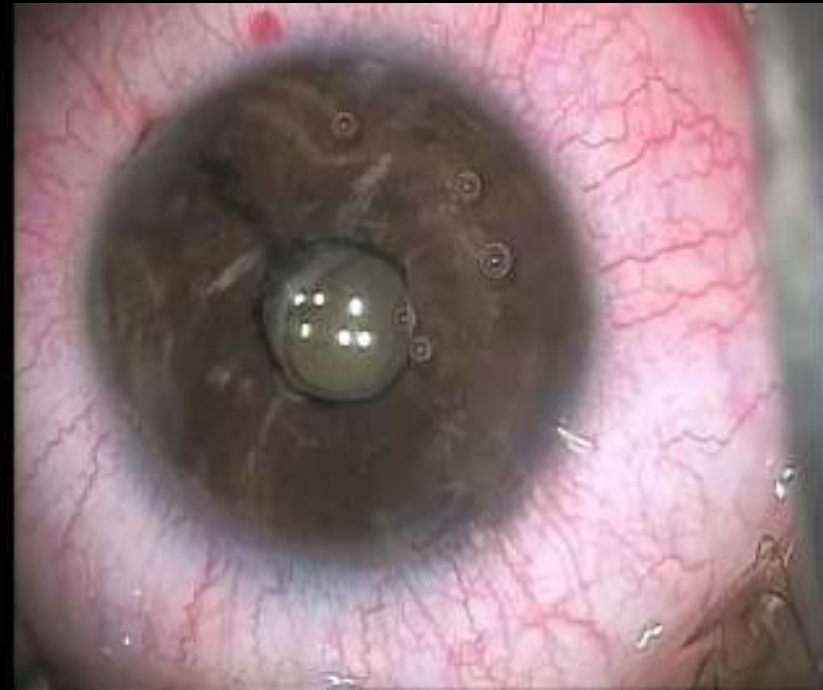

1



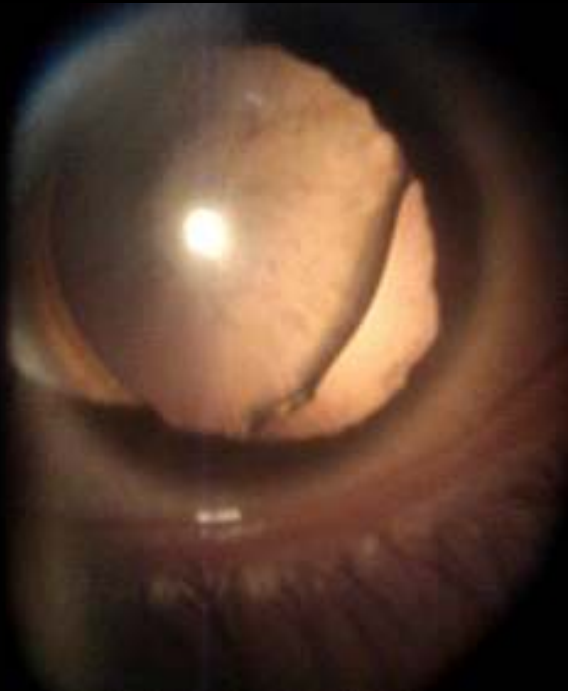

2



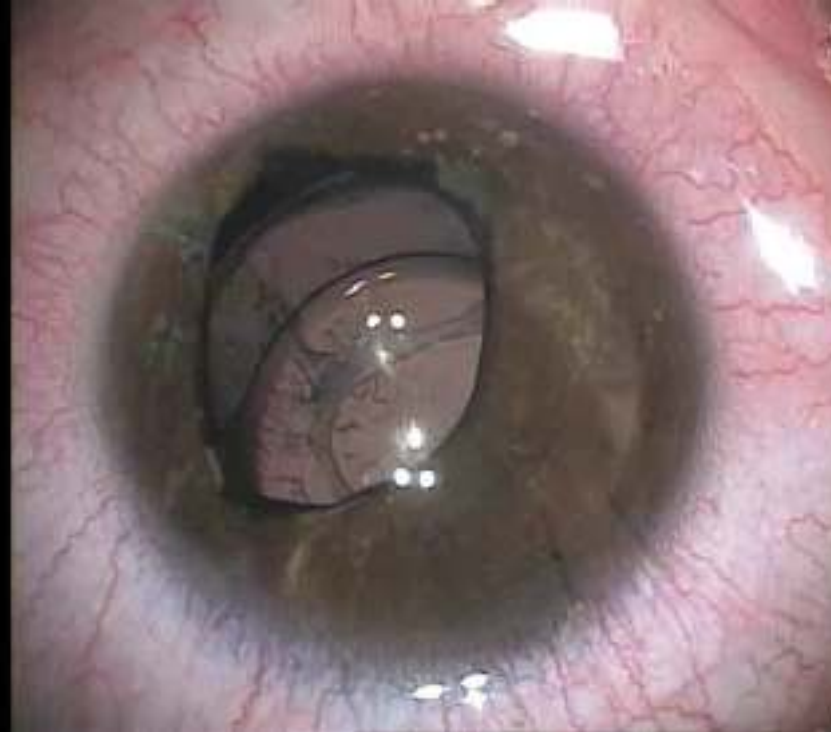

3



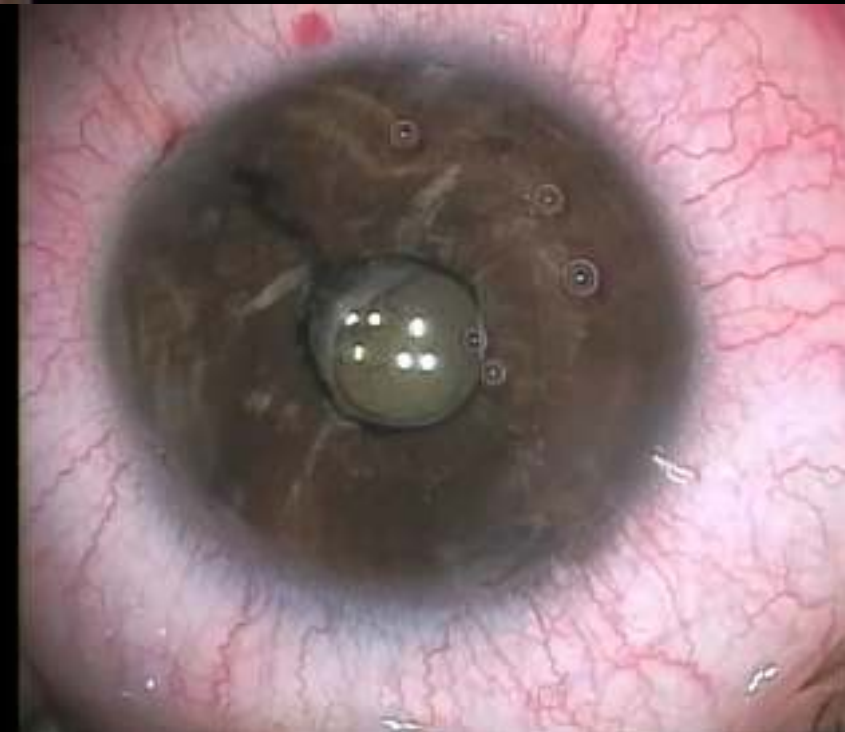

Always look .. Not to forget ??





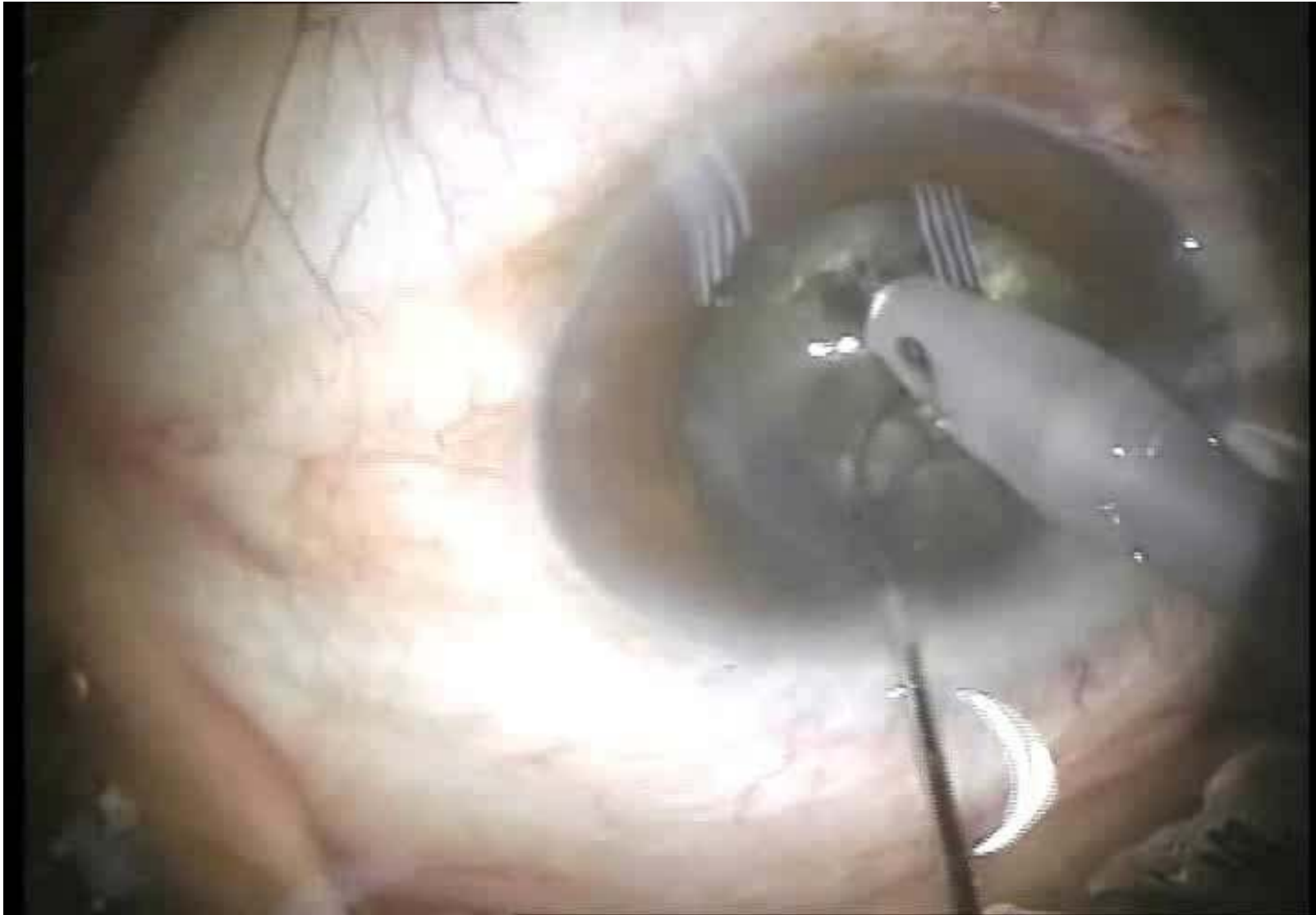

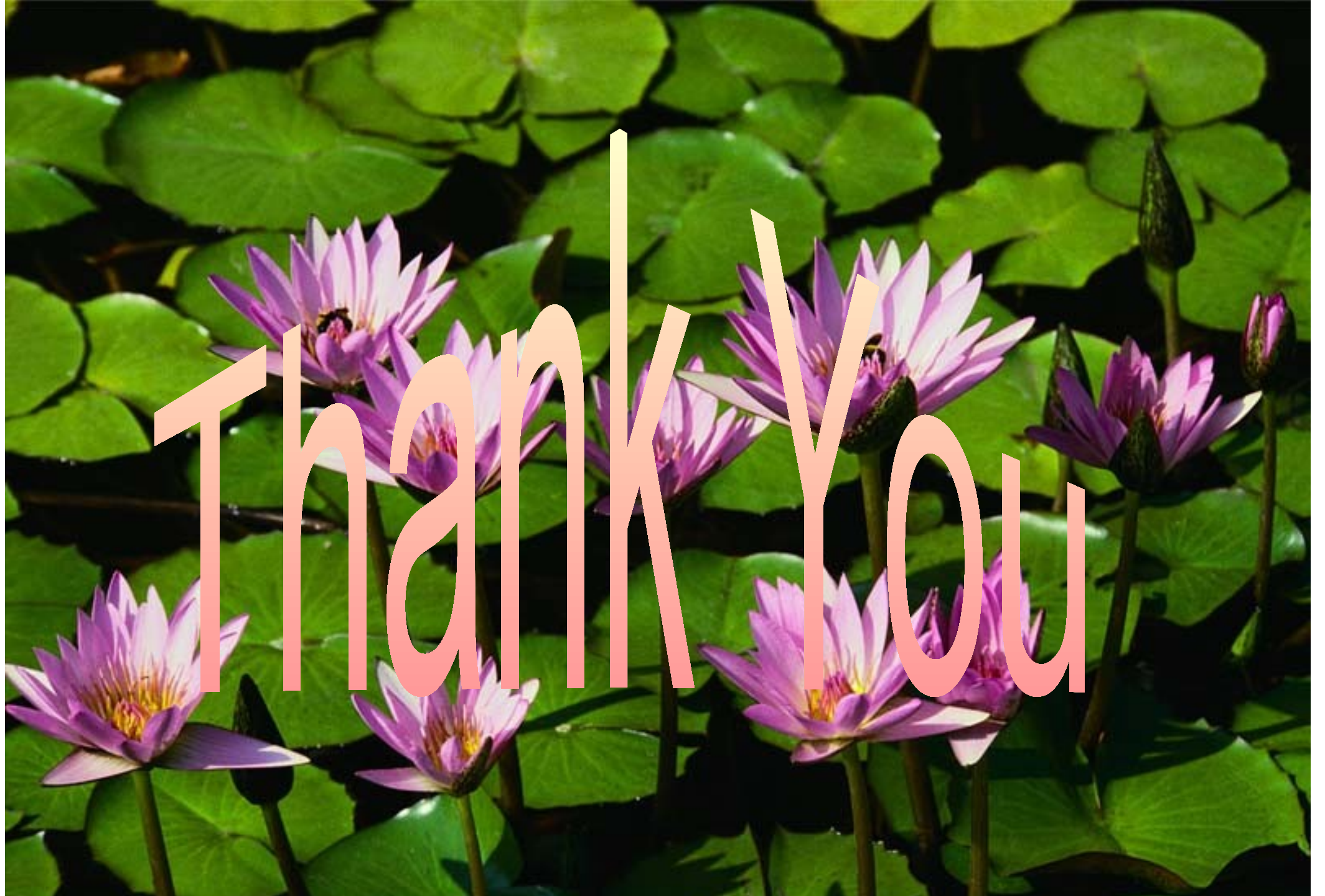

Thank You