

































































































































DISCUSSION

Hemangiomas (benign vascular neoplasms) are classified as capillary and cavernous. A capillary hemangioma usually presents in the first year of life and often increases in size for 6–10 months before slowly involuting. Cavernous hemangiomas are the most common benign noninfiltrative neoplasms of the orbit and have a slowly progressive mass effect. [They are usually present in the second to fourth decades of 1

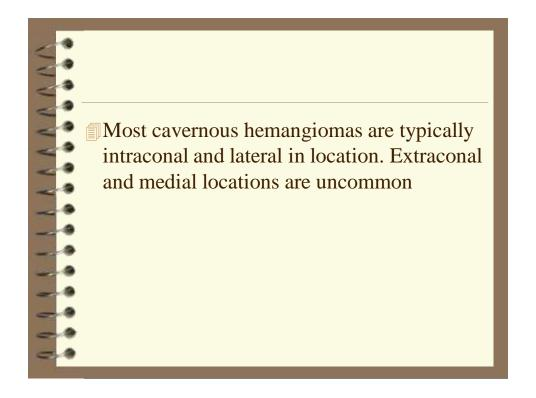

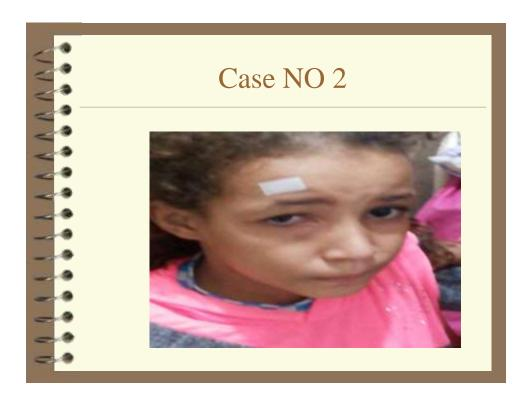



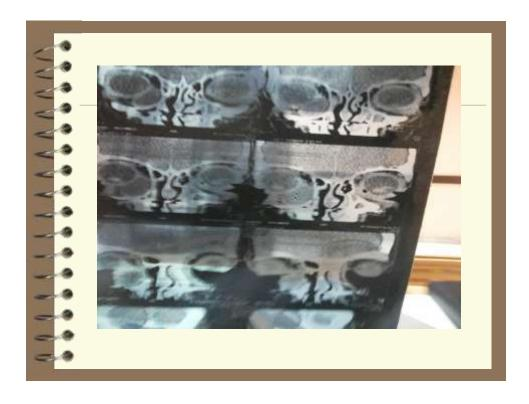

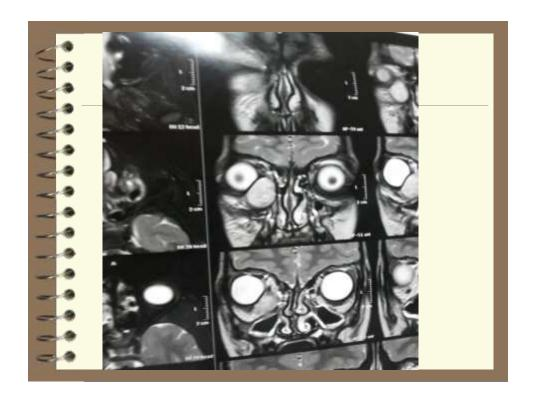

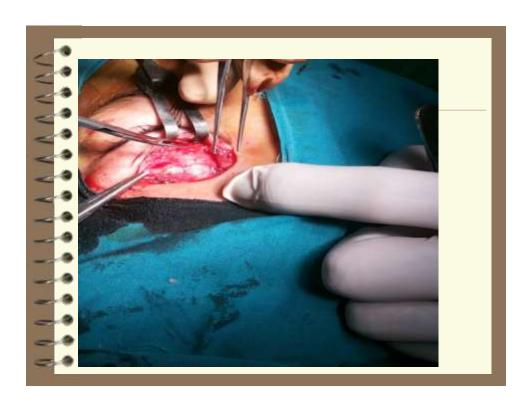

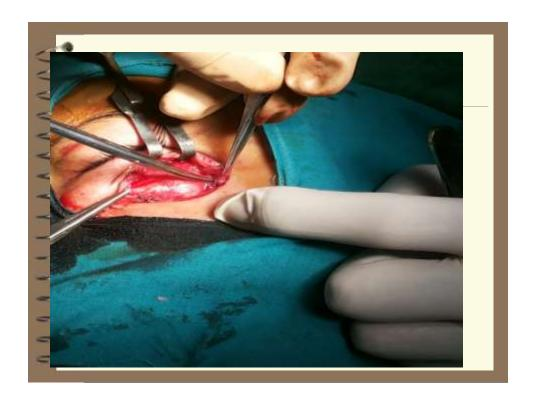

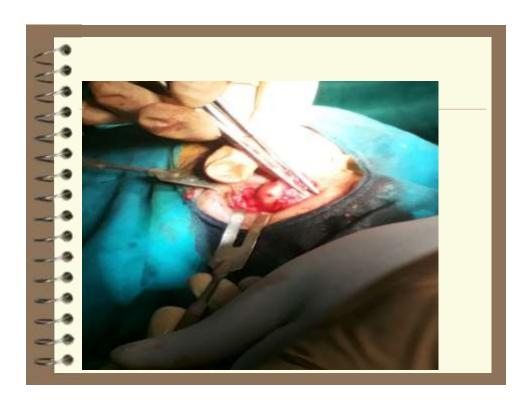

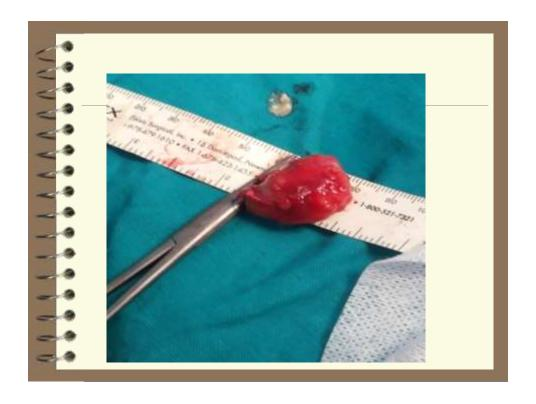

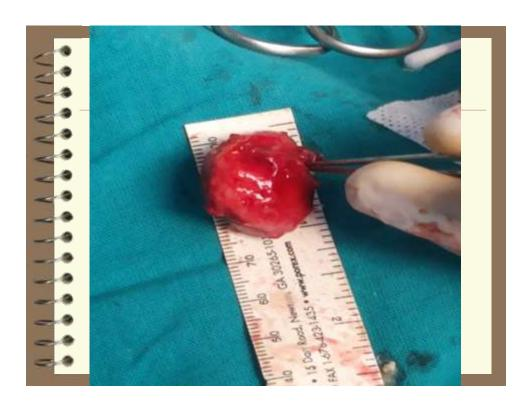



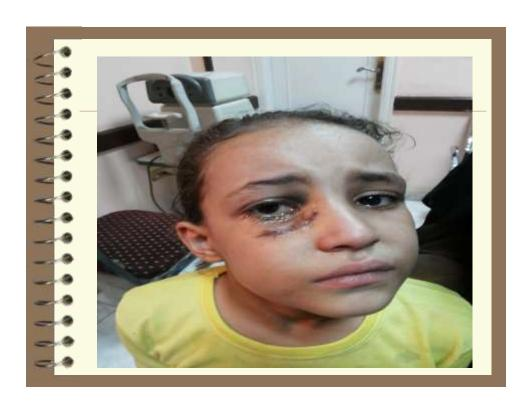

Home message

1-rapidly progressive or acute proptosis should raise our concern about either life or vision threatening condition behind it

2- although slowly progressive or chronic proptosis is not so harmful like acute one but systemic work up and complete opthalmic examination is mandatory

3- CT &MRI are the first hand in the diagnosis

